



Citation: Khoshnevis M, Carozzo C, Brown R, Bardiès M, Bonnefont-Rebeix C, Belluco S, et al. (2020) Feasibility of intratumoral ¹⁶⁵Holmium siloxane delivery to induced U87 glioblastoma in a large animal model, the Yucatan minipig. PLoS ONE 15(6): e0234772. https://doi.org/10.1371/journal.pone.0234772

Editor: Jonathan H. Sherman, George Washington University, UNITED STATES

Received: February 2, 2020

Accepted: June 2, 2020

Published: June 18, 2020

Copyright: © 2020 Khoshnevis et al. This is an open access article distributed under the terms of the Creative Commons Attribution License, which permits unrestricted use, distribution, and reproduction in any medium, provided the original author and source are credited.

Data Availability Statement: All relevant data are within the paper and its Supporting Information files.

Funding: This work was supported by the BPifrance [ISI 2013–2018]. The funder provided support in the form of salaries for authors [Christophe Nennig, Lionel Marcon, Olivier Tillement, Hélène Gehan, Cédric Louis, Ilyes Zahi], and did have additional role in the study design, data collection and analysis, decision to publish, or

RESEARCH ARTICLE

Feasibility of intratumoral ¹⁶⁵Holmium siloxane delivery to induced U87 glioblastoma in a large animal model, the Yucatan minipig

Mehrdad Khoshnevis 1¹¹*, Claude Carozzo¹, Richard Brown 1¹², Manuel Bardiès², Catherine Bonnefont-Rebeix¹, Sara Belluco¹, Christophe Nennig³, Lionel Marcon⁴, Olivier Tillement⁴, Hélène Gehan⁵, Cédric Louis⁵, Ilyes Zahi⁶, Thierry Buronfosse⁷, Thierry Roger¹, Frédérique Ponce 1,8

- 1 ICE (Interactions Cellules Environnement), UPSP 2016.A104, VetAgro Sup, University of Lyon1, Marcy l'Etoile, France, 2 Inserm, UMR1037 CRCT, Toulouse, France, 3 EVEON, Montbonnot Saint Martin, France, 4 Institut Lumière Matière, LIMP CNPS 5306, LICEL, Campus Lyon Took, La Doug, Villeurbanne, France,
- 4 Institut Lumière Matière, UMR CNRS 5306, UCBL, Campus LyonTech—La Doua, Villeurbanne, France,
- 5 Nano-H SAS, Saint-Quentin Fallavier, France, 6 Advanced Accelerator Applications, Saint-Genis Pouilly, France, 7 Department of Endocrinology, VetAgro Sup, University of Lyon1, Marcy l'Etoile, France, 8 Clinical Oncology Unit, VetAgro Sup, University of Lyon1, Marcy l'Etoile, France
- ¤ Current address: Inserm, BrainTech Laboratory (U1205), Grenoble, France
- * dvm.khoshnevis@gmail.com

Abstract

Glioblastoma is the most aggressive primary brain tumor leading to death in most of patients. It comprises almost 50-55% of all gliomas with an incidence rate of 2-3 per 100,000. Despite its rarity, overall mortality of glioblastoma is comparable to the most frequent tumors. The current standard treatment combines surgical resection, radiotherapy and chemotherapy with temozolomide. In spite of this aggressive multimodality protocol, prognosis of glioblastoma is poor and the median survival remains about 12–14.5 months. In this regard, new therapeutic approaches should be developed to improve the life quality and survival time of the patient after the initial diagnosis. Before switching to clinical trials in humans, all innovative therapeutic methods must be studied first on a relevant animal model in preclinical settings. In this regard, we validated the feasibility of intratumoral delivery of a holmium (Ho) microparticle suspension to an induced U87 glioblastoma model. Among the different radioactive beta emitters, 166 Ho emits high-energy $\beta(-)$ radiation and low-energy γ radiation. β(-) radiation is an effective means for tumor destruction and y rays are well suited for imaging (SPECT) and consequent dosimetry. In addition, the paramagnetic Ho nucleus is a good asset to perform MRI imaging. In this study, five minipigs, implanted with our glioblastoma model were used to test the injectability of ¹⁶⁵Ho (stable) using a bespoke injector and needle. The suspension was produced in the form of Ho microparticles and injected inside the tumor by a technique known as microbrachytherapy using a stereotactic system. At the end of this trial, it was found that the ¹⁶⁵Ho suspension can be injected successfully inside the tumor with absence or minimal traces of Ho reflux after the injections. This injection technique and the use of the ¹⁶⁵Ho suspension needs to be further assessed with radioactive ¹⁶⁶Ho in future studies.

preparation of the manuscript. The specific roles of these authors are articulated in the 'author contributions' section.

Competing interests: This work was supported by the BPifrance [ISI 2013–2018]. The funder provided support in the form of salaries for authors [Christophe Nennig, Lionel Marcon, Olivier Tillement, Hélène Gehan, Cédric Louis, Ilyes Zahi], and did have additional role in the study design, data collection and analysis, decision to publish, or preparation of the manuscript. This does not alter our adherence to PLOS ONE policies on sharing data and materials.

Introduction

Glioblastoma (GB) is an inherently aggressive tumor and by far the most frequent and lethal malignant primary brain tumor in adults [1–4]. It constitutes almost 25% of all primary central nervous system (CNS) tumors and 50–55% of the malignant gliomas [5,6]. GB has a high incidence among all malignant brain tumors, with an estimation of 10,000–12,000 new cases per year [5,7,8]. GB incidence has increased during the past 20 years, mainly due to the improvement of imaging diagnosis, such as CT-scans and MRI [9,10]. GB develops into a highly invasive metastasis, mainly located in the CNS [11–14].

The standard treatments include surgery, radiotherapy (RT) and chemotherapy [5,14–16]. The gold-standard treatment protocol is a maximal surgical resection of the tumor, plus RT with concurrent and adjuvant medical chemotherapy, such as Temozolomide (TMZ) [5]. New treatments, such as immunotherapy, have emerged but results for these new modalities are not yet conclusive [14–17]. Unfortunately, GB is associated with an extremely poor prognosis [7,18,19] and patients are often confronted with a recurrence of the disease after a few months [2,15,20,21].

Today, in addition to surgery, RT is also the foundation of GB treatment [22–25]. During the 1970s, the dose-effect relationship in RT of GB was shown by Walker and colleagues [24,26]. They showed that radiation dose of 60 Gy was associated with increased survival-times in comparison with other doses and without significantly increased toxicity [27,28]. Dose escalation over 60 Gy resulted in increased toxicity without survival benefit [14,29]. Two main types of RT that are relevant to this research are 1) External beam radiation therapy (EBRT), such as 3DCRT, IMRT, VMAT and SRS, 2) brachytherapy (BT).

EBRT is a precise modality that directs a beam of radiation from outside the patient. This means that the radiation passes through healthy tissue before being delivered to the tumor and thus creates further non-desired destructive damages to them.

BT is defined as a short-distance treatment for malignant tumors. It consists of placing sealed radioactive sources inside or next to the tumor to deliver ionizing radiation into the area requiring treatment [30]. BT can use temporarily or permanently placed radioactive sources. Treatment can be carried out with the placement of radioactive seeds or even with the implantation of a balloon filled with radioactive elements. The balloon device gives some advantages, such as ease of use, although the treatment field is restricted to spherical contours. This constraint is solved by implanting the radioactive seed, but the dosimetry related to seed implants is usually more complex [31–33].

The radio-resistance of GB makes its treatment more difficult. Intratumoral hypoxia and the presence of microglia have an important role in the resistance to radiotherapy [34–38].

Nonetheless, adjuvant RT still has a key role in GB treatment with a significant survival benefit when compared with different chemotherapy protocols without RT [39–41]. Unfortunately, RT only delays but does not normally prevent recurrence, which usually occurs within 2 cm of the initial tumor site [5,39,42,43].

Further developments to radiotherapy-based treatments are required to improve the median survival of GB patients [24]. The desire to increase the irradiation of the tumor whilst sparing organs at risk (OARs) has led to the development of an extension of BT, known as microbrachytherapy. Instead of placing radioactive seeds as with BT, this technique uses microspheres or microparticles in suspension containing a highly concentrated radioactive agent. Since microbrachytherapy enables a higher specific activity into the tumor and better spares surrounding healthy tissue, it could be beneficial for patients, increasing overall survival and decreasing toxicity.

Experimental tests with this method can determine its efficacy with regards to the treatment of GB. However, before testing the efficacy of this new modality, a method of delivery and injection of radioactive microspheres must first be developed. Such methodology is proposed and discussed in this article.

Holmium (Ho) was selected because it has some advantages over other elements; 1) Ho is a highly paramagnetic isotope, suitable for MRI [44,45], 2) activated holmium (166 Ho) is easily obtained following neutron-activation thanks to an adequate neutron capture nuclear reaction known as "cross section" parameter, 3) 166 Ho has a short half-life 26.8 hours and decays rapidly to stable products, 4) 166 Ho deposes 90% of the energy within the range of 2.1 mm and remaining 10% within the range of 2.1–8.6 mm, suggesting that it can intensively irradiate inside the tumor only, whilst preserving the surrounding normal tissue, 5) 166 Ho emits highenergy (1840 MeV) β (-) radiation and low-energy (81 keV) γ radiation [46–49]. β (-) is an effective means for tumor cell destruction and γ can be used for post-treatment dosimetry and/or patient follow-up thanks to SPECT imaging.

In a previous study [50], injectability and preliminary acute toxicity of the non-radioactive and stable isotope of holmium (165 Ho) suspension were assessed after stereotactic injection in the brain of a healthy minipig. The use of 165 Ho allows testing the delivery methodology before adding the radioactive isotope, 166 Ho. It was demonstrated that 165 Ho suspension was suitable for intracerebral delivery and could potentially enable the delivery of high 166 Ho concentration to the site of action *via* stereotactic injection.

Because the density of GB tumors is different from healthy brain tissue, a second step was needed to evaluate and validate the administration of ¹⁶⁵Ho suspension inside GB tumors, before using the radioactive, ¹⁶⁶Ho. The use of ¹⁶⁵Ho as a stable isotope of Ho enables to overcome difficulties regarding the handling of radioactivity during this test, such as the necessity of radioprotection and the possibility of radioactive contamination. The aim of our study was to validate the intratumoral injectability of suspended microparticles containing ¹⁶⁵Ho on a Yucatan minipig GB model [7].

Materials and methods

Ethics statement

The experiments were conducted in agreement with the French Ministry of Scientific Research (2015052012034148 v1) and approved by the VetAgro Sup Ethical Committee (1522 V2). All aspects of care and use of the animals, including surgical procedures and pain assessment were carried out and monitored in compliance with French regulations (transposition of Directive 2010/63/EU) and the local Animal Welfare Body.

Animals

Yucatan minipig was used as a GB model for this study. Five minipigs, between 3–4 months old, both male and female, each weighing about 10 kg, were obtained from INRA Saint-Gilles, France and were moved to the preclinical platform of VetAgro Sup named Claude Bourgelat Institute in Marcy l'Etoile, France. All minipigs were identified by ear tag with an individual number. An acclimatization period of 7–10 days was allowed to reduce the transportation stress and to check any congenital or infectious diseases before administration of the immunosuppressive treatment. Environment-enrichment devices, such as plastic balls and toys were also provided. The minipigs were monitored 3 times each day. Daily examinations of the animals were performed by a veterinarian. Any focal infection was a criterion for exclusion from the study. Once per week, blood samples were collected from the pigs to analysis their blood parameters. The maintenance conditions of the minipigs were as follows: temperature = 19°C

(\pm 2°C), humidity >35% and ventilation 10 times/hour. The feed was provided by the breeder, with an intake of 350–400 g/day/animal (adjusted according to growth). All the animals had unlimited access to water with nipple drinkers installed inside the cage. Their efficiency was tested every day.

U87 cells preparation

U87 cells were chosen for development of GB in Yucatan minipig because they were used in previous studies on Landrace pigs and Yucatan minipigs [7,51]. Cells were obtained from the American Type Culture Collection (U-87 MG, ATCC® HTB-14 $^{\text{TM}}$, LGC Standards, Molsheim, France). Regarding the ATCC product sheet, mycoplasma contamination was eliminated in September 1975 [52]. For inoculation of U87 cells in each subject, U87 cells were plated in 2 T175 tissue culture flasks with a density of $0.8-1.2\times10^6$ cells per flask. Cells were grown in Minimum Essential Media (MEM) medium supplemented with 10% fetal calf serum, 100 U/ml penicillin, 100 µg/ml streptomycin, 2 mM l-Glutamine and 0.25% g/mL amphotericin B. Cells were maintained at 37°C in a humidified CO2 (5%) atmosphere, and the medium was changed every 3 days. A week later, cells from these flasks were trypsinized with 0.25% trypsin-EDTA and then 35–50 \times 10 6 cells per flask were harvested. Cells were washed twice in PBS before being pelleted 4 min at 3000 g in a 2 ml Eppendorf vial just before the inoculations. The final cell concentration in each Eppendorf vial was about 1.7×10^6 cells/10µl. For each subject, 40 µl and 20 µl of the cells pellet were drawn up into the syringe and injected into the right and left hemisphere, respectively.

Holmium

 $^{165}\mbox{Ho}$ siloxane particles with a high $^{165}\mbox{Ho}$ content suitable for microbrachytherapy of brain cancer were used (Nano-H SAS, Saint-Quentin Fallavier, France). For the preparation of $^{165}\mbox{Ho}$ siloxane particles, nanostructured $\mbox{Ho}_2\mbox{O}_3$ precursor (0.397 mol) was slurried and refluxed in 1.5 L ethanol together with acetic acid (0.262 mol) and Si-EDTA (0.05 mol). It was allowed to cool down to ambient temperature and then transferred into 200 mL plastic centrifuge bottles. Particles were washed in ethanol twice by centrifugation cycles of 10 minutes at 4100 rpm and then resuspended in 160 mL mQ water. Particle size was homogenized by stirring the suspension for 4 days at 30 °C. The objective was to create about 400 nm particles with high $^{165}\mbox{Ho}$ content. In this study, the particle size was 470 nm, as measured by Dynamic Light Scattering (DLS). The concentration of dry matter in the suspension was 550 \pm 50 g/L and the suspension had an Ho content of 28%. This value will potentially enable the delivery of a high absorbed dose to tumor cells in case of administration of activated suspension. Density of the final $^{165}\mbox{Ho}$ siloxane suspension was 1.38 g/ml, measured in triplicate at 25 °C by weighing 1 ml of suspension.

Stereotactic frame

A large animal stereotactic frame (RWD 68901) was selected for intracerebral inoculation of tumoral cells and intratumoral injections of Ho. The frame and its manipulator can be used for neuroscience experiments on most large laboratory animals. This system enables the neurosurgeon to perform precise injections directly into targeted tissue. The location of the injection is obtained with a pre-operative CT-Scan.

Preclinical injection system

The prototype injection system was developed by EVEON (Fig 1). It was designed to inject a controlled dose of radioactive Ho suspension distributed over the full volume of the tumor of large animals with unresectable brain cancers. Tumors could be between 1 and 3 cm in diameter. Larger brain tumors can be treated but, due to the mechanical specification of the injector, they would therefore have to be considered as several tumors of the size defined above. The main components of the injection system include: 1) Injector: reusable equipment used to manage the injection of a defined quantity of radioactive microparticles suspension, 2) Injector control software used to manage the injection parameters, such as injection volume, number of injections per tumor and the injection flow rate, 3) injection needle: contains a needle guide with a needle inside, used to move and access into different parts of the tumor and deliver the Ho suspension (attached to the stereotactic frame for aligning the injection needle on the planned trajectory), 4) prefilled suspension capsules: protected containers holding a volume of radioactive microparticles, 5) disposable fluidic cassette: dedicated disposable fluidic circuit controlled by the injector equipment that transfers the suspension from prefilled capsules to the injection needle. This cassette is composed of three main elements: (a) a distributor that circulates the suspension to different parts of the fluidic circuit of the injector, (b) a plunger that drives the suspension outside the capsules, (c) a connection tube that transfers the suspension from the distributor located in the injector to the injection needle. The injection technique consists of using the stereotactic frame to manually deploy the injection needle at a given position in the tumor. This trajectory is established by a cartography based on a 3D scanner. The Ho suspension is then automatically injected by the software. The injection command is executed via the injector control software or a surgeon-activated footswitch. This command sends an instantaneous signal, which actuates the injector pump and valves allowing the suspension to be sent to the tip of the needle and thus injected with predefined unit volume and flowrate. This operation was then repeated for all injections, without ever removing the injection needle from the tumor. In this way, there was only one penetration of needle guide into the tumor and several injections were done when the needle was out of the needle guide and inside the tumor.

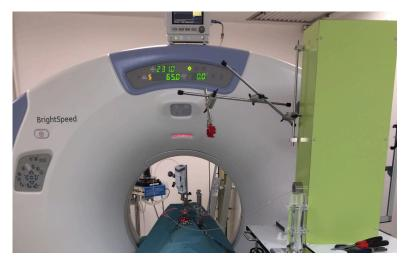

Fig 1. Preclinical injection system developed by EVEON. The injector is located beside the operation table in CT room. The injection needle is connected to the injector through a connection tube to transfer the Ho suspension from the injector to the needle.

https://doi.org/10.1371/journal.pone.0234772.g001

Treatment planning

As with all forms of modern RT, treatment planning (TP) is required to sufficiently irradiate the tumoral zone without over-irradiating surrounding healthy tissue. The main objectives of the TP were the tumor coverage by delivering at least 95% of the target absorbed dose, 100 Gy, to at least 95% of the tumoral volume. This coverage is ensured by the injection trajectory, the injection volume and the number of injections while minimizing this number as much as possible. The number of injections therefore depends on the shape and size of the tumors. In tumor coverage, what would matter is a beta-radiation coverage beyond a certain energy deposition threshold. More information on the bespoke microbrachytherapy TP process can be found in Brown *et al.*[53].

In the first four minipigs, the TP was first performed based on CT-scans that were acquired 10 days after the implantation (D10), meaning 4 days before the injection. But in pig n° 3 and 4, TP was modified to account for changes to the tumor depth and diameter, based on the preoperative CT-scan acquired at day 14 post-implantation (D14), 30 minutes before the treatment. This modification was required because of a rapid increase in tumor volume and change in tumor coordinates between D10 and D14. In the fifth minipig, TP was performed directly on a CT scan that was acquired as close to the treatment as possible, 30 minutes before the ¹⁶⁵Ho injection, at D14 (Table 1). Performing the CT-scan as close to the treatment as possible meant that the planning was performed with the most up-to-date information regarding the tumor's size, shape and position.

For the CT-acquisition, contrast product was used to easily differentiate the tumor from healthy tissue. Tumor segmentation was then performed with the open-source software, 3D Slicer. Once segmentation had been completed, TP was performed with the optimization algorithm, the non-dominated sorting genetic algorithm II [54]. The volume of each injection, known as a unit of treatment (UoT) was fixed at 5 μ l, except in the right tumor of pig n° 5, which was fixed at 9 μ l to decrease the number of injections and reduce the duration of surgery (Table 1).

Immunosuppression

An immunosuppressive therapy of the animals is mandatory to reduce the risk of rejection of grafted cells during the study. According to our previous studies on development of GB in Yucatan minipig and in Landrace pig, an immunosuppressive therapy was standardized for porcine glioma model [7,51]. In this way, cyclosporine (25 mg/kg; Neoral[®] 100 mg/ml) was administered orally, twice a day. This treatment continued each day until the minipigs were euthanized. To increase the probability of tumor development, the blood level of cyclosporine was kept above 1000 ng/ml. Blood samples were taken once a week to monitor the amount of cyclosporine in the serum.

Table 1. Different injection parameters for each minipig.

Pig number	1	2	3	4	5
Volume of unit of treatment (UoT) (μl)	5	5	5	5	5 and 9 ^a
Injection rate (μl/min)	20	20	50	50	50
Treatment planning CT acquisition	D10	D10	D10 ^b	D10 ^c	D14

 $[^]a\!\!:$ In pig n° 5, treatment unit was 5 μl in left and 9 μl in right tumor.

https://doi.org/10.1371/journal.pone.0234772.t001

^{b, c}: Treatment planning was modified on the day of Ho injections based on pre-operative CT-scan (D14)

Cell implantation and intratumoral injection of ¹⁶⁵Ho

Tumors were implanted bilaterally to increase the number of tumors per animal and, consequently, to decrease (for ethical concerns) the number of enrolled animals. The tumoral cell implantation and its surgical procedure were performed as previously described [7]. All the surgeries were performed under general anesthesia. Minipigs were pre-medicated with an intramuscular (IM) injection of azaperone (Stresnil®) and atropine sulfate. After 15–20 min, the anesthesia was induced by IM injection of Tiletamine + Zolazepam (Zoletil® 100). An isotonic solution was continuously administered through a catheter. Under orotracheal intubation, the sedation was maintained by inhalation of isoflurane 2% in Oxygen. The animals were given the analgesic: morphine hydrochloride (Aguettant®) and antibiotic treatments: Amoxicillin + Clavulanic acid (Augmentin[®]) before starting the surgery. During the operation, the functionality of the cardio-respiratory system was monitored. In the case of showing any sign of pain, morphine was administered throughout the intervention. After the surgery, the animal was transferred to the recovery room for post-operative monitoring. A pain reliever was supplied via a Fentanyl patch 25 µg/h. Prophylactic antibiotic (Kesium®) was administered until 6 days after the surgery. Intratumoral injections of ¹⁶⁵Ho were performed on five minipigs. The injections took place fourteen days after the tumor cells implantation (D14) in which the tumor size was between 1.5 and 3 cm. In the operating room, the preclinical injection system was placed near to the animal and connected to the preclinical software. A few minutes before starting the injections, the Ho suspension was vortexed for one minute to ensure homogeneity. Then, a dedicated capsule was filled with the prepared suspension. It was placed in a specific capsule support and mounted into the injection system. The injection needle was installed in the stereotactic frame before penetrating in the brain and accessing the tumor. To access the holes that had been created for tumoral cell implantation, the incision was done exactly on the sutured line. The fatty tissue, which was placed in the holes to prevent the formation of scar tissue, was removed. According to the tumor position as determined by the pre-operative CT images (described in the following section), the needle guide was inserted into the brain. While the needle guide was inside the tumor, several UoT were injected in different sites using the coordinates given by treatment planner. The number of injections varied between tumors.

During the development of this procedure, injection parameters were optimized. For this reason, parameters were gradually changed throughout the experiment, as this study is conducted into the optimal injection configuration for microbrachytherapy. This allowed for the perfection of intratumoral administration methodologies.

In the first two minipigs, the injection rate was $20\mu l/min$. This was then increased to $50\mu l/min$ in the remaining three minipigs to reduce operation duration (Table 1). For the last minipig (n° 5), the injection timing was modified in the injector control software by adding 5 seconds idle time after the injection command execution. This idle time is the delay between the actuation of the injector pump/valves and the moment when the Ho suspension starts to flow from the needle tip. This additional timing step was found to improve the function of injector in terms of completing the injection before withdrawing the needle. This idle time was automatically considered by the software, before each injection.

CT-scan imaging

An anatomical CT-Scanner (GE BrightSpeed 16) was used at Voxcan (Marcy l'Etoile, France) to perform the CT acquisitions. Images were acquired under a standard protocol with a tube voltage of 140kV and a tube current of 150 mA. Voxel sizes for imaging were 0.391 mm, with a slice thickness of 0.625 mm, describing a field of view of 25 cm diameter centered on the pig's

head. The minipigs were under general anesthesia and positioned at ventral decubitus during all CT acquisitions.

On the day of cell implantation (D0), a pre-operative CT was performed just before starting the surgery, to evaluate the skull thickness and to assess the risk of any congenital problems in the brain. After the cell implantation, tumor growth was assessed with imaging on days 7, 10 and 14. To evaluate the tumor volume, a manual segmentation was performed around the tumor using version 9.2 of the Avizo software (Thermo Fisher). The segmentation was performed only on few slides and an interpolation procedure was then performed in order to obtain a Region Of Interest (ROI) around all the tumor. Using this ROI, the tumor volume was calculated in mm³, again with Avizo v 9.2. The day of ¹⁶⁵Ho injection (D14), pre- and post-operative CT acquisitions were performed. Pre-operative CT was done to obtain the coordinates of the tumor which are necessary for preparing the TP and finding the location of injections inside the tumor. Post-operative CT was acquired to observe the distribution of injected Ho inside the tumor. The injected ¹⁶⁵Ho distribution was visible through CT-scan imaging thanks to the high relative density of Ho compared to normal tissue and bone. Ho CT-scan calibration curve were determined prior to the study.

In two minipigs (n° 1 and 2) that were not euthanized directly after the post-operative CT (as described in the following section), the evolution of the injected Ho was studied by performing CT-scans at days 1 and 3 post-injection. In these minipigs, a manual segmentation of injected microparticles images was performed after each post-operative CT-acquisition. In this fashion, the movement and distribution of ¹⁶⁵Ho could be studied over time.

Euthanasia

Three minipigs (n° 3, 4, 5) were euthanized on the day of Ho injection (D14) and two (n° 1, 2) were sacrificed 3 days later at D17, after the last CT imaging to observe the distribution of Ho on macroscopic and histological samples over time. 3 days was chosen because the half-life of ¹⁶⁶Ho is 26.8 hours so after this period the ¹⁶⁶Ho will have released most of its radioactive energy. After about 3 half-lives, it remains only one eight of the original Ho. At the end of radiological acquisitions, while the animal was still under anesthesia, 30 ml of pentobarbital (Dolethal®) 200 mg/ml was administered intracardially. This results in an immediate and painless death.

Histology

Histological analysis was planned to confirm the CT-scan findings. After sacrificing the minipigs, the brain was quickly removed and the tumors were fixed in 4% formalin. Fixed samples were processed and embedded in paraffin. One 4 μ m section was stained with hematoxylin and eosin and histologically examined.

Results

Tumor growth

For the intratumoral injection of ¹⁶⁵Ho, five minipigs were implanted with the U87 human cell line. In all animals, the subsequent CT-acquisitions after GB inoculation demonstrated tumor development in both hemispheres at the injection site in corpus striatum (Fig 2). Following the implantations, the whole-blood concentration of cyclosporine in all minipigs was above 1000 ng/ml, which prevented tumor rejection over the tumor development period. In this time, no infections or neurologic symptoms were observed. The tumor diameter at the day of Ho injection (D14) was between 1 and 1.5 cm.

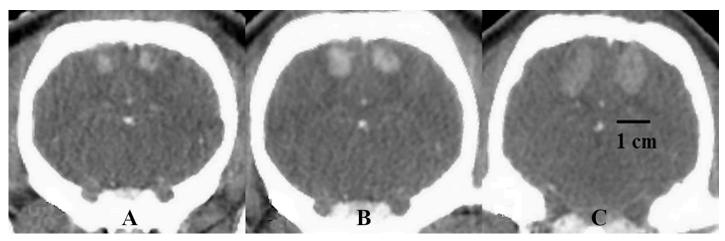

Fig 2. U87 GB tumor growth over time. A) Tumor size approximately 3 mm, 7 days after implantation, (B) tumor size approximately 7 mm, 10 days after implantation, (C) tumor size approximately 13 mm, 14 days after implantation, before ¹⁶⁵Ho injection.

Intratumoral stereotactic injection of ¹⁶⁵Ho

The intratumoral injectability of the 165 Ho siloxane suspension was tested in preclinical studies with the minipig (Yucatan) GB model. The number of injections per tumor was computed using the tumor size and shape as input parameters (Table 2). Some parameters were modified in the injection system and TP during the test on these five animals to improve injection control and optimize the results of the intratumoral administration of the 165 Ho. The injection rate was increased to 50μ l/min in pigs 3, 4 and 5 in order to reduce operation time. After intratumoral injection of the 165 Ho suspension, backflow was observed in the holes. This occurred after withdrawing the needle. In the first two minipigs, and especially in the left tumor of pig n $^{\circ}$ 1, the backflow volume was bigger than all the others. In pig n $^{\circ}$ 3 and 4, the backflow volume was smaller, despite increasing the injection rate to 50μ l/min. In pig n $^{\circ}$ 5, in which the injection timing was optimized, the quantity of Ho outside the right tumor following the 15 injections of 9μ l (Table 2) (S1 Table) was nearly eliminated. After the minipigs were sacrificed and the tumors were removed, injected Ho was observed inside all the tumors (Fig 3). Macroscopically, there was no evidence of severe hemorrhage due to the needle penetration for 165 Ho injection (Fig 3).

CT imaging and distribution of Ho microparticles

CT images were acquired during the tumor growth period, as well as before and after Ho injections. Before injections of 165 Ho, all the tumors displayed a slight increase in density compared to the surrounding cerebral paranchyma, with clear boundaries and a plurilobed form. There was no hemorrhage after cell implantation and a homogenous marking of the tumor. In pig n° 3 and 4, a significant tumor growth (4-5mm) was observed from the day of TP preparation

Table 2. Tumor volume (mm³), measured based on CT-acquisition at day 14. The number of injections per tumor was different depending on both tumor shape and size.

Pig	1		2		3		4		5	
	Left	Right	Left	Right	Left	Right	Left	Right	Left	Right
Tumor volume (D14) mm ³	992.8	1013.9	1115.4	2019.0	966.0	878.7	758.6	797.1	871.6	2035.7
N° of injections/ tumor	10	9	10	15	8	8	6	5	8	15

https://doi.org/10.1371/journal.pone.0234772.t002

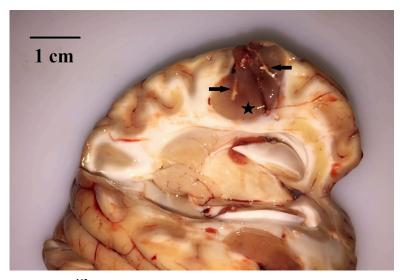

Fig 3. Injected ¹⁶⁵**Ho inside the tumor.** Sagittal section of the right hemisphere. A tumor (asterisk) is present in the temporal lobe, growing from the brain surface into the gray matter and invading the white matter. White Ho suspension streaks (black arrows) are visible inside the tumor.

(D10) and the day of Ho injection (D14) (Fig 4A and 4B), which resulted in a modification of the TP.

According to the post-operative CT-scans, the 165 Ho suspension was successfully injected intratumorally in all five animals, especially in the last minipig. In the left tumor of pig n° 1 and both tumors in pig n° 2 (Fig 4G), the suspension was located towards the periphery of the tumor. In pig n° 3, 4 and 5, Ho was successfully injected in the desired sites (Fig 4C, 4D, 4E and 4F).

In the two minipigs (n° 1 and 2) with continued observation at days 1 and 3 post-injection, CT imaging showed that the Ho suspension was localized and retained at the site of injection (Fig 4H and 4I). The corresponding volume of the Ho distribution inside the tumor over time is presented in Fig 5.

Histology

In all the examined samples, the tumor was well delimited, not encapsulated and highly cellular. It was composed of bundles of polygonal to spindle shaped cells in a scant fibrovascular stroma. Cells were moderate to large in size, with no evident cellular borders. Nucleo-cytoplasmic ratio was moderate; the cytoplasm was eosinophilic and the nucleus was round to irregular, centrally located, with a motted chromatin and 1 to 2 nucleoli. Anisocytosis and anisokaryosis were moderate to severe; some multinucleated cells and megalocytes were visible. Mitoses were up to 10 per high power field (400X), corresponding to a 2.37 mm² surface. Small foci of necrosis were present. A moderate number of lymphocytes and plasma cells were present around the tumor. Pigs n° 3, 4 and 5 exhibited a moderate amount of intravascular and perivascular inflammatory cells (mainly lymphocytes, less plasma cells) within the tumor; inflammatory cells were also present around it. Refrangent, lightly brown-gold, polygonal crystals consistent with Ho, were detected in all pigs. In pig n° 1 and 2 they were present on the superficial part of the tumor, while in pigs n° 3, 4 and 5, they were located in intra-tumoral cavities.

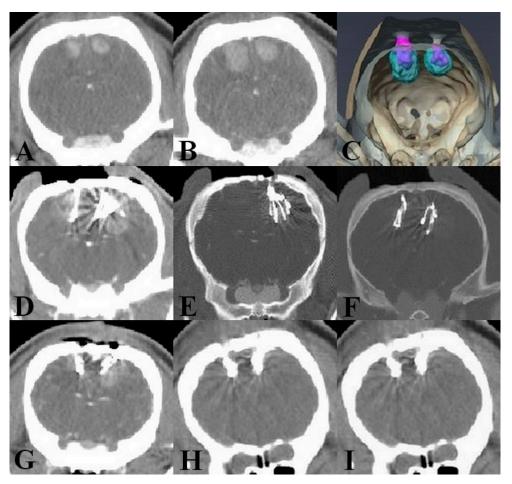

Fig 4. The position of Ho after the injection. (A, B) Significant tumor growth from the day of TP preparation (D10) and the day of Ho injection (D14), (C) 3D image of the injected Ho inside the tumor in pig n° 3, (D,E,F) Pig n° 5, injected Ho inside the tumor. In images E and F, the brightness is decreased to highlight volumes that receive higher concentrations of Ho, (G) Pig n° 2, injected Ho is a little in the periphery of the tumor, CT acquired at D14, (H,I) Pig n° 1, injected Ho has remained in the injection site, CT acquired 1 and 3 days after ¹⁶⁵Ho injection.

Histologically, Ho crystals were present in cavities inside the tumor (Fig 6). Mild microhemorrhage was occasionally observed in some samples.

Discussion

In this experiment, the feasibility of intratumoral injection of ¹⁶⁵Ho suspension was tested in Yucatan GB model.

The main pitfall of the intratumoral delivery route of anticancer agents is leakage of the injected material [55,56]. Rodent brains are lissencephalic, meaning that their brains do not contain sulci causing improvement in the drug delivery in animal experiments [57,58]. This explains why many successful treatment methods applied in rodent models fail in the human clinical phase [59]. For this reason, the Yucatan minipig was chosen as a GB model, because of the similarity with humans. Also, the minipig's brain size makes it an appropriate model for the development and improvement of new therapeutic devices that can be designed directly at the human scale [7,51]. Following the histology of implanted tumors (Fig 6) as described in the previous study [7], tumors presented the same features as described by Jacobs *et al.* with

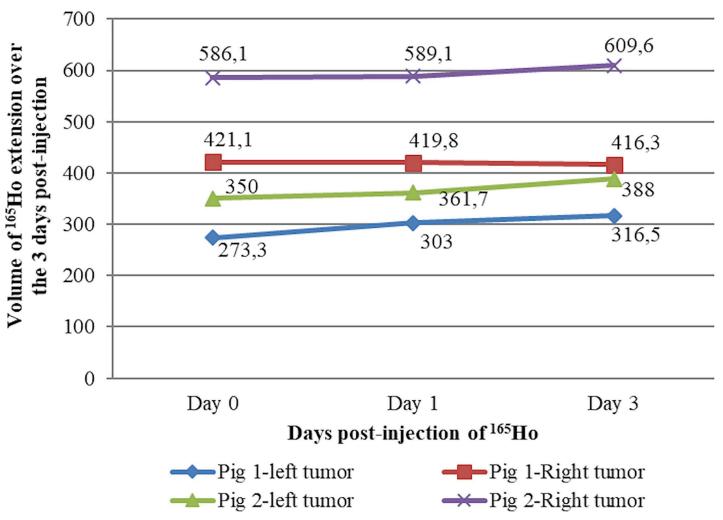

Fig 5. Volume (mm³) of distributed Ho over the 3 days post-injection (pigs n°1 and 2). Based on CT-acquisitions performed at days 0, 1 and 3 post-injection.

the U87 rodent model [60]. Tumors were not capsulated but a clear demarcation with the normal parenchyma was present. The tumor presented small to moderate areas of hypoxic

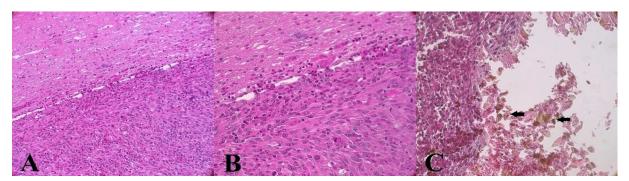

Fig 6. Microscopic findings of U87 tumor and injected ¹⁶⁵Ho. (A) The tumor is well delimited from the adjacent parenchyma, (B) it is highly cellular, and composed of polygonal to spindle cells. (C) Photo is taken without the condenser, to better show Ho crystals. Ho is visible within the tumor as lightly brown-gold, polygonal crystals (array).

https://doi.org/10.1371/journal.pone.0234772.g006

necrosis, lined by cells in palisade, as described by Candolfi *et al.*[61]. As with the rodent model, no glomeruloid vascular proliferation was observed [60,61]. Blood vessels were present, but they were neither hyperplastic, nor were there as many as reported by Candolfi *et al.* [61].

As described, GB remains an incurable disease in spite of all efforts made to improve current therapeutic methods [49,62]. BT is used increasingly in treatment of cerebral glioma, because it decreases side effects of other radiotherapy modalities due to irradiation of normal tissue around the tumor [49,63,64]. But in BT, a complicated surgery is needed to insert and fix the radioactive source in cerebral tumors. This can cause some secondary effects and even aggravate the neurological symptoms of the patients [33,65]. A way to overcome this issue could be the microbrachythepray method which consists of injecting a microscopic radioactive source, formulated as a suspension, directly into the tumor. In this context, the main issue is that liquid radioactive sources will potentially gelatinize and dwell in the injection area after a certain period.

In our study, ¹⁶⁵Ho siloxane was used to test the feasibility of the intratumoral injection procedure and rectify any potential problems that might occur before advancing to future studies using the radioactive, therapeutic version, ¹⁶⁶Ho. This source is an attractive therapeutic radionuclide due to its reasonable half-life (26.8 h), low-energy gamma ray, which is useful for imaging, and high-energy beta suitable for treatment. The advantage is that the β (-) particles have a limited penetration range in the tissue. This results in toxic irradiation of the tumor and minimal irradiation of the healthy tissue [48]. The use of Ho on cancer cells has been demonstrated in several studies. Lee et al. showed the radionecrosis of hepatoma, transplanted subcutaneously in the nude mouse, after an intratumoral injection of ¹⁶⁶Ho [66]. Bult et al. have concluded that intratumoral injections of 166Ho Acetylacetonate Microspheres in the orthotopic mouse model of renal cancer stopped tumor growth [67]. In addition, powerful multimodal imaging opportunities such as MRI and SPECT are possible with Ho [44,45,67]. Huh et al. have reported that ¹⁶⁶Ho can be used for the treatment of malignant glioma when injected at the appropriate dose. This suggestion was based on the results of their study on the therapeutic effects of the ¹⁶⁶Ho chitosan complex on the malignant cerebral tumor model of rats [49].

In ideal conditions, the injected Ho suspension should be retained for an extended period of time to avoid its diffusion outside the tumor and also to minimize the reflux after injection [53]. In our case, Ho suspension was successfully delivered inside the tumor. As can be seen in Fig 4H and 4I, from the CT-scans of the two first minipigs 1- and 3-days post-injection, it was demonstrated that ¹⁶⁵Ho siloxane is well circumscribed inside the tumor. Also, in Fig 5 the post-injection volume of ¹⁶⁵Ho extension confirm that in each tumor, there was little change in the Ho distribution volume over the 3 days (S1 Fig). This is a very important point for the prevention of damage to the normal brain tissue. Suzuki *et al.* have reported that after intrahepatic administration of ¹⁶⁶Ho in rats, most of the administered radioactivity was retained at the administration site for over 72 hours [68]. In Fig 5, the variation in distribution of ¹⁶⁵Ho in left and right tumor relates to the difference in number of injections per tumor according to the TP (Table 2) (S1 Table). This explains the difference in initial injected volumes for pig n° 2 (350 and 586.1 mm³ for the left and right hemispheres, respectively).

In pig n° 1, a similar number of injections was used in the left and right tumor ($\underline{\text{Table 2}}$), yet Fig 5 shows that the initial volume of ^{165}Ho in the left and right hemispheres was 273.3 and 421.1 mm³, respectively. We attribute this difference to the presence of a significant reflux in the left tumor.

As shown in CT-imaging (Fig 4G) and histology of pigs n° 1 and 2, the 165 Ho suspension was injected superficially, in the periphery of the tumor. The decreased accuracy in these 2 minipigs could be due to the tumor growth and movement during 4-day interval between

preparing TP (based on the CT-scan at D10) and the Ho injection (D14). Given that ¹⁶⁶Ho deposes 90% of the energy within the range of 2.1 mm and the majority of the remaining 10% in range of 2.1–8.6 mm [48–50,68], the injections in periphery of the tumor would not have been able to irradiate the totality of the targeted volume, reducing the efficacy of this treatment method.

In pig n° 3 and 4, the results were considerably better because the TPs were modified based on the pre-operative CT-scans (D14). For the pig n° 5, injected using TP that was produced using CT images taken as late as possible, the most successful positioning and distribution of Ho inside the tumor was observed. These results highlight the importance of real-time TP for this treatment method. In this case, anatomical accuracy would be improved, increasing protection of the healthy tissue and better targeting and covering of the tumoral tissue.

Furthermore, during the tests on the five minipigs, the main issue encountered was the backflow of Ho after withdrawing the needle, which sometimes even reached the holes that were drilled in the minipigs' skulls to implant the tumors. In the treatment phase using ¹⁶⁶Ho, a non-negligible presence of reflux would introduce the possibility of radioactive contamination. This showed the importance of using ¹⁶⁵Ho as a non-radioactive isotope at this step.

Also, through the presence of reflux, there would be a risk that sufficient irradiation of the tumor would not be achieved if some of the radioactive products were no longer located within the tumor. Using the real-time TP had a relative effect on diminution of ¹⁶⁵Ho backflow as it was observed in minipig n° 3 and 4 after modifying the TP just before the injections and in minipig n° 5 which was injected applying TP based on CT images that were acquired 30 minutes before the ¹⁶⁵Ho injection. In this condition, suspension is injected correctly in depth of tumor causing reduction in risk of backflow. Also, it was found that the rest time (5 seconds idle time) of the injector before injecting each UoT had an important effect on reflux volume. This means that by adding the idle time needed for the injector before each injection, the volume of refluxed suspension can be significantly reduced. In this condition, the UoT is injected completely before withdrawing the needle and consequently well circumscribed in the injection point. With this technique, reflux in the last minipig (n° 5) was eliminated, despite increasing the flow rate to decrease the operation duration.

In addition, as can be seen in Fig 6, no evidence of severe hemorrhage was observed on the histological slides of the removed tumors. This means that the injection needle is compatible for intratumoral injection of ¹⁶⁵Ho siloxane with as low risk as possible in brain damage.

In terms of fitting into the current standard care of GB, at this time this microbrachytherapy treatment is foreseen in cases of unresectable tumors and in particular for recurrent GB. In our study, the methodology has not been considered in combination with Temozolomide or after maximum safe resection of the tumor.

Further research into the combination of this method with other GB therapeutic techniques is needed

In this study, some limitations must be taken into consideration. Firstly, it was the first time that our injection system was used for the intratumoral injection of Ho during a surgery in a large animal GB model. Throughout this study, it was inevitable that some injection parameters would change in order to optimize the injection procedure and reduce as much as possible the risks linked to radioactive ¹⁶⁶Ho use. In this condition, the repeated use of optimized parameters would have been extremely useful to show the consistency of the results, but we had ethical concerns in increasing the number of animals at this step of the project. Secondly, we were also limited by the number of pigs needed to evaluate the volume of ¹⁶⁵Ho extension over a longer period of time and collect histological samples at many different timepoints.

Conclusion

Through this proof of concept study on the feasibility of stereotactic multi-injection of ¹⁶⁵Ho siloxane inside the tumor, it was demonstrated that ¹⁶⁵Ho suspensions can be injected successfully inside the tumor with minimal or no Ho reflux after the injections. This injection technique, as well as the ¹⁶⁵Ho siloxane suspension, needs to be evaluated using radioactive ¹⁶⁶Ho. Before that, it was important to use ¹⁶⁵Ho to minimize the risk of radioactive contamination during the ¹⁶⁶Ho injections inside the tumors. The final step will be the evaluation of treatment efficacy using radioactive ¹⁶⁶Ho, as microbrachytherapy, in Yucatan GB model.

Supporting information

S1 Table. Total injected volume (μ l) in each tumor at day 14. The total injected volume was calculated based on volume of UoT and number of injections per tumor, depending on tumor shape and size.

(DOCX)

S1 Fig. Change in Ho distribution volume over the 3 days. (TIFF)

Author Contributions

Conceptualization: Manuel Bardiès, Sara Belluco, Christophe Nennig, Olivier Tillement, Hélène Gehan, Cédric Louis, Ilyes Zahi, Thierry Roger.

Data curation: Catherine Bonnefont-Rebeix, Lionel Marcon, Ilyes Zahi.

Formal analysis: Mehrdad Khoshnevis, Sara Belluco, Frédérique Ponce.

Funding acquisition: Frédérique Ponce.

Investigation: Richard Brown, Thierry Buronfosse.

Methodology: Mehrdad Khoshnevis, Richard Brown, Manuel Bardiès, Catherine Bonnefont-Rebeix, Christophe Nennig, Olivier Tillement, Hélène Gehan, Cédric Louis, Ilyes Zahi, Thierry Buronfosse.

Project administration: Claude Carozzo, Sara Belluco, Thierry Roger, Frédérique Ponce.

Supervision: Frédérique Ponce.

Validation: Mehrdad Khoshnevis, Claude Carozzo, Sara Belluco, Thierry Buronfosse, Thierry Roger, Frédérique Ponce.

Writing - original draft: Mehrdad Khoshnevis.

Writing – review & editing: Mehrdad Khoshnevis, Richard Brown, Sara Belluco, Lionel Marcon, Ilyes Zahi, Frédérique Ponce.

References

- Gilbert MR, Wang M, Aldape KD, Stupp R, Hegi ME, Jaeckle KA, et al. Dose-dense temozolomide for newly diagnosed glioblastoma: a randomized phase III clinical trial. J Clin Oncol. 2013 Nov 10; 31 (32):4085–91. https://doi.org/10.1200/JCO.2013.49.6968 PMID: 24101040
- Stupp R, Mason WP, van den Bent MJ, Weller M, Fisher B, Taphoorn MJB, et al. Radiotherapy plus Concomitant and Adjuvant Temozolomide for Glioblastoma. N Engl J Med. 2005 Mar 10; 352(10):987– 96. https://doi.org/10.1056/NEJMoa043330 PMID: 15758009

- van Tellingen O, Yetkin-Arik B, de Gooijer MC, Wesseling P, Wurdinger T, de Vries HE. Overcoming the blood–brain tumor barrier for effective glioblastoma treatment. Drug Resist Updat. 2015 Mar; 19:1– 12. https://doi.org/10.1016/j.drup.2015.02.002 PMID: 25791797
- 4. Weathers SP, Gilbert MR. Advances in treating glioblastoma. F1000Prime Rep. 2014 Jun 2; 6.
- Alifieris C, Trafalis DT. Glioblastoma multiforme: Pathogenesis and treatment. Pharmacol Ther. 2015 Aug; 152:63–82. https://doi.org/10.1016/j.pharmthera.2015.05.005 PMID: 25944528
- Allahdini F-, Amirjamshidi A, Reza-Zarei M, Abdollahi M. Evaluating the prognostic factors effective on the outcome of patients with glioblastoma multiformis: does maximal resection of the tumor lengthen the median survival? World Neurosurg. 2010 Feb 1; 73(2):128–34. https://doi.org/10.1016/j.wneu.2009.06.001 PMID: 20860940
- Khoshnevis M, Carozzo C, Bonnefont-Rebeix C, Belluco S, Leveneur O, Chuzel T, et al. Development
 of induced glioblastoma by implantation of a human xenograft in Yucatan minipig as a large animal
 model. J Neurosci Methods. 2017 Apr 15; 282:61–8. https://doi.org/10.1016/j.jneumeth.2017.03.007
 PMID: 28284687
- Hottinger AF, Stupp R, Homicsko K. Standards of care and novel approaches in the management of glioblastoma multiforme. Chin J Cancer. 2014 Jan; 33(1):32–9. https://doi.org/10.5732/cjc.013.10207
 PMID: 24384238
- 9. Davis ME. Glioblastoma: Overview of Disease and Treatment. Clin J Oncol Nurs. 2016; 20(5):S2.
- Fisher JL, Schwartzbaum JA, Wrensch M, Wiemels JL. Epidemiology of Brain Tumors. Neurol Clin. 2007 Nov 1; 25(4):867–90. https://doi.org/10.1016/j.ncl.2007.07.002 PMID: 17964019
- Krex D, Klink B, Hartmann C, von Deimling A, Pietsch T, Simon M, et al. Long-term survival with glioblastoma multiforme. Brain. 2007 Oct 1; 130(10):2596–606.
- Omuro A, DeAngelis LM. Glioblastoma and Other Malignant Gliomas. JAMA. 2013 Nov 6; 310 (17):1842. https://doi.org/10.1001/jama.2013.280319 PMID: 24193082
- Bølge Tysnes B, Mahesparan R. Biological Mechanisms of Glioma Invasion and Potential Therapeutic Targets. J Neurooncol. 2001; 53(2):129–47. https://doi.org/10.1023/a:1012249216117 PMID: 11716066
- Urbanska K, Sokolowska J, Szmidt M, Sysa P. Glioblastoma multiforme—An overview. Wspolczesna Onkol. 2014; 18(5):307–12.
- Kesari S. Understanding glioblastoma tumor biology: The potential to improve current diagnosis and treatments. In: Seminars in Oncology. W.B. Saunders; 2011. p. S2.
- Lee CY. Strategies of temozolomide in future glioblastoma treatment. Onco Targets Ther. 2017;
 10:265–70. https://doi.org/10.2147/OTT.S120662 PMID: 28123308
- Weiss T, Weller M, Roth P. Immunological effects of chemotherapy and radiotherapy against brain tumors. Expert Rev Anticancer Ther. 2016 Oct 2; 16(10):1087–94. https://doi.org/10.1080/14737140. 2016.1229600 PMID: 27598516
- Tso C-L, Freije WA, Day A, Chen Z, Merriman B, Perlina A, et al. Distinct Transcription Profiles of Primary and Secondary Glioblastoma Subgroups. Cancer Res. 2006 Jan 1; 66(1):159–67. https://doi.org/10.1158/0008-5472.CAN-05-0077 PMID: 16397228
- Mujokoro B, Adabi M, Sadroddiny E, Adabi M, Khosravani M. Nano-structures mediated co-delivery of therapeutic agents for glioblastoma treatment: A review. Mater Sci Eng C. 2016 Dec 1; 69:1092–102.
- 20. Thomas AA, Ernstoff MS, Fadul CE. Immunotherapy for the treatment of glioblastoma. Cancer J. 2012; 18(1):59–68. https://doi.org/10.1097/PPO.0b013e3182431a73 PMID: 22290259
- Walid MS. Prognostic factors for long-term survival after glioblastoma. Perm J. 2008; 12(4):45–8. https://doi.org/10.7812/tpp/08-027 PMID: 21339920
- Beauchesne P, Bernier V, Carnin C, Taillandier L, Djabri M, Martin L, et al. Prolonged survival for patients with newly diagnosed, inoperable glioblastoma with 3-times daily ultrafractionated radiation therapy. Neuro Oncol. 2010 Jun; 12(6):595–602. https://doi.org/10.1093/neuonc/noq008 PMID: 20511183
- 23. Brandes A, Soesan M, Fiorentino M V. Medical treatment of high grade malignant gliomas in adults: an overview. Anticancer Res. 1991; 11(2):719–27. PMID: 2064325
- 24. Gzell C, Back M, Wheeler H, Bailey D, Foote M. Radiotherapy in Glioblastoma: the Past, the Present and the Future. Clin Oncol. 2017 Jan 1; 29(1):15–25.
- Suzuki M, Nakamatsu K, Kanamori S, Okumra M, Uchiyama T, Akai F, et al. Feasibility Study of the Simultaneous Integrated Boost (SIB) Method for Malignant Gliomas Using Intensity-modulated Radiotherapy (IMRT). Jpn J Clin Oncol. 2003 Jun 1; 33(6):271–7. https://doi.org/10.1093/jjco/hyg053 PMID: 12913080

- Walker MD, Strike TA, Sheline GE. An analysis of dose-effect relationship in the radiotherapy of malignant gliomas. Int J Radiat Oncol. 1979 Oct; 5(10):1725–31.
- Salazar OM, Philip Rubin MD, Feldstein ML, Pizzutiello R. High dose radiation therapy in the treatment of malignant gliomas: Final Report. Int J Radiat Oncol. 1979 Oct; 5(10):1733–40.
- 28. Walker MD, Alexander E, Hunt WE, MacCarty CS, Mahaley MS, Mealey J, et al. Evaluation of BCNU and/or radiotherapy in the treatment of anaplastic gliomas. J Neurosurg. 1978 Sep; 49(3):333–43. https://doi.org/10.3171/jns.1978.49.3.0333 PMID: 355604
- 29. Chang JE, Khuntia D, Robins HI, Mehta MP. Radiotherapy and radiosensitizers in the treatment of glioblastoma multiforme. Clin Adv Hematol Oncol. 2007 Nov; 5(11):894–902, 907–15. PMID: 18185489
- Barbarite E, Sick JT, Berchmans E, Bregy A, Shah AH, Elsayyad N, et al. The role of brachytherapy in the treatment of glioblastoma multiforme. Neurosurg Rev. 2017 Apr 1; 40(2):195–211. https://doi.org/ 10.1007/s10143-016-0727-6 PMID: 27180560
- Waters JD, Rose B, Gonda DD, Scanderbeg DJ, Russell M, Alksne JF, et al. Immediate post-operative brachytherapy prior to irradiation and temozolomide for newly diagnosed glioblastoma. J Neurooncol. 2013 Jul 15; 113(3):467–77. https://doi.org/10.1007/s11060-013-1139-x PMID: 23673513
- Dempsey JF, Williams JA, Stubbs JB, Patrick TJ, Williamson JF. Dosimetric properties of a novel brachytherapy balloon applicator for the treatment of malignant brain-tumor resection-cavity margins. Int J Radiat Oncol Biol Phys. 1998 Sep 1; 42(2):421–9. https://doi.org/10.1016/s0360-3016(98)00215-6 PMID: 9788425
- 33. Tatter SB, Shaw EG, Rosenblum ML, Karvelis KC, Kleinberg L, Weingart J, et al. An inflatable balloon catheter and liquid 125I radiation source (GliaSite Radiation Therapy System) for treatment of recurrent malignant glioma: Multicenter safety and feasibility trial. J Neurosurg. 2003 Aug 1; 99(2):297–303. https://doi.org/10.3171/jns.2003.99.2.0297 PMID: 12924704
- **34.** Nupponen NN, Joensuu H. Molecular pathology of gliomas. Curr Diagnostic Pathol. 2006 Oct 1; 12 (5):394–402.
- Kelley K, Knisely J, Symons M, Ruggieri R. Radioresistance of Brain Tumors. Cancers (Basel). 2016 Mar 30; 8(4):42.
- Knisely JPS, Rockwell S. Importance of hypoxia in the biology and treatment of brain tumors. Neuroimaging Clin N Am. 2002 Nov 1; 12(4):525–36. https://doi.org/10.1016/s1052-5149(02)00032-1 PMID: 12687909
- Collingridge DR, Piepmeier JM, Rockwell S, Knisely JPS. Polarographic measurements of oxygen tension in human glioma and surrounding peritumoural brain tissue. Radiother Oncol. 1999 Nov 1; 53 (2):127–31. https://doi.org/10.1016/s0167-8140(99)00121-8 PMID: 10665789
- Miller IS, Didier S, Murray DW, Turner TH, Issaivanan M, Ruggieri R, et al. Semapimod sensitizes glioblastoma tumors to ionizing radiation by targeting microglia. PLoS One. 2014 May 9; 9(5):e95885. https://doi.org/10.1371/journal.pone.0095885 PMID: 24816734
- Castro BA, Aghi MK. Getting more out of radiation therapy in glioblastoma. Neuro Oncol. 2014 Jan; 16 (1):4–6. https://doi.org/10.1093/neuonc/not233 PMID: 24366974
- Villà S, Balañà C, Comas S. Radiation and concomitant chemotherapy for patients with glioblastoma multiforme. Chin J Cancer. 2014 Jan; 33(1):25–31. https://doi.org/10.5732/cjc.013.10216 PMID: 24325790
- Laperriere N, Zuraw L, Cairncross G. Radiotherapy for newly diagnosed malignant glioma in adults: A systematic review. Radiother Oncol. 2002 Sep 1; 64(3):259–73. https://doi.org/10.1016/s0167-8140 (02)00078-6 PMID: 12242114
- **42.** Amelio D, Amichetti M. Radiation therapy for the treatment of recurrent glioblastoma: an overview. Cancers (Basel). 2012 Mar 7; 4(1):257–80.
- 43. Minniti G, Amelio D, Amichetti M, Salvati M, Muni R, Bozzao A, et al. Patterns of failure and comparison of different target volume delineations in patients with glioblastoma treated with conformal radiotherapy plus concomitant and adjuvant temozolomide. Radiother Oncol. 2010 Dec; 97(3):377–81. https://doi.org/10.1016/j.radonc.2010.08.020 PMID: 20855119
- 44. Nijsen JFW, Seppenwoolde J-H, Havenith T, Bos C, Bakker CJG, van het Schip AD. Liver Tumors: MR Imaging of Radioactive Holmium Microspheres—Phantom and Rabbit Study. Radiology. 2004 May 18; 231(2):491–9. https://doi.org/10.1148/radiol.2312030594 PMID: 15031432
- 45. Vente MAD, De Wit TC, Van Den Bosch MAAJ, Bult W, Seevinck PR, Zonnenberg BA, et al. Holmium-166 poly(L-lactic acid) microsphere radioembolisation of the liver: Technical aspects studied in a large animal model. Eur Radiol. 2010 Sep 30; 20(4):862–9. https://doi.org/10.1007/s00330-009-1613-1 PMID: 19789880

- 46. van Nimwegen SA, Bakker RC, Kirpensteijn J, van Es RJJ, Koole R, Lam MGEH, et al. Intratumoral injection of radioactive holmium (166 Ho) microspheres for treatment of oral squamous cell carcinoma in cats. Vet Comp Oncol. 2018 Mar; 16(1):114–24. https://doi.org/10.11111/vco.12319 PMID: 28480610
- Zielhuis SW, Nijsen JFW, Seppenwoolde J-H, Bakker CJG, Krijger GC, Dullens HFJ, et al. Long-term toxicity of holmium-loaded poly(I-lactic acid) microspheres in rats. Biomaterials. 2007 Nov; 28 (31):4591–9. https://doi.org/10.1016/j.biomaterials.2007.07.012 PMID: 17655925
- 48. Hong YD, Park KB, Jang BS, Choi SJ, Choi SM, Kim YM. Holmium-166-DTPA as a liquid source for endovascular brachytherapy. Nucl Med Biol. 2002 Nov 1; 29(8):833–9. https://doi.org/10.1016/s0969-8051(02)00329-3 PMID: 12453593
- 49. Huh R, Park YS, Lee JD, Chung YS, Park YG, Chung SS, et al. Therapeutic effects of Holmium-166 chitosan complex in rat brain tumor model. Yonsei Med J. 2005 Feb 28; 46(1):51–60. https://doi.org/10.3349/ymj.2005.46.1.51 PMID: 15744805
- 50. Marcon L, Gehan H, Khoshnevis M, Marmuse L, Carozzo C, Louis C, et al. Synthesis of Highly-loaded Holmium-165 Siloxane Particles for Brachytherapy of Brain Cancer and Injectability Evaluation in Healthy Pig. J Nanomed Nanotechnol. 2017; 8(5):460.
- Selek L, Seigneuret E, Nugue G, Wion D, Nissou MF, Salon C, et al. Imaging and histological characterization of a human brain xenograft in pig: The first induced glioma model in a large animal. J Neurosci Methods. 2014 Jan 15; 221:159–65. https://doi.org/10.1016/j.jneumeth.2013.10.002 PMID: 24126047
- U-87 MG ATCC ® HTB-14TM Homo sapiens brain Likely glioblastom [Internet]. Available from: https://www.lgcstandards-atcc.org/en/Products/All/HTB-14.aspx#documentation
- **53.** Brown R, Bardiès M, Franceries X. Treatment planning of microbrachytherapy with 3D NSGA-II. In: IFMBE Proceedings. Springer Verlag; 2017. p. 450–3.
- 54. Srinivas N, Deb K. Muiltiobjective Optimization Using Nondominated Sorting in Genetic Algorithms. Evol Comput. 1994 Sep; 2(3):221–48.
- 55. Buonerba C, Di Lorenzo G, Marinelli A, Federico P, Palmieri G, Imbimbo M, et al. A comprehensive outlook on intracerebral therapy of malignant gliomas. Crit Rev Oncol Hematol. 2011 Oct; 80(1):54–68. https://doi.org/10.1016/j.critrevonc.2010.09.001 PMID: 20888252
- 56. Chen MY, Lonser RR, Morrison PF, Governale LS, Oldfield EH. Variables affecting convection-enhanced delivery to the striatum: a systematic examination of rate of infusion, cannula size, infusate concentration, and tissue—cannula sealing time. J Neurosurg. 1999 Feb 1; 90(2):315–20. https://doi.org/10.3171/jns.1999.90.2.0315 PMID: 9950503
- 57. Semple BD, Blomgren K, Gimlin K, Ferriero DM, Noble-Haeusslein LJ. Brain development in rodents and humans: Identifying benchmarks of maturation and vulnerability to injury across species. Prog Neurobiol. 2013 Jul; 106–107:1–16. https://doi.org/10.1016/j.pneurobio.2013.04.001 PMID: 23583307
- 58. Howells DW, Porritt MJ, Rewell SS, O'Collins V, Sena ES, van der Worp HB, et al. Different Strokes for Different Folks: The Rich Diversity of Animal Models of Focal Cerebral Ischemia. J Cereb Blood Flow Metab. 2010 Aug 19; 30(8):1412–31. https://doi.org/10.1038/jcbfm.2010.66 PMID: 20485296
- 59. Chen L, Zhang Y, Yang J, Hagan JP, Li M. Vertebrate animal models of glioma: Understanding the mechanisms and developing new therapies. Biochim Biophys Acta—Rev Cancer. 2013 Aug; 1836 (1):158–65.
- 60. Jacobs VL, Valdes PA, Hickey WF, De Leo JA. Current review of in vivo GBM rodent models: emphasis on the CNS-1 tumour model. ASN Neuro. 2011 Aug 3; 3(3):e00063. https://doi.org/10.1042/AN20110014 PMID: 21740400
- Candolfi M, Curtin JF, Nichols WS, Muhammad AG, King GD, Pluhar GE, et al. Intracranial glioblastoma models in preclinical neuro-oncology: neuropathological characterization and tumor progression. J Neurooncol. 2007 Oct 18; 85(2):133–48. https://doi.org/10.1007/s11060-007-9400-9 PMID: 17874037
- Ammirati M, Vick N, Liao Y, Ciric I, Mikhael M. Effect of the Extent of Surgical Resection on Survival and Quality of Life in Patients with Supratentorial Glioblastomas and Anaplastic Astrocytomas. Neurosurgery. 1987 Aug; 21(2):201–6. https://doi.org/10.1227/00006123-198708000-00012 PMID: 2821446
- 63. Brandes AA, Tosoni A, Spagnolli F, Frezza G, Leonardi M, Calbucci F, et al. Disease progression or pseudoprogression after concomitant radiochemotherapy treatment: Pitfalls in neurooncology. Neuro Oncol. 2008 Jun 1; 10(3):361–7. https://doi.org/10.1215/15228517-2008-008 PMID: 18401015
- Plowman PN. Stereotactic radiosurgery VIII. The classification of postradiation reactions. Br J Neurosurg. 1999; 13(3):256–64. https://doi.org/10.1080/02688699943655 PMID: 10562835
- **65.** Patel S, Breneman JC, Warnick RE, Albright RE, Tobler WD, van Loveren HR, et al. Permanent Iodine-125 Interstitial Implants for the Treatment of Recurrent Glioblastoma Multiforme. Neurosurgery. 2000 May 1; 46(5):1123–30. https://doi.org/10.1097/00006123-200005000-00019 PMID: 10807244

- Lee YH. Effect of Holmium-166 Injection into Hepatocellular Carcinomas (SK-HEP1) Heterotransplanted in Mice. J Korean Radiol Soc. 1998; 38(1):83.
- 67. Bult W, Kroeze SGC, Elschot M, Seevinck PR, Beekman FJ, de Jong HWAM, et al. Intratumoral Administration of Holmium-166 Acetylacetonate Microspheres: Antitumor Efficacy and Feasibility of Multimodality Imaging in Renal Cancer. Chen C-T, editor. PLoS One. 2013 Jan 8; 8(1):e52178. https://doi.org/10.1371/journal.pone.0052178 PMID: 23320070
- Suzuki YS, Momose Y, Higashi N, Shigematsu A, Park KB, Kim YM, et al. Biodistribution and kinetics of holmium-166-chitosan complex (DW-166HC) in rats and mice. J Nucl Med. 1998 Dec; 39(12):2161–6. PMID: 9867162