

Autologous endothelial progenitor cell therapy improves right ventricular function in a model of chronic thromboembolic pulmonary hypertension.

Fanny Loisel, Bastien Provost, Julien Guihaire, David Boulate, Nassim Arouche, Myriam Amsallem, Jennifer Arthur Ataam, Benoît Decante, Peter Dorfmüller, Elie Fadel, et al.

▶ To cite this version:

Fanny Loisel, Bastien Provost, Julien Guihaire, David Boulate, Nassim Arouche, et al.. Autologous endothelial progenitor cell therapy improves right ventricular function in a model of chronic throm-boembolic pulmonary hypertension.. Journal of Thoracic and Cardiovascular Surgery, 2018, 157 (2), pp.655-666. 10.1016/j.jtcvs.2018.083. inserm-02401995

HAL Id: inserm-02401995 https://inserm.hal.science/inserm-02401995

Submitted on 21 Oct 2021

HAL is a multi-disciplinary open access archive for the deposit and dissemination of scientific research documents, whether they are published or not. The documents may come from teaching and research institutions in France or abroad, or from public or private research centers. L'archive ouverte pluridisciplinaire **HAL**, est destinée au dépôt et à la diffusion de documents scientifiques de niveau recherche, publiés ou non, émanant des établissements d'enseignement et de recherche français ou étrangers, des laboratoires publics ou privés.



Distributed under a Creative Commons Attribution - NonCommercial 4.0 International License

1 Abstract Word Count: 216

2 **Text Word Count:** 3478

<u>Title</u>: Autologous Endothelial Progenitor Cell Therapy Improves Right Ventricular Function in a Model of Chronic Thromboembolic Pulmonary Hypertension

- 5 <u>Authors</u>: *Fanny Loisel, $MSc^{1,2}$; *Bastien Provost, MD, MSc^1 ; Julien Guihaire, MD, $PhD^{1,3}$;
- 6 David Boulate MD^{1,4}; Nassim Arouche, Eng²; Myriam Amsallem MD¹, Jennifer Arthur-
- 7 Ataam PhD¹, Benoît Decante, MSc¹; Peter Dorfmüller MD PhD^{1,6}; Elie Fadel, MD, PhD^{1,4,5};
- 8 Georges Uzan, PhD^2 ; and Olaf Mercier, MD, $PhD^{1,4,5}$
- 9 1- Research and Innovation Unit, Inserm UMR-S 999, Marie Lannelongue Hospital,
 10 Univ. Paris Sud, Paris-Saclay University, Le Plessis Robinson, France
- Inserm 1197 Research Unit, 94807 Villejuif Cedex, France Univ. Paris Sud, Paris Saclay University, France
- 3- Department of Cardiac Surgery, Marie Lannelongue Hospital, Univ. Paris Sud, Paris Saclay University, Le Plessis Robinson, France
- 4- Department of Thoracic and Vascular Surgery and Heart-Lung Transplantation, Marie
 Lannelongue Hospital, Univ. Paris Sud, Paris-Saclay University, DHU TORINO, Le
 Plessis Robinson, France
- 5- Paris-Sud University and Paris-Saclay University, School of Medicine, Kremlin Bicêtre, France
- 6- Department of Pathology, Marie Lannelongue Hospital, Le Plessis Robinson, France
 *Contributed equally to this work
 Corresponding Author: Olaf Mercier, MD, PhD, Department of Thoracic and Vascular
- 23 Surgery and Heart-Lung Transplantation, Research and Innovation Unit, Marie Lannelongue

Hospital, 133 Avenue de la Resistance, 92350, Le Plessis Robinson, France. Email:
o.mercier@ccml.fr

26 <u>**Conflicting Interest:**</u> The authors declare that there is no conflict of interest.

27

Funding, acknowledgements: This work was supported by a public grant overseen by the
French National Research Agency (ANR) as part of the second 'Investissement d'Avenir'
program (reference: ANR-15-RHUS-0002).

31

32 <u>Central Message</u>

Coronary infusion of autologous endothelial progenitor cells improved right ventricle
adaptation to pulmonary hypertension in an animal model of chronic thromboembolic
pulmonary hypertension.

36

37 <u>Perspective Statement</u>

Pulmonary hypertension is a life-threatening disease that leads to right ventricle failure. To date, pharmacological advances have targeted the pulmonary circulation. We report that right ventricle-targeted cell therapy may hold promise in supporting right ventricular function in a model of chronic thromboembolic pulmonary hypertension.

43 Abbreviations

- 44 PH: Pulmonary Hypertension
- 45 CTEPH: Chronic Thromboembolic Pulmonary Hypertension
- 46 RV: Right Ventricular
- 47 LV: Left Ventricle
- 48 VA: Ventriculo-Arterial
- 49 EPCs: Endothelial Progenitor Cells
- 50 MNCs: MonoNuclear Cells
- 51 FACS: Fluorescence-Activated Cell Sorting
- 52 PAP: Pulmonary Arterial Pressure
- 53 TPR: Total Pulmonary Resistance
- 54 Ees: End-systolic elastance
- 55 Ea: Arterial elastance
- 56 RUL: Right Upper Lobe
- 57 MHC: Myosin Heavy Chain
- 58 BMCs: Bone Marrow Cells
- 59
- 60
- 61
- 62

63 Abstract:

Background: Right ventricular (RV) failure is the main prognostic factor in pulmonary hypertension (PH), and ventricular capillary density (CD) has been reported to be a marker of RV maladaptive remodeling and failure. Our aim was to determine whether right intracoronary Endothelial Progenitor Cells (EPCs) infusion can improve RV function and CD in a piglet model of Chronic Thromboembolic Pulmonary Hypertension (CTEPH).

Methods: We compared three groups: Sham (n=5), CTEPH (n=6), and CTEPH+EPC (n=5).
Following EPC isolation from CTEPH+EPC piglet peripheral blood samples at three weeks,
CTEPH and Sham groups underwent right intracoronary infusion of saline, while the
CTEPH+EPC group received EPCs at six weeks (T6). RV function, pulmonary
hemodynamics, and myocardial morphometry were investigated in the animals at ten weeks
(T10).

Results: Following EPC administration, the right ventricular fractional area change increased
from 32.75% (29.5-36.5) to 39% (37.25-46.50), p=0.030. The CTEPH+EPC piglets had
reduced cardiomyocyte surface areas (from 298.3 (277.4-335.3) to 234.6 (211.1-264.7),
p=0.017), and increased CD31 expression (from 3.12 (1.27-5.09) to 7.14 (5.56-8.41)
p=0.017). EPCs were found in the RV free wall at 4 h and at 24 h after injection but not four
weeks later.

Conclusion: Intracoronary infusion of EPC improved RV function and CD in a piglet model
of CTEPH. This novel cell-based therapy may represent a promising RV-targeted treatment in
PH patients.

85 Introduction

Right ventricular (RV) function is the main prognostic factor in pulmonary 86 hypertension (PH) (1). Increased pulmonary vascular resistance induces RV remodeling from 87 an adaptive to a maladaptive phenotype as the disease progresses. Unlike adaptive 88 remodeling, maladaptive RV remodeling is characterized by dilatation, reduced cardiac 89 output, ventriculo-arterial uncoupling, and a high mortality rate. At the cellular level, 90 91 maladaptive remodeling is associated with reduced angiogenesis, increased fibrosis, metabolic changes, and a dysregulation of the autonomic nervous system (2) (3). The transition from 92 adaptive to maladaptive RV remodeling is a continuum that ultimately leads to end-stage 93 94 heart failure.

95 A decrease in ventricular capillary density occurs in various animal models of PH (4) 96 (5) and in humans at the stage of maladaptive remodeling or heart failure (6). Indeed, RV ischemia has been described by Gómez et al. in the setting of chronic PH (7). To date, no cell 97 based therapy is available for the overloaded RV. Therefore, Endothelial Progenitor Cells 98 99 (EPCs) may be good candidates for RV-targeted therapy as they can differentiate into 100 specialized endothelial cells (8) and since they release paracrine factors involved in angiogenesis (9). EPCs have been reported to promote vascular repair and angiogenesis (10) 101 102 (11) (12), although they have not yet been investigated in PH.

103 Chronic Thromboembolic Pulmonary Hypertension (CTEPH) is characterized by 104 chronic pulmonary vessel obstruction combined with severe distal vasculopathy (13). Our 105 group developed a novel piglet model of CTEPH that has been validated both for RV 106 dysfunction and pulmonary vascular disease (14) (15). We reported that ventricular-arterial 107 uncoupling can be durably reversed when the RV afterload is normalized in this large-animal 108 model (16). Moreover, the RV capillary density is impaired in long-term CTEPH animal 109 models (17). Consequently, our aim was to investigate the effect of right intracoronary administration of EPCs on RV function and capillary density. Our hypothesis was that EPCwould improve RV function by enhancing capillary density.

112

113 Methods

114 Chronic thromboembolic pulmonary hypertension model

115 Five-week-old large white piglets, weighing 20-22 kg, were included in the preliminary (n=2) and the main study (n=16). The animals were randomly assigned to Sham 116 or CTEPH groups. To establish the CTEPH model, the piglets were first subjected to surgery 117 under general anesthesia (propofol, isoflurane, and pancuronium) and mechanical ventilation, 118 and they underwent a ligation of the left pulmonary artery through a left thoracotomy. 119 Embolization of the right pulmonary artery was then performed weekly over a five-week 120 period, via percutaneous access to the brachiocephalic vein, using cyanoacrylate glue 121 (Histoacryl®, B. Braun, Melsungen, Germany), to target the right lower lobe (14). Thus, 122 123 ligation of the left pulmonary artery, combined with selective occlusion of the distal arteries of the right lower lobe, gradually increased the pulmonary vascular resistance, thereby leading 124 to RV dysfunction at five weeks. The animals in the Sham group underwent a thoracotomy 125 126 and weekly right pulmonary artery saline injections over a five-week period to mimic the embolization of the animals in the CTEPH group. 127

A preliminary pilot study was undertaken using one Sham piglet in which GFPlabelled EPCs were administrated at six weeks (T6), and the animal was sacrificed 4 h later. One CTEPH piglet received GFP-labelled EPCs at T6 and it was sacrificed 24 h later.

Sixteen piglets were included in the main study: 5 Sham, 6 CTEPH, and 5
CTEPH+EPC (Fig. 1a). At T6, the animals in the Sham and the CTEPH groups received a
right intracoronary injection of saline, whereas the animals in the CTEPH+EPC group each

received 16 ± 3.21 million GFP-labelled EPCs (an average of 6.5×10^4 EPC/kg) (Fig. 1b). Animals entering the CTEPH procedure were randomly assigned to either the CTEPH or the CTEPH+EPC group at the time that the model was established, just before to the left pulmonary artery ligation.

138 EPC administration

Cell therapy administration was performed at T6 for the CTEPH+EPC group. This 139 140 time point was chosen because it has been proven in the study of Mercier et al. that chronic PH is developed in pigs 5 weeks after left PA ligature and weekly embolization (14). EPC 141 administration was performed under general anesthesia, using a 4-French catheter inserted 142 through the femoral artery and an AR I mod catheter (Cordis) placed in the proximal right 143 coronary artery, under fluoroscopic guidance. Proper positioning of the catheter was assessed 144 145 by injection of contrast agent. Autologous EPCs were resuspended in 20 mL of saline solution in a syringe, and injected continuously through the catheter into the right coronary artery at a 146 147 rate of 6.6 mL/min. Each piglet in the CTEPH+EPC group was injected with the maximum 148 number of cells available after culturing for no more than 4 passages.

149 Hemodynamic assessment

150 The heart rate, the mean pulmonary artery pressure (mPAP), cardiac output, and blood151 saturation were measured at baseline (T0), at 6 weeks (T6), and at 10 weeks (T10).

- A pressure-volume loop analysis of the RV was performed at T6 and T10 with aconductance VentriCath 507 (Millar Instruments, Houston, TX, USA).
- 154 Echocardiographic assessment

Transthoracic echocardiography (Vivid E9; GE Medical Systems Milwaukee, WI,
USA) was performed at T0, T6, and T10. Tricuspid Annular Plane Systolic Excursion

(TAPSE), right ventricular fractional area change (RVFAC), and the RV free wall strain were
assessed (18). Measurements were analyzed by two blinded cardiologists.

159 Capillary density assessment in the RV

To assess the capillary density (CD), RV samples were incubated with a rabbit antihuman CD31 (CD31 clone 1A10, 1:100, Diagomics, Blagnac, France) detected by ultraView
Universal DAB Detection Kit (Ventana, California USA) staining with Benchmark GX
(Roche, Boulogne-Billancourt, France). The CD was determined by the number of capillaries
per mm² in five fields of view for each animal at 400x (NIS-Element software, Nikon).

165 Cardiomyocyte surface assessment in the RV

166 RV samples were incubated with wheat germ agglutinin (WGA-AF488, Invitrogen, 167 USA, 10 μ g/mL) and DAPI (1:10,000, Sigma-Aldrich, Missouri, USA). The cardiomyocyte 168 surface was determined, as previously described (19), using ImageJ software in 15 fields of 169 view for each animal at 630x (NIS-Element software, Nikon).

170 Statistical analysis

Data from the three groups were compared with the Kruskal-Wallis test, and the groups were
compared two by two with the Mann-Whitney test in case of a significant Kruskal-Wallis test.
The results are presented as medians (interquartile range (IQR)). Statistical analyses were
performed using Prism 6 software (GraphPad® software, San Diego, California, USA).

175 See Supplemental Methods and Supplemental Fig. 1 and Fig. 2 for more details.

176

177 <u>Results</u>

178 **Preliminary study**

The aim of the preliminary study was to evaluate the feasibility and safety of right intracoronary administration of EPCs in piglets. We observed neither ischemic areas, perivascular inflammatory infiltrates, nor scarring in the tissue (data not shown). A Sham piglet was sacrificed 4 h and a CTEPH piglet was sacrificed 24 h after receiving EPCs through the right coronary artery. Immunohistological analysis revealed the presence of EPCs in the RV myocardium and capillaries as well as in the RUL (Fig. 2). EPCs were also found in the spleen, albeit at a lower level (data not shown).

186 Assessment at six weeks (T6)

187 There was no difference in terms of body weight, body surface area, and hemodynamic data 188 (mPAP, TPR, cardiac output, right ventricular fractional area change, TAPSE, RV free wall 189 strain, and Ees/Ea) between the CTEPH and CTEPH+EPC groups at T0 and at T6 (data not 190 shown).

191 Assessment of EPC function

Analysis of the EPC expression markers revealed no difference between the control EPCs and the CTEPH-EPCs (see Supplemental Fig. 3). In terms of EPC function, there was no difference between the control EPCs and the CTEPH-EPCs in terms of Ac-LDL uptake (Supplemental Fig. 4), wound healing closure (Supplemental Fig. 5), and proliferation (Supplemental Fig. 6a, b, c).

197 **RV** function and pulmonary hemodynamics

Intracoronary administration of EPCs in the CTEPH animals was determined to be safe and
feasible (e.g., no arrhythmia, myocardial infarction, or sudden death following the procedure).
Pulmonary hemodynamic as well as RV function were stable during the experiment, and the
cardiac troponin I blood level returned to within the normal range four weeks (T10) after EPC
infusion (Supplemental Fig. 7).

At T10, the RVFAC was not significantly different between the Sham (43.5% (33.75-45.48)) 203 and both the CTEPH (32.7% (29.5-36.5)) and the CTEPH+EPC groups (39% (37.25-46.5)) 204 (Sham vs. CTEPH p=0.125 and Sham vs. CTEPH+EPC p=0.889). However, the RVFAC was 205 significantly higher in the CTEPH+EPC group compared to the CTEPH group (p=0.030) (Fig. 206 3a). TAPSE and RV free wall strain were higher in the Sham group compared to both the 207 CTEPH group and the CTEPH+EPC group (TAPSE: 21 mm (19.5-21), 15.5 mm (13.75-208 17.25), and 16 mm (15.5-17), respectively, Sham vs. CTEPH p=0.009 and Sham vs. 209 210 CTEPH+EPC p=0.007; RV free wall strain: 33% (28.6-36), 19.5% (15.5-27.25), and 24% (23.5-29), respectively, Sham vs. CTEPH p=0.017 and Sham vs. CTEPH+EPC p=0.031). 211 However, the TAPSE and RV free wall strain were not statistically different between the 212 CTEPH group and the CTEPH+EPC group (p=0.58 and p=0.11 respectively) (Supplemental 213 Fig. 8a, b). In regard to pulmonary hemodynamics, both the mPAP and the TPR indexed to 214 215 the body surface area remained significantly lower in the Sham group compared to both the CTEPH group and the CTEPH+EPC group (mPAP: 15 mmHg (14.5-17.5), 26 mmHg (23-216 28), and 24 mmHg (21.5-31), respectively, Sham vs. CTEPH p=0.008 and Sham vs. 217 CTEPH+EPC p=0.016 ; TPR: 211.6 dynes.s.cm⁻⁵ (161.1-289.5), 525.8 dynes.s.cm⁻⁵ (458.1-218 581.4), and 510.9 dynes.s.cm⁻⁵ (451.7-672.1), respectively, Sham vs. CTEPH p=0.004 and 219 Sham vs. CTEPH+EPC p=0.007). These hemodynamic parameters did not differ significantly 220 221 between the CTEPH group and CTEPH+EPC group (for mPAP: p=0.90 and for TPR: p=0.77) (Fig. 3b and 3c). Lastly, the ventriculo-arterial coupling ratio (Ees/Ea) was significantly 222 reduced in the CTEPH group (0.69 (0.56-0.83)) compared to the Sham group (1.03 (0.92-223 1.05)) (p=0.008). The absence of significant difference between the Sham and the 224 CTEPH+EPC group (0.88 (0.67-1.20)) for the Ees/Ea ratio was indicative of a tendency for 225 226 improved ventriculo-arterial coupling after EPC administration (Fig. 3d). The RVSWI did not differ between the three groups (Sham 685 (596.1-932.6), CTEPH 1202 (967.8-1370), and 227

228 CTEPH+EPC 868.2 (841.2-1316)) (Fig. 3e). Hemodynamic and echocardiography data have
229 been summarized in a Table 1.

230 **RV and lung morphometry**

231 The pulmonary artery media thickness in the RUL was greater in the CTEPH group (59.9% (53.3-64.6)) and the CTEPH+EPC group (62.4% (54-71.3)) compared to the Sham group 232 (25.3% (22-27.6)), (CTEPH vs. Sham p<0.0001, CTEPH+EPC vs. Sham p<0.0001), while 233 234 there was no significant difference between the CTEPH animals and the CTEPH+EPC animals (p=0.44) (Fig. 4a, 4b, 4c, 4d). The cardiomyocyte surface area was higher in the 235 CTEPH group (298.3 µm² (277.4-335.3)) compared to the Sham group (212.5 µm² (196.8-236 260.1)) (p=0.008). Interestingly, the cardiomyocyte surface area was lower in the 237 CTEPH+EPC group (234.6 µm² (211.1-264.7)) compared to CTEPH group (298.3 µm² 238 (277.4-335.3)) (p=0.017). There was no difference between the Sham group and the 239 CTEPH+EPC group (p=0.66) (Fig. 4f, 4h, 4i, 4j). Cardiomyocyte hypertrophy was also 240 evaluated by the α/β MHC ratio. This ratio was significantly lower in the CTEPH group (0.71 241 242 (0.49-1.06)) compared to the Sham group (2.6 (1.87-5.25)) (p=0.004). However, α/β MHC 243 ratio was not different after EPC administration (CTEPH+EPC 3.90 (0.58-7.21), CTEPH vs. CTEPH+EPC p=0.18) (Fig 4f). No EPCs could be detected in the RV at 10 weeks, whether 244 245 by histological assessment (data not shown), analysis of GFP expression by Western blot (Supplemental Fig. 9), or RT-qPCR. However, some EPCs were found in the RUL (Fig. 4k) 246 247 and in the spleen (Fig. 41).

248 **RV** capillary density

CD31 immunohistochemical analysis revealed a higher capillary density (capillary/mm²) in the CTEPH group (183.5 (150.1-215.7)) and CTEPH+EPC group (210.6 (190.8-228.4)) compared to the Sham group (133.9 (125.2-137.9)) (CTEPH vs. Sham p<0.0001 and

CTEPH+EPC vs. Sham p<0.0001). There was a trend toward a higher capillary density in the 252 CTEPH+EPC group compared to CTEPH group (p=0.06). CD31 protein quantification 253 revealed increased CD31 expression (CD31/GAPDH expression) in the CTEPH+EPC group 254 (7.14 (5.56-8.41)) compared to the Sham group (1.256 (0.81-1.88)) (p=0.008) and the CTEPH 255 group (3.12 (1.27-5.08) (p=0.017) (Fig. 5a-e). The expression of VEGF-A protein was 256 markedly increased (VEGF-A/GAPDH expression) in the CTEPH group (0.22 (0.21-0.27)) 257 and the CTEPH+EPC group (0.29 (0.24-0.33)) compared to the Sham group (0.14 (0.18-258 259 0.17)) (CTEPH vs. Sham p=0.004, CTEPH+EPC vs. Sham p=0.008) (Fig. 5f).

260

261 Discussion

Autologous intracoronary injection of EPCs was associated with an improvement in 262 263 RV systolic function in an animal model of CTEPH. A reduced cardiomyocyte surface area and a tendency for increased capillary density after EPC administration were also observed. 264 EPCs were present in the RV and RUL 4 h and 24 h following their injection in a Sham and a 265 266 CTEPH piglet, respectively. However, at four weeks they were only discernible in the RUL and spleen. No differences were observed between the CTEPH and the CTEPH+EPC piglets 267 in terms of mPAP and TPR, as well as pulmonary artery remodeling. Although the 268 mechanistic evidence is limited, our results suggest that EPCs may exert their effect mainly 269 270 on the RV. Indeed, our results are consistent with a primary effect of EPCs on the RV based 271 on improvement of the right ventricular fractional area change and the prevention of hypertrophy in the CTEPH+EPC group. We hypothesize that when EPCs are injected 272 intracoronary they pass through the RV for at least the first 24 h, during which they may 273 274 secrete paracrine factors leading to a decrease in the cardiomyocyte surface area and a minor increase in capillary density that results in an improvement of the RV hemodynamic function. 275

It should be noted that these are hypotheses, further studies are required to test theseassumptions.

Intracoronary administration of stem cells has been shown to be safe and feasible (20). 278 279 Promising results have been obtained in terms of improvement of left ventricular function in patients with heart failure such as myocardial infarction (21) and dilated cardiomyopathy (22), 280 even though in some cases the true effectiveness of the cell therapy is debatable. Using a 281 282 porcine model of CTEPH, we showed that intracoronary administration of EPCs is safe and feasible (e.g., no arrhythmia, myocardial infarction, or sudden death following the procedure). 283 In keeping with previous studies that used an intracoronary delivery route (23), there was low 284 285 cell retention at four weeks. The observed absence of EPC was not due to a lack of GFP expression over time as GFP was transmitted to the daughter cells after cell division. Low cell 286 retention is one of the major drawback of intracoronary administration as a result, in this case, 287 it may not be the optimal route of administration. 288

289 To our knowledge we are the first to administer EPCs directly into the RV of a PH 290 model (24). To date, most of the other EPC therapy studies targeting PH cannot readily be compared to ours as they used the monocrotaline-induced PH rat model. With this model, 291 there is targeting of the pulmonary circulation rather than RV function by intravenous EPC 292 293 administration. The effects on the RV were indirect, as pronounced pulmonary effects such as reduced pulmonary arteriole muscularization, reduced pulmonary vessel wall thickening, and 294 295 an increased number of lung small arterioles were also observed (25) (26). In contrast, in our study, intracoronary EPC administration improved RV function independently of a decrease 296 in the RV afterload. 297

Following intracoronary administration of EPCs, a decrease in the cardiomyocyte area was observed. Gu et al. showed that EPC-derived microvesicles were able to prevent angiotensin II-induced cardiomyocyte hypertrophy *in vitro* (27). The reduced cardiomyocyte

area and the tendency to a decreased α/β MHC ratio observed after EPC injection suggests 301 302 that these cells reversed the RV remodeling. RV reverse remodeling has already been reported in PH patients after lung transplantation (28), pulmonary endarterectomy (29), and balloon 303 304 pulmonary angioplasty (30). Here, RV hypertrophy seemed to be prevented by a stem cell therapy. Ventricular hypertrophy could be deleterious in case of myocardial ischemia. Indeed, 305 ventricular hypertrophy, combined with increased afterload and increased wall stress, has 306 been shown to lead to increased myocardial oxygen demand and, as a result, myocardial 307 ischemia (31). In this study, the stem cell therapy used may have reversed cardiac remodeling 308 of the RV. 309

310 EPCs can participate directly in revascularization by repairing damaged vessels or by forming neo-vessels. Their role in the induction of angiogenesis through direct integration 311 into vessels has been demonstrated using murine models of ischemia (10)(11)(12). EPCs 312 administered into myocardial infarcted rats have been shown to secrete paracrine factors that 313 lead to a favorable cardiac remodeling (9)(32). As there is poor cell retention, the effects that 314 315 we observed were likely due to paracrine secretion by the EPCs. FGF-2, IGF-1, and SDF-1a are paracrine factors for which levels were increased in ischemic heart after EPC 316 transplantation (9). Furthermore, a positive effect following EPC administration on left 317 318 ventricle post-myocardial infarction was found to be mediated by IGF-1 (32). Surprisingly, the level of VEGF was upregulated despite a lack of an effect on capillary growth. There may 319 be two explanations for this increase in the level of VEGF: (1) EPCs might give rise to a self-320 321 sustaining angiogenic microenvironment at the time of RV injection; (2) the capillary density may not have reached a sufficient level to cover RV needs despite the increase in VEGF 322 323 expression. Although we have little mechanistic data, we speculate that the observed effect could be a result of one of these paracrine factors. 324

Although RV function determines PH patient survival (1), once the afterload of the 325 RV is alleviated by pulmonary endarterectomy or lung transplantation, the RV has the ability 326 to remodel and return to normal within weeks or months (33)(28). Only targeting the RV 327 328 would hence provide little benefit, as the pulmonary vasculature would still be obstructed and the RV would therefore still be subject to a high afterload. As the stem cell therapy that we 329 developed here only targets the RV, we aim to use this therapy in combination with current 330 therapies targeting the pulmonary vasculature. The additional targeting of the RV with our 331 EPC-based therapy may prolong the survival of patients. 332

333

334 Limitations

One major limitation of our experimental CTEPH model is the lack of a decrease in 335 the capillary density in the RV. We sacrificed the animals at 4 weeks following the 336 337 establishment of PH, as opposed to Noly et al. (17) who studied the same model after 14 weeks, at which time they found a decrease in the capillary density. To overcome the absence 338 339 of reduced capillary density, a different model could be investigated so as to evaluate the effect of EPCs in the RV without having the pulmonary component. Alternatively, the time of 340 EPC administration could be delayed to obtain a higher level of RV dysfunction, thus leading 341 to the capillary rarefaction, as observed by Noly et al. (17). Finally, heterogeneity of the 342 disease between piglets at T6 makes it difficult to observe significant effects of therapy. 343 344 However, as the model is stable over the time (17), we are confident that the disease phenotype is not temporary. 345

Although we demonstrated differences between groups considering RVFAC evaluation, we only found significant difference between CTEPH with and without EPC. The lack of power of the study, the low severity of the modeled disease and the early post-

injection evaluation may explain these results. However, despite this animal model induced
limitations, we found that right ventricular function was significantly improved after EPC
injection in CTEPH animals.

In this study, peripheral blood collection was only performed in the CTEPH+EPC pigs. As blood collected was less than 7.5% of piglets' blood volume the recovery period lasted less than one week (34). We assume that it did not affect our comparative results.

355 Despite EPCs availability in peripheral blood of PH patients (35), the main concerns regarding the translation of this cell therapy to clinical studies is the use of autologous cells. 356 First, it could be particularly taxing for severe PH patients to provide a significant blood 357 sample to isolate EPCs. Secondly, the timing between blood sampling, EPC isolation and 358 proliferation, and EPC administration needs to be fully optimized. One solution could be to 359 360 collect blood following diagnosis of the disease, then to isolate and freeze the EPCs and wait for the patient to be ready for their administration. Thirdly, EPCs isolated from patients with 361 362 PH may have altered functionality (36) and would require an assessment before use. EPCs 363 isolated from cord blood could be an alternative to autologous EPCs for overcoming all of these limitations. Several studies have shown the superiority of cord blood EPCs over adult 364 EPCs in terms of their proliferative capacity and their ability to create new vessels and to 365 366 participate in angiogenesis, and their use has already been proposed for several clinical applications (37) (38) (39). 367

368

369 <u>Conclusion</u>

Using a porcine model of CTEPH, right intracoronary EPC administration seemed to have a positive effect on RV adaptation to PH. Further studies are needed to determine the best way for administering EPCs, and to confirm these encouraging results in other types of PH models. EPC therapy appears to be a promising therapy to sustain RV function in PH.
When used in combination with pulmonary circulation-targeted therapies, this new therapy
has the potential to provide clinical benefits for PH patients.

376 **<u>References</u>**

Ghio S, Gavazzi A, Campana C, Inserra C, Klersy C, Sebastiani R, et al. Independent
 and additive prognostic value of right ventricular systolic function and pulmonary artery
 pressure in patients with chronic heart failure. J Am Coll Cardiol. janv
 2001;37(1):183 8.

2. Ryan JJ, Archer SL. Emerging concepts in the molecular basis of pulmonary arterial
hypertension: part I: metabolic plasticity and mitochondrial dynamics in the pulmonary
circulation and right ventricle in pulmonary arterial hypertension. Circulation. 12 mai
2015;131(19):1691□702.

Ryan JJ, Archer SL. The right ventricle in pulmonary arterial hypertension: disorders of
 metabolism, angiogenesis and adrenergic signaling in right ventricular failure. Circ Res.
 20 juin 2014;115(1):176
88.

388 4. Sutendra G, Dromparis P, Paulin R, Zervopoulos S, Haromy A, Nagendran J, et al. A
389 metabolic remodeling in right ventricular hypertrophy is associated with decreased
390 angiogenesis and a transition from a compensated to a decompensated state in
391 pulmonary hypertension. J Mol Med Berl Ger. nov 2013;91(11):1315□27.

Bogaard HJ, Natarajan R, Henderson SC, Long CS, Kraskauskas D, Smithson L, et al.
Chronic pulmonary artery pressure elevation is insufficient to explain right heart failure.
Circulation. 17 nov 2009;120(20):1951□60.

395	6.	Ruiter G, Ying Wong Y, de Man FS, Louis Handoko M, Jaspers RT, Postmus PE, et al.
396		Right ventricular oxygen supply parameters are decreased in human and experimental
397		pulmonary hypertension. J Heart Lung Transplant Off Publ Int Soc Heart Transplant.
398		févr 2013;32(2):231□40.

- Gómez A, Bialostozky D, Zajarias A, Santos E, Palomar A, Martínez ML, et al. Right
 ventricular ischemia in patients with primary pulmonary hypertension. J Am Coll
 Cardiol. oct 2001;38(4):1137 42.
- 8. Boyer-Di Ponio J, El-Ayoubi F, Glacial F, Ganeshamoorthy K, Driancourt C, Godet M,
 et al. Instruction of circulating endothelial progenitors in vitro towards specialized
 blood-brain barrier and arterial phenotypes. PloS One. 2014;9(1):e84179.
- 405 9. Kim S-W, Jin HL, Kang S-M, Kim S, Yoo K-J, Jang Y, et al. Therapeutic effects of late
 406 outgrowth endothelial progenitor cells or mesenchymal stem cells derived from human
 407 umbilical cord blood on infarct repair. Int J Cardiol. 15 janv 2016;203:498 507.
- Murohara T, Ikeda H, Duan J, Shintani S, Sasaki K i, Eguchi H, et al. Transplanted cord
 blood-derived endothelial precursor cells augment postnatal neovascularization. J Clin
 Invest. juin 2000;105(11):1527□36.
- 411 11. Flex A, Biscetti F, Iachininoto MG, Nuzzolo ER, Orlando N, Capodimonti S, et al.
 412 Human cord blood endothelial progenitors promote post-ischemic angiogenesis in
 413 immunocompetent mouse model. Thromb Res. mai 2016;141:106□11.
- Peng X-G, Bai Y, James JR, Shlapak DP, Ju S. Transplanted Endothelial Progenitor
 Cells Improve Ischemia Muscle Regeneration in Mice by Diffusion Tensor MR Imaging.
 Stem Cells Int. 2016;2016:3641401.

417	13.	Simonneau G, Gatzoulis MA, Adatia I, Celermajer D, Denton C, Ghofrani A, et al.
418		Updated clinical classification of pulmonary hypertension. J Am Coll Cardiol. 24 déc
419		2013;62(25 Suppl):D34-41.

- 420 14. Mercier O, Tivane A, Dorfmüller P, de Perrot M, Raoux F, Decante B, et al. Piglet
 421 model of chronic pulmonary hypertension. Pulm Circ. déc 2013;3(4):908□15.
- 15. Noly P-E, Guihaire J, Coblence M, Dorfmüller P, Fadel E, Mercier O. Chronic
 Thromboembolic Pulmonary Hypertension and Assessment of Right Ventricular
 Function in the Piglet. J Vis Exp JoVE. 4 nov 2015;(105):e53133.
- 425 16. Guihaire J, Haddad F, Boulate D, Capderou A, Decante B, Flécher E, et al. Right
 426 ventricular plasticity in a porcine model of chronic pressure overload. J Heart Lung
 427 Transplant Off Publ Int Soc Heart Transplant. févr 2014;33(2):194□202.
- 17. Noly P-E, Haddad F, Ataam JA, Langer N, Dorfmüller P, Loisel F, et al. The importance
 of Capillary Density/Stroke Work Mismatch for Right Ventricular adaptation to Chronic
 Pressure Overload. J Thorac Cardiovasc Surg [Internet]. 14 juin 2017 [cité 13 juill
 2017];0(0). Disponible sur: http://www.jtcvsonline.org/article/S0022-5223(17)311832/abstract
- 433 18. Vonk Noordegraaf A, Haddad F, Bogaard HJ, Hassoun PM. Noninvasive imaging in the
 434 assessment of the cardiopulmonary vascular unit. Circulation. 10 mars
 435 2015;131(10):899□913.
- 436 19. Bensley JG, De Matteo R, Harding R, Black MJ. Three-dimensional direct measurement
 437 of cardiomyocyte volume, nuclearity, and ploidy in thick histological sections. Sci Rep.
 438 6 avr 2016;6:23756.

- Vrtovec B, Poglajen G, Lezaic L, Sever M, Socan A, Domanovic D, et al. Comparison
 of transendocardial and intracoronary CD34+ cell transplantation in patients with
 nonischemic dilated cardiomyopathy. Circulation. 10 sept 2013;128(11 Suppl 1):S42-49.
- Chugh AR, Beache GM, Loughran JH, Mewton N, Elmore JB, Kajstura J, et al.
 Administration of cardiac stem cells in patients with ischemic cardiomyopathy: the
 SCIPIO trial: surgical aspects and interim analysis of myocardial function and viability
 by magnetic resonance. Circulation. 11 sept 2012;126(11 Suppl 1):S54-64.
- Lezaic L, Socan A, Poglajen G, Peitl PK, Sever M, Cukjati M, et al. Intracoronary
 transplantation of CD34(+) cells is associated with improved myocardial perfusion in
 patients with nonischemic dilated cardiomyopathy. J Card Fail. févr 2015;21(2):145 52.
- 449 23. Li X, Tamama K, Xie X, Guan J. Improving Cell Engraftment in Cardiac Stem Cell
 450 Therapy. Stem Cells Int. 2016;2016:7168797.
- 451 24. Loisel F, Provost B, Haddad F, Guihaire J, Amsallem M, Vrtovec B, et al. Stem cell
 452 therapy targeting the right ventricle in pulmonary arterial hypertension: is it a potential
 453 avenue of therapy? Pulm Circ. juin 2018;8(2):2045893218755979.
- 454 25. Yip H-K, Chang L-T, Sun C-K, Sheu J-J, Chiang C-H, Youssef AA, et al. Autologous
 455 transplantation of bone marrow-derived endothelial progenitor cells attenuates
 456 monocrotaline-induced pulmonary arterial hypertension in rats. Crit Care Med. mars
 457 2008;36(3):873 80.
- 458 26. Xia L, Fu G-S, Yang J-X, Zhang F-R, Wang X-X. Endothelial progenitor cells may
 459 inhibit apoptosis of pulmonary microvascular endothelial cells: new insights into cell
 460 therapy for pulmonary arterial hypertension. Cytotherapy. 2009;11(4):492 502.

461	27.	Gu S, Zhang W,	Chen J	, Ma F	R, Xiao X, M	la X, et al. EPO	C-deri	ved microve	sicles p	rotect
462		cardiomyocytes	from	Ang	II-induced	hypertrophy	and	apoptosis.	PloS	One.
463		2014;9(1):e8539	6.							

28. Sarashina T, Nakamura K, Akagi S, Oto T, Oe H, Ejiri K, et al. Reverse Right
Ventricular Remodeling After Lung Transplantation in Patients With Pulmonary Arterial
Hypertension Under Combination Therapy of Targeted Medical Drugs. Circ J Off J Jpn
Circ Soc. 24 févr 2017;81(3):383 90.

468 29. Berman M, Gopalan D, Sharples L, Screaton N, Maccan C, Sheares K, et al. Right
469 ventricular reverse remodeling after pulmonary endarterectomy: magnetic resonance
470 imaging and clinical and right heart catheterization assessment. Pulm Circ. mars
471 2014;4(1):36□44.

- 472 30. Fukui S, Ogo T, Morita Y, Tsuji A, Tateishi E, Ozaki K, et al. Right ventricular reverse
 473 remodelling after balloon pulmonary angioplasty. Eur Respir J. mai
 474 2014;43(5):1394□402.
- 475 31. Stanton T, Dunn FG. Hypertension, Left Ventricular Hypertrophy, and Myocardial
 476 Ischemia. Med Clin North Am. janv 2017;101(1):29□41.

477 32. Hynes B, Kumar AHS, O'Sullivan J, Klein Buneker C, Leblond A-L, Weiss S, et al.
478 Potent endothelial progenitor cell-conditioned media-related anti-apoptotic,
479 cardiotrophic, and pro-angiogenic effects post-myocardial infarction are mediated by
480 insulin-like growth factor-1. Eur Heart J. mars 2013;34(10):782□9.

33. Reesink HJ, Marcus JT, Tulevski II, Jamieson S, Kloek JJ, Vonk Noordegraaf A, et al.
Reverse right ventricular remodeling after pulmonary endarterectomy in patients with
chronic thromboembolic pulmonary hypertension: utility of magnetic resonance imaging

- 484 to demonstrate restoration of the right ventricle. J Thorac Cardiovasc Surg. janv
 485 2007;133(1):58□64.
- 486 34. Diehl KH, Hull R, Morton D, Pfister R, Rabemampianina Y, Smith D, et al. A good
 487 practice guide to the administration of substances and removal of blood, including routes
 488 and volumes. J Appl Toxicol JAT. févr 2001;21(1):15□23.
- 35. Smadja DM, Mauge L, Sanchez O, Silvestre J-S, Guerin C, Godier A, et al. Distinct
 patterns of circulating endothelial cells in pulmonary hypertension. Eur Respir J. déc
 2010;36(6):1284□93.
- 492 36. Grisar JC, Haddad F, Gomari FA, Wu JC. Endothelial progenitor cells in cardiovascular
 493 disease and chronic inflammation: from biomarker to therapeutic agent. Biomark Med.
 494 déc 2011;5(6):731□44.
- 495 37. Au P, Daheron LM, Duda DG, Cohen KS, Tyrrell JA, Lanning RM, et al. Differential in
 496 vivo potential of endothelial progenitor cells from human umbilical cord blood and adult
 497 peripheral blood to form functional long-lasting vessels. Blood. 1 févr
 498 2008;111(3):1302□5.
- 38. Janic B, Arbab AS. Cord blood endothelial progenitor cells as therapeutic and imaging
 probes. Imaging Med. 1 août 2012;4(4):477□90.
- 39. Kim J, Jeon Y-J, Kim HE, Shin JM, Chung HM, Chae J-I. Comparative proteomic
 analysis of endothelial cells progenitor cells derived from cord blood- and peripheral
 blood for cell therapy. Biomaterials. févr 2013;34(6):1669
 85.
- 504

505 Figure legends

Figure 1 - (a) Study design. (b) Study design for EPC administration in piglets of the
CTEPH+EPC group.

Figure 2 - Proof of concept of EPC intracoronary administration. The location of the EPC-GFP-labeled cells was determined 4 h after their administration in a Sham pig (a, b, c) and 24 h after their administration in a CTEPH pig (e,f,g). Anti-GFP staining on HES sections revealed the presence of EPCs in RV myocardium and capillaries (a,b) and in the right upper lobe (c), 4 h after administration EPCs were found in the epicardium of the RV (e,f) and in the right upper lobe (g) 24h after administration.

514

Figure 3 - Figure 3 - Right ventricle and lung function at T10. The assessment of the right 515 ventricular fractional area change revealed an increase in RV contractility in the 516 517 CTEPH+EPC group compared to the CTEPH group (a). Lung function was assessed by recording mPAP (b) and TPR (c), and it revealed an increase in these parameters in both the 518 CTEPH group and CTEPH+EPC group compared to the Sham group. RV function assessed 519 520 by pressure-volume loop revealed reduced ventriculo-arterial coupling in the CTEPH group compared to the Sham group (d). The RVSWI did not differ between the groups (e). RVFAC: 521 right ventricular fractional area change; Ees/Ea: right ventricular to pulmonary artery 522 coupling; mPAP: mean pulmonary arterial pressure; TPR: total pulmonary resistance; 523 RVSWI: Right ventricular stroke work indexed. *p<0.05, ** p<0.01.RVFAC: right 524 525 ventricular fractional area change; *Ees/Ea: right ventricular to pulmonary artery coupling;* mPAP: mean pulmonary arterial pressure; TPR: total pulmonary resistance; RVSWI: Right 526 *ventricular stroke work indexed.* **p*<0.05, ** *p*<0.01. 527

Figure 4 - Morphometric analysis of the lung and the RV. Measurement of the artery median 529 thickness in the right upper lobe revealed an increase for the CTEPH group and the 530 CTEPH+EPC group compared to the Sham group, while EPC injection did not lead to any 531 change in the median artery thickness (a, b, c, d). The cardiomyocyte study revealed a reduced 532 cardiomyocytes surface area (e), as confirmed by an increase in the α/β myosin heavy chain 533 ratio (f) in the CTEPH+EPC group compared to the CTEPH group. WGA cardiomyocyte 534 surface staining in Sham (g), CTEPH (h), and CTEPH+EPC (i) animals. GFP-labeled EPCs 535 were not detectable in the RV four weeks following their injection, although some were found 536 in the right upper lobe (j) and the spleen (k). * p<0.05, ** p<0.01, **** p<0.001537

538

Figure 5 - Capillary density in the right ventricle at T10. The capillary density quantification 539 540 was calculated based on immunostaining by CD31 antibody (a,b,c). The capillary density was significantly higher in the CTEPH group and the CTEPH+EPC group compared to the Sham 541 group. Immunostaining by CD31 antibody revealed a tendency for increased capillary density 542 543 in the CTEPH+EPC group compared to the CTEPH group (d), and this was confirmed by CD31 protein quantification (e). VEGF-A protein quantification revealed its increased 544 expression in both the CTEPH group and the CTEPH+EPC group compared to the Sham 545 546 group (f). * p<0.05, ** p<0.01, **** p<0.0001

547

548 Central picture legend

549 Decreased cardiomyocyte surface area after right intracoronary administration of endothelial
550 progenitor cells in a chronic thromboembolic pulmonary hypertension pig model.

552

553 Video legend

554 Description of the right intracoronary EPCs administration procedure in a piglet model of555 CTEPH.

556

557 Supplemental figure legends

Supplemental Fig. 1 - EPC characterization. Analysis of EPC expression markers (CD31,
CD144 and VEGFR-2) by flow cytometry (a). Uptake of Ac-LDL by EPCs (b). Colony of
EPC 8 days after PBMC isolation (c).

Supplemental Fig. 2 - EPC viability post saline resuspension. Positive control represents EPCs resuspended in cell culture media, negative control represents permeabilized EPCs (resuspended with BD Cytofix/CytopermTM), and NaCl represents EPCs resuspended in NaCl. Ten minutes after their resuspension, a viability staining solution (7AAD) was added to the cells and its fluorescence was analyzed using flow cytometry. FL-3 corresponds to 7AAD fluorescence. 7AAd incorporation between positive control and NaCl condition did not differ showing no cells death after saline resuspension. (n=3)

568 **Supplemental Fig. 3** – Phenotypic characterization of EPCs before and after the 569 establishment of CTEPH: expression of the following markers: CD31 (a), CD144 (b) and 570 VEGFR-2 (c).

571 Supplemental Fig. 4 – Incorporation of acetylated LDL by EPCs isolated before (a) and after
572 (b) the establishment of CTEPH.

573 Supplemental Fig. 5 – Wound closure by migration and proliferation of EPCs isolated before
574 and after the establishment of CTEPH.

- Supplemental Fig. 6 Proliferation of EPCs isolated before and after the establishment of
 CTEPH by measuring dye dilution during their proliferation (CFSE) (a), by analyzing their
 metabolic activity (MTS assay) (b), and their proliferation by BrdU test (c).
- 578 Supplemental Fig. 7 Cardiac troponin I level before and 1, 4, 24 hours and 4 weeks after
- 579 right intracoronary EPCs administration (μ g/mL).
- 580 **Supplemental Fig. 8** Right ventricle function. At T10, there was no difference between the
- 581 CTEPH and CTEPH+EPC groups regarding echographic parameters such as TAPSE (a) and
- 582 RV free wall strain (b). TAPSE: tricuspid annular plane systolic excursion. ** p<0.01
- 583 **Supplemental Fig. 9** Analysis of GFP expression in RV by Western Blot 4 weeks after right
- 584 intracoronary administration of the EPCs.



- L: left pulmonary artery ligation
- E: embolization of pulmonary artery
- T: left thoracotomy

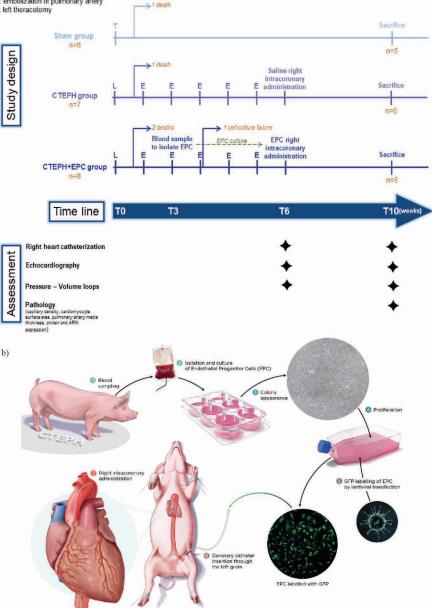

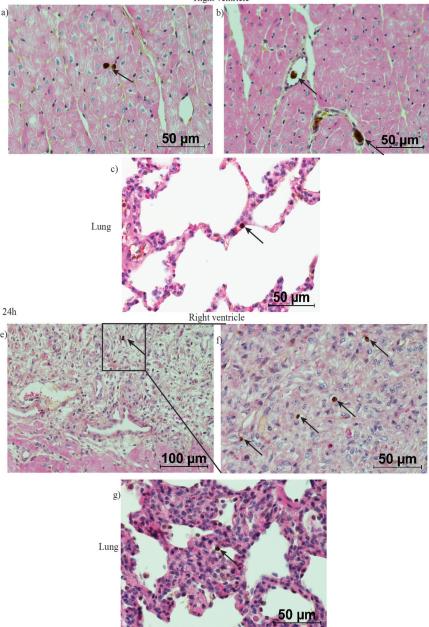

- Shem
- CTEPH
- · CTEPHHEPC











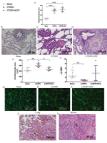





	Sham group (n=5)	CTEPH group (n=6)	CTEPH+EPC group (n=5)
Body weight (kg)	39.3 (37.8-43.65)	34.4 (32.25-34.85)	28 (26.20-34.60)
Body surface area	1.11 (1.08-1.20)	1 (0.97-1.01)	0.89 (0.85-1.01)
Right heart catheterization			
mPAP (mmHg)	15 (14.5-17.5)	26 (23-28)	24 (21.5-31)
TPR (dyn.s.cm ⁻⁵)	211.6 (161.1-289.5)	525.8 (458.1-581.4)	510.9 (451.7-672.1)
Cardiac output indexed	5.53 (4.97-5.75)	3.98 (3.65-4.43)	4.12 (3.83-4.94)
Echocardiography			
RVFAC (%)	43.5 (33.75-45.48)	32.7 (29.5-36.5)	39 (37.25-46.5)
TAPSE (mm)	21 (19.5-21)	15.5 (13.75-17.25)	16 (15.5-17)
RV free wall strain (%)	33 (28.6-36)	19.5 (15.5-27.25)	24 (23.5-29)
Conductance measurements			
Ees/Ea	1.03 (0.92-1.05)	0.69 (0.56-0.83)	0.88 (0.67-1.20)

Table 1 - Hemodynamic and echocardiographic measurements of the Sham, CTEPH and CTEPH+EPC at 10 weeks (median (IQR)).