



HAL
open science

MFGE8 Does Not Influence Chorio-Retinal Homeostasis or Choroidal Neovascularization in vivo.

William Raoul, Lucie Poupel, David-Alexandre Tregouet, Sophie Lavalette, Serge Camelo, Nicole Keller, Sophie Krumeich, Bertrand Calippe, Xavier Guillonneau, Francine Behar-Cohen, et al.

► To cite this version:

William Raoul, Lucie Poupel, David-Alexandre Tregouet, Sophie Lavalette, Serge Camelo, et al.. MFGE8 Does Not Influence Chorio-Retinal Homeostasis or Choroidal Neovascularization in vivo.. PLoS ONE, 2012, 7 (3), pp.e33244. 10.1371/journal.pone.0033244 . inserm-00690728

HAL Id: inserm-00690728

<https://inserm.hal.science/inserm-00690728>

Submitted on 24 Apr 2012

HAL is a multi-disciplinary open access archive for the deposit and dissemination of scientific research documents, whether they are published or not. The documents may come from teaching and research institutions in France or abroad, or from public or private research centers.

L'archive ouverte pluridisciplinaire **HAL**, est destinée au dépôt et à la diffusion de documents scientifiques de niveau recherche, publiés ou non, émanant des établissements d'enseignement et de recherche français ou étrangers, des laboratoires publics ou privés.

MFGE8 Does Not Influence Chorio-Retinal Homeostasis or Choroidal Neovascularization *in vivo*

William Raoul^{1,2,3*}, Lucie Poupel^{5,6}, David-Alexandre Tregouet^{9,15}, Sophie Lavalette^{1,2,3}, Serge Camelo^{8,9,10}, Nicole Keller^{8,9,10}, Sophie Krumeich^{11,12}, Bertrand Calippe^{1,2,3}, Xavier Guillonnet^{1,2,3}, Francine Behar-Cohen^{4,8,9,10}, Salomon-Yves Cohen¹⁴, Holger Baatz¹³, Christophe Combadière^{5,6,7}, Clotilde Théry^{11,12}, Florian Sennlaub^{1,2,3,4*}

1 INSERM, U968, Paris, France, **2** University Pierre and Marie Curie, Institut de la Vision, Paris, France, **3** Centre National de la Recherche Scientifique, Paris, France, **4** Assistance Publique-Hôpitaux de Paris, Hôtel Dieu, Service d'Ophtalmologie, Paris, France, **5** INSERM, UMR S945, Laboratory of Immunity and Infection, Paris, France, **6** University Pierre and Marie Curie, Laboratory of Immunity and Infection, Paris, France, **7** Assistance Publique-Hôpitaux de Paris, Groupe Hospitalier Pitié-Salpêtrière, Service d'Immunologie, Paris, France, **8** INSERM, UMR S 872, Centre de Recherche des Cordeliers, Paris, France, **9** University Pierre and Marie Curie, Paris, France, **10** Université Paris Descartes, Paris, France, **11** INSERM, U932, Paris, France, **12** Institut Curie, Centre de Recherche, Paris, France, **13** Augenärztliche Gemeinschaftspraxis, Augenzentrum Recklinghausen und Zentrum der Augenheilkunde, J-W Goethe Universität Frankfurt am Main, Frankfurt, Germany, **14** Centre d'Angiographie et de Laser, Paris, France, **15** INSERM, UMR S 937, Faculté de Médecine La Pitié-Salpêtrière, Paris, France

Abstract

Purpose: Milk fat globule-epidermal growth factor-factor VIII (MFGE8) is necessary for diurnal outer segment phagocytosis and promotes VEGF-dependent neovascularization. The prevalence of two single nucleotide polymorphisms (SNP) in *MFGE8* was studied in two exudative or "wet" Age-related Macular Degeneration (AMD) groups and two corresponding control groups. We studied the effect of MFGE8 deficiency on retinal homeostasis with age and on choroidal neovascularization (CNV) in mice.

Methods: The distribution of the SNP (rs4945 and rs1878326) of *MFGE8* was analyzed in two groups of patients with "wet" AMD and their age-matched controls from Germany and France. MFGE8-expressing cells were identified in *Mfge8*^{+/-} mice expressing β-galactosidase. Aged *Mfge8*^{+/-} and *Mfge8*^{-/-} mice were studied by funduscopy, histology, electron microscopy, scanning electron microscopy of vascular corrosion casts of the choroid, and after laser-induced CNV.

Results: rs1878326 was associated with AMD in the French and German group. The *Mfge8* promoter is highly active in photoreceptors but not in retinal pigment epithelium cells. *Mfge8*^{-/-} mice did not differ from controls in terms of fundus appearance, photoreceptor cell layers, choroidal architecture or laser-induced CNV. In contrast, the Bruch's membrane (BM) was slightly but significantly thicker in *Mfge8*^{-/-} mice as compared to controls.

Conclusions: Despite a reproducible minor increase of rs1878326 in AMD patients and a very modest increase in BM in *Mfge8*^{-/-} mice, our data suggests that MFGE8 dysfunction does not play a critical role in the pathogenesis of AMD.

Citation: Raoul W, Poupel L, Tregouet D-A, Lavalette S, Camelo S, et al. (2012) MFGE8 Does Not Influence Chorio-Retinal Homeostasis or Choroidal Neovascularization *in vivo*. PLoS ONE 7(3): e33244. doi:10.1371/journal.pone.0033244

Editor: Alfred Lewin, University of Florida, United States of America

Received: November 28, 2011; **Accepted:** February 6, 2012; **Published:** March 15, 2012

Copyright: © 2012 Raoul et al. This is an open-access article distributed under the terms of the Creative Commons Attribution License, which permits unrestricted use, distribution, and reproduction in any medium, provided the original author and source are credited.

Funding: This work was supported by grants from INSERM, Agence Nationale pour la Recherche (ANR) "blanc" (AO5120DD), ANR "Maladies Neurologiques et Maladies Psychiatriques" (R08098DS), ANR "Genopat" (R09099DS), European Grant "Innochem" (LSHB-CT-2005-518167), ERC starting Grant (ERC-2007 St.G. 210345), and a grant from Fondation de France to C.T. F.S. is a recipient of ERC starting grant. C.C. and F.S. are recipients of a contract "Interface" from Assistance Publique-Hôpitaux de Paris. The funders had no role in study design, data collection and analysis, decision to publish, or preparation of the manuscript.

Competing Interests: The authors have declared that no competing interests exist.

* E-mail: william.raoul@inserm.fr (WR); florian.sennlaub@inserm.fr (FS)

Introduction

Milk fat globule-EGF-factor (MFGE8), also named lactadherin, PAS 6/7, SED1, BA46, p47, is a secreted glycoprotein first described in milk fat globules released in milk by mammary epithelial cells [1,2]. Secreted by different cell types, it promotes phagocytosis by linking phosphatidylserine at the surface of membrane vesicles [3] and apoptotic cells [4] to the αvβ3/β5 integrin on phagocytic cells. MFGE8 mediated phagocytosis induces a regulatory T cell response [5] and *Mfge8*^{-/-} mice develop spontaneous late onset lupus-like disease and glomerulo-

nephritis [6]. In humans, the association of two nucleotide polymorphisms in the coding region of *MFGE8* predisposes subjects to systemic lupus erythematosus [7], suggesting that these single nucleotide polymorphisms (SNP) lead to a dysfunctional MFGE8. Furthermore, MFGE8 binds to αvβ3/β5 of vascular endothelial cells and promotes VEGF-driven neovascularization [8].

Phagocytosis of spent outer segments (OS) is critical for the long-term maintenance of the retina [9,10] and dependent upon a tyrosine kinase receptor (Mertk) [11,12] and the αvβ5 integrin [13]. The neural retina and the retinal pigment epithelium (RPE)

express MFGE8 [14], whose interaction with $\alpha\beta 5$ integrin of RPE cells is essential in the diurnal OS phagocytosis [15]. Furthermore, we have previously shown that OS phagocytosis by the RPE is necessary for choroidal maintenance *in vivo* [16].

Age-related macular degeneration (AMD) is a major cause of central vision loss in the elderly in Western countries [17]. AMD's most prominent pathological features are lesions involving the RPE and Bruch's membrane (BM), the degeneration of photoreceptors, [18] and VEGF-driven choroidal neovascularization (CNV) [19], that occurs approximately in 10% of patients. The causes of AMD are not well understood, but epidemiological studies [20] and murine models [21] have identified key factors in its pathogenesis such as age [17,22], family history [23] and smoking [24,25].

In summary, MFGE8 has been shown to be essential in diurnal OS phagocytosis and in angiogenesis. In the eye, its dysfunction could therefore lead both to retinal degeneration and choroidal involution as a consequence of impaired RPE phagocytosis and/or to inhibition of neovascularization. We investigated whether a SNP associated with increased prevalence of lupus in human patients [7] is associated with AMD. Furthermore, we investigated whether the deficiency of MFGE8 affects chorioretinal homeostasis and CNV *in vivo* using *Mfge8*^{-/-} mice.

Materials and Methods

Ethics statement

In accordance with the Declaration of Helsinki, patients and volunteers provided written and informed consent for the studies, which were approved by the Hôtel Dieu ethics committee (CCPPRB no. 0611303) and by the ethics committee of the Ärztekammer Westfalen-Lippe and the University of Münster (no. 2007-246-f-S).

Animal experiments were approved by the Institutional Animal Care and Use Committee, "Comité d'éthique pour l'expérimentation animale Charles Darwin" (ID Ce5/2010/002), and treated in compliance with the ARVO Statement for the Use of Animals in Ophthalmic and Vision Research.

Single Nucleotide Polymorphisms analysis in AMD

Studies, including participants' assessments and ethics details of each cohort were described in Combadiere *et al.* [26] and Baatz *et al.* [27]. White Caucasian control subjects and AMD patients were recruited in Paris (France: 251 control subjects, 274 "wet" AMD patients) and in Recklinghausen (Germany: 317 control subjects, 263 "wet" AMD patients). The mean age and gender distribution are summarized in Tables 1 and 2.

Rs4945 is in open reading frame SNP and leads to Arginine replacement of a Serine in the amino acid number 3. Rs1878326 is

Table 1. The mean age and gender distribution in the patient and control groups.

Patients	FCTL, n (%)	FAMD, n (%)
Men	91 (36,25)	81 (29,56)
Women	160 (63,75)	193 (70,44)
Total	251	274
Mean Age	71,8+/-7,75	79,5+/-6,72
P value (χ^2 test)	0.1	

French groups (control group : FCTL; AMD group : FAMD).
doi:10.1371/journal.pone.0033244.t001

Table 2. The mean age and gender distribution in the patient and control groups.

Patients	GCTL, n (%)	GAMD, n (%)
Men	115 (43,73)	126 (39,75)
Women	148 (56,27)	191 (60,25)
Total	263	317
Mean Age	77,8+/-5,38	79,2+/-5,47
P value (χ^2 test)	0.3	

German groups (control group : GCTL; AMD group : GAMD).
doi:10.1371/journal.pone.0033244.t002

also in open reading frame SNP of *MFGE8* and leads to Leucine replacement of Methionine in the amino acid number 76. Allelic frequencies were calculated by gene counting.

We used the chi-square test (χ^2) to compare genotype distributions and allele frequencies in participants. The Hardy-Weinberg equilibrium was tested using a χ^2 test with 1 degree of freedom. Association between SNP and "wet" AMD was assessed by use of the Cochran-Armitage's trend test [28]. Linkage disequilibrium and haplotype association analyses were performed by the use of THESIAS software [29].

Animals

Mfge8^{-/-} and ^{+/-} mouse strains were generated as described before [8]. *Mfge8*^{-/-} are functionally deficient in MFGE8 due to a gene-trap insertion of β -galactosidase in the *Mfge8* gene (C57Bl/6 background, N8). The mice were maintained at the Institut Curie animal facility or Centre de Recherche des Cordeliers animal facility (Paris, France) under pathogen-free conditions. All animals were housed in a 12/12 hour light/dark (100–500 lux) cycle with food and water available *ad libitum*.

Fundus Photography and Laser-Photocoagulation

Mice were anesthetized by intraperitoneal injection of pentobarbital (40 mg/kg). Pupils were fully dilated with 1% tropicamide. Coverslips positioned on the mouse cornea were used as a contact glass. Fundus photographs were taken with a digital CCD camera (Nikon D3) coupled with an endoscope (Karl Storz, Guyancourt, France) as previously described [30].

Laser-photocoagulations were performed 1 to 2 disc diameters away from the papillae with an Argon laser (Viridis 532 nm, Quantel Medical, Clermont-Ferrand, France) mounted on a slit lamp (400 mW, 50 ms and 50 μ m; Hagg-Streit, BQ 900). For CNV visualization at day 14, 3 months old mice were anesthetized and perfused through their heart with phosphate buffered saline (PBS) containing fluorescein (FITC)-dextran 50 mg/ml (2.10⁶ mW). Animals were sacrificed with 100% CO₂ and their eyes were removed and processed as described below. CNV was quantified on photographs with Image J analysis software. CNV was quantified as FITC positive surface.

Choroidal Flatmounts and Immunohistochemistry

The eyes were enucleated, fixed in 4% paraformaldehyde (PFA) for 20 minutes at room temperature, and sectioned at the limbus; the cornea and lens were discarded. The retinas were peeled from the RPE/choroid/sclera. Retinas and choroids were incubated with the indicated primary and secondary antibodies. The choroids and retinas were radially incised and flatmounted. The primary antibodies used were rabbit anti-IBA1 (1:400; Wako,

Neuss, Germany) and rhodamine phalloidine (1:200; Invitrogen, Cergy-Pontoise, France). Sections were counterstained with 4'-6-diamino-2-phenylindole (DAPI). Choroids, retinas and sections were viewed with a fluorescence microscope (DM5500B, Leica, Nanterre, France).

For β -galactosidase activity detection, frozen sections from eyes were fixed in 4% PFA before incubation. The samples were then incubated in the beta-galactosidase detection reagent (5 mM potassium ferricyanide, 5 mM potassium ferrocyanide, 2 mM MgCl₂, 0.30 mg X-gal/ml in PBS) overnight at 37°C before mounting in Immumount (Thermo Scientific, Courtabouef, France).

Histology and Electron Microscopy

For histology, eyes were fixed in 0.5% glutaraldehyde/4% PFA for 2 h, dehydrated and mounted in historesin. 5- μ m sections were cut and stained with toluidin blue. For electron microscopy, eyes were fixed in 2.5% glutaraldehyde of cacodylate buffer (0.1 M, pH 7.4). After 1 hour, eyeballs were dissected, fixed for another 3 hours, post-fixed in 1% osmium tetroxide in cacodylate buffer, and dehydrated in graduated ethanol solution. The samples were included in epoxy resin and oriented. Semi-thin sections (1 μ m), obtained with an ultramicrotome Reichert Ultracut E (Leica), were stained with toluidin blue, examined with a light microscope, and photoreceptor layer thickness was measured. Ultra-thin sections (80 nm) were contrasted by uranyl acetate and lead citrate, then observed in an electron microscope JEOL 100 CX II (JEOL, Tokyo, Japan) with 80 kV.

Vascular Corrosion Casts

Animals were sacrificed by CO₂ inhalation. Vascular corrosion cast was performed as previously described by Houssier *et al.* [16]. Briefly, a perfusion was done with Mercor resin+catalyst (Ladd Research/Inland, Saint Loup sur Semouse, France) into the aorta through left heart ventricle. After removal, eye tissues were conserved overnight at 37°C in PBS to allow complete polymerisation and digested by 5% KOH during 2 weeks at 37°C until only the vascular corrosion casts remained. The specimens were prepared for electron microscopy, then scanned and analyzed using Image J Software (NIH). The avascular area was measured on frontal views and expressed as the percentage of intercapillary surface of the whole area. The thickness of choriocapillaries was measured on perpendicular views of the cast from the retinal to scleral side of the choriocapillary cast.

Reverse Transcription and Real Time Polymerase Chain Reaction

After tissues were separated (neural retina and choroid/RPE), total RNA was isolated with NucleoSpin RNA II Kit (Macherey-Nagel, Hoerd, France). Single-stranded cDNA was synthesized from total RNA (pre-treated with DNaseI amplification grade) using oligodT as primer and superscript reverse transcriptase (Invitrogen, Cergy Pontoise, France). Subsequent real-time polymerase chain reaction (RT-PCR) was performed using cDNA, qPCR SuperMix-UDG Platinum SYBR Green (Invitrogen), and the following primers (0.5 pmol/ μ l): mm actin sense: 5'-AAGGC-CAACCGTGAAGAT-3'; mm actin antisense : 5'-GTGGTACGACAGAGGCATAC-3'; mm *Mfge8* sense : 5'-GGATAATCAGGGCAAGATCA-3'; mm *Mfge8* antisense : 5'-TAGGACGCCACATACTGGAT-3'

PCR reactions were performed in 40 cycles of 15 s at 95°C, 45 s at 60°C. Product was not generated in control reactions in which reverse transcriptase was omitted during cDNA synthesis.

Statistical Analysis

Graph Pad Prism 5 (GraphPad Software, San Diego, CA, USA) was used for the data analysis and graphic representations. All values are reported as means \pm SEM. Statistical analysis was performed using the Mann-Whitney test for comparison among means between two groups or ANOVA test between more than two groups. Significance was set at $P < 0.05$.

Results

MFGE8 single nucleotide polymorphism studies in two groups of wet AMD patients and their controls

Two common SNP were previously identified in the open reading frame of the *MFGE8* gene called *MFGE8* R3S (rs4945 for nucleotide C>A) and *MFGE8* M76L (rs1878326 for nucleotide 226 A>C), associated with an increased risk of systemic lupus erythematosus [7]. The fact that *Mfge8*^{-/-} mice develop a spontaneous late onset lupus-like disease and glomerulonephritis [6] suggests that rs4945 and rs1878326 lead to a decrease of MFGE8 bioactivity, that would explain their association with the human disease.

We thus investigated the described *MFGE8* SNP in two DNA collections of "wet" AMD patients recruited in France (FAMD, 274 subjects) and in Germany (GAMD, 317 subjects) and their age matched controls (FCTL, 251 subjects; GCTL, 263 subjects). The mean age and gender distribution are summarized in Tables 1 and 2. All of the subjects were of caucasian origin or decent. Risk factors for "wet" AMD such as Factor H and smoking were more frequent among cases than among controls as previously described [31].

Genotype frequencies distribution of the rs4945 C>A (R3S) and rs1878326 A>C (M76L) are shown in Tables 3 and 4, respectively. All genotype distributions were compatible with Hardy-Weinberg equilibrium ($P > 0.05$) in cases and in controls, from both French and German samples. In the French sample, the rs4945 -A allele was more frequent in cases than in controls (0.36 vs 0.29, $P = 0.017$) but the inverse trend was observed in German (0.30 vs 0.33, $P = 0.229$). Conversely, the pattern of association of the rs1878326 with AMD was homogeneous across populations. In both samples, the rs1878326-C allele tended to be more frequent in cases than in controls, 0.36 vs 0.32, $P = 0.184$ and 0.41 vs 0.35, $P = 0.053$, in French and German, respectively. The corresponding OR for AMD were then 1.19 [0.92–1.53] in French and 1.27 [1.00–1.61] in German. The two ORs were not significantly different ($P = 0.92$). Even though statistical significance was not reached separately in each sample (likely due to small sample size), the resulting combined OR for AMD associated with the rs1878326-C allele was 1.23 [1.03–1.46] and achieved significance ($P = 0.019$).

The pattern of linkage disequilibrium was homogeneous across populations and was characterized by a moderate linkage disequilibrium between the two studied SNP ($r^2 = 0.07$, $D' = -0.53$ in French and $r^2 = 0.10$, $D' = -0.60$) in German). As a consequence, the two SNP generated 4 common haplotypes (Table 5) among which the two haplotypes carrying the rs1878326-C allele were more frequent in cases than in controls in the German and the French study, confirming the association of the rs1878326-C allele with AMD observed in the univariate analysis.

MFGE8 expressing cells in the retina

In the literature, immunohistochemistry using an anti-MFGE8 antibody localized MFGE8 protein mainly to the inner segments of photoreceptors and to a lesser extent to RPE cells in mice using

Table 3. Genotype distribution of MFGE8 rs4945 (R3S) polymorphism in AMD patients and controls.

MFGE8 rs4945	FCTL, n = 241	FAMD, n = 271	GCTL, n = 260	GAMD, n = 308
CC	122 (51%)	110 (41%)	118 (45%)	154 (50%)
CA	99 (41%)	128 (47%)	112 (43%)	125 (41%)
AA	20 (8%)	33 (12%)	30 (12%)	29 (9%)
MAF	0.29	0.36	0.33	0.30
OR [95%CI]	1.376 [1.056–1.791]		0.855 [0.665–1.100]	
P	0.017		0.229	

MAF: Minor Allele Frequency.

OR: Allelic Odds Ratio with its 95% Confidence Interval.

P: Cochran-Armitage trend test's p-value.

doi:10.1371/journal.pone.0033244.t003

two different antibodies [14]. We identified MFGE8 expressing cells in *Mfge8*^{+/-} mice thanks to the gene-trap insertion of β -galactosidase in the *Mfge8* gene. The resulting fusion protein is retained in the cell and β -galactosidase activity therefore allows to identify MFGE8 expressing cells [8]. β -galactosidase, detected by a β -galactosidase detection reagent, mainly localizes to the outer nuclear layer (ONL) containing photoreceptor cell bodies (Fig. 1A). Higher magnification reveals that staining is particularly strong in the outer part of the ONL and that the RPE does express little β -galactosidase (Fig. 1B), confirming the previously published results using MFGE8 antibodies [14]. There was no endogenous β -galactosidase detection in WT mice (data not shown). We confirmed this staining pattern using RT PCR in separated tissues (Fig. 1C). *Mfge8* mRNA was highly expressed in young and aged neural retina. In the RPE/choroid, basal mRNA expression was significantly lower than in the neural retina. A slight but significant increase in *Mfge8* mRNA expression at 18 month old compared to 3-month-old C57Bl6 mice was observed. Taken together, our results identify photoreceptors as the main source of MFGE8 in the eye and suggest that MFGE8 localization in the RPE cells [14] is due to uptake rather than RPE MFGE8 expression.

MFGE8 and retinal homeostasis

MFGE8 has been shown to be essential in diurnal OS phagocytosis [15] and disturbance of the phagocytosis of spent OS by the RPE, as observed in the RCS rat, leads to photoreceptor degeneration [10]. To evaluate if MFGE8 deficiency alters long-term retinal homeostasis, we first studied the fundoscopic appearance of 16–18 month old *Mfge8*^{+/-} (Fig. 2A) and *Mfge8*^{-/-} (Fig. 2B). Both fundi appeared smooth, devoid of

any remarkable lesions, and similar to each other. Furthermore, histological sections of aged *Mfge8*^{+/-} (Fig. 2C) and *Mfge8*^{-/-} mice (Fig. 2D) showed a regular photoreceptor layer and quantification of the number of photoreceptor cell nuclei layers in the ONL revealed no signs of degeneration from the inferior to the superior pole in *Mfge8*^{-/-} (Fig. 2E grey line) compared to *Mfge8*^{+/-} mice (Fig. 2E black line). Labelling for RPE (phalloidine, red) and subretinal macrophages/microglial cells (IBA1, green) in aged *Mfge8*^{+/-} (Fig. 2F) and *Mfge8*^{-/-} mice (Fig. 2G) showed no morphological abnormalities of RPE cells and no pathological accumulation of phagocytes under the retina. Instead, we found a tendency of decreased subretinal phagocytes in 18-month-old *Mfge8*^{-/-} compared to *Mfge8*^{+/-} (Fig. 2H, quantification of subretinal IBA1 positive cells). Lamellar deposits in the BM and Drusen in the RPE/BM complex are early signs of AMD that ultimately impact RPE and photoreceptor health [18,32]. To evaluate if MFGE8 is implicated in homeostasis of BM, we evaluated BM morphology of 16–18 month old *Mfge8*^{+/-} (Fig. 2I and K) and *Mfge8*^{-/-} (Fig. 2J and L) by electron microscopy. Although retina and RPE were ultrastructurally similar, we observed a very modest, but significant thickening of BM in *Mfge8*^{-/-} mice by 22% (Fig. 2M). To evaluate possible differences in genes that are potentially involved in lipid clearance from the BM, we analyzed *Abca1*, *Abca4*, *Ldlr*, *cd36* and *Caveolin1* mRNA in aged *Mfge8*^{+/-} and *Mfge8*^{-/-}. However, we were not able to detect an influence of MFGE8 on the expression of these genes (Figure S1). Since BM is rich in collagen, and MFGE8 has been shown to promote collagen phagocytosis to prevent reactive fibrosis [33], BM thickening observed in aged *Mfge8*^{-/-} mice could be a result of a reactive fibrosis.

Table 4. Genotype distribution of MFGE8 rs1878326 (M76L) polymorphism in AMD patients and controls.

MFGE8 rs1878326	FCTL, n = 251	FAMD, n = 274	GCTL, n = 263	GAMD, n = 317
AA	108 (43%)	114 (42%)	112 (43%)	113 (35%)
AC	123 (49%)	121 (44%)	116 (44%)	148 (47%)
CC	20 (8%)	39 (14%)	35 (13%)	56 (18%)
MAF	0.32	0.36	0.35	0.41
OR [95%CI]	1.186 [0.919–1.531]		1.271 [1.001–1.613]	
P	0.184		0.053	

MAF: Minor Allele Frequency.

OR: Allelic Odds Ratio with its 95% Confidence Interval.

P: Cochran-Armitage trend test's p-value.

doi:10.1371/journal.pone.0033244.t004

Table 5. Haplotype frequency distributions derived from MFGE8 rs1878326 (M76L) and rs4945 (R3S) polymorphisms in AMD patients and controls.

Polymorphisms		French		German	
rs1878326	rs4945	FCTL (n = 238)	FAMD (n = 269)	GCTL (n = 253)	GAMD (n = 298)
A	C	0.426	0.342	0.355	0.344
A	A	0.252	0.293	0.289	0.245
C	C	0.284	0.299	0.310	0.359
C	A	0.038	0.066	0.045	0.052

doi:10.1371/journal.pone.0033244.t005

MFGE8 and choroidal homeostasis and neovascularization

Although MFGE8 deficiency did not lead to retinal degeneration, disturbances in RPE biology and diminished expression of trophic factors can lead to choroidal involution [16]. However, vascular corrosion casts of 16–18 month old *Mfge8*^{+/-} (Fig. 3 I and D) and *Mfge8*^{-/-} (Fig. 3 B and E) showed no MFGE8-related vascular drop-out, measured as a percentage of intercapillary

area of the total area, (Fig. 3C) or thinning, measured on peripheral, perpendicular sections through the vascular casts (Fig. 3F).

MFGE8 interacts with $\alpha v\beta 3$ and $\alpha v\beta 5$ on vascular endothelium and specifically promotes VEGF-driven ischemic neovascularization *in vivo*, but not bFGF induced neovascularization [8]. Since laser-induced CNV has been shown to be VEGF and integrin dependent [34,35], we quantified CNV in the MFGE8-deficient mice. Interestingly, FITC-dextran perfused choroidal flatmounts at 14 d after laser-induced neovascularization of *Mfge8*^{+/-} (Fig. 3G) and *Mfge8*^{-/-} (Fig. 3H), showed no difference of CNV in the two groups (Fig. 3I). These results are consistent with our recent observation that the promoting function of MFGE8 on development of bladder tumors is not linked with alterations in intra-tumor angiogenesis [36]. Thus, the interactions of MFGE8, integrin dimers and VEGF are possibly tissue dependent.

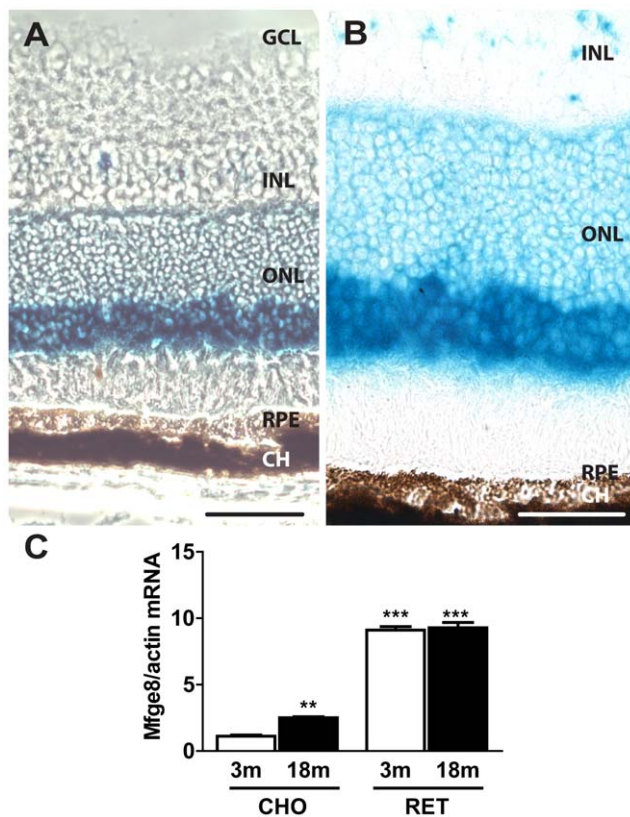

Figure 1. MFGE8 expressing cells in mouse retina. Representative micrographs of β -galactosidase localization in MFGE8^{+GAL} mice detected by a β -galactosidase detection reagent (blue staining). Phase contrast (A) image and light transmitted (B) image. CH: choroid; GCL: ganglion cell layer; INL: inner nuclear layer; ONL: outer nuclear layer; RPE: retinal pigment epithelium. Experiments were reproduced at least 3 times. Scale bars: 100 μ m (A); 25 μ m (B). *Mfge8* RT PCR in neural retina (RET) and choroid (CHO) at different time points in C57Bl6 mice (3 month old vs 18 month old, n=6/group; Dunnett test with 3 m old CHO as control, **, $P \leq 0,01$ and ***, $P \leq 0,001$). doi:10.1371/journal.pone.0033244.g001

Discussion

MFGE8s essential role in diurnal OS phagocytosis [15] and critical involvement in VEGF-driven neovascularization [8] make it a candidate gene for an involvement in the pathogenesis of AMD, where photoreceptor degeneration, choroidal involution, or CNV can occur. We here show a suggestive statistical evidence for association of the rs1878326-C allele with increased risk of AMD in two European populations.

To evaluate the influence of MFGE8 dysfunction *in vivo* on retinal homeostasis and CNV we analyzed *Mfge8*^{+/-} and *Mfge8*^{-/-} mice with ageing and in a model of CNV. We first confirmed that MFGE8 is constitutively expressed by photoreceptors *in vivo*. Interestingly, the suppression of the diurnal peak of OS phagocytosis observed in *Mfge8*^{-/-} mice [15] has very little negative effect on long term chorioretinal homeostasis in 18-month-old knock-out mice, apart from a slight thickening of the BM. These findings confirm and extend the lack of retinal degeneration in 12-month-old *Mfge8*^{-/-} mice [37]. Furthermore, even though MFGE8 interacts with $\alpha v\beta 3$ and $\alpha v\beta 5$ on the vascular endothelium and strongly promotes VEGF-driven neovascularization [8], it has no effect on laser-induced CNV which is VEGF and $\alpha v\beta 3$ integrin dependent [34,35].

Taken together, our data shows that MFGE8 is expressed in the retina but not critically involved in retinal homeostasis or CNV. It seems unlikely that it is predominantly involved in the pathogenesis of AMD. Although we present mostly negative results, we feel that this extensive *in vivo* study is of interest to researchers in the field of AMD pathogenesis, due to its exclusion of a high potential candidate gene. We hope that the publication of these negative results are helpful to the community to exclude a valid hypothesis and avoid repetition of expensive research in other laboratories.

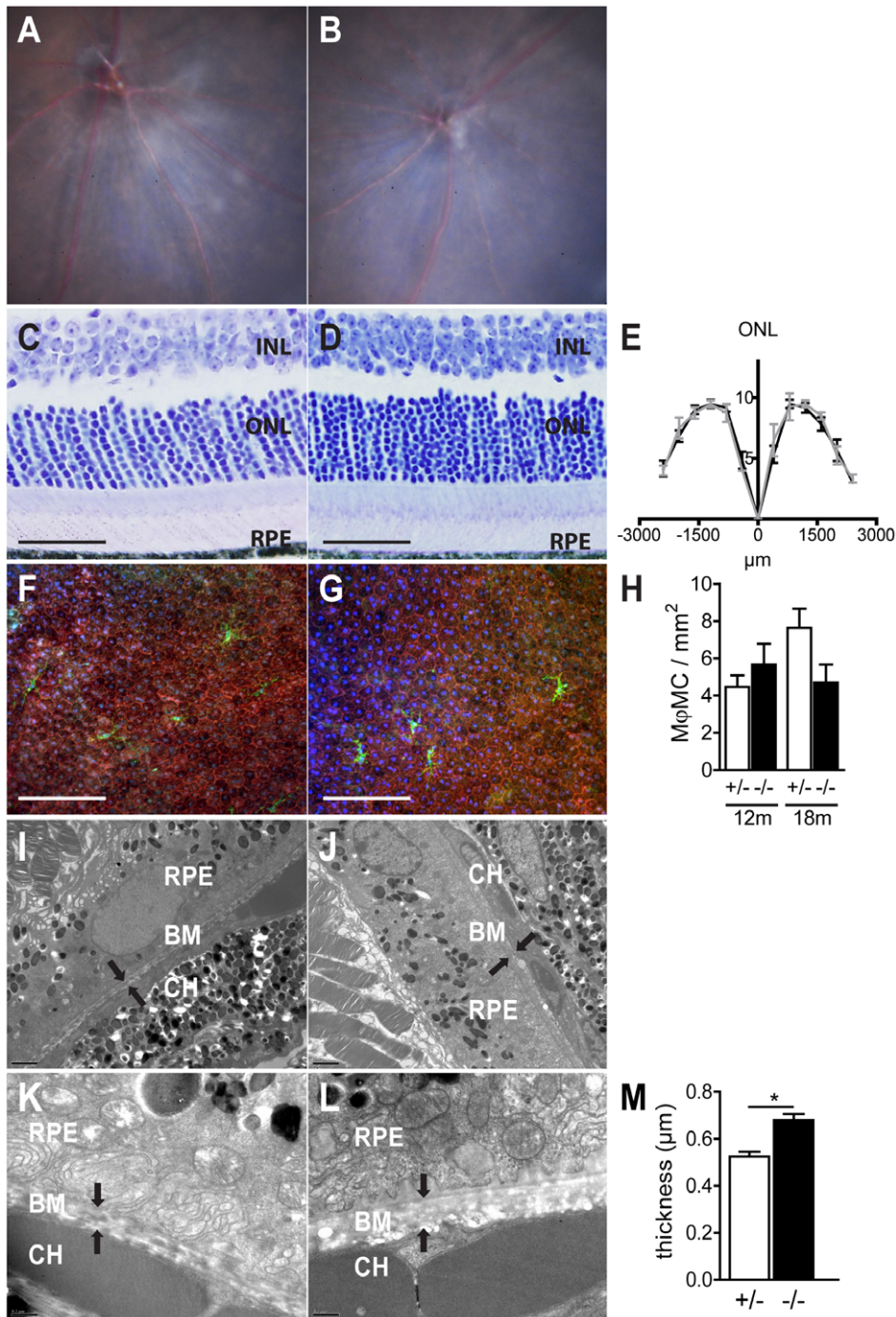

Figure 2. MFGE8 and retinal homeostasis. Fundus photographs of 18 month-old *Mfge8*^{+/-} mice (A) and *Mfge8*^{-/-} mice (B). Histological sections of historesin-embedded eyes from 18 months old *Mfge8*^{+/-} mice (C) and *Mfge8*^{-/-} mice (D). Quantification of the number of photoreceptor cell nuclei layers in the ONL from the inferior to the superior pole in 18 month old *Mfge8*^{-/-} (E grey line) compared to *Mfge8*^{+/-} (E black line, n = 4 mice/group). Rhodamine phalloidine (red) IBA1 (green) stained RPE flatmounts of 18 month-old *Mfge8*^{+/-} mice (F) and *Mfge8*^{-/-} mice (G). Quantification of subretinal macrophages/microglia (Mφ/MC) IBA1 positive cells, (H, n = 6–8 mice/group). Representative transmission electron micrograph of Bruchs membrane (black arrows) of 18 month old *Mfge8*^{+/-} (I and K) and *Mfge8*^{-/-} (J and L) mice. Bruchs membrane thickness measurements in 18 month old *Mfge8*^{+/-} and *Mfge8*^{-/-} mice (M, *P* ≤ 0,05, n = 4 mice/group) INL: inner nuclear layer; ONL: outer nuclear layer; RPE: retinal pigment epithelium; BM: Bruch membrane; CH: Choroid. Scale bars: 50 μm (C, D), 150 μm (F, G); 2 μm (I, J); 0,5 μm (K, L). doi:10.1371/journal.pone.0033244.g002

Supporting Information

Figure S1 *Abca1, Abca4, Ldlr, Cd36, Cav1* RT PCR in choroid/RPE in 16–18 month old *Mfge8*^{-/-} (-/-)

compared to age-matched *Mfge8*^{+/-} (+/-). 8 eyes/group; no statistical difference in all groups. (TIF)

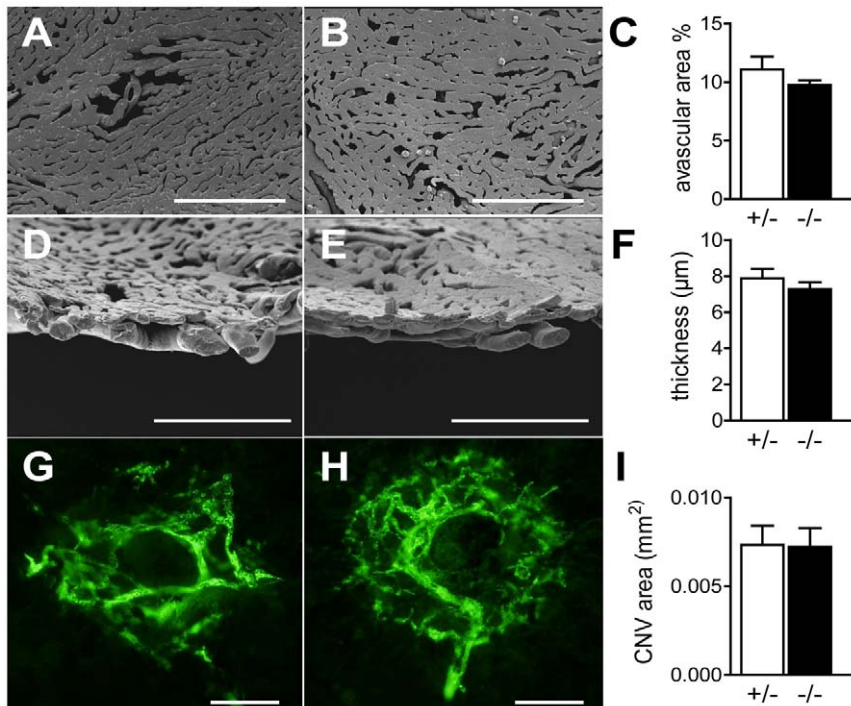

Figure 3. MFG-E8 and choroidal homeostasis and neovascularization. Vascular corrosion casts of the retinal aspect of choriocapillaries of 16–18 month old *Mfge8*^{+/-} (A) and *Mfge8*^{-/-} mice (B). Quantification of the avascular intracapillary area in *Mfge8*^{+/-} and *Mfge8*^{-/-} mice (C, 5 mice/group). Vascular corrosion casts of perpendicularly cut choroid of 16–18 month old *Mfge8*^{+/-} (D) and *Mfge8*^{-/-} mice (E). Quantification of the thickness of the choriocapillaries in *Mfge8*^{+/-} and *Mfge8*^{-/-} mice (F, 3 mice/group). FITC-dextran perfused choroidal flatmounts at 14 d after laser-induced neovascularization of *Mfge8*^{+/-} (G) and *Mfge8*^{-/-} (H). Quantification of FITC positive choroidal neovascularizations in *Mfge8*^{+/-} and *Mfge8*^{-/-} mice (I, n=8 mice/group). Scale bars: 200 μm (A, B); 100 μm (D, E); 50 μm (G, H). doi:10.1371/journal.pone.0033244.g003

Acknowledgments

The authors wish to thank Christopher Murray for critical review, Soazig Le Lay and Isabelle Dugail for data analysis and Isabel Le Disquet for scanning electron microscopy.

References

- Ceriani RL, Peterson JA, Lee JY, Moncada R, Blank EW (1983) Characterization of cell surface antigens of human mammary epithelial cells with monoclonal antibodies prepared against human milk fat globule. *Somatic Cell Genet* 9: 415–427.
- Stubbs JD, Lekutis C, Singer KL, Bui A, Yuzuki D, et al. (1990) cDNA cloning of a mouse mammary epithelial cell surface protein reveals the existence of epidermal growth factor-like domains linked to factor VIII-like sequences. *Proc Natl Acad Sci U S A* 87: 8417–8421.
- Oshima K, Aoki N, Kato T, Kitajima K, Matsuda T (2002) Secretion of a peripheral membrane protein, MFG-E8, as a complex with membrane vesicles. *Eur J Biochem* 269: 1209–1218.
- Hanayama R, Tanaka M, Miwa K, Shinohara A, Iwamatsu A, et al. (2002) Identification of a factor that links apoptotic cells to phagocytes. *Nature* 417: 182–187.
- Jinushi M, Nakazaki Y, Dougan M, Carrasco DR, Mihm M, et al. (2007) MFG-E8-mediated uptake of apoptotic cells by APCs links the pro- and anti-inflammatory activities of GM-CSF. *J Clin Invest* 117: 1902–1913.
- Hanayama R, Tanaka M, Miyasaka K, Aozasa K, Koike M, et al. (2004) Autoimmune disease and impaired uptake of apoptotic cells in MFG-E8-deficient mice. *Science* 304: 1147–1150.
- Hu CY, Wu CS, Tsai HF, Chang SK, Tsai WI, et al. (2009) Genetic polymorphism in milk fat globule-EGF factor 8 (MFG-E8) is associated with systemic lupus erythematosus in human. *Lupus* 18: 676–681.
- Silvestre JS, Thery C, Hamard G, Boddart J, Aguilar B, et al. (2005) Lactadherin promotes VEGF-dependent neovascularization. *Nat Med* 11: 499–506.
- Young RW, Bok D (1969) Participation of the retinal pigment epithelium in the rod outer segment renewal process. *J Cell Biol* 42: 392–403.
- Edwards RB, Szamier RB (1977) Defective phagocytosis of isolated rod outer segments by RCS rat retinal pigment epithelium in culture. *Science* 197: 1001–1003.
- Nandrot E, Dufour EM, Provost AC, Pequignot MO, Bonnel S, et al. (2000) Homozygous deletion in the coding sequence of the c-mer gene in RCS rats unravels general mechanisms of physiological cell adhesion and apoptosis. *Neurobiol Dis* 7: 586–599.
- D’Cruz PM, Yasumura D, Weir J, Matthes MT, Abderrahim H, et al. (2000) Mutation of the receptor tyrosine kinase gene *Mertk* in the retinal dystrophic RCS rat. *Hum Mol Genet* 9: 645–651.
- Finnemann SC, Bonilha VL, Marmorstein AD, Rodriguez-Boulan E (1997) Phagocytosis of rod outer segments by retinal pigment epithelial cells requires alpha(v)beta5 integrin for binding but not for internalization. *Proc Natl Acad Sci U S A* 94: 12932–12937.
- Burgess BL, Abrams TA, Nagata S, Hall MO (2006) MFG-E8 in the retina and retinal pigment epithelium of rat and mouse. *Mol Vis* 12: 1437–1447.
- Nandrot EF, Anand M, Almeida D, Atabai K, Sheppard D, et al. (2007) Essential role for MFG-E8 as ligand for alphavbeta5 integrin in diurnal retinal phagocytosis. *Proc Natl Acad Sci U S A* 104: 12005–12010.
- Houssier M, Raoul W, Lavalette S, Keller N, Guillonneau X, et al. (2008) CD36 deficiency leads to choroidal involution via COX2 down-regulation in rodents. *PLoS Med* 5: e39.
- Friedman DS, O’Colmain BJ, Munoz B, Tomany SC, McCarty C, et al. (2004) Prevalence of age-related macular degeneration in the United States. *Arch Ophthalmol* 122: 564–572.
- Sarks SH (1976) Ageing and degeneration in the macular region: a clinicopathological study. *Br J Ophthalmol* 60: 324–341.
- Rosenfeld PJ, Brown DM, Heier JS, Boyer DS, Kaiser PK, et al. (2006) Ranibizumab for neovascular age-related macular degeneration. *N Engl J Med* 355: 1419–1431.
- Klein R, Peto T, Bird A, Vannewkirk MR (2004) The epidemiology of age-related macular degeneration. *Am J Ophthalmol* 137: 486–495.

Author Contributions

Conceived and designed the experiments: WR FS. Performed the experiments: WR LP SL SC NK SK BC XG FS FBC SYC HB. Analyzed the data: WR DAT CC CT FS. Wrote the paper: WR FS.

21. Ding X, Patel M, Chan CC (2009) Molecular pathology of age-related macular degeneration. *Prog Retin Eye Res* 28: 1–18.
22. Augood CA, Vingerling JR, de Jong PT, Chakravarthy U, Seland J, et al. (2006) Prevalence of age-related maculopathy in older Europeans: the European Eye Study (EUREYE). *Arch Ophthalmol* 124: 529–535.
23. Bird AC, Bressler NM, Bressler SB, Chisholm IH, Coscas G, et al. (1995) An international classification and grading system for age-related maculopathy and age-related macular degeneration. The International ARM Epidemiological Study Group. *Surv Ophthalmol* 39: 367–374.
24. Vinding T, Appleyard M, Nyboe J, Jensen G (1992) Risk factor analysis for atrophic and exudative age-related macular degeneration. An epidemiological study of 1000 aged individuals. *Acta Ophthalmol (Copenh)* 70: 66–72.
25. Klein R, Klein BE, Linton KL, DeMets DL (1993) The Beaver Dam Eye Study: the relation of age-related maculopathy to smoking. *Am J Epidemiol* 137: 190–200.
26. Combadiere C, Feumi C, Raoul W, Keller N, Rodero M, et al. (2007) CX3CR1-dependent subretinal microglia cell accumulation is associated with cardinal features of age-related macular degeneration. *J Clin Invest* 117: 2920–2928.
27. Baatz H, Poupel L, Coudert M, Sennlaub F, Combadiere C (2009) [Polymorphisms of complement factor genes and age-related macular degeneration in a German population]. *Klin Monbl Augenheilkd* 226: 654–658.
28. Sasienski PD (1997) From genotypes to genes: doubling the sample size. *Biometrics* 53: 1253–1261.
29. Tregouet DA, Garelle V (2007) A new JAVA interface implementation of THESIAS: testing haplotype effects in association studies. *Bioinformatics* 23: 1038–1039.
30. Paques M, Guyomard JL, Simonutti M, Roux MJ, Picaud S, et al. (2007) Panretinal, high-resolution color photography of the mouse fundus. *Invest Ophthalmol Vis Sci* 48: 2769–2774.
31. Swaroop A, Branham KE, Chen W, Abecasis G (2007) Genetic susceptibility to age-related macular degeneration: a paradigm for dissecting complex disease traits. *Hum Mol Genet* 16 Spec No. 2: R174–182.
32. Green WR, Enger C (1993) Age-related macular degeneration histopathologic studies. The 1992 Lorenz E. Zimmerman Lecture. *Ophthalmology* 100: 1519–1535.
33. Atabai K, Jame S, Azhar N, Kuo A, Lam M, et al. (2009) Mfge8 diminishes the severity of tissue fibrosis in mice by binding and targeting collagen for uptake by macrophages. *J Clin Invest* 119: 3713–3722.
34. Kwak N, Okamoto N, Wood JM, Campochiaro PA (2000) VEGF is major stimulator in model of choroidal neovascularization. *Invest Ophthalmol Vis Sci* 41: 3158–3164.
35. Kamizuru H, Kimura H, Yasukawa T, Tabata Y, Honda Y, et al. (2001) Monoclonal antibody-mediated drug targeting to choroidal neovascularization in the rat. *Invest Ophthalmol Vis Sci* 42: 2664–2672.
36. Sugano G, Bernard-Pierrot I, Lac M, Battail C, Allory Y, et al. (2010) Milk fat globule-epidermal growth factor-factor VIII (MFGE8)/lactadherin promotes bladder tumor development. *Oncogene* 30: 642–653.
37. Nandrot EF, Finnemann SC (2008) Lack of alpha5beta1 integrin receptor or its ligand MFG-E8: distinct effects on retinal function. *Ophthalmic Res* 40: 120–123.