

# International association for the study of lung cancer/american thoracic society/european respiratory society international multidisciplinary classification of lung adenocarcinoma.

William D. Travis, Elisabeth Brambilla, Masayuki Noguchi, Andrew G. Nicholson, Kim R. Geisinger, Yasushi Yatabe, David G. Beer, Charles A. Powell, Gregory J. Riely, Paul E. van Schil, et al.

#### ▶ To cite this version:

William D. Travis, Elisabeth Brambilla, Masayuki Noguchi, Andrew G. Nicholson, Kim R. Geisinger, et al.. International association for the study of lung cancer/american thoracic society/european respiratory society international multidisciplinary classification of lung adenocarcinoma.. Journal of Thoracic Oncology, 2011, 6 (2), pp.244-85. 10.1097/JTO.0b013e318206a221. inserm-00561753

# HAL Id: inserm-00561753 https://inserm.hal.science/inserm-00561753

Submitted on 1 Feb 2012

**HAL** is a multi-disciplinary open access archive for the deposit and dissemination of scientific research documents, whether they are published or not. The documents may come from teaching and research institutions in France or abroad, or from public or private research centers.

L'archive ouverte pluridisciplinaire **HAL**, est destinée au dépôt et à la diffusion de documents scientifiques de niveau recherche, publiés ou non, émanant des établissements d'enseignement et de recherche français ou étrangers, des laboratoires publics ou privés.



# IASLC/ATS/ERS INTERNATIONAL MULTIDISCIPLINARY CLASSIFICATION OF LUNG ADENOCARCINOMA;

William D. Travis† 1

Elisabeth Brambilla† 2

Masayuki Noguchi† 3

Andrew G. Nicholson† 4

Kim R. Geisinger† 5

Yasushi Yatabe† 6

David G. Beer† 7

Charles A. Powell† 8

Gregory J. Riely† 9

Paul E. Van Schil† 10

Kavita Garg† 11

John H.M. Austin† 12

Hisao Asamura† 13

Valerie W. Rusch† 14

Fred R. Hirsch† 15

Giorgio Scagliotti† 16

Tetsuya Mitsudomi† 17

Rudolf M. Huber† 18

Yuichi Ishikawa† 19

James Jett† 20

Montserrat Sanchez-Cespedes† 21

Jean-Paul Sculier† 22

Takashi Takahashi† 23

Masahiro Tsuboi† 24

Johan Vansteenkiste† 25

Ignacio Wistuba† 26

Pan-Chyr Yang† 27

Denise Aberle 28

Christian Brambilla 29

Douglas Flieder 30

Wilbur Franklin 31

Adi Gazdar 32

Michael Gould 33

Philip Hasleton 34

Douglas Henderson 35

Bruce Johnson 36

David Johnson 37 Keith Kerr 38 Keiko Kuriyama 39 Jin Soo Lee 40 Vincent A. Miller 41 Iver Petersen 42 Victor Roggli 43 Rafael Rosell 44 Nagahiro Saijo 45 Erik Thunnissen 46 Ming Tsao 47 David Yankelewitz 48

# Affiliations for co-authors listed in Appendix

†Writing Committee ‡International Association for the Study of Lung Cancer (IASLC), American Thoracic Society (ATS), European Respiratory Society (ERS)

#### **ADDRESS CORRESPONDENCE TO:**

William Travis, M.D.

Memorial Sloan Kettering Cancer Center

Department of Pathology

1275 York Avenue

New York, NY 10065

Phone: 212 639 3325

Fax: 212-717-3576; 646 422 2016

Email: travisw@mskcc.org

#### **ABSTRACT**

Introduction: Adenocarcinoma is the most common histologic type of lung cancer. In order to address advances in oncology, molecular biology, pathology, radiology and surgery of lung adenocarcinoma, an international multidisciplinary classification was sponsored by the International Association for the Study of Lung Cancer (IASLC), American Thoracic Society (ATS), and European Respiratory Society (ERS). This new adenocarcinoma classification is needed to provide uniform terminology and diagnostic criteria, especially for bronchioloalveolar carcinoma (BAC), the overall approach to small non-resection cancer specimens and for multidisciplinary strategic management of tissue for molecular and immunohistochemical studies.

Methods: An international core panel of experts representing all three societies was formed with oncologists/pulmonologists, pathologists, radiologists, molecular biologists and thoracic surgeons. A systematic review was performed under the guidance of the ATS Documents Development and Implementation Committee. The search strategy identified 11368 citations of which 312 articles met specified eligibility criteria and were retrieved for full text review. A series of meetings were held to discuss the development of the new classification, to develop the recommendations and to write the current document. Recommendations for key questions were graded by strength and quality of the evidence according to the Grades of Recommendation, Assessment, Development and Evaluation (GRADE) approach.

**Results:** The classification addresses both resection specimens, as well as, small biopsies and cytology. The terms bronchioloalveolar carcinoma (BAC) and mixed subtype adenocarcinoma are no longer used. For resection specimens, new concepts are introduced such

as adenocarcinoma *in situ* (AIS) and minimally invasive adenocarcinoma (MIA) for small solitary adenocarcinomas with either pure lepidic growth (AIS) and predominant lepidic growth with ≤5mm invasion (MIA) to define patients who, if they undergo complete resection, will have 100% or near 100% disease specific survival, respectively. AIS and MIA are usually non-mucinous, but rarely may be mucinous. Invasive adenocarcinomas are classified by predominant pattern after using comprehensive histologic subtyping with lepidic (formerly most mixed subtype tumors with nonmucinous BAC), acinar, papillary and solid patterns; micropapillary is added as a new histologic subtype. Variants include invasive mucinous adenocarcinoma (formerly mucinous BAC), colloid, fetal and enteric adenocarcinoma.

This classification provides guidance for small biopsies and cytology specimens, as approximately 70 percent of lung cancers are diagnosed in such samples. Non-small cell lung carcinomas (NSCLC), in patients with advanced stage disease, are to be classified into more specific types such as adenocarcinoma or squamous cell carcinoma, whenever possible for several reasons: 1), adenocarcinoma or NSCLC not otherwise specified (NOS) should be tested for *EGFR* mutations since the presence of these mutations is predictive of responsiveness to EGFR tyrosine kinase inhibitors, 2) adenocarcinoma histology is a strong predictor for improved outcome with pemetrexed therapy compared to squamous cell carcinoma, and 3) potential lifethreatening hemorrhage may occur in patients with squamous cell carcinoma who receive bevacizumab. If the tumor cannot be classified based on light microscopy alone, special studies such as immunohistochemistry and/or mucin stains should be applied to classify the tumor further. Use of the term NSCLC NOS should be minimized.

**Conclusions:** This new classification strategy is based on a multidisciplinary approach to diagnosis of lung adenocarcinoma, that incorporates clinical, molecular, radiologic, and surgical

issues, but it is primarily based on histology. This classification is intended to support clinical practice as well as research investigation and clinical trials. As *EGFR* mutation is a validated predictive marker for response and progression-free survival (PFS) with EGFR tyrosine kinase inhibitors (TKIs) in advanced lung adenocarcinoma, we recommend that patients with advanced adenocarcinomas be tested for *EGFR* mutation. This has implications for strategic management of tissue, particularly for small biopsies and cytology samples, to maximize high quality tissue available for molecular studies.

Potential impact for TNM staging include adjustment of the size T factor according to only the invasive component 1) pathologically in invasive tumors with lepidic areas or 2) radiologically by measuring the solid component of part-solid nodules.

**Key words:** lung; adenocarcinoma; classification; histologic; pathology; oncology; pulmonary; radiology; computed tomography; molecular; EGFR; KRAS; EML4-ALK; gene profiling; gene amplification; surgery; limited resection; bronchioloalveolar carcinoma; lepidic; acinar; papillary; micropapillary; solid; adenocarcinoma *in situ*; minimally invasive adenocarcinoma; colloid; mucinous cystadenocarcinoma; enteric; fetal; signet ring; clear cell; frozen section; TTF-1, p63.

#### **CONTENTS:**

#### **EXECUTIVE SUMMARY**

#### INTRODUCTION

Rationale for a Change in the Approach to Classification of Lung Adenocarcinoma Need for a Multidisciplinary Approach to Diagnosis of Lung Adenocarcinoma

#### **METHODOLOGY**

Objectives Participants Evidence Meetings Validation

#### PATHOLOGIC CLASSIFICATION

#### CLASSIFICATION FOR RESECTION SPECIMENS

**Preinvasive Lesions** 

Atypical adenomatous hyperplasia

Adenocarcinoma in situ, non-mucinous and/or mucinous

Minimally Invasive Adenocarcinoma, Non-Mucinous And/Or Mucinous

**Invasive Adenocarcinoma** 

Lepidic predominant adenocarcinoma

Acinar predominant adenocarcinoma

Papillary predominant adenocarcinoma

Micropapillary predominant adenocarcinoma

Solid predominant adenocarcinoma

#### **Variants**

Invasive mucinous adenocarcinoma

Colloid adenocarcinoma

Fetal adenocarcinoma

**Enteric adenocarcinoma** 

Clear cell and signet ring cell features

#### CLASSIFICATION FOR SMALL BIOPSIES AND CYTOLOGY

#### GRADING OF ADENOCARCINOMAS

Strategic Use of Pathologic Specimens for Molecular Studies

**Pathology Recommendations** 

**Additional Pathology Consideration For Good Practice** 

**Pathology Research Recommendations** 

#### **CLINICAL FEATURES**

Clinical Implications of Histology and Molecular Testing:

**Surgically Resectable NSCLC:** 

**Clinical Recommendation** 

**Additional Clinical Consideration for Good Practice** 

**Clinical Research Recommendations** 

#### **MOLECULAR FEATURES**

Histogenetic Origins of Lung Adenocarcinoma Subtypes

**Histologic Molecular Correlations** 

Lung cancers with ALK translocations

Lung Adenocarcinoma Gene Expression Analyses, Copy Number Analyses of Lung

Adenocarcinoma Subtypes

**Multiple Pulmonary Nodules** 

Molecular Differences in Metastases versus Primary Tumors

Molecular prognostic factors

**Molecular Research Recommendations** 

#### RADIOLOGIC FEATURES

Radiologic Spectrum According to Histologic Subtype

Size and growth rate of lesions.

Multiple primary lung cancers

Positron emission tomography (PET scanning).

Magnetic resonance

Imaging-guided percutaneous needle biopsy for molecular and immunohistochemical correlations

**Radiology Recommendations** 

**Additional Radiology Considerations for Good Practice** 

**Radiology Research Recommendations** 

#### SURGICAL FEATURES

Is sublobar (limited) resection adequate oncologic treatment for some early adenocarcinomas?

Can computed tomography (CT) be used to select patients for sublobar resection?

Is there a difference in outcome between VATS versus thoracotomy in the treatment of early stage lung adenocarcinoma?

What can be expected of pathologists at frozen section?

Should a systematic lymph node dissection be performed in every early stage adenocarcinoma?

**Multiple lesions** 

**Surgery Research Recommendations** 

#### CLASSIFICATION IN A LOW RESOURCE SETTING

**Pathologic Classification** 

Resection Specimens

Small biopsies and Cytology

Clinical, Radiologic and Surgical Approach to Aid Management of Patients in the Absence of Molecular or Immunohistochemical Data

#### IMPLICATIONS OF THIS CLASSIFICATION FOR TNM STAGING

#### **EXECUTIVE SUMMARY**

#### **INTRODUCTION:**

Due to the rapid advances in clinical, radiologic, pathologic and molecular aspects of lung adenocarcinoma there is a need to improve the existing World Health Organization (WHO) classification and to use a multidisciplinary approach. The term bronchioloalveolar carcinoma (BAC) also needs re-evaluation as it is used for widely divergent clinical, radiologic, pathologic and molecular subsets of patients. In resected lung adenocarcinomas, since the former "mixed subtype" category accounts for over 90% of all cases and there is great heterogeneity in clinical, radiologic, pathologic and molecular features, a better way is needed to subclassify these tumors. All previous WHO classifications have addressed histologic classification primarily based on resection specimens. Since only 30% of lung cancers are resectable, the vast majority of lung cancer patients present with advanced disease and are diagnosed based on small biopsy and cytology specimens. Due to the recent understanding that histologic typing and *EGFR* mutation status are important for selection of chemotherapy for advanced lung adenocarcinoma patients, there is a great need for a new classification that addresses diagnostic issues and strategic management of tissue to allow for molecular testing in small biopsy and cytology specimens.

#### **Methods:**

The International Association for the Study of Lung Cancer (IASLC), American Thoracic Society (ATS) and European Respiratory Society (ERS) developed an international core panel of experts with oncologists/respiratory physicians, pathologists, radiologists, molecular biologists and thoracic surgeons. The new classification was developed based upon discussions at a series of meetings between March 2008 and December 2009 and a systematic review supported by members of the ATS Documents Development and Implementation Committee. We used the Grading of Recommendations Assessment, Development and Evaluation (GRADE) approach to rate the quality of evidence. If applicable, recommendations are expressed as either strong or weak (also known as conditional) and the evidence is graded in four levels (high, moderate, low and very low) following the assessment of eight criteria that influence the confidence in the estimates of effect for the evaluated outcomes. Official notification of approval of the document by the Board of Directors of the ATS and ERS was received on November 8, 2010.

#### **GOALS:**

The goals of this project were: 1) To develop a multidisciplinary subclassification of lung adenocarcinoma; a) To resolve the ongoing discrepancy in the pathologic vs clinical use of the term BAC - which currently defines 100% vs 5-20% 5-year survival, respectively, depending on the definition being used; b) To achieve an international standard for histologic subclassification of lung adenocarcinomas; and c) To define clinical/histologic/radiologic/molecular subtypes of lung adenocarcinoma, and 2) To achieve an international consensus that will result in widespread acceptance of this classification.

#### MAJOR CHANGES IN CLASSIFICATION

This classification outlines multiple major changes in lung adenocarcinoma classification. First, the diagnosis is best established using a multidisciplinary approach. Second, this classification addresses terminology and criteria for diagnosis of lung cancer in small biopsies and cytology, due to the need for EGFR mutation testing in advanced lung adenocarcinoma patients and the need to avoid using bevacizumab and pemetrexed chemotherapy in patients with squamous cell carcinoma. Also, due to the need for EGFR mutation testing in advanced lung cancer patients, optimal tissue management in these small tissue samples is essential to allow not only for diagnosis but also molecular testing. This requires institutional multidisciplinary coordination to streamline the procurement and processing of specimens for timely diagnosis and molecular testing. Third, use of the term bronchioloalveolar carcinoma (BAC) is discontinued and concepts of adenocarcinoma in situ (AIS) and minimally invasive adenocarcinoma (MIA) are introduced. Fourth, for overtly invasive adenocarcinomas, comprehensive histologic subtyping and classification by the predominant subtype is recommended to better stratify tumors previously classified as mixed subtype. Fifth, overtly invasive tumors previously classified as mucinous BAC are now classified as invasive mucinous adenocarcinoma. Finally, implications of this classification for TNM staging include potential improvement in predicting prognosis using invasive size rather than total size in tumors with a lepidic component and better comparison of multiple adenocarcinomas to distinguish metastases from multiple primaries with the aid of comprehensive histologic subtyping.

#### RECOMMENDATIONS

The committee makes the following recommendations:

#### PATHOLOGY RECOMMENDATIONS

- 1) We recommend discontinuing the use of the term "BAC". (strong recommendation, low quality evidence).
- 2) For small (≤ 3 cm), solitary adenocarcinomas with pure lepidic growth, we recommend the term "Adenocarcinoma *in situ*" (AIS) that defines patients who should have 100% disease-specific survival, if the lesion is completely resected. (strong recommendation, moderate quality evidence). Remark: Most AIS are nonmucinous, rarely are they mucinous.
- 3) For small (≤ 3cm), solitary, adenocarcinomas with predominant lepidic growth and small foci of invasion measuring ≤0.5 cm, we recommend a new concept of "Minimally invasive adenocarcinoma" (MIA) to define patients who should have near 100%, disease-specific survival, if completely resected. (strong recommendation, low quality evidence). Remark: Most MIA are nonmucinous, rarely are they mucinous.
- 4) For invasive adenocarcinomas, we suggest comprehensive histologic subtyping be used to assess histologic patterns semiquantitatively in 5% increments, choosing a single predominant pattern. We also suggest that individual tumors be classified according to the predominant pattern and that the percentages of the subtypes be reported. (weak recommendations, low quality evidence).
- 5) In patients with multiple lung adenocarcinomas, we suggest comprehensive histologic subtyping in the comparison of the complex, heterogeneous mixtures of histologic

- patterns to determine if the tumors are metastases or separate synchronous or metachronous primaries (weak recommendation, low quality evidence).
- 6) For non-mucinous adenocarcinomas previously classified as mixed subtype where the predominant subtype consists of the former non-mucinous BAC, we recommend use of the term lepidic predominant adenocarcinoma (LPA) and discontinuing the term "mixed subtype" (strong recommendation, low quality evidence).
- 7) In patients with early stage adenocarcinoma, we recommend the addition of "micropapillary predominant adenocarcinoma", when applicable, as a major histologic subtype due to its association with poor prognosis (strong recommendation, low quality evidence).
- 8) For adenocarcinomas formerly classified as mucinous BAC we recommend they be separated from the adenocarcinomas formerly classified as non-mucinous BAC and depending on the extent of lepidic versus invasive growth that they be classified as mucinous AIS, mucinous MIA, or for overtly invasive tumors "invasive mucinous adenocarcinoma" (weak recommendation, low quality evidence).
- 9) For small biopsies and cytology, we recommend that NSCLC be further classified into a more specific type, such as adenocarcinoma or squamous cell carcinoma, whenever possible (strong recommendation, moderate quality evidence).
- 10) We recommend that the term NSCLC not otherwise specified (NOS) be used as little as possible and we recommend it be applied only when a more specific diagnosis is not possible by morphology and/or special stains (strong recommendation, moderate quality evidence).

# **Pathology Considerations for Good Practice:**

- 1) When a diagnosis is made in a small biopsy or cytology specimen in conjunction with special studies, it should be clarified whether the diagnosis was established based on light microscopy alone or if special stains were required.
- 2) Tissue specimens should be managed not only for diagnosis but also to maximize the amount of tissue available for diagnostic studies.
- 3) To guide therapy for patients with advanced lung adenocarcinoma, each institution should develop a multidisciplinary team that coordinates the optimal approach to obtaining and processing biopsy/cytology specimens to provide expeditious diagnostic and molecular results.
- 4) The terms AIS or MIA should not be used in small biopsies or cytology specimens. If a non-invasive pattern is present in a small biopsy, it should be referred to as lepidic growth.
- 5) The term large cell carcinoma should not be used for diagnosis in small biopsy or cytology specimens and should be restricted to resection specimens where the tumor is thoroughly sampled to exclude a differentiated component.
- 6) When paired cytology and biopsy specimens exist, they should be reviewed together to achieve the most specific and nondiscordant diagnoses.
- 7) Cell blocks should be prepared from cytology samples including pleural fluids.
- 8) The term *non-squamous cell carcinoma* should not be used by pathologists in diagnostic reports. It is a categorization used by clinicians to define groups of patients with several histologic types who can be treated in a similar manner; in small

- biopsies/cytology pathologists should classify NSCLC as adenocarcinoma, squamous cell carcinoma, NSCLC-NOS or other terms outlined in **Table 2** or Figure 9.
- 9) The above strategy for classification of adenocarcinoma versus other histologies and the terminology in **Table 2** and Figure 9, should be used in routine diagnosis as well as future research and clinical trials, so that there is uniform classification of disease cohorts in relation to tumor subtypes and data can be stratified according to diagnoses made by light microscopy alone versus diagnoses requiring special stains.
- 10) Tumors that show sarcomatoid features, such as marked nuclear pleomorphism, malignant giant cells or spindle cell morphology should be preferentially regarded as adenocarcinoma or squamous cell carcinoma if clear glandular or squamous features are present respectively, as this is apt to influence management. If such features are not present, the term "poorly differentiated non-small cell carcinoma with giant and/or spindle cell features" (depending on what feature is present) should be used.
- 11) Neuroendocrine immunohistochemical markers should only be performed in cases where there is suspected neuroendocrine morphology. If neuroendocrine morphology is not suspected, neuroendocrine markers should not be performed.

# **CLINICAL RECOMMENDATION**

In patients with advanced lung adenocarcinoma we recommend testing for *EGFR* mutation (strong recommendation, moderate quality evidence).

Remarks: This is a strong recommendation because potential benefits clearly outweigh harms. This recommendation assumes that correct classification by *EGFR* mutation status is associated with important benefit based upon randomized phase 3 clinical trials of EGFR TKI therapy which demonstrate a predictive benefit for response rate and progression-free survival, but not overall survival, as well as subset analyses of multiple additional studies.

#### **Clinical Consideration for Good Practice**

If molecular testing is planned, appropriate biopsy methods should be utilized to
obtain sufficient tissue for both pathologic diagnosis and molecular analyses and the
specimens should be handled appropriately.

#### RADIOLOGY RECOMMENDATIONS

1) When an opacity in the lung adenocarcinoma spectrum is either a pure ground glass nodule (GGN) or part-solid nodule with a predominant ground-glass component, we recommend that the term BAC no longer be used. These tumors should be classified by the new terms: AIS, MIA, and LPA (strong recommendation, low quality evidence).

2) For overtly invasive adenocarcinomas previously classified as mucinous BAC, we recommend they be separated from non-mucinous adenocarcinomas and be classified as invasive mucinous adenocarcinoma (strong recommendation, moderate quality evidence).

Remark: At CT, this entity is usually solid or mostly-solid, has frequent air bronchograms, shows a lobar or multilobar distribution and frequently consists of multiple nodular or consolidative opacities (former term multicentric BAC).

# **Radiology Considerations for Good Practice**

- 1) Radiologists performing biopsies should obtain sufficient tissue not only for traditional microscopic analysis, but also for immunohistochemical and molecular analysis.
- 2) Thin-section CT technique should be used for part solid lesions to record the size of a) the solid component and b) total tumor size including both solid and ground-glass components.
- 3) Changes in shape, size and attenuation help determine follow-up and when intervention is appropriate.

# **Conclusions**

In the rapidly progressing field of lung adenocarcinoma this classification brings together many recent advances that will significantly impact diagnosis and management for these patients. A multidisciplinary team approach is needed, particularly for the vast majority of lung

adenocarcinoma patients who present in advanced stage where small biopsies and cytology specimens need to be obtained and processed in such a way to assure not only accurate histologic diagnosis, but also expedited processing for molecular testing. For the first time, standardized terminology and criteria are provided for diagnosis of adenocarcinoma in small biopsy and cytology specimens. For patients with resected lung adenocarcinomas, the old term BAC is discontinued and new terms of AIS, MIA, LPA are introduced. The old term "mixed subtype" is also no longer used and overtly invasive tumors are classified according to the predominant subtype. This approach needs to be tested to validate preliminary data suggesting it may help stratify prognostic subsets of overtly invasive tumors and that the size T-factor may be best measured based on size of the invasive component rather than total size in tumors cases with lepidic components.

# **INTRODUCTION**

#### Rationale for a Change in the Approach to Classification of Lung Adenocarcinoma

Lung cancer is the most frequent cause of major cancer incidence and mortality worldwide. 1, 2 Adenocarcinoma is the most common histologic subtype of lung cancer in most countries, accounting for almost half of all lung cancers. A widely divergent clinical, radiologic, molecular and pathologic spectrum exists within lung adenocarcinoma. As a result, confusion exists and studies are difficult to compare. Despite remarkable advances in understanding of this tumor in the past decade, there remains a need for universally accepted criteria for adenocarcinoma subtypes, in particular tumors formerly classified as bronchioloalveolar carcinoma (BAC). As enormous resources are being spent on trials involving molecular and therapeutic aspects of adenocarcinoma of the lung, the development of standardized criteria are of great importance and should help advance the field, increasing the impact of research and improving patient care. This classification is needed to assist in determining patient therapy and predicting outcome.

#### Need for a Multidisciplinary Approach to Diagnosis of Lung Adenocarcinoma

One of the major outcomes of this project is the recognition that the diagnosis of lung adenocarcinoma requires a multidisciplinary approach. The classifications of lung cancer published by the WHO in 1967, 1981 and 1999, were written primarily by pathologists for pathologists. <sup>5-7</sup> Only in the 2004 revision were relevant genetics and clinical information introduced. <sup>4</sup> However, due to remarkable advances over the last six years in our understanding of lung adenocarcinoma, particularly in area of medical oncology, molecular biology and radiology, there is a pressing need for a revised classification, based not on pathology alone, but rather on

an integrated multidisciplinary platform. In particular, there are two major areas of interaction between specialties that are driving the need for our multidisciplinary approach to classification of lung adenocarcinoma: 1) in patients with advanced non-small cell lung cancer recent progress in molecular biology and oncology has led to a) discovery of *EGFR* mutation and its prediction of response to EGFR tyrosine kinase inhibitors (TKI's) in adenocarcinoma patients<sup>8-11</sup> and b) the requirement to exclude a diagnosis of squamous cell carcinoma to determine eligibility patients for treatment with pemetrexed, (due to improved efficacy) <sup>12-15</sup> or bevacizumab (due to toxicity). <sup>16,17</sup> and 2) the emergence of radiologic-pathologic correlations between ground-glass vs solid or mixed opacities seen by computed tomography (CT) and BAC vs invasive growth by pathology have opened new opportunities for imaging studies to be used by radiologists, pulmonologists and surgeons for predicting the histologic subtype of adenocarcinomas, <sup>18-21</sup> patient prognosis, <sup>18-23</sup> and improve preoperative assessment for choice of timing and type of surgical intervention. <sup>18-26</sup>

While histologic criteria remain the foundation of this new classification, this document has been developed by pathologists in collaboration with clinical, radiology, molecular and surgical colleagues. This effort has led to the development of terminology and criteria that not only define pathologic entities, but also communicate critical information that is relevant to patient management (**Tables 1 and 2**). The classification also provides recommendations on strategic handling of specimens to optimize the amount of information to be gleaned. The goal is no longer to solely provide the most accurate diagnosis, but also to manage the tissue in a way that immunohistochemical and/or molecular studies can be performed to obtain predictive and prognostic data that will lead to improvement in patient outcomes.

For the first time, this classification addresses an approach to small biopsies and cytology in lung cancer diagnosis (**Table 2**). Recent data regarding EGFR mutation predicting responsiveness to EGFR tyrosine kinase inhibitors, <sup>8-11</sup> toxicities, <sup>16</sup> and therapeutic efficacy <sup>12-15</sup> have established the importance of distinguishing squamous cell carcinoma from adenocarcinoma and NSCLC-NOS in advanced lung cancer patients. Approximately 70% of lung cancers are diagnosed and staged by small biopsies or cytology rather than surgical resection specimens, with increasing use of transbronchial needle aspiration (TBNA), endobronchial ultrasound (EBUS) guided TBNA and esophageal ultrasound (EUS) guided needle aspiration.<sup>27</sup> Within the NSCLC group, most pathologists can identify well- or moderately differentiated squamous cell carcinomas or adenocarcinomas, but specific diagnoses are more difficult with poorly differentiated tumors. Yet, in small biopsies and/or cytology specimens, 10-30% of specimens continue to be diagnosed as NSCLC-NOS. <sup>13, 28, 29</sup>

Proposed terminology to be used in small biopsies is summarized in **Table 2**. Pathologists need to minimize the use of the term NSCLC or NSCLC-NOS on small samples and aspiration and exfoliative cytology, providing as specific a histologic classification as possible to facilitate the treatment approach of medical oncologists.<sup>30</sup>

Unlike previous WHO classifications where the primary diagnostic criteria for as many tumor types as possible were based on hematoxylin and eosin (H&E) examination, this classification emphasizes the use and integration of immunohistochemical [i.e. thyroid transcription factor (TTF-1)/p63 staining], histochemical (i.e. mucin staining) and molecular studies, as specific therapies are driven histologic subtyping. While these techniques should be utilized whenever possible, it is recognized that this may not always be possible and thus a

simpler approach is also provided when only H&E stained slides are available, so this classification may be applicable even in a low resource setting.

# **METHODOLOGY**

#### **Objectives**

This international multidisciplinary classification has been produced as a collaborative effort by the International Association for the Study of Lung Cancer (IASLC), the American Thoracic Society (ATS), and the European Respiratory Society (ERS). The purpose is to provide an integrated clinical, radiologic, molecular and pathologic approach to classification of the various types of lung adenocarcinoma that will help to define categories that have distinct clinical, radiologic, molecular and pathologic characteristics. The goal is to identify prognostic and predictive factors and therapeutic targets.

#### **Participants**

Panel members included thoracic medical oncologists, pulmonologists, radiologists, molecular biologists, thoracic surgeons and pathologists. The supporting associations nominated panel members. The co-chairs were selected by the IASLC. Panel members were selected because of special interest and expertise in lung adenocarcinoma and to provide an international and multidisciplinary representation. The panel consisted of a core group (author list) and a reviewer group (**Appendix 1**).

#### **Evidence**

The panel performed a systematic review with guidance by members of the ATS Documents Development and Implementation Committee. Key questions for this project were generated by each specialty group and a search strategy was developed (Appendix 2). Searches

were performed in June, 2008 with an update in June, 2009 resulting in 11368 citations. These were reviewed to exclude articles that did not have any relevance to the topic of lung adenocarcinoma classification. The remaining articles were evaluated by two observers who rated them by a predetermined set of eligibility criteria using an electronic web based survey program (www.surveymonkey.com) to collect responses.<sup>31</sup> This process narrowed the total number of articles to 312 that were reviewed in detail for a total of 141 specific features. including 17 study characteristics, 35 clinical, 48 pathologic, 16 radiologic, 16 molecular, and 9 surgical (**Appendix 2**). These 141 features were summarized in an electronic database that was distributed to members of the core panel, including the writing committee. Articles chosen for specific data summaries were reviewed and based on analysis of tables from this systematic review, recommendations were made according to the Grades of Recommendation, Assessment, Development, and Evaluation (GRADE). 32-37 Throughout the rest of the document the term GRADE (spelled in capital letters) must be distinguished from histologic grade which is a measure of pathologic tumor differentiation. The GRADE system has two major components: 1) grading the strength of the recommendation and 2) evaluating the quality of the evidence.<sup>32</sup> The strength of recommendations is based on weighing estimates of benefits versus downsides. Evidence was rated as high, moderate or low or very low.<sup>32</sup> The quality of the evidence expresses the confidence in an estimate of effect or an association and whether it is adequate to support a recommendation. After review of all articles, a writing committee met to develop the recommendations with each specialty group proposing the recommendations, votes for or against the recommendation and modifications were conducted after multidisciplinary discussion. If randomized trials were available, we started by assuming high quality but down-graded the quality when there were serious methodological limitations, indirectness in population,

inconsistency in results, imprecision in estimates or a strong suspicion of publication bias. If well-done observational studies were available, low quality evidence was assumed but the quality was upgraded when there was a large treatment effect or a large association, all plausible residual confounders would diminish the effects or if there was a dose-response gradient. <sup>36</sup>We developed *considerations for good practice* related to interventions that usually represent necessary and standard procedures of health care system – such as history taking and physical examination helping patients to make informed decisions, obtaining written consent, or the importance of good communication – when we considered them helpful. In that case we did not perform a grading of the quality of evidence or strength of the recommendations. <sup>38</sup>

#### Meetings

Between March 2008 and December 2009, a series of meetings were held, mostly at Memorial Sloan Kettering Cancer Center (MSKCC), in New York, NY to discuss issues related to lung adenocarcinoma classification and to formulate this document. The core group established a uniform and consistent approach to the proposed types of lung adenocarcinoma.

#### Validation

Separate projects were initiated by individuals involved with this classification effort in an attempt to develop data to test the proposed system. These included projects on small biopsies, <sup>39, 40</sup> histologic grading, <sup>41-43</sup> Stage I adenocarcinomas, <sup>44</sup> small adenocarcinomas from Japan, international multiple pathologist project on reproducibility of recognizing major histologic patterns of lung adenocarcinoma, <sup>45</sup> molecular-histologic correlations, and radiologic-pathologic correlation focused on adenocarcinoma *in situ* (AIS) and minimally invasive adenocarcinoma (MIA).

The new proposals in this classification are based on the best available evidence at the time of writing this document. However, due to the lack of universal diagnostic criteria in the literature, there is a need for future validation studies based on these standardized pathologic criteria with clinical, molecular, radiologic and surgical correlations.

# PATHOLOGIC CLASSIFICATION

Histopathology is the backbone of this classification, but *lung cancer diagnosis is a multidisciplinary process* requiring correlation with clinical, radiologic, molecular and surgical information. Because of the multidisciplinary approach in developing this classification we are recommending significant changes that should improve the diagnosis and classification of lung adenocarcinoma, resulting in therapeutic benefits.

Even after publication of the 1999 and 2004 World Health Organization (WHO)

Classifications, 4,5 the former term BAC continues to be used for a broad spectrum of tumors including 1), solitary small noninvasive peripheral lung tumors with a 100% 5-year survival, 46

2) invasive adenocarcinomas with minimal invasion that have nearly 100% 5-year survival, 47,
483) mixed subtype invasive adenocarcinomas, 49-53 4) mucinous as well as non-mucinous subtypes of tumors formerly known as BAC, 50-52, 54, 55 and 5) widespread advanced disease with a very low survival rate. 4,5 The consequences of confusion from the multiple uses of the former BAC term in the clinical and research arenas have been the subject of many reviews and editorials and are addressed throughout this document. 55-61

#### **Pathology Recommendation #1:**

We recommend discontinuing the use of the term "BAC". Strong recommendation, low quality evidence.

Throughout this manuscript the term BAC (applicable to multiple places in the new classification (Table 3), will be referred to as "former BAC". We understand this will be a major adjustment and suggest initially that when the new proposed terms are used, that it be accompanied in parentheses by "(formerly BAC)". This transition will impact not only clinical practice and research but also cancer registries future analyses of registry data.

#### **CLASSIFICATION FOR RESECTION SPECIMENS**

Multiple studies have shown that patients with small solitary peripheral adenocarcinomas with pure lepidic growth may have 100% 5-year disease-free survival. 46, 62-68 In addition, a growing number of articles suggest that patients with lepidic predominant adenocarcinomas with minimal invasion may also have excellent survival. 47, 48 Recent work has demonstrated that over 90% of lung adenocarcinomas fall into the mixed subtype according to the 2004 WHO classification, so it has been proposed to use comprehensive histologic subtyping to make a semiquantitative assessment of the percentages of the various histologic components: acinar, papillary, micropapillary, lepidic and solid and to classify tumors according to the predominant histologic subtype. 69 This has demonstrated an improved ability to address the complex histologic heterogeneity of lung adenocarcinomas and to improve molecular and prognostic correlations. 69

The new proposed lung adenocarcinoma classification for resected tumors is summarized in **Table 1**.

## PREINVASIVE LESIONS

In the 1999 and 2004 WHO classifications, atypical adenomatous hyperplasia (AAH) was recognized as a preinvasive lesion for lung adenocarcinoma. This is based on multiple studies documenting these lesions as incidental findings in the adjacent lung parenchyma in 5-23% of resected lung adenocarcinomas. To as well as a variety of molecular findings that demonstrate a relationship to lung adenocarcinoma including clonality, KRAS mutation, KRAS mutation, Tr, Tr, RRAS polymorphism, EGFR mutation, p53 expression, loss of heterozygosity, e1 methylation, e1 me

A major change in this classification is the official recognition of adenocarcinoma *in situ* (AIS), as a second preinvasive lesion for lung adenocarcinoma in addition to AAH. In the category of preinvasive lesions, AAH is the counterpart to squamous dysplasia and AIS the counterpart to squamous cell carcinoma *in situ*.

## Atypical adenomatous hyperplasia

Atypical adenomatous hyperplasia (AAH) is a localized, small (usually 0.5 cm or less) proliferation of mildly to moderately atypical type II pneumocytes and/or Clara cells lining alveolar walls and sometimes, respiratory bronchioles (Figure 1 A and B).<sup>4,89,90</sup> Gaps are usually seen between the cells, which consist of rounded, cuboidal, low columnar or "peg" cells with round to oval nuclei (Figure 1B). Intranuclear inclusions are frequent. There is a continuum of morphologic changes between AAH and adenocarcinoma *in situ* (AIS). <sup>4,89,90</sup> A spectrum of cellularity and atypia occurs in AAH. Although some have classified AAH into low and high

grade types, <sup>84, 91</sup> grading is not recommended. <sup>4</sup> Distinction between more cellular and atypical AAH and AIS can be difficult histologically and impossible cytologically.

#### Adenocarcinoma in situ, non-mucinous and/or mucinous

AIS (one of the lesions formerly known as BAC), is a localized small (≤3 cm) adenocarcinoma with growth restricted to neoplastic cells along pre-existing alveolar structures (lepidic growth), lacking stromal, vascular, or pleural invasion. Papillary or micropapillary patterns and intraalveolar tumor cells are absent. AIS is subdivided into non-mucinous and mucinous variants. Virtually all cases of AIS are non-mucinous, consisting of type II pneumocytes and/or Clara cells (Figure 2A and B). There is no recognized clinical significance to the distinction between type II or Clara cells, so this morphologic separation is not recommended. The rare cases of mucinous AIS consist of tall columnar cells with basal nuclei and abundant cytoplasmic mucin; sometimes they resemble goblet cells (Figure 3A and B). Nuclear atypia is absent or inconspicuous in both nonmucinous and mucinous AIS (Figure 2B and 3B). Septal widening with sclerosis is common in AIS, particularly the non-mucinous variant.

Tumors that meet criteria for AIS have formerly been classified as BAC according to the strict definition of the 1999 and 2004 WHO classifications and Type A and B adenocarcinoma according to the 1995 Noguchi Classification. <sup>4, 46</sup> Multiple observational studies on solitary lung adenocarcinomas with pure lepidic growth, smaller than either 2 cm or 3 cm have documented 100% disease free survival. <sup>46, 62-68</sup> While most of these tumors are non-mucinous, two of the 28 tumors reported by Noguchi as type A and B in the 1995 study were mucinous. <sup>46</sup> Small size (≤3)

cm) and a discrete circumscribed border is important, to exclude cases with miliary spread into adjacent lung parenchyma and/or lobar consolidation, particularly for mucinous AIS.

## Pathology Recommendation #2:

For small ( $\leq$  3 cm), solitary adenocarcinomas with pure lepidic growth, we recommend the term "Adenocarcinoma *in situ*" (AIS) that defines patients who should have 100% disease-specific survival, if the lesion is completely resected (strong recommendation, moderate quality evidence).

Remark: Most AIS are nonmucinous, rarely are they mucinous.

# MINIMALLY INVASIVE ADENOCARCINOMA, NON-MUCINOUS AND/OR MUCINOUS

Minimally invasive adenocarcinoma (MIA) is a small, solitary adenocarcinoma, ( $\leq$ 3 cm), with a predominantly lepidic pattern and  $\leq$  5 mm invasion in greatest dimension in any one focus. <sup>47, 48, 92</sup> MIA is usually non-mucinous (Figure 4 A, B and C) but rarely may be mucinous (Figure 5A and B). <sup>44</sup> MIA is, by definition, solitary and discrete. The criteria for MIA can be applied in the setting of multiple tumors only if the other tumors are regarded as synchronous primaries rather than intrapulmonary metastases.

The invasive component to be measured in MIA is defined as follows: 1) histological subtypes other than a lepidic pattern (i.e. acinar, papillary, micropapillary and/or solid) or 2) tumor cells infiltrating myofibroblastic stroma. MIA is excluded if the tumor 1) invades lymphatics, blood vessels, or pleura or 2) contains tumor necrosis. If multiple micro-invasive areas are found in one tumor, the size of the largest invasive area should be measured in the

largest dimension and it should be  $\leq 5$  mm in size. The size of invasion is not the summation of all such foci, if more than one occurs. If the manner of histologic sectioning of the tumor makes it impossible to measure the size of invasion, an estimate of invasive size can be made by multiplying the total percentage of the invasive (non-lepidic) components times the total tumor size.

Evidence for a category of MIA with 100% disease free survival can be found in the 1995 paper by Noguchi, where vascular and/or pleural invasion was found in 10% of the small solitary lung adenocarcinomas that otherwise met the former definition of pure BAC. Even these focally invasive tumors also showed 100% disease free survival. 46 Subsequent papers by Suzuki K et al and Sakurai defined subsets of small lung adenocarcinomas with 100% disease free survival using scar size <5mm and stromal invasion in the area of bronchioloalveolar growth, respectively. 19, 21 More recently articles by Lim Y et al, Borczuk A et al and Maeshima A et al have described patients with MIA defined similar to the above criteria and these have demonstrated near 100% disease-specific or very favorable overall survival. 47, 48, 92 There is very limited data regarding mucinous MIA, however this appears to exist. A mucinous MIA with a minor mixture of a nonmucinous component is being reported.<sup>44</sup> The recent report by Sawada of localized mucinous BAC may have included a few cases of mucinous AIS or MIA, but details of the pathology is not specific enough to be certain. 93 A recent series of surgically resected solitary mucinous BAC did not document histologically whether focal invasion was present or not, so AIS vs MIA status cannot be determined, but all eight patients with tumors measuring ≤3 cm had 100% overall 5- year survival rates. 94 Presentation as a solitary mass, small size and a discrete circumscribed border are important, to exclude cases of miliary involvement of adjacent lung parenchyma and/or lobar consolidation, particularly for mucinous AIS.

#### Pathology Recommendation #3

For small ( $\leq$  3cm), solitary, adenocarcinomas with predominant lepidic growth and small foci of invasion measuring  $\leq$ 0.5 cm, we recommend a new concept of "Minimally invasive adenocarcinoma" (MIA) to define patients with who have near 100%, disease-specific survival, if completely resected (strong recommendation, low quality evidence).

Remark: Most MIA are nonmucinous, rarely are they mucinous.

#### Tumor size and Specimen Processing Issues for AIS and MIA

The diagnosis of AIS or MIA cannot be firmly established without entire histologic sampling of the tumor. If tumor procurement is performed it should be done strategically as discussed in the molecular section.

Because most of the literature on the topic of AIS and MIA deal with tumors 2.0 or 3.0 cm or less, there is insufficient evidence to support that 100% disease free survival can occur in completely resected, solitary tumors suspected to be AIS or MIA that are larger than 3.0 cm. Until data validate 100% disease free survival for completely resected, solitary, adenocarcinomas larger than 3.0 cm suspected to be AIS or MIA after complete sampling, the term "lepidic predominant adenocarcinoma, suspect AIS or MIA" is suggested. If such a tumor larger than 3.0 cm has not been completely sampled, the term "lepidic predominant adenocarcinoma" is best applied with a comment that an invasive component cannot be excluded.

#### INVASIVE ADENOCARCINOMA

As invasive adenocarcinomas represent over 70-90% of surgically resected lung cases, one of the most important aspects of this classification is to present a practical way to address these tumors that are composed of a complex heterogeneous mixture of histologic subtypes. This complex mixture of histologic subtypes has presented one of the greatest challenges to classification of invasive lung adenocarcinomas. In recent years, multiple independent research groups have begun to classify lung adenocarcinomas according to the most predominant subtype.

43, 44, 69, 95-102 This approach provides better stratification of the "mixed subtype" lung adenocarcinomas according to the 1999/2004 WHO Classifications and has allowed for novel correlations between histologic subtypes and both molecular and clinical features. 43, 44, 69, 95-102

In the revised classification, the term "predominant" is appended to all categories of invasive adenocarcinoma, as the vast majority of these tumors consist of mixtures of the histologic subtypes (Figure 6A-C). This replaces the use of the term *adenocarcinoma*, *mixed subtype*. Semiquantitative recording of the patterns in 5% increments encourages the observer to identify all patterns that may be present, rather than focusing on a single pattern (i.e. lepidic growth). This method provides a basis for choosing the predominant pattern. While most previous studies on this topic used 10% increments, using 5% allows for greater flexibility in choosing a predominant subtype when tumors have two patterns with relatively similar percentages; it also avoids the need to use 10% for small amounts of components that may be prognostically important such as micropapillary or solid patterns. Recording of these percentages also makes it clear to the reader of a report when a tumor has relatively even mixtures of several patterns versus a single dominant pattern. In addition, it provides a way to compare the histology of multiple adenocarcinomas (see below). <sup>102</sup> This approach may also provide a basis for

architectural grading of lung adenocarcinomas.<sup>43</sup> A recent reproducibility study of classical and difficult selected images of the major lung adenocarcinoma subtypes circulated among a panel of 26 expert lung cancer pathologists documented kappa values of 0.77 +/- 0.07 and 0.38 +/- 0.14, respectively.<sup>45</sup> This study did not test recognition of predominant subtype.

#### **Pathology Recommendation #4**

For invasive adenocarcinomas, we suggest comprehensive histologic subtyping be used to assess histologic patterns semiquantitatively in 5% increments, choosing a single predominant pattern. Individual tumors are then classified according to the predominant pattern and the percentages of the subtypes are also reported (weak recommendation, low quality evidence).

#### Histologic Comparison of Multiple Adenocarcinomas and Impact on Staging

Comprehensive histologic subtyping can be useful in comparing multiple lung adenocarcinomas in order to distinguish multiple primary tumors from intrapulmonary metastases. This has a great impact on staging for patients with multiple lung adenocarcinomas. Recording the percentages of the various histologic types in 5% increments, not just the most predominant type, allows these data to be used to compare multiple adenocarcinomas, particularly if the slides of a previous tumor are not available at the time of review of the additional lung tumors. <sup>102</sup> In addition to comprehensive histologic subtyping, other histologic features of the tumors such as cytologic (clear cell or signet ring features) or stromal (desmoplasia or inflammation) characteristics may be helpful to compare multiple tumors. <sup>102</sup>

#### **Pathology Recommendation #5:**

In patients with multiple lung adenocarcinomas, we suggest comprehensive histologic subtyping may facilitate in the comparison of the complex, heterogeneous mixtures of histologic patterns to determine if the tumors are metastases or separate synchronous or metachronous primaries (weak recommendation, low quality evidence).

Lepidic predominant adenocarcinoma (LPA) typically consists of bland pneumocytic cells (type II pneumocytes or Clara cells) growing along the surface of alveolar walls similar to the morphology defined in the above section on AIS and MIA (Figure 6A and B). Invasive adenocarcinoma is present in at least one focus measuring more than 5 mm in greatest dimension. Invasion is defined as 1) histological subtypes other than a lepidic pattern (i.e. acinar, papillary, micropapillary and/or solid) or 2) myofibroblastic stroma associated with invasive tumor cells (Figure 6C).. The diagnosis of LPA rather than MIA is made if the tumor 1) invades lymphatics, blood vessels, or pleura or 2) contains tumor necrosis. It is understood that lepidic growth can occur in metastatic tumors as well as invasive mucinous adenocarcinomas. However the specific term "Lepidic predominant adenocarcinoma (LPA)" in this classification defines a non-mucinous adenocarcinoma that has lepidic growth as its predominant component and these tumors are now separated from invasive mucinous adenocarcinoma. The term LPA should not be used in the context of invasive mucinous adenocarcinoma with predominant lepidic growth.

In the categories of mixed subtype in the 1999/2004 WHO Classifications and Type C in the Noguchi classification respectively, <sup>4,46</sup> there was no assessment of the percentage of lepidic growth (former BAC pattern), so in series diagnosed according to these classification systems,

most of the lepidic predominant adenocarcinomas are buried among a heterogeneous group of tumors that include predominantly invasive adenocarcinomas. However, several studies have shown lepidic growth to be associated with more favorable survival in small solitary resected lung adenocarcinomas with an invasive component. One recent study of Stage I adenocarcinomas using this approach demonstrated 90% 5-year recurrence free survival.

#### **Pathology Recommendation #6:**

For non-mucinous adenocarcinomas previously classified as mixed subtype where the predominant subtype consists of the former non-mucinous BAC, we recommend use of the term lepidic predominant adenocarcinoma (LPA) and discontinuing the term "mixed subtype" (strong recommendation, low quality evidence).

Acinar predominant adenocarcinoma shows a majority component of glands which are round to oval-shaped with a central luminal space surrounded by tumor cells (Figure 6D).<sup>4</sup> The neoplastic cells and/or glandular spaces may contain mucin. Acinar structures also may consist of rounded aggregates of tumor cells with peripheral nuclear polarization with central cytoplasm without a clear lumen. AIS with collapse may be difficult to distinguish from the acinar pattern. However, when the alveolar architecture is lost and or myofibroblastic stroma is present, invasive acinar adenocarcinoma is considered present. Cribriform arrangements are regarded as a pattern of acinar adenocarcinoma.<sup>106</sup>

*Papillary predominant adenocarcinoma* shows a major component of a growth of glandular cells along central fibrovascular cores (Figure 6E).<sup>4</sup> This should be distinguished from tangential sectioning of alveolar walls in AIS. If a tumor has lepidic growth but the alveolar spaces are

filled with papillary structures the tumor is classified as papillary adenocarcinoma.

Myofibroblastic stroma is not needed to diagnose this pattern.

*Micropapillary predominant adenocarcinoma* has tumor cells growing in papillary tufts which lack fibrovascular cores (Figure 6F).<sup>4</sup> These may appear detached and/or connected to alveolar walls. The tumor cells are usually small and cuboidal with minimal nuclear atypia. Ring-like glandular structures may "float" within alveolar spaces. Vascular and stromal invasion is frequent. Psammoma bodies may be seen.

The micropapillary pattern of lung adenocarcinoma was cited in the 2004 WHO classification in the discussion, but there were too few publications on this topic to introduce it as a formal histologic subtype. 107-109 While most of the studies have used a very low threshold for classification of adenocarcinomas as micropapillary, including as low as 1-5%, 108, 109 it has recently been demonstrated that tumors classified as micropapillary according to the predominant subtype also have a poor prognosis similar to adenocarcinomas with a predominant solid subtype. 44 All articles on the topic of micropapillary lung adenocarcinoma in early stage patients have reported data indicating this is a poor prognostic subtype. 95, 108-119 Additional evidence for the aggressive behavior of this histologic pattern is the over-representation of the micropapillary pattern in metastases compared to the primary tumors, where it sometimes comprises only a small percentage of the overall tumor. 43

#### **Pathology Recommendation #7:**

In patients with early stage adenocarcinoma, we recommend the addition of "micropapillary predominant adenocarcinoma", when applicable, as a major histologic subtype due to its association with poor prognosis

(strong recommendation, low quality evidence).

Solid predominant adenocarcinoma with mucin production shows a major component of polygonal tumor cells forming sheets which lack recognizable patterns of adenocarcinoma, i.e. acinar, papillary, micropapillary or lepidic growth (Figure 6G).<sup>4</sup> If the tumor is 100 percent solid, intracellular mucin should be present in at least 5 tumor cells in each of two high power fields, confirmed with histochemical stains for mucin (Figure 6H).<sup>4</sup> Solid adenocarcinoma must be distinguished from squamous cell carcinomas and large cell carcinomas both of which may show rare cells with intracellular mucin.

## **VARIANTS**

## Rationale for Changes in Adenocarcinoma Histologic Variants

Rationale for Separation of Invasive Mucinous Adenocarcinoma (formerly mucinous BAC) from Non-mucinous Adenocarcinomas

Multiple studies indicate that tumors formerly classified as mucinous BAC have major clinical, radiologic, pathologic and genetic differences from the tumors formerly classified as non-mucinous BAC (**Table 4**),<sup>55, 77, 120-129</sup> In particular, these tumors show a very strong correlation with *KRAS* mutation while nonmucinous adenocarcinomas are more likely to show *EGFR* mutation and only occasionally *KRAS* mutation (Table 4). Therefore, in the new classification, these tumors are now separated into different categories (**Table 1**). The neoplasms formerly termed mucinous BAC, now recognized to have invasive components in the majority of cases, are classified as *invasive mucinous adenocarcinoma* (*formerly mucinous BAC*). <sup>130</sup>

Rationale for Including Mucinous Cystadenocarcinoma in Colloid Adenocarcinoma

Tumors formerly classified as "*Mucinous cystadenocarcinoma*" are very rare and they probably represent a spectrum of colloid adenocarcinoma. Therefore we suggest that these adenocarcinomas that consist of uni- or oligo-locular cystic structures by imaging and/or gross exam be included in the category of colloid adenocarcinoma. <sup>131</sup> For such tumors a comment could be made that the tumor resembles that formerly classified as mucinous cystadenocarcinoma.

Rationale for Removing Clear Cell and Signet Ring Carcinoma as Adenocarcinoma Subtypes

Clear cell and signet ring cell features are now regarded as cytologic changes that may occur in association with multiple histologic patterns. <sup>132, 133</sup>Thus, their presence and extent should be recorded, but data are not available that shows a clinical significance beyond a strong association with the solid subtype. They are not considered to be specific histologic subtypes, although associations with molecular features are possible such as the recent observation of a solid pattern with >10% signet ring cell features in up to 56% of tumors from patients with echinoderm microtubule-associated protein-like 4 *EMLA* and anaplastic lymphoma kinase (ALK) gene fusions (EML4-ALK). <sup>134</sup>

Rationale for Adding Enteric Adenocarcinoma

Enteric adenocarcinoma is added to the classification to draw attention to this rare histologic type of primary lung adenocarcinoma that can share some morphologic and immunohistochemical features with colorectal adenocarcinoma. <sup>135</sup> Because of these similarities,

clinical evaluation is needed to exclude a gastrointestinal primary. It is not known if there are any distinctive clinical or molecular features.

# **Histologic Features**

Invasive Mucinous Adenocarcinoma (formerly mucinous BAC) has a distinctive histologic appearance with tumor cells having a goblet or columnar cell morphology with abundant intracytoplasmic mucin (Figure 7A and B). Cytologic atypia is usually inconspicuous or absent. Alveolar spaces often contain mucin. These tumors may show the same heterogeneous mixture of lepidic, acinar, papillary, micropapillary and solid growth as in non-mucinous tumors. The clinical significance of reporting semiquantitative estimates of subtype percentages and the predominant histologic subtype similar to non-mucinous adenocarcinomas is not certain. When stromal invasion is seen, the malignant cells may show less cytoplasmic mucin and more atypia. These tumors differ from mucinous AIS and MIA by one or more of the following criteria: size (>3 cm), amount of invasion (>0.5cm), multiple nodules, or lack of a circumscribed border with miliary spread into adjacent lung parenchyma.

There is a strong tendency for multicentric, multilobar, and bilateral lung involvement, which may reflect aerogenous spread. Mixtures of mucinous and non-mucinous tumors may rarely occur; then the percentage of invasive mucinous adenocarcinoma should be recorded in a comment. If there is at least 10% of each component, it should be classified as "Mixed mucinous and non-mucinous adenocarcinoma." Invasive mucinous adenocarcinomas (formerly mucinous BAC) need to be distinguished from adenocarcinomas that produce mucin, but lack the characteristic goblet cell or columnar cell morphology of the tumors that have historically been

classified as mucinous BAC. When mucin is identified by light microscopy or mucin stains in adenocarcinomas that do not meet the above criteria, this feature should be reported in a comment after classifying the tumor according to the appropriate terminology and criteria proposed in this classification. This can be done by adding a descriptive phrase such as "with mucin production" or "with mucinous features" rather than the term "invasive mucinous adenocarcinoma".

## **Pathology Recommendation #8:**

For adenocarcinomas formerly classified as mucinous BAC we recommend they be separated from the adenocarcinomas formerly classified as non-mucinous BAC and depending on the extent of lepidic versus invasive growth that they be classified as mucinous AIS, mucinous MIA, or for overtly invasive tumors "invasive mucinous adenocarcinoma" (weak recommendation, low quality evidence).

Colloid adenocarcinoma shows extracellular mucin in abundant pools, which distend alveolar spaces with destruction of their walls (Figure 8A). The mucin pools contain clusters of mucin-secreting tumor cells, which may comprise only a small percentage of the total tumor and thus be inconspicuous (Figure 8A). The tumor cells may consist of goblet cells or other mucin secreting cells. Colloid adenocarcinoma is found more often as a mixture with other adenocarcinoma histologic subtypes rather than as a pure pattern. A tumor is classified as a colloid adenocarcinoma when it is the predominant component; the percentages of other components should be recorded. Cystic gross and or histologic features are included in the

spectrum of colloid adenocarcinoma, but in most cases this is a focal feature. Cases previously reported as mucinous cystadenocarcinoma are extremely rare and now these should be classified as colloid adenocarcinoma with cystic changes. The cysts are filled with mucin, and lined by goblet or other mucin secreting cells (Figure 8B). The lining epithelium may be discontinuous and replaced with inflammation including a granulomatous reaction or granulation tissue.

Cytologic atypia of the neoplastic epithelium is usually minimal. 138

**Fetal adenocarcinoma** consists of glandular elements with tubules composed of glycogen-rich, non-ciliated cells that resemble fetal lung tubules (Figure 8C). Subnuclear vacuoles are common and characteristic. Squamoid morules may be seen within lumens. Most are low grade with a favorable outcome. High grade tumors occur. When mixtures occur with other histologic subtypes, the tumor should be classified according to the predominant component. This tumor typically occurs in younger patients than other adenocarcinomas. Uniquely, these tumors appear driven by mutations in the beta-catenin gene and the epithelial cells express aberrant nuclear and cytoplasmic staining with this antibody by immunohistochemistry. Nakatani et al and Sekine et al have suggested that upregulation of components in the Wnt signaling pathway such as β-catenin are important in low grade fetal adenocarcinomas as well as in biphasic pulmonary blastomas in contrast to high grade fetal adenocarcinomas.

Enteric differentiation can occur in lung adenocarcinoma and when this component exceeds 50%, the tumor it is classified as pulmonary adenocarcinoma with enteric differentiation (PAED). The enteric pattern shares morphologic and immunohistochemical features with colorectal adenocarcinoma. In contrast to metastatic colorectal adenocarcinoma these tumors are histologically heterogeneous with some component that resembles primary lung adenocarcinoma such as lepidic growth. Recording of the percentages of these other components

may be useful. The enteric pattern consists of glandular and or papillary structures sometimes with a cribriform pattern, lined by tumor cells that are mostly tall-columnar with nuclear pseudostratification, luminal necrosis and prominent nuclear debris (Figure 8D). Poorly differentiated tumors may have a more solid pattern. These tumors show at least one immunohistologic marker of enteric differentiation (CDX-2, CK20 or MUC2). Consistent positivity for CK7 and expression of TTF-1 in approximately half the cases help in the distinction from metastatic colorectal adenocarcinoma. CK7 negative cases may occur. Primary lung adenocarcinomas that histologically resemble colorectal adenocarcinoma, but lack immunohistochemical markers of enteric differentiation are probably better regarded as lung adenocarcinomas with *enteric morphology* rather than PAED.

## CLASSIFICATION FOR SMALL BIOPSIES AND CYTOLOGY

# Clinical Relevance of Histologic Diagnosis Drives Need to Classify NSCLC Further

This section applies to pathologic diagnosis of the majority of lung cancer patients due to presentation with locally advanced or metastatic disease. Due to the need for improved separation of squamous cell carcinoma from adenocarcinoma, as it determines eligibility for molecular testing and impacts on specific therapies, there is now greater clinical interest in application of additional pathology tools to refine further the diagnosis in small biopsies (bronchoscopic, needle or core biopsies) and cytology specimens from advanced lung cancer patients, when morphologic features are not clear. 30, 39, 40, 145, 146 Patients with adenocarcinoma should be tested for *EGFR* mutations (see evidence in Clinical Recommendation) because patients with *EGFR* mutation positive tumors may be eligible for first line TKI therapy. 8-11

Adenocarcinoma patients are also eligible for pemetrexed<sup>12-15</sup> or bevacizumab based chemotherapy regimens (see Clinical Section). <sup>16, 17</sup>

# Pathology Recommendation #9:

For small biopsies and cytology, we recommend that NSCLC be further classified into a more specific histologic type, such as adenocarcinoma or squamous cell carcinoma, whenever possible (strong recommendation, moderate quality evidence).

# Data Driving Need to Classify NSCLC Further is Based Only on Light Microscopy

All current data that justify the importance of the distinction between histologic types of NSCLC in advanced lung cancer patients are based upon light microscopy alone. Thus, the diagnosis for clinical work, research studies and clinical trials should be recorded in a manner so it is clear how the pathologist made their determination: based on light microscopy alone or light microscopy plus special studies.

#### Pathology Consideration for Good Practice:

1) When a diagnosis is made in a small biopsy or cytology specimen in conjunction with special studies, it should be clarified whether the diagnosis was established based on light microscopy alone or if special stains were required.

#### Management of Tissue For Molecular Studies is Critical

Strategic use of small biopsy and cytology samples is important, i.e. use the minimum specimen necessary for an accurate diagnosis, in order to preserve as much tissue as possible for

potential molecular studies (Figure 9).<sup>147</sup> Methods that utilize substantial amounts of tissue to make a diagnosis of adenocarcinoma versus squamous cell carcinoma, such as large panels of immunohistochemical stains or molecular studies may not provide an advantage over routine light microscopy with a limited immunohistochemical workup.<sup>146</sup>

## Pathology Consideration for Good Practice:

- 2) Tissue specimens should be managed not only for diagnosis but also to maximize the amount of tissue available for molecular studies.
- 3) To guide therapy for patients with advanced lung adenocarcinoma, each institution should develop a multidisciplinary team that coordinates the optimal approach to obtaining and processing biopsy/cytology specimens to provide expeditious diagnostic and molecular results.

If Light Microscopic Diagnosis is Clearly Adenocarcinoma or Squamous cell carcinoma,
Use These WHO Diagnostic Terms

Squamous cell carcinoma and adenocarcinoma should be diagnosed on biopsy and cytological materials when the criteria for specific diagnosis of these tumor types in the 2004 WHO classification are met. However, for tumors that do not meet these criteria, newly proposed terminology and criteria are outlined in **Table 2** and Figure 9.<sup>4</sup>

Histologic Heterogeneity of Lung Cancer is an Underlying Complexity

Due to histologic heterogeneity, small biopsy and/or cytology samples may not be representative of the total tumor and there may be a discrepancy with the final histologic diagnosis in a resection specimen. Still, combined histologic types that meet criteria for adenosquamous carcinoma, comprise less than 5% of all resected NSCLCs.<sup>4</sup> A much more common difficulty in small biopsies or cytologies is classifying poorly differentiated tumors where clear differentiation is difficult or impossible to appreciate on light microscopy. The heterogeneity issue also makes it impossible to make the diagnosis of AIS, MIA, large cell carcinoma or pleomorphic carcinoma in a small biopsy or cytology, because resection specimens are needed to make these interpretations. The term "large cell carcinoma" has been used in some clinical trials, but the pathologic criteria for that diagnosis are not defined and it is not clear how these tumors were distinguished from NSCLC-NOS, since this diagnosis cannot be made in small biopsies or cytology, the type of specimens used to diagnose the patients with advanced stage lung cancer studied in these trials, <sup>13, 15, 148</sup>

## Pathology Considerations for Good Practice:

- 4) The terms AIS or MIA should not be diagnosed in small biopsies or cytology specimens. If a non-invasive pattern is present in a small biopsy, it should be referred to as a lepidic growth pattern.
- 5) The term large cell carcinoma should not be used for diagnosis in small biopsy or cytology specimens and should be restricted to resection specimens where the tumor is thoroughly sampled to exclude a differentiated component.

# Use Minimal Stains to diagnose NSCLC, Favor Adenocarcinoma, or Favor Squamous Cell Carcinoma

In those cases where a specimen shows NSCLC lacking either definite squamous or adenocarcinoma morphology, immunohistochemistry may refine diagnosis (Figure 9, Step 2). To preserve as much tissue as possible for molecular testing in small biopsies, the workup should be minimal. 146 Realizing that new markers are likely to be developed, we suggest the initial evaluation utilize only one adenocarcinoma marker and one squamous marker. At the present time, TTF-1 appears to be the single best marker for adenocarcinoma. TTF-1 provides the added value of serving as a pneumocyte marker that can help confirm a primary lung origin in 75-85% of lung adenocarcinomas. <sup>69, 149, 150</sup> This can be very helpful in addressing the question of metastatic adenocarcinoma from other sites such as the colon or breast. Diastase-periodic acid Schiff (D-PAS) or mucicarmine mucin stains may also be of value. p63 is consistently reported as a reliable marker for squamous histology and CK5/6 also can be useful. 39, 40, 151-157 Cytokeratin 7 also tends to stain adenocarcinoma more often than squamous cell carcinoma. <sup>158</sup> Other antibodies (34βE12 and S100A7) are less specific and sensitive for squamous differentiation. These data have been confirmed using resections where biopsies were interpreted as NSCLC<sup>39</sup> and also work on most needle aspirate specimens. 40 It is possible that cocktails of nuclear and cytoplasmic markers (TTF1/CK5/6 or p63/napsin-A) may allow for use of fewer immunohistochemical studies of multiple antibodies. 145 Cases positive for an adenocarcinoma marker (i.e. TTF-1) and/or mucin with a negative squamous marker (i.e. p63) should be classified as "NSCLC favor adenocarcinoma" (Figure 10A-C) and those that are positive for a squamous marker, with at least moderate, diffuse staining, and a negative adenocarcinoma marker and/or mucin stains, should be classified as "NSCLC favor squamous cell carcinoma", with a comment

specifying whether the differentiation was detected by light microscopy and/or by special stains. These two small staining panels are generally mutually exclusive. If an adenocarcinoma marker such as TTF-1 is positive the tumor should be classified as NSCLC, favor adenocarcinoma despite any expression of squamous markers. <sup>145, 146</sup> If the reactivity for adenocarcinoma versus squamous markers is positive in a different population of tumor cells, this may suggest adenosquamous carcinoma. If tumor tissue is inadequate for molecular testing, there may be a need to rebiopsy the patient in order to perform testing that will guide therapy (Step 3, Figure 9).

There may be cases where multidisciplinary correlation can help guide a pathologist in their evaluation of small biopsies and/or cytology specimens from lung adenocarcinomas. For example, if a biopsy showing NSCLC-NOS is obtained from an Asian, female, never smoker with ground-glass nodules on CT, the pathologist should know this information as the tumor is more likely to be adenocarcinoma and have an EGFR mutation.

# Cytology Is A Useful Diagnostic Method, Especially When Correlated With Histology

Cytology is a powerful tool in the diagnosis of lung cancer, in particular in the distinction of adenocarcinoma from squamous cell carcinoma. In a recent study, of 192 preoperative cytology diagnoses, definitive vs favored vs unclassified diagnoses were observed in 88% vs 8% vs 4% of cases, respectively. When compared with subsequent resection specimens, the accuracy of cytologic diagnosis was 93% and for definitive diagnoses it was 96%. For the adenocarcinoma and squamous cell carcinoma cases, only 3% of cases were unclassified and the overall accuracy was 96%. When immunohistochemistry was utilized in 9% of these cases, the accuracy was 100%.

Whenever possible, cytology should be used in conjunction with histology in small biopsies (Figure 10D). 40, 161 In another study where small biopsies were evaluated in conjunction with cytology for the diagnosis of adenocarcinoma vs squamous cell carcinoma vs unclassified (NSCLC-NOS) the result for cytology was 70% vs 19% vs 11% and for biopsies it was 72%, 22% and 6%. 161 Still when cytology was correlated with biopsy, the percentage of cases diagnosed as NSCLC-NOS was greatly reduced to only 4% of cases. 161 In a small percentage of cases (<5%), cytology was more informative than histology in classifying tumors as adenocarcinoma or squamous cell carcinoma. 161 The factors that contributed the greatest to difficulty in a specific diagnosis in both studies were poor differentiation, low specimen cellularity and squamous histology. 160, 161

# Pathology Consideration for Good Practice:

6) When paired cytology and biopsy specimens exist, they should be reviewed together to achieve the most specific and nondiscordant diagnoses.

Preservation of Cell Blocks from Cytology Aspirates or Effusions For Molecular Studies

The volume of tumor cells in biopsies may be small due to frequent prominent stromal reactions so that there may be insufficient material for molecular analysis. Material derived from aspirates or effusions may have more tumor cells than a small biopsy obtained at the same time, so any positive cytology samples should be preserved as cell blocks, so that tumor is archived for immunohistochemical and/or molecular studies. Furthermore, these materials should be used judiciously in making the diagnosis to preserve as much material as possible for potential molecular studies. <sup>40, 162-164</sup> In a recent study, material from cell blocks prepared from 128 lung

cancer cytology specimens was suitable for molecular analysis for *EGFR* and *KRAS* mutations in 126 (98%) of specimens. <sup>160</sup>

# Pathology Consideration for Good Practice:

7) Cell blocks should be prepared from cytology samples including pleural fluids.

NSCLC-NOS: If No Clear Differentiation by Morphology or Immunohistochemistry

There will remain a minority of cases where the diagnosis remains NSCLC-NOS, as no
differentiation can be established by routine morphology and/or immunohistochemistry (Figure
9, Step 2). In the setting of a tumor with a negative adenocarcinoma marker (i.e. TTF-1), and
only weak or focal staining for a squamous marker, it is best to classify the tumor as NSCLCNOS rather than NSCLC, favor squamous cell carcinoma. These cases may benefit from
discussion in a multidisciplinary setting (a) to determine the need for a further sample if
subtyping will affect treatment; (b) whether molecular data should be sought, again if treatment
will be defined by such data; (c) whether non-invasive features such as imaging characteristics
(e.g. peripheral ground-glass nodule supporting adenocarcinoma) favor a tumor subtype; and (d)
whether clinical phenotype (e.g. female, never-smoker, Asian) may assist in determining future
management (Figure 9, Step 3).

#### **Pathology Recommendation #10**

We recommend that the term NSCLC not otherwise specified (NOS) be used as little as possible and we recommend it be applied only when a more specific diagnosis is not possible by morphology and/or special stains (strong recommendation, moderate quality evidence).

## Pathology Consideration for Good Practice:

8) The term *non-squamous cell carcinoma* should not be used by pathologists in diagnostic reports. It is a categorization used by clinicians to define groups of patients with several histologic types who can be treated in a similar manner; in small biopsies/cytology pathologists should classify NSCLC as adenocarcinoma, squamous cell carcinoma, NSCLC-NOS or other terms outlined in **Table 2** or Figure 9.

# NSCLC-NOS: When Morphology and/or Immunohistochemistry are Conflicting

Rarely, small samples may show either morphologic features of both squamous cell carcinoma and adenocarcinoma with routine histology or by immunohistochemical expression of both squamous and adenocarcinoma markers; these should be termed as "NSCLC-NOS" with a comment recording the features suggesting concurrent glandular and squamous cell differentiation, specifying whether this was detected by light microscopy or immunohistochemistry. Since p63 expression can occur in up to one third of adenocarcinomas, <sup>40</sup>, <sup>165, 166</sup> in a tumor that lacks squamous cell morphology, virtually all tumors that show co-expression of p63 and TTF-1 will be adenocarcinomas. It is possible the tumor may be an adenosquamous carcinoma, but that diagnosis cannot be established without a resection specimen showing at least 10% of each component. If TTF-1 and p63 positivity is seen in different populations of tumor cells, it s possible this may be more suggestive of adenosquamous carcinoma than if these markers are co-expressed in the same tumor cells.

**Interpret Morphologic and Staining Patterns to Maximize Patient Eligibility for Therapies** 

Presently, the recommendation for *EGFR* mutation testing and candidacy for pemetrexed or bevacizumab therapy is for the diagnosis of 1) adenocarcinoma, 2) NSCLC NOS, favor adenocarcinoma or 3) NSCLC, NOS (see clinical section below). For this reason, in most NSCLC, the primary decision pathologists need to focus on while interpreting small biopsies and cytology specimens is whether the tumor is a definite squamous cell carcinoma or NSCLC, favor squamous cell carcinoma versus one of the above diagnoses. Thus, when morphology or immunohistochemical findings are equivocal, pathologists need to keep in mind that a diagnosis of squamous cell carcinoma or NSCLC, favor squamous cell carcinoma will exclude them from histologically driven molecular testing or chemotherapy. In such a situation, it may be best to favor NSCLC-NOS, to allow the patient to be eligible for the therapeutic options mentioned above. Hopefully effective therapies, perhaps based on molecular targets, will become available for squamous cell carcinoma in the near future.

# Pathology Consideration for Good Practice:

9) The above strategy for classification of adenocarcinoma versus other histologies and the terminology in **Table 2** and Figure 9, should be used in routine diagnosis as well as future research and clinical trials, so that there is uniform classification of disease cohorts in relation to tumor subtypes and data can be stratified according to diagnoses made by light microscopy alone versus diagnoses requiring special stains.

#### **Distinction of Adenocarcinoma from Sarcomatoid Carcinomas**

Cases that show sarcomatoid features such as marked nuclear pleomorphism, malignant giant cells or spindle cell morphology should be preferentially regarded as adenocarcinoma or

squamous cell carcinoma if these features are clearly present, as this is apt to influence management. However, pleomorphic carcinoma, carcinosarcoma and blastoma are very difficult to diagnose in small specimens due to the limited ability to assess for mixed histologies. Yet, if a small biopsy shows what is probably an adenocarcinoma with pleomorphism, a comment should be made, e.g. "NSCLC, favor adenocarcinoma, with giant and/or spindle cell features" (depending on which feature is identified).

## Pathology Consideration for Good Practice:

10) Tumors that show sarcomatoid features, such as marked nuclear pleomorphism, malignant giant cells or spindle cell morphology should be preferentially regarded as adenocarcinoma or squamous cell carcinoma if clear glandular or squamous features are present, as this is apt to influence management. If such features are not present, the term "poorly differentiated non-small cell carcinoma with giant and/or spindle cell features" (depending on what feature is present) should be used.

#### Distinction of Adenocarcinoma from Neuroendocrine Carcinomas

Some cases of NSCLC may suggest neuroendocrine (NE) morphology; these should be assessed with NE markers (CD56, chromogranin and/or synaptophysin), so that a diagnosis of large cell neuroendocrine carcinoma (LCNEC) can be suggested. The term NSCLC, possible LCNEC is usually the best term when this diagnosis is suspected as it is difficult to establish a diagnosis of LCNEC on small biopsies. In those lacking NE morphology, we recommend against using routine staining with NE markers, as immunohistochemical evidence of NE differentiation in

otherwise definite adenocarcinoma and squamous cell carcinoma does not appear to affect prognosis <sup>167, 168</sup> or treatment.

# Pathology Consideration for Good Practice Consideration for Good Practice:

11) Neuroendocrine immunohistochemical markers should only be performed in cases where there is suspected neuroendocrine morphology. If neuroendocrine morphology is not suspected, neuroendocrine markers should not be performed.

## **GRADING OF ADENOCARCINOMAS**

No well established histologic or cytologic grading system exists for lung adenocarcinoma. Most publications which grade adenocarcinomas do not cite specific morphologic criteria. The overall grade of a tumor is typically determined by the component with the worst grade. Only a few studies have evaluated detailed morphologic grading systems. 41, 169-172 The primary approaches are based on architectural and/or nuclear attributes. However, the following histologic features are promising candidates for components of a grading system. By architecture, the following prognostic associations have been reported: poor (solid 41, 43, 44, 53, 69 and micropapillary). 43, 44, 108, 109 favorable (non-mucinous lepidic, 43, 44, 46, 173 [formerly BAC]) and intermediate (papillary, acinar). 43, 44 Thus, comprehensive histologic subtyping method and subclassification of invasive tumors by the predominant subtype may be a simple way to develop the architectural grade of lung adenocarcinomas, 43, 44 similar to the Gleason grading system for prostate cancer. 174 By nuclear criteria, preliminary data suggests poor prognosis may be associated with large nuclei and variability in nuclear size and shape. 171, 172, 175 As stated above,

histologic grading should not be confused with the GRADE method of formulating recommendations and weighing evidence. 171, 172

# STRATEGIC USE OF PATHOLOGIC SPECIMENS FOR MOLECULAR STUDIES

With the emerging importance of molecular diagnostics to guide therapy a multidisciplinary approach is needed to set a consistent strategy for obtaining and preserving tissue samples optimized to perform studies such as DNA sequence analysis, fluorescence *in situ* hybridization (FISH) and in some settings, RNA based studies. It is not yet possible to provide specific guidelines on how to do this in the current document, due to the wide variation in infrastructure and expertise from one institution to another. Still, this process begins with the method of obtaining tissue (fine needle aspiration, core or transbronchial biopsy, surgical resection) and continues with the processing of the specimen in the pathology department, to delivery of material for molecular analysis, and communication of the molecular results in pathology reports.

If a portion of a sampled tumor is snap-frozen for molecular studies, a few considerations exist as regards resection specimens. As most critical molecular studies can be performed from formalin-fixed paraffin-embedded tissue (FFPE), there is a need for frozen samples only for certain techniques such as comparative genomic hybridization (CGH) and gene expression profiling. If frozen tissue is being obtained from tumors with lepidic predominant tumors where AIS or MIA are in the differential diagnosis, efforts should be made to ascertain if this frozen piece has an invasive component. The CT and gross appearance of the lesion should be considered to ensure a solid component is sampled in a tumor that appeared part-solid on CT. Another approach is to perform a frozen section from the tissue saved for storage in a freezer.

Small biopsies and/or cytologic samples including pleural fluids can be used for many molecular analyses. <sup>162, 164, 176-186</sup> *EGFR* and *KRAS* mutation testing are readily performed on these specimens. <sup>160-162, 176-180, 184-186</sup> FFPE samples can be utilized effectively for polymerase chain reaction (PCR) based mutation testing as well as for FISH or chromogenic *in situ* hybridization (CISH) testing for gene amplification and for immunohistochemistry. Cytology smears can be analyzed for immunohistochemical and certain molecular studies, but it is far preferable if cell blocks are available. Manual or laser-guided microdissection may enrich tumor cells for molecular studies. Assessment of *EGFR* mutations helps in selecting patients to be treated with EGFR tyrosine kinase inhibitors. Molecular testing in the setting of clinical trials can stratify patients by results of gene expression or markers of sensitivity to specific cytotoxic agents such as excision repair cross-complementation group 1 (ERCC1) or breast cancer 1 (BRCA1) for platinum, ribonucleotide reductase M1 (RRM1) for gemcitabine, or thymidylate synthase (TS) for antifolates. <sup>187-192</sup>

## **Summary of Pathology Recommendations**

- 1) We recommend discontinuing the use of the term "BAC" (strong recommendation, low quality evidence).
- 2) For small (≤ 3 cm), solitary adenocarcinomas with pure lepidic growth, we recommend the term "Adenocarcinoma in situ" (AIS) that defines patients who should have 100% disease-specific survival, if the lesion is completely resected. (strong recommendation, moderate quality evidence). Remark: Most AIS are nonmucinous, rarely are they mucinous.

- 3) For small (≤ 3cm), solitary, adenocarcinomas with predominant lepidic growth and small foci of invasion measuring ≤0.5 cm, we recommend a new concept of "Minimally invasive adenocarcinoma" (MIA) to define patients who should have near 100%, disease-specific survival, if completely resected. (strong recommendation, low quality evidence). Remark: Most MIA are nonmucinous, rarely are they mucinous.
- 4) For invasive adenocarcinomas, we suggest comprehensive histologic subtyping be used to assess histologic patterns semiquantitatively in 5% increments, choosing a single predominant pattern. We also suggest that individual tumors be classified according to the predominant pattern and that the percentages of the subtypes be reported (weak recommendations, low quality evidence).
- 5) In patients with multiple lung adenocarcinomas, we suggest comprehensive histologic subtyping in the comparison of the complex, heterogeneous mixtures of histologic patterns to determine if the tumors are metastases or separate synchronous or metachronous primaries (weak recommendation, low quality evidence).
- 6) For non-mucinous adenocarcinomas previously classified as mixed subtype where the predominant subtype consists of the former non-mucinous BAC, we recommend use of the term lepidic predominant adenocarcinoma (LPA) and discontinuing the term "mixed subtype" (strong recommendation, low quality evidence).
- 7) In patients with early stage adenocarcinoma, we recommend the addition of "micropapillary predominant adenocarcinoma", when applicable, as a major histologic subtype due to its association with poor prognosis (strong recommendation, low quality evidence).

- 8) For adenocarcinomas formerly classified as mucinous BAC we recommend they be separated from the adenocarcinomas formerly classified as non-mucinous BAC and depending on the extent of lepidic versus invasive growth that they be classified as mucinous AIS, mucinous MIA, or for overtly invasive tumors "invasive mucinous adenocarcinoma" (weak recommendation, low quality evidence).
- 9) For small biopsies and cytology, we recommend that NSCLC be further classified into a more specific type, such as adenocarcinoma or squamous cell carcinoma, whenever possible (strong recommendation, moderate quality evidence).
- 10) We recommend that the term NSCLC not otherwise specified (NOS) be used as little as possible and we recommend it be applied only when a more specific diagnosis is not possible by morphology and/or special stains (strong recommendation, moderate quality evidence).

# Summary of Pathology Considerations for Good Practice:

- 1) When a diagnosis is made in a small biopsy or cytology specimen in conjunction with special studies, it should be clarified whether the diagnosis was established based on light microscopy alone or if special stains were required.
- 2) Tissue specimens should be managed not only for diagnosis but also to maximize the amount of tissue available for molecular studies.
- 3) To guide therapy for patients with advanced lung adenocarcinoma, each institution should develop a multidisciplinary team that coordinates the optimal approach to obtaining and processing biopsy/cytology specimens to provide expeditious diagnostic and molecular results.

- 4) The terms AIS or MIA should not be used in small biopsies or cytology specimens. If a non-invasive pattern is present in a small biopsy, it should be referred to as lepidic growth.
- 5) The term large cell carcinoma should not be used for diagnosis in small biopsy or cytology specimens and should be restricted to resection specimens where the tumor is thoroughly sampled to exclude a differentiated component.
- 6) When paired cytology and biopsy specimens exist, they should be reviewed together to achieve the most specific and nondiscordant diagnoses.
- 7) Cell blocks should be prepared from cytology samples including pleural fluids.
- 8) The term *non-squamous cell carcinoma* should not be used by pathologists in diagnostic reports. It is a categorization used by clinicians to define groups of patients with several histologic types who can be treated in a similar manner; in small biopsies/cytology pathologists should classify NSCLC as adenocarcinoma, squamous cell carcinoma, NSCLC-NOS or other terms outlined in **Table 2** or Figure 9.
- 9) The above strategy for classification of adenocarcinoma versus other histologies and the terminology in **Table 2** and Figure 9, should be used in routine diagnosis as well as future research and clinical trials, so that there is uniform classification of disease cohorts in relation to tumor subtypes and data can be stratified according to diagnoses made by light microscopy alone versus diagnoses requiring special stains.
- 10) Tumors that show sarcomatoid features, such as marked nuclear pleomorphism, malignant giant cells or spindle cell morphology should be preferentially regarded as adenocarcinoma or squamous cell carcinoma if clear glandular or squamous features are present, as this is apt to influence management. If such features are not present,

- the term "poorly differentiated non-small cell carcinoma with giant and/or spindle cell features" (depending on what feature is present) should be used.
- 11) Neuroendocrine immunohistochemical markers should only be performed in cases where there is suspected neuroendocrine morphology. If neuroendocrine morphology is not suspected, neuroendocrine markers should not be performed.

## **Pathology Research Recommendations**

- 1) Criteria for MIA are based on limited published data and require further validation.

  Persistent questions include: what is the optimal method for measuring the size of the invasive component? Is 0.5 cm the best size cut off? If multiple areas of invasion are present, should the greatest dimension of the largest invasive focus be used or the total size multiplied times the percentage of the invasive components? What should be the impact of scar size or prominent stromal desmoplasia and stromal inflammation on determining size of the invasive component? Should criteria for MIA be different for mucinous versus non-mucinous tumors?
- 2) Lepidic growth may also be composed of neoplastic cells with nuclear atypia resembling that of the adjacent invasive patterns. Whether there is any clinical implication is unknown. That is, it is not established if this is in-situ or invasive carcinoma.
- 3) The level of reproducibility for identifying predominant histologic patterns is untested. In particular, how should the lepidic pattern be distinguished from other invasive patterns such as acinar and papillary?

- 4) Do tumors that meet criteria for MIA have 100% disease free survival if the invasive component is predominantly solid, micropapillary or if they show giant cell and spindle cell components that fail to qualify for a diagnosis pleomorphic carcinoma?
- 5) What is the long term follow-up for completely resected solitary mucinous MIA? Can this be the initial presentation for multifocal invasive mucinous adenocarcinoma?
- 6) Does the micropapillary pattern have a similar poor prognostic significance in advanced stage as well as early stage?
- 7) Is there any prognostic significance to the aggressive micropapillary or solid components when present in relatively small amounts if they do not represent the predominant pattern? If so, what percentage is needed for such significance?
- 8) Is immunohistochemical testing using EGFR mutation specific antibodies a reliable method for predicting the presence of an EGFR mutation?
- 9) It is unknown whether there is any added value provided by refining NSCLC-NOS via immunohistochemistry on small biopsies or cytology samples. This requires assessment in future trials using systemic therapy.
- 10) Additional markers for squamous or adenocarcinoma differentiation, such as desmocoglein-3<sup>193</sup> or desmocollin<sup>194</sup> for squamous cell carcinoma or napsin-A for adenocarcinoma, <sup>195</sup> need further evaluation.
- 11) The ability of pathologists to distinguish AIS from invasive disease at frozen section is not proven.
- 12) Currently, we cannot recommend any specific grading system. Further investigation is needed to determine whether the optimal grading system should include architectural versus nuclear assessment or both.

13) In specimens from metastatic sites, is there any clinical significance to recognizing histologic patterns, including the predominant pattern?

# **CLINICAL FEATURES**

Several important clinical facts have had a significant impact on this classification: 1)

Adenocarcinoma histology is a strong predictor for outcome to pemetrexed therapy in advanced stage patients. <sup>13-15</sup> 2) Distinction between adenocarcinoma or other non-small cell histologies and squamous cell carcinoma is important because of potential life-threatening hemorrhage in patients with squamous cell carcinoma who receive bevacizumab therapy. <sup>16</sup> 3) *EGFR* mutation is a validated predictive marker for response and progression-free survival (PFS) with EGFR tyrosine kinase inhibitors (TKIs) in the first line therapy in advanced lung adenocarcinoma. <sup>8, 196-199</sup> 4) Molecular markers are an important evolving area in evaluation and management of patients with lung adenocarcinoma. <sup>200</sup> More data is needed regarding other molecular markers beyond EGFR mutation, such as KRAS mutation, EGFR gene copy number and echinoderm microtubule-associated protein-like 4-anaplastic lymphoma kinase (EML4-ALK) fusion, before they can be accepted as validated markers for a recommendation in this document. <sup>134, 201</sup>

## **Biopsy and Pathology Issues for the Clinician**

After initial evaluation, a plan for an invasive procedure to obtain a diagnosis and complete staging should be made in a multi-disciplinary setting. The site for the biopsy should be chosen to yield the maximal information with the least risk. A key element in determining the type of procedure is the need to obtain adequate tissue for all pathologic and molecular evaluations (e.g., mutation analysis, immunohistochemistry).

For sampling a peripheral nodular lesion that contains a solid component, the suitable invasive procedures are transthoracic biopsy such as CT-guided biopsies, bronchoscopy/navigation assisted bronchoscopy, sublobar resection or lobectomy (e.g., by video-assisted thoracic surgery, VATS or thoracoscopy). Either a core biopsy or a fine needle aspiration (FNA) with a cell block will reliably obtain adequate tissue. For mediastinal involvement, sampling can be achieved by blind transbronchial needle aspiration (TBNA), endobronchial endoscopy (EBUS) guided TBNA, esophageal ultrasound guided fine needle aspiration (EUS-FNA), mediastinoscopy, VATS or Chamberlain procedure. For patients with recurrent disease, repeat biopsy can be useful not only to confirm the diagnosis but also the molecular profile.

Prognostic and Predictive factors: Multiple clinical, pathologic, and molecular factors have been explored for their association with patient outcome. In order to facilitate the discussion, we divided them into two categories although both categories are prognostic factors in the strict sense: prognostic factors which dictate the virulence of the disease (e.g. progression, recurrence) and predictive factors which are correlated with the outcome for specific therapies. Predictive and prognostic factors may overlap; however, they are often different.

The main independent clinical prognostic factors for patients with lung adenocarcinoma are stage, performance status (PS), age and sex.<sup>203</sup> The independent prognostic value of stage exists whether using clinical <sup>204</sup> or pathological<sup>205</sup> staging. Data also suggest that smoking history may be an independent prognostic factor.<sup>206</sup>

While clinical factors provide important prognostic information, recently there has been greater focus on predictive factors for specific therapies, initially focusing on histology.<sup>200</sup> In early clinical trials of erlotinib and gefitinib, some patients with good responses to these drugs

were those with adenocarcinoma with lepidic growth patterns (formerly known as BAC). <sup>207</sup> This led to trials of gefitinib and erlotinib in patients formerly diagnosed with BAC. West reported the results of a Southwest Oncology Group trial in which 17% of patients had a response to gefitinib. <sup>208</sup> Similarly, Miller and colleagues reported a 22% response rate to erlotinib in patients formerly diagnosed with BAC or adenocarcinoma with BAC features. <sup>179</sup> In the new classification, many of these tumors would be regarded to be invasive adenocarcinomas with varying degrees of lepidic growth.

While histology will continue to play an important predictive role, recently the use of molecular markers for predicting response to therapy has become more prominent, particularly after the discovery of EGFR mutations and their association with sensitivity to erlotinib and gefitinib. 196-198, 200 While KRAS mutations were identified in patients with NSCLC more than 20 years ago, their clinical role as predictive and prognostic biomarkers remains controversial. Several phase 2 clinical trials<sup>209-214</sup> verified use of EGFR mutations as predictors of response to erlotinib and gefitinib. EGFR mutations occur most frequently in East Asian patients and in those patients with little or no smoking history. The EGFR mutations that are most common and recognized to be of greatest clinical significance are somatic point mutations in codon L858R in exon 21 and in-frame deletions in exon 19. 196-198, 200 Four recent phase 3 trials based on patients with either pure or predominantly lung adenocarcinoma histology, one which selected patients clinically, and three which selected patients by EGFR mutations have demonstrated that patients with EGFR mutation lung cancer have better treatment outcomes (response rate and progression free survival) when treated with the EGFR inhibitor gefitinib than with conventional platin-based doublet chemotherapy.<sup>8-11</sup> In the Iressa Pan Asian Survival Study (IPASS) trial, molecular subset analysis showed that progression-free survival benefit was limited to the patients with EGFR

mutation (HR, 0.48; 95% CI, 0.36 to 0.64) and that gefitinib therapy was detrimental for those without mutations (hazard ratio, 2.85; 95% CI, 2.05 to 3.98).8 Maemondo M et al showed progression free survival of patients with EGFR mutations was 10.8 months in patients who received gefitinib compared to 5.4 months in those that received carboplatin plus paclitaxel (HR 0.30; 95% CI 0.22-0.41, p<0.001) as well as a higher response rate (73.7% vs 30.7%, p<0.001). 10 Mitsudomi T et al showed that patients with EGFR mutations who received gefitinib had significantly longer median progression-free survival of 9.2 months versus 6.3 months (HR 0.489, 95% CI 0.336-0.710, p<0.001). <sup>9</sup> Zhou C, et al showed that patients with *EFGR* mutations treated with erlotinib have significantly longer median progression-free survival of 13.1 months compared to 4.6 months for those treated with gemcitabine/carboplatin (HR 0.16, 95% CI 0.10-0.26, p<0.0001). These trials do not demonstrate significant differences in overall survival for gefitinib treatment, likely an effect of cross-over treatment with gefitinib or erlotinib in second line therapy. Similarly, in a chemotherapy controlled phase III study (INTEREST) comparing gefitinib to docetaxel, EGFR mutation-positive patients had longer progression-free survival and higher objective response rates (42% vs 7%) than those without mutations for gefitinib. <sup>215</sup> The finding that EGFR mutation is predictive of important benefit for progression-free survival and responsiveness to TKI therapy is also supported by multiple phase 2 clinical trials. 209-214

Other molecular predictors of outcome have also been explored for erlotinib and gefitinib treatment. Retrospective analysis of data from the Iressa Survival Evaluation in Lung Cancer (ISEL) study showed that EGFR copy number and protein expression were predictive of significantly better overall survival following treatment with gefitinib.<sup>216</sup> A multivariate analysis of data from the Canadian BR.21, phase 3 randomized, placebo-controlled trial of eroltinib in advanced NSCLC showed that EGFR copy number (but not *EGFR* mutation status) was

associated with worse survival (HR 1.9, 95% CI 1.1 to 3.4) and a better response to erlotinib (p=0.005), after controlling for race, performance status, weight loss, smoking history, prior treatment and response to prior treatment.<sup>217</sup> In a second-line, chemotherapy controlled phase III study (INTEREST) comparing gefitinib to docetaxel, overall survival was similar in the two arms and there were no statistically significant interactions between treatment and EGFR copy number, protein expression, or mutation status.<sup>215</sup> The results of all three of these studies may be influenced by inclusion of large numbers of patients with histologies other than adenocarcinoma and should be regarded as exploratory.<sup>215-217</sup>

For treatment of advanced NSCLC response and outcome to EGFR tyrosine kinase inhibitors has been demonstrated in most studies to be better predicted by *EGFR* mutation testing rather than copy number or immunohistochemistry. In a Phase II study of erlotinib-treated patients, multivariate analysis of molecular predictors showed that *EGFR* mutations, but not copy number was predictive of response to erlotinib with a response of 83% in patients with *EGFR* mutations versus 7% in those without (p<0.01). <sup>179</sup> In this study immunohistochemistry was not predictive of response. <sup>179</sup> Another study by Scholl et al found EGFR mutation status, but not FISH, CISH or immunohistochemistry was useful for predicting response and progression free survival for TKI therapy. <sup>218</sup> The recent development of new mutation specific antibodies for EGFR exon 19 deletion and L858R mutation appear to be much more reliable in predicting *EGFR* mutation status and these need to be evaluated in future clinical trials. <sup>219-221</sup> In the IPASS study, in FISH+ patients, gefitinib was worse than chemotherapy if those patients lacked *EGFR* mutations. <sup>222</sup> All of these studies used Response Evaluation Criteria in Solid Tumors (RECIST) to measure response to therapy, <sup>8-11, 179, 215-217, 222</sup>

More recently, investigators have noted that all NSCLC histologies other than squamous cell carcinoma appear to garner more benefit from two drugs, pemetrexed for efficacy and bevacizumab for avoidance of toxicity. However, most of the analyses are subgroup analyses with the known shortcomings. Pemetrexed, a multi-targeted antifolate agent, appears to have greater activity in NSCLCs with non-squamous histology (adenocarcinoma and NSCLC-NOS), with the greatest proportion of benefit observed in patients with adenocarcinomas as demonstrated in two phase 3 trials). 12-15 In a phase 3 trial, comparing cisplatin/pemetrexed to cisplatin/gemcitabine, pre-planned subgroup analysis, revealed median overall survival was significantly better for patients with adenocarcinoma (12.6 versus 10.9 months, HR=0.81, 95% CI, 0.71-0.99, p=0.03) and large cell carcinoma (would be called NSCLC-NOS by the current proposal), overall survival of 10.4 versus 6.7 months, HR=0.67, CI, 0.48-0.96), while no benefit was seen with squamous cell carcinoma or with all histologies combined. 13 Follow-up analysis of the same patients from this phase 3 study but focusing on those without grade 3 or 4 drug toxicity, a similar benefit for overall survival was found in patients with non-squamous histology comparing cisplatin pemetrexed to cisplatin/gemcitabine (median survival of 5.6 months versus 2.8 months, respectively, HR=0.64, 95% CI: 0.56-0.72, p<0.001). 12 Ciuleanu et al showed in a phase 3 trial comparing pemetrexed versus placebo, where prespecified analysis for histology were performed, that patients with adenocarcinoma histology had better median progression free survival (4.5 versus 1.5 months, HR= 0.511 CI, 0.38-0.68, p<0.0001) and median overall survival (16.8 versus 11.5 months, HR= 0.73, CI, 0.56-0.96, p<0.026). The benefit was also significant for non-squamous carcinomas classified as other, and for non-squamous cell carcinoma overall, but not for large cell carcinomas or squamous cell carcinomas. 14 Several phase II studies have also shown a benefit for pemetrexed in advanced NSCLC patients with

non-squamous histologic subtypes. <sup>223, 224</sup>However, a recent Phase III trial, with primary end point as the assessment of quality of life, observed similar outcomes for patients treated with pemetrexed/carboplatin regardless of histology. <sup>225</sup> Patients with adenocarcinoma or NSCLC-NOS (non-squamous NSCLC histology) are the only patients who have been demonstrated to benefit from bevacizumab in combination with chemotherapy. <sup>226</sup> Indeed, patients with squamous cell carcinoma are at greater risk of adverse events and, therefore, such patients have been excluded from receiving this drug by the FDA, <sup>17</sup> but they are eligible for adjuvant therapy in ongoing trials. <sup>16</sup>

Very recently, a new predictive biomarker has been identified in patients with NSCLC, the *EMLA/ALK* translocation. This translocation leads to an oncogenic constitutive activation of ALK. <sup>201, 227, 228</sup> A recent study of 82 patients with NSCLC confirmed to have ALK fusion by FISH, demonstrated a 57% overall response rate to crizotinib (PF-02341066), an inhibitor of MET and ALK, and the estimated 6-month progression-free survival was 72%. <sup>229</sup> De novo resistance mutations in the kinase domain of EML4-ALK have been reported to develop during ALK inhibitor therapy. <sup>230</sup>

Clinical Implications of Histology and Molecular Testing: Accurate histologic subtyping and *EGFR* mutation testing are important and should be included in the initial work-up of patients with advanced lung adenocarcinoma because it may guide treatment decisions. Whether other EGFR tests should be recommended (i.e. immunohistochemistry, FISH) and/or *KRAS* mutation as an indicator of TKI resistance is not yet clear. <sup>231, 232</sup> In addition to *EGFR* mutation analysis, additional molecular tests are in development and may be more useful when further clinical data support their use.

Surgically Resectable NSCLC: 20-30% of NSCLC patients are diagnosed with Stage I-IIIA disease and thus may be amenable to surgical resection. Patients who undergo resection have differing prognoses based upon pathologic stage. The recent IASLC staging project has demonstrated overall 5-year survival of 73% for stage IA, 58% for stage IB, 46% for stage IIA, 36% for stage IIB, 24% for stage IIIA, and 9% for stage IIIB. <sup>233, 234</sup>The introduction of adjuvant cisplatin-based chemotherapy represented a major step forward with a 5% increase in cure rate.<sup>235</sup> Still, 27 % of patients with stage IA disease and 42% of patients with stage IB NSCLC eventually recur and die from their disease; there is no accurate way to predict which of these patients have poor risk disease and are likely to recur. Similarly, 41% of patients with Stage II NSCLC are cured by surgery alone and do not need any adjuvant therapy. <sup>233, 234</sup> Thus, an urgent need to identify factors which will select patients for adjuvant therapy exists. Several predictive factors for better efficacy of adjuvant chemotherapy have been described in retrospective analyses of phase III randomised adjuvant studies. An example is low expression of the DNA repair genes *ERCC1* for greater benefit from cisplatin-based chemotherapy, although this needs further validation. 188 Based on initial data showing striking differences in survival predicted by histologic subtyping according to this proposed classification of lung adenocarcinomas in resected specimens, 44 it is possible in the future that histology will play an important role in selecting patients for adjuvant therapy.

## **Clinical Recommendation:**

In patients with advanced lung adenocarcinoma we recommend testing for *EGFR* mutation (strong recommendation, moderate quality evidence).

Remarks: This is a strong recommendation because potential benefits clearly outweigh harms. This recommendation assumes that correct classification by *EGFR* mutation status is associated with important benefit based upon randomized phase 3 clinical trials of EGFR TKI therapy which demonstrate a predictive benefit for response rate and progression-free survival, but not overall survival, as well as subset analyses of multiple additional studies.

## **Clinical Consideration for Good Practice**

 If molecular testing is planned, appropriate biopsy methods should be utilized to obtain sufficient tissue for both pathologic diagnosis and molecular analyses and the specimens should be handled appropriately.

# **Clinical Research Recommendations**

- 1) How can this histological and / or molecular classification improve our ability to estimate prognosis and optimize the selection of patients for a specific therapy?
- 2) What is the relative importance of histologic versus molecular data for identifying prognostic or predictive markers based on small biopsies and cytology versus resected specimens?
- 3) Is immunohistochemical testing using *EGFR* mutation specific antibodies as predictive of response to EGFR TKI's as *EGFR* mutations?
- 4) In advanced lung adenocarcinomas, are the prognostic and therapeutic implications of histology any different if the pathologic diagnosis is based on a combination of histology

- and immunohistochemistry (i.e. TTF-1 and/or p63) versus conventional light microscopy alone which is the basis for current data?
- 5) In metastatic lung adenocarcinomas, what are the clinical implications of any potential differences in molecular or histologic features compared to primary tumors?
- 6) What are the clinical, epidemiological, molecular, and histologic characteristics of never smokers with lung adenocarcinoma?

#### **MOLECULAR FEATURES**

There are several molecular observations that have important implications for lung adenocarcinoma patients: *1) EGFR* mutation is a validated predictive marker for response and progression free survival (PFS) with EGFR tyrosine kinase inhibitors (TKIs) in the first line therapy in advanced lung adenocarcinoma. <sup>8, 196-199</sup> 2) Tumors with an *EGFR* mutation have been associated with a more indolent course. <sup>8, 215</sup> 3) *EGFR* and *KRAS* mutations are virtually mutually exclusive. <sup>217, 236</sup> 4) *EGFR/KRAS* mutation negative cases may have detectable fusion of *EML4-ALK*. <sup>134, 201</sup>

# Histogenetic Origins of Lung Adenocarcinoma Subtypes

Normal lung tissues, from which lung cancers arise, can be anatomically divided into two major components, the air-conducting system and the peripheral lung parenchyma where gases are exchanged. Following generation of the two embryologic lung buds, repeated branching morphogenesis results in conducting airways and the subsequent development of the terminal sac and alveoli. During the later stages, the regulatory thyroid transcription factor-1 (TTF-1) is ubiquitously expressed in the peripheral lung epithelial cells such as small bronchioles and alveoli. TTF-1 is potentially a lineage-specific survival oncogene of some lung adenocarcinomas. Property along the peripheral bronchiolalveolar compartment (terminal bronchioles, alveolar ducts, alveoli) also contains two potential tumor cells of origin, the Clara cells and type II pneumocytes, which together comprise the Terminal Respiratory Unit (TRU) and give rise to tumors expressing TTF1. These often manifest as a ground-glass nodule on CT. The central conducting airways (bronchi) contain two potential candidate progenitor cells that give rise to tumors: the bronchial basal cells and the mucous cells. Property and the peripheral lung parenchyma where gases are exchanged branching market gases.

and demonstrate a solid appearance on CT. Hierarchical clustering analysis of lung adenocarcinoma based on the expression profile demonstrated two major clusters, which correspond to TRU and non-TRU type adenocarcinomas and thus two major subsets of adenocarcinoma with distinct histogenetic origins. <sup>242</sup>

It is hypothesized that a subset of lung adenocarcinomas undergo progression from AAH to AIS to invasive carcinoma and that this may be a stepwise process triggered by multiple genetic changes that supplement those responsible for initiation of the malignant phenotype. 4, 77, 243, 244 Although *EGFR* and *KRAS* mutation are observed from the earliest stages including normal epithelium AAH, to invasive adenocarcinoma, EGFR gene copy number changes become widespread later at the stage of invasion and metastases. 247, 248 *EGFR*, *KRAS* and *TTF1* amplification are characteristic of this progression. 239, 247, 249 *p53* mutation is more often found in invasive compared to non-invasive adenocarcinomas. 48, 250-254 However, *p53* mutation has not been identified as a reliable prognostic marker or a therapeutic target.

## **Histologic Molecular Correlations**

High-throughput analysis of DNA mutations has reshaped the molecular landscape of lung adenocarcinomas. DNA sequencing of 623 known cancer-related genes in 188 adenocarcinomas identified 1013 somatic mutations. In addition to confirmation of known tumor suppressor genes *p53*, *P16*<sup>INK4</sup>, and *STK11/LKB1*, newly described mutations in *NF1* and *RB1* were detected at a frequency of 10% each. There were two other important findings: 1) Mutations were often detected in the tyrosine kinase gene family members *EGFR*, *KRAS*, *ERBB4*, *EPHA4*, *EPH3*, *KDR*, and *FGFR4* that are potentially targetable by tyrosine-kinase inhibitors; and 2) Mutual exclusivity was demonstrated in several gene mutation pairs including *EGFR/KRAS*, EGFR/*STK11* and *NF1* and *p53/ATM*. Sometimes of the molecular landscape of lung adenocarcinomas.

correlations between acinar, papillary and BAC subtypes with mutations in LRP1B, p53, and INHBA<sup>98</sup>. However, these mutations showed significant positive correlations with the solid subtype (**Table 5**). 98

Many publications have studied the prevalence and specificity of KRAS and EGFR alterations in lung adenocarcinoma (**Table 5**). The frequency of KRAS and EGFR mutations is each 10-30% with higher EGFR mutation frequency in Asians, never-smokers, and nonmucinous tumors while KRAS mutations are most common in non-Asians, smokers and in invasive mucinous adenocarcinoma. 256 Mutations in EGFR mainly affect the ATP-binding pocket within the tyrosine kinase domain. The most common mutations result in an arginine for leucine substitution at amino acid 858 and in frame deletions at exon 19. EGFR mutation status has been reported to be significantly associated with AIS, LPA, papillary and micropapillary adenocarcinoma subtypes, although EGFR mutations can be seen in tumors with other histologic subtypes (**Table 5**). A large cohort of 806 NSCLC specimens showed a correlation between the presence of EGFR mutation and adenocarcinomas formerly classified as BAC or with BAC features (probably including AIS, MIA and LPA), 257 but another study with pathology review of 97 adenocarcinomas showed no difference. 255 Predominant solid subtype has been shown to be significantly associated with KRAS mutations, <sup>258</sup> but not in all studies. <sup>69</sup> V600E BRAF mutations, occur in less than 5% of cases, and they have been associated with papillary, micropapillary and lepidic components of invasive lung adenocarcinomas. 95, 259 Other less common types of BRAF mutations are reported such as V599E in a patient with a "well differentiated adenocarcinoma" (no subtyping information)<sup>260</sup> and 2 cases with missense mutations in exon 11 (G465V) and in exon 15 (L596R) where no histologic subtyping was reported.<sup>261</sup>

**Table 5** summarizes our present knowledge on the molecular features associated with predominant patterns of adenocarcinoma. The only example of a strong correlation between a histologic subtype and a set of molecular and biologic features is that of invasive mucinous adenocarcinoma (former mucinous BAC) which typically have *KRAS* mutations and lack of *EGFR* mutation. Most of these tumors are negative for TTF-1 and they may express MUC 2-5-6 because of their derivation from bronchiolar mucinous goblet cells. 123, 266

EGFR mutation is a specific target for therapy by EGFR TKIs and is a validated biomarker of treatment response based on three recent phase 3 trials (see detailed explanation in clinical section)<sup>8-11</sup> and multiple phase 2 trials.<sup>209-214</sup> Recently described mutation specific antibodies for the EGFR exon 19 deletion and L858R mutation appear to be much more reliable in predicting EGFR mutation status than previous antibodies, but they require further testing and validation in clinical trials.<sup>219-221</sup> Specific acquired EGFR mutations such as T790M as well as, other genetic alterations in MET (amplification), ERBB3 (over-expression) and epiregulin (autocrine loop activation), account for approximately 50% of cases of TKI-resistance.<sup>217, 231, 267-272</sup>

#### Lung cancers with ALK translocations

A minority of lung tumors harbor a small inversion within chromosome 2p giving rise to the transforming fusion gene *EML4-ALK* (echinoderm microtubule-associated protein-like 4 gene and the anaplastic lymphoma kinase gene). No activating mutations in the kinase domain are observed; the dimerization of the fusion protein causes its activation. <sup>227</sup> Epidemiological characteristics include prevalence in 5% of lung adenocarcinomas. Younger age, male gender, and never- or light-smokers may identify a population of patients with greater chance of

harboring this aberration. <sup>134, 201, 229, 273</sup> A variety of histologic features are reported including acinar, papillary, cribriform, mucin production (intra- and extracytoplasmic) and signet-ring patterns. <sup>134, 201, 273-277</sup>

It is still at issue whether other histological types such as squamous cell carcinoma and mucoepidermoid carcinoma also contain *EMLA-ALK* translocations. Detection of the EMLA-ALK translocations can be difficult and can be approached with several methods including immunohistochemistry, FISH and reverse transcription-polymerase chain reaction (RT-PCR).<sup>134, 229, 230, 273-276, 278</sup> Immunohistochemistry requires use of antibodies and methods that are validated to correspond well to *EMLA-ALK* translocations and it may serve as a useful screening method.<sup>134, 275, 279-281</sup> Most tumors with *EMLA-ALK* translocations are positive for TTF-1 and may be p63 positive.<sup>274, 276</sup> Tumors with *EMLA-ALK* translocations appear to be mutually exclusive with *EGFR* and *KRAS* mutations and have a lower frequency of *p53* mutations.<sup>134, 228, 273, 274, 276</sup> Another ALK translocation involving *KIF5B-ALK* fusion has been recently identified in lung adenocarcinomas, however at present, insufficient data exist to define its specific histological nature.<sup>275</sup> De novo resistance mutations in the kinase domain of EMLA-ALK have been reported to develop during ALK inhibitor therapy.<sup>230</sup>

#### **Lung Adenocarcinoma Gene Expression Analyses**

The mRNA genomic profiling of tumors can provide important information about pathogenesis, patient prognosis, and prediction of response to therapy in a fashion that complements histological evaluation. Unsupervised clustering analysis consistently shows three distinct groups of adenocarcinomas associated with tumor morphology <sup>69, 242, 282, 283</sup> and with lung developmental pathways. Beer, et al showed that tumors within the three clusters were

significantly correlated with differentiation, stage and morphology as classified by bronchial-derived or lepidic morphology.<sup>282</sup> Borczuk, et al showed that invasive features were associated with the cluster containing more aggressive tumors.<sup>283</sup> The three groups consisted of non-invasive and minimally-invasive tumors (≤5 mm); mixed-invasive and lepidic pattern tumors; and solid-invasive cancers. Motoi et al. demonstrated that the three clusters correlated strongly with former BAC, solid and papillary subtypes, respectively.<sup>69</sup> Takeuchi et al showed that expression profile-defined adenocarcinoma subtypes were correlated with morphology and with normal lung developmental pathways.<sup>242</sup> Morphologic analysis revealed two branches consisted of TRU (terminal respiratory unit)-type adenocarcinomas, which are based on lepidic pattern and expression of TTF-1 and surfactant proteins, and non-TRU adenocarcinomas that lack these characteristics. TRU tumors were further divided into TRU-a and TRU-b classes. Functional annotation showed retention of normal peripheral differentiated lung features in the TRU types, which contrasted with the cell cycling and proliferation enriched annotation of genes associated with the non-TRU tumors.

Although *EGFR* mutations are found in association with papillary predominant adenocarcinomas (**Table 5**)<sup>69, 98</sup> and TRU-a tumors, while *KRAS* mutations are more frequent in the solid and TRU-b tumors, it is clear that oncogene mutation status is not a primary determinant of the molecular subtypes as defined by gene expression profiling.<sup>284</sup> Taken together, unsupervised clustering defines three morphologically distinct groups of lung adenocarcinomas. These include: 1) AIS and MIA; 2) invasive non-solid adenocarcinoma; and 3) invasive adenocarcinoma, predominantly solid.<sup>69, 242, 282, 283</sup> Thus, these molecular profiles provide biological plausibility for the proposed classification scheme that creates separate

categories based upon evaluation of lepidic pattern and other components, including solid pattern.

Recently Bryant et al<sup>285</sup> utilized the lung adenocarcinoma gene expression data from Shedden et al<sup>99</sup> together with complete pathological review to examine associations between 27 known cancer-related pathways and the adenocarcinoma subtype, clinical characteristics and patient survival. Unsupervised clustering of adenocarcinoma and gene expression enrichment analysis reveals three main clusters and that cell proliferation is the most important pathway separating tumors into subgroups.<sup>285</sup> Further, adenocarcinomas with increased cell proliferation demonstrate significantly poorer outcome and an increased solid subtype component. Interestingly, tumors with any solid component have decreased survival as compared to tumors without a solid component. Significant associations between specific histologic subtypes, gene expression pathways and clusters were also reported, some of these are included in Table 5. The consistency of these findings was demonstrated using two independent lung adenocarcinoma cohorts from Japan (N=87) and France (N=89) using the identical analytic procedures.<sup>285</sup>

Tumor mRNA profiling is emerging as a source of clinically significant information regarding patient outcome after resection. Several predictors have been developed based upon methodologically sound approaches that include independent validation. The results of these studies are heterogeneous both in terms of the number of genes in the predictors and in the specific genes included in each signature. This heterogeneity is expected given differences in study design, assay platform, tumor histology, and patient selection. A large, multi-center, blinded evaluation of eight independently derived genomic signatures of prognosis in 442 adenocarcinomas demonstrated that the addition of clinical covariates enhanced the performance of the signatures, relative to using gene expression alone. A method that relied on the

correlated expression of 100 gene clusters to predict subject outcome produced relatively good performance with several other methods showing similar performance.<sup>99</sup> Relatively higher expression of a cluster of 545 genes enriched for cell proliferation was associated with poor outcome. This study is a model for the careful handling of challenges inherent in translational cancer genomic studies and for its vast repository of clinical and pathologically annotated data. Independent prospective evaluation of the predictive accuracy of these signatures, prospective clinical trials, and application to small biopsy specimens <sup>181-184</sup> will be required to extend this area of research.

### Copy Number Analyses of Lung Adenocarcinoma Subtypes

Multiple studies have defined lung adenocarcinoma subtypes by utilizing techniques to assess DNA copy number changes. 41, 69, 238, 299-303 Adenocarcinoma subtype was examined in a comprehensive analysis utilizing comparative genomic hybridization (CGH) by Aviel-Ronen et al, 300 who contrasted former BAC and invasive mixed-type adenocarcinoma with former BAC features, most of which would probably be classified as invasive *adenocarcinoma with predominant lepidic growth* in the new classification. A large number of specific chromosomal alterations were detected such as gain at 1p, 2q, 5p, 7p, 11p, 11q, 12q, 16p, 16q, 17q, 20q, and 21q in both former BAC and the adenocarcinomas with lepidic growth. Although both types had similar chromosomal changes, the invasive adenocarcinomas with lepidic growth showed greater variability and frequency of chromosomal changes and with longer segmental alterations and deletions. Deletions were also more common in adenocarcinomas with lepidic growth and were observed mainly on 3p and 5q and to a lesser extent on 4q and 6q. The genomic profile of former BAC appears to be distinguishable from that of invasive adenocarcinoma with lepidic growth,

with the latter displaying greater genomic aberrations. This demonstrates a progression at the genomic level from former BAC to the invasive areas of adenocarcinoma with lepidic growth.

Weir et al, found the most common focal amplification event in lung adenocarcinoma involved chromosome 14q13.3 in 12% of cases and TTF1, also known as NKX2-1 was identified in this region.<sup>238</sup> Barletta et al examined histologic correlations with amplification of the *TTF-1* gene, and six cases demonstrated *TTF-1* amplification among the 49 acinar, papillary, and solid subtypes but not in tumors classified formerly as BAC.<sup>41</sup>

EGFR gene amplification was examined using fluorescence *in situ* hybridization (FISH) by Hirsch et al, who demonstrated that *EGFR* gene copy number detected by FISH is associated with improved response to gefitinib therapy in patients with advanced-stage former BAC and in adenocarcinomas with lepidic growth.<sup>301</sup> A strong relationship between mutation and *EGFR* amplification was also reported by Cappuzzo et al.<sup>304</sup> Conde et al reported similar results with a higher percentage of mutations among adenocarcinomas with former BAC and papillary morphologies relative to adenocarcinomas without these features.<sup>302</sup> Chang et al used chromogenic *in situ* hybridization (CISH) and found that TKI responsiveness was significantly associated with *EGFR* mutation and adenocarcinoma morphology, but only marginally with increased *EGFR* gene copy number.<sup>303</sup> Other studies report similar findings, but the relationship between adenocarcinoma subtype and *EGFR* copy number changes is often not indicated.<sup>176, 179, 305</sup>Motoi et al was one of the first studies to examine this and found no strong correlations between adenocarcinoma subtype and *EGFR* amplification using CISH.<sup>69</sup>

EGFR copy number analysis during the progression of adenocarcinomas has been examined. 245, 248 EGFR mutations precede copy number abnormalities. EGFR copy number heterogeneity was greater in the primary tumor than in corresponding metastases. 245 EGFR

amplification correlated with high histologic grade and/or invasive growth, and was rare in the precursor lesions AAH and former BAC.<sup>248</sup> Thus tumors with these changes appear more aggressive. Zhu et al showed that using a multivariate Cox model, high *EGFR* copy number was both a significant prognostic factor for poor survival (HR 1.93, CI:1.09-3.44, p <0.025) and a significant predictive factor of an erlotinib effect on survival (HR 0.33, CI 0.15-0.71, p <0.005).<sup>217</sup> The amplification of *MET* may be one possible mechanism associated with tumor resistance to erlotinib.<sup>248</sup> Finally, the application of these types of FISH analyses to small diagnostic samples was examined by Zudaire et al.<sup>182</sup> They found that over 90% of cases of paraffin-embedded transthoracic FNA samples were suitable for FISH for both *EGFR* and *c-MYC* analyses. These studies suggest that even when limited tumor material is available copy number analyses may provide prognostic information for EGFR amplification and an explanation for resistance to EGFR TKIs for MET amplification. However, *EGFR* mutation is more predictive of response to EGFR TKIs than amplification.<sup>179,222</sup>

#### **Multiple Pulmonary Nodules**

Several techniques have been tested to distinguish metastases from synchronous primary tumors including DNA microsatellite analysis, 306, 307 comparative genomic hybridization (CGH), 308 DNA mutation sequencing, 309-313 immunohistochemistry 314 and gene expression analysis. The utility of these assays is enhanced by their potential application to small biopsy specimens. These approaches have not been prospectively validated; thus their performance and efficacy in routine clinical practice remain to be established. However, these molecular techniques offer promising new ways to help in the distinction of synchronous primary tumors from metastases in patients with multiple adenocarcinoma nodules, which is critical for accurate tumor staging, determination of prognosis and for planning treatment. 315, 316

#### **Molecular Differences in Metastases versus Primary Tumors**

There may be important differences between the primary tumor and metastases of lung adenocarcinoma both with regard to morphology and biomarker expression, however, more study of this problem is needed.<sup>317</sup> The mutation status of metastases can be the same<sup>318, 319</sup> or different from that of the primary tumor and also among metastases, so a multidisciplinary approach is needed.<sup>320, 321</sup> The available data regarding *EGFR* mutations is mainly from tumor material collected at the time of diagnosis (either from the primary tumor or from metastases) and not from the point in time at which treatment with EGFR-inhibitors is given.

#### Molecular prognostic factors

Biomarkers that can predict patient prognosis have been extensively sought during the past 20 years. Immunohistochemical markers for which meta-analyses have been done include EGFR, <sup>322</sup> TTF-1, <sup>323</sup> p21ras, <sup>324</sup> HER2 <sup>325</sup>, p53, <sup>326, 327</sup> Ki67, <sup>328</sup> Bcl2 <sup>329</sup> and cyclooxygenase 2 (Cox-2). <sup>330</sup> All but EGFR, p21 ras and Cox-2 were statistically significant by meta-analysis. However, the magnitude of the association is generally weak with hazard ratios that range from 1.13 to 1.57.

Meta-analyses <sup>324, 326, 327</sup> showed that although prognostic impact of mutations of *p53* or *KRAS* gene might be statistically significant, their impact was not strong enough to be recommended for routine clinical use. In contrast, there is a suggestion that patients who underwent surgical resection for lung adenocarcinomas that have *EGFR* mutations appear to have better prognosis in the absence of EGFR TKI therapy than those without, based on two retrospective observational studies.<sup>331, 332</sup>

#### **Molecular Research Recommendations**

- 1) More investigation is needed of copy number variation, genomic, and proteomic markers for their relationship to clinical and pathologic variables.
- 2) EML4-ALK fusion gene needs further study, particularly in EGFR/KRAS negative cases.
- 3) We recommend that research studies of molecular markers be based on well annotated clinical and pathologic datasets, with adenocarcinomas diagnosed according to this classification.
- 4) MicroRNAs need further evaluation to determine if they can be helpful in lung adenocarcinoma risk stratification and outcome prediction. There is limited information regarding correlation with adenocarcinoma subtype classification.
- 5) Investigations combining both genomic and proteomic studies are needed to determine if they can provide more accurate sub-classification of NSCLC and adenocarcinoma, and more precise information regarding the risk stratification, outcome prediction, and treatment selection for different subtypes of adenocarcinoma.

## RADIOLOGIC FEATURES

A number of terms have been used to describe lung adenocarcinomas by CT imaging. In particular, for tumors that present as small nodules, the terms used have reflected the various ground-glass (nonsolid), solid or part-solid appearances that can occur. Largely based on the Fleischner Society glossary of terms<sup>335</sup> and the recently suggested guidelines by Godoy and Naidich for subsolid nodules,<sup>336</sup> we propose the following definitions: 1) a *pure ground-glass nodule (GGN)(synonym: non-solid nodule)* as a focal area of increased lung attenuation within which the margins of any normal structures, e.g. vessels, remain outlined, 2) a *solid nodule* as a

focal area of increased attenuation of such density that any normal structures, e.g. vessels, are completely obscured, and 3) *part-solid nodule* (synonym: semi-solid nodule) as a focal nodular opacity containing both solid and ground-glass components. The Fleischner Society glossary of terms for thoracic imaging defines a nodule on a CT scan as "a rounded or irregular opacity, well or poorly defined, measuring up to 3 cm in greatest diameter" in any plane. The opacity is greater than 3 cm, it is referred to as a mass. The  $\leq$ 3 cm cutoff is in keeping with our concept of the maximum accepted size for the pathologic diagnosis of AIS and MIA. The term *subsolid nodule* has also entered common radiologic usage, referring to both part-solid nodules and pure GGN. Optimal evaluation of subsolid nodules requires thin-section CT scans ( $\leq$ 3 mm thickness) to assess the solid versus ground-glass components.

#### Radiologic Spectrum According to Histologic Subtype

AAH is the earliest preinvasive lesion for lung adenocarcinoma detectable by thinsection CT. It appears as a small (usually  $\leq 5$  mm), ground-glass nodule (Figure 11)<sup>19, 23, 338-343</sup> AAH characteristically appears as a very faint pure GGN usually measuring  $\leq 5$  mm.<sup>344, 345</sup> The pure GGN of AAH can be single or multiple<sup>339, 343, 346</sup>

AIS is best demonstrated at CT (preferably thin-section) and sometimes can be seen on chest radiography. It is a noninvasive lesion, and non-mucinous AIS presents typically as a pure GGN (Figure 12) but sometimes as a part-solid or occasionally a solid nodule. <sup>19, 23, 340, 346-351</sup> AIS can be bubble-like. <sup>343, 349, 350, 352</sup>Mucinous AIS can appear as a solid nodule or consolidation (Figure 13). The pure GGN of AIS usually appears at thin-section CT as slightly higher attenuation than the very faint GGN of AAH. <sup>344-346</sup> AIS also can be single or multiple. <sup>19, 343, 349-351</sup>

MIA is variable in its imaging presentation, and is, as yet, not fully described, but a provisional description of the nonmucinous type at thin-section CT is a part-solid nodule consisting of a predominant ground-glass component and a small central solid component measuring 5 mm or less (Figure 14). <sup>47, 58</sup> Mucinous MIA (Figure 14) is less common than nonmucinous MIA and appears as a solid or part-solid nodule. <sup>52, 93, 120</sup>There is an overlap among imaging features of AAH, AIS and MIA.

#### **Radiology Recommendation #1**

When an opacity in the lung adenocarcinoma spectrum is either a pure GGN or part-solid nodule with a predominant ground-glass component, we recommend that the term BAC no longer be used. These tumors should be classified by the new terms: AIS, MIA, and LPA (strong recommendation, low quality evidence).

Invasive adenocarcinoma is usually a solid nodule (Figure 15), but may also be part-solid (Figure 16) and occasionally a GGN. <sup>23, 58, 103, 126, 339, 345, 346, 349, 350, 352-356</sup> A lobar pattern of ground-glass opacity (GGO) may occur (Figure 17). Bubble-like or cystic lucencies in stage IA adenocarcinoma have been described as correlating with well-differentiated tumors <sup>349, 350, 352, 353, 357, 358</sup> and slow growth. <sup>353, 358</sup> Thick (≥2 mm) coarse spiculation has been associated with lymph node metastasis, vascular invasion, and decreased survival post resection. <sup>23, 359</sup> For stage IA adenocarcinoma presenting as a part-solid nodule, an extensive ground-glass component suggests a favorable prognosis. <sup>18, 20, 23, 103, 105, 360-372</sup> Histologically the ground-glass component typically corresponds to a lepidic pattern and the solid component to invasive patterns. An intratumoral air bronchogram usually indicates a well-differentiated tumor. <sup>349, 353, 359, 371</sup> Absence of

pleural retraction for stage IA adenocarcinoma is also a favorable prognostic sign. <sup>359, 373</sup> In solid adenocarcinomas, the presence of notches, or concave cuts on thin section CT, has been associated with poor differentiation on histology and adverse outcome. <sup>374</sup>

Invasive mucinous adenocarcinoma, formerly called mucinous BAC, characteristically presents in imaging studies as a range of nodules to lobar replacement by a spectrum of patterns including GGO, mixed GGO/solid foci or consolidation, <sup>120, 351</sup> but intra-alveolar mucus may make the CT appearance solid or nearly solid (Figures 18 and 19). <sup>126, 375</sup> The mucoid component may appear as homogeneous consolidation with soft-tissue attenuation that is lower than that of muscle. After administration of an intravenous iodinated contrast agent, vessels are well shown traversing these regions (CT angiogram sign). <sup>120, 126, 354, 375</sup> Overlap does occur between imaging features of mucinous and nonmucinous invasive adenocarcinomas.

#### **Radiology Recommendation #2**

For overtly invasive adenocarcinomas previously classified as *mucinous BAC*, we recommend they be separated from non-mucinous adenocarcinomas and be classified as *invasive mucinous adenocarcinoma* (strong recommendation, moderate quality evidence).

Remark: At CT, this entity is usually solid or mostly-solid, has frequent air bronchograms, shows a lobar or multilobar distribution and frequently consists of multiple nodular or consolidative opacities (former term multicentric BAC).

#### Size and growth rate of lesions.

AAH characteristically is  $\leq$ 5 mm, but in a minority of cases may be up to 12 mm. <sup>19, 339, 341,</sup> <sup>342, 347, 376</sup>Growth is very slow. Although it has been suggested that a pure GGN <5 mm is so

unlikely to become a cancer that it needs no follow-up, <sup>336</sup> optimal frequency and duration of CT follow-up of a ground-glass nodule of any size is as yet unclear.

AIS is variable in size, but most are 2 cm or less. Growth is very slow. Suspicious GGNs, i.e.  $\geq 5$  mm diameter, are usually followed by at least annual follow-up CT examination, and an increase in size or attenuation is regarded as a sign of probable progression to invasive disease. For sizes >10 mm, closer follow-up is indicated with CT every 6 months to 1 year. However, all recommendations for following suspicious GGNs to date have been based on data from small observational studies and need further evaluation.  $^{338, 347, 350, 356, 371, 377-379}$ 

MIA has not yet been well defined in terms of imaging findings, in part because the histopathologic definition is difficult, and little is known about size and growth rates, but most MIA are less than 2 cm. <sup>58</sup> Invasive adenocarcinomas of the lung are variable in size and growth rates. For adenocarcinoma <2 cm, the smaller the tumor, the less likely there is to be vascular invasion. <sup>357</sup> Size of an adenocarcinoma does predict metastatic disease to the central nervous system: for a node-negative adenocarcinoma of 2 to 6 cm, the probability of metastatic disease to the central nervous system has been reported as 0.14 for a 2 cm tumor, increasing linearly to 0.72 for a 6 cm tumor. <sup>380, 381</sup>

For small solid nodules suspicious for lung cancer at CT, the recommendations for follow-up per Fleischner Society guidelines are currently widely recognized. However, these guidelines do not specifically address GGNs and part-solid nodules, as discussed by Godoy and Naidich.

Because the sizes of many of the clinically problematic nodular lesions at CT are small, how size is measured is especially important. Differences in CT scanners, window settings, and

inter- and intra-observer performance are common and may impact critically on assessments of size, especially in the CT follow-up of nodular lesions. 385-390

### Multiple primary lung cancers

Multifocal lung adenocarcinomas are not uncommon, being found in up to 8-22% in surgically resected adenocarcinomas<sup>391, 392</sup> and 18% of adenocarcinomas detected in screening programs.<sup>64</sup> Multiple lung adenocarcinomas can occur in the setting of multiple AAH, AIS, and invasive adenocarcinoma (Figure 20).<sup>343</sup> Similarities or differences in attenuation may provide clues regarding the relative percentage of lepidic versus solid histologic components.<sup>336</sup> Subsolid nodules are very rarely metastatic.<sup>393</sup>

#### Positron emission tomography (PET scanning)

Elevated standard uptake values (SUV) on FDG PET correlate with cellular proliferation and aggressiveness of the primary cancer (Figure 15 and 19). 348, 394-402 Sensitivity of PET for AIS is usually very low. 395, 399 PET is commonly used for staging and follow-up of invasive adenocarcinoma, and for lesions of 7 mm or larger, SUV for adenocarcinoma of the lung tend to be lower than for other histologic types of lung cancer, and correlate inversely with survival. 401, 403, 404 PET may be more accurate than CT for assessing response to chemotherapy, though more studies are needed. 405, 406 For mucinous vs. nonmucinous adenocarcinoma, after adjusting for size of the lesion, no significant difference in SUV has been found. 126 For a small, well differentiated adenocarcinoma of low FDG avidity (e.g. maximum SUV <2.5), follow-up PET to assess change in SUV as a diagnostic tool unfortunately appears to be of only limited value. 407

#### Magnetic resonance (MR)

MR has been investigated as a method for differentiating among small AIS, mixed invasive adenocarcinoma/AIS, and invasive adenocarcinoma. 408, 409 In the studies by Ohno, et al and Tanaka, et al, for the distinction of AIS/lepidic predominant (former BAC) from invasive adenocarcinoma, sensitivity was 86% and 97% and specificity was 100% and 77%, respectively 408, 409

# Imaging-guided percutaneous needle biopsy for molecular and immunohistochemical correlations.

Percutaneous imaging-guided needle biopsy, whether obtained by aspiration or as a core, allows molecular characterization from even minimal samples. 181, 182, 184

#### **Radiology Recommendations**

- 1) When an opacity in the lung adenocarcinoma spectrum is either a pure GGN or part-solid nodule with a predominant ground-glass component, we recommend that the term BAC no longer be used. These tumors should be classified by the new terms: AIS, MIA, and LPA (strong recommendation, low quality evidence).
- 2) For overtly invasive adenocarcinomas previously classified as mucinous BAC, we recommend they be separated from non-mucinous adenocarcinomas and be classified as invasive mucinous adenocarcinoma (strong recommendation, moderate quality evidence).

Remark: At CT, this entity is usually solid or mostly-solid, has frequent air bronchograms, shows a lobar or multilobar distribution and frequently consists of multiple nodular or consolidative opacities (former term multicentric BAC).

## **Radiology Considerations for Good Practice**

- 1) Radiologists performing biopsies should obtain sufficient tissue not only for traditional microscopic analysis, but also for immunohistochemical and molecular analysis.
- 2) Thin-section CT technique should be used for part-solid lesions, to record the size of a) the solid component and b) total tumor size, including both solid and ground-glass components (Figure 16).
- 3) Changes in shape, size and attenuation help determine follow-up and when intervention is appropriate.

#### **Radiology Research Recommendations**

- 1) What is the natural history of single and multiple GGNs? The frequency of invasive transformation of these lesions is unknown.
- 2) How should tumor size be measured: single largest diameter, bi-dimensional, volume? For part-solid lesions, size of both the entire lesion and solid component should be mentioned, because prognosis as a function of size is not yet well established in terms of the dimensions of the solid component. Correlation of the measurement of the solid component of part-solid lesions and size of the invasive component at histopathologic assessment is also needed. Careful attention to thin-section CT technique to assess changes over time in sizes of small adenocarcinomas of the lung is warranted. Inter- and intra-observer differences among

radiologists for measurements of the size of a nodule remain an important arena for inquiry. 385, Volumetric measurements also offer promise for assessing changes in size of indeterminate nodules, but error – both human and computer – remains an issue for small GGN, including identifying a possible solid component (Figure 17 B and C). 390, 410, 411

- 3) What is the CT attenuation according to the newly proposed lung adenocarcinoma histologic subtypes? CT histogram analysis suggests that attenuation characteristics may differ among AAH, AIS, and MIA.<sup>344</sup> Further investigations of these lesions using quantitative analysis are in order.
- 4) In the setting of multiple adenocarcinomas, can careful description of the attenuation (e.g. relative extent of ground-glass versus solid components) for each nodule assist in the determination whether the nodules are metastases versus synchronous or metachronous primary carcinomas, similar to the way comprehensive histologic subtyping is helpful pathologically?<sup>102</sup>
- 5) How can this new classification impact CT screening? Screening may reveal small cancers early in their natural history, <sup>64, 356, 412-420</sup> and cost/benefit issues, both medical and economic, remain an arena of active current research. <sup>410, 421-425</sup>
- *6)* What molecular correlations can be made with the spectrum of radiologic patterns of lung adenocarcinoma? Not many studies have attempted correlation of imaging and molecular findings. *EGFR* mutations have been described as correlating with >50% GGO, <sup>252, 426, 427</sup> with size <3.5 cm<sup>426, 428</sup> and with a high SUV level at PET of advanced-stage disease. <sup>426, 429</sup> Ki-67 has been described as associated with high SUV levels at PET<sup>430, 431</sup> and with dedifferentiation of the tumor. <sup>431</sup>

## **SURGICAL FEATURES**

The newly proposed adenocarcinoma classification, particularly introduction of the concepts of AIS and MIA, raises surgical issues to which no definite answer is available yet.

This relates to sublobar resection for early stage lung cancer, role of chest CT in selecting patients for sublobar resection, specific surgical approach for these lesions, extent of lymph node dissection, the role of frozen section analysis and the treatment of multiple small lung cancers.

Is sublobar (limited) resection adequate oncologic treatment for some early adenocarcinomas? One of the main reasons for defining the concepts of AIS and MIA in this classification is to raise the question whether these diagnoses can be anticipated by a GGO appearance on CT when presenting as a small, solitary lesion and whether limited resection may be effective therapy for such lesions. Lobectomy is still considered standard surgical treatment for tumors 2 cm or less in size which have a solid appearance on CT because such tumors are invasive carcinomas. Whether there can be any change in this standard care for lesions that present with a GGO appearance on CT awaits the results of two randomized trials (Japan Clinical Oncology Group, JCOG 0802 in Japan, CALGB 140503 in North America) that randomize such patients to either lobectomy or sublobar resection. Recently, there have been numerous retrospective studies that have suggested that sublobar (limited) resection for early lung cancers may be adequate surgical treatment, however, these are not randomized trials <sup>24-26</sup> Most reports showed no difference in survival or in locoregional recurrence between lobectomy and sublobar resection for tumors 2 cm or less in size. Tumors with a ground-glass nodule (GGO) appearance on CT are reported to have 100% disease free survival at 5 years after

complete resection. 18-21

Can CT be used to select patients for sublobar resection? In performing sublobar resections, several important factors affect the appropriateness of this intervention. These include the location (peripheral versus central), appearance (ground-glass versus solid), and size (T1a versus T1b versus T2) of the tumor. CT images, especially obtained by high-resolution CT scan with thin slices, are indispensable to evaluate these factors, and recent studies show rather good image-pathological correlations. In recent studies correlating CT findings of GGOs with histopathology, many of these lesions, though not all, correspond to preinvasive, non-invasive, or early forms of neoplastic growth, especially those of adenocarcinoma lineage 18-23, 336, 410

Is there a difference in outcome between VATS versus thoracotomy in the treatment of early stage lung adenocarcinoma? Several series suggest that there is no difference in overall survival between patients who have lobectomies performed by VATS versus those performed by thoracotomy for clinical stage I non-small cell lung cancer. A32, A33 Morbidity appears to be lower with the VATS approach. VATS is a standard approach for peripheral wedge resections; VATS segmentectomy is much less widely performed and requires further evaluation.

## What can be expected of pathologists at frozen section?

For a limited resection to be adequate oncologically, a precise pre- and intraoperative diagnosis is critical. The accuracy of intraoperative frozen section analysis in determining whether small lung adenocarcinomas have an invasive component still needs to be defined. The predictive value of frozen section ranges from 93 to 100% but not all papers clearly report the accuracy of frozen section analysis. <sup>65-67, 435</sup>

Evaluation of margins by frozen section may be problematic, especially when stapler cartridges have been used on both sides. Scraping or washing of staple lines with subsequent cytological analysis has been attempted. When a sublobar resection is performed, frozen section analysis of an interlobar, hilar or any suspicious lymph node is a useful staging evaluation, and when positive nodes are found, a lobectomy is indicated when there is no functional cardiopulmonary limitation.

# Should a systematic lymph node dissection be performed in every early stage adenocarcinoma?

The necessity of systematic hilar and mediastinal lymph node dissection is based on the fact that nearly 20% of pulmonary adenocarcinomas  $\leq$  20 mm and 5% of cases  $\leq$  10 mm in size are reported to have nodal metastases. A38-440 Lobe-specific nodal dissection, which limits dissection to the primary nodal regions draining the involved lobe, has been shown to be a potentially adequate alternative to complete systematic nodal dissection. Are recently reported multicenter prospective clinical trial randomizing patients with intraoperatively staged T1-2N0 – non-hilar N1 NSCLC to lymph node sampling versus systematic nodal dissection showed that systematic nodal dissection identified occult disease in 3.8% of patients but was not associated with a benefit in overall survival. These results should not be generalized to higher stage tumors. Recent studies also show that in some specific subsets of very early stage adenocarcinoma, especially GGO lesions, systematic lymph node dissection is not always required.

#### **Multiple lesions**

In the setting of multifocal lung adenocarcinomas, when there is no evidence of mediastinal lymph node invasion, multiple nodules are not a contra-indication for surgical exploration. A standard treatment algorithm for multiple lesions has not yet been established. Several factors have to be taken into consideration: number and size of the different nodules, synchronous versus metachronous lesions, ipsilateral versus contralateral, primary versus metastatic lesions, and specific nature (AAH, AIS, MIA).

#### **Surgery Research Recommendations**

- The precise role of limited resection has not been determined yet, due to a lack of randomized prospective trials.
- 2) The extent of lymph node dissection remains controversial.
- 3) The accuracy of frozen section in assessing the presence of invasive adenocarcinoma and the accuracy of frozen section or cytology of resection margins in sublobar resections need to be investigated further, and specific guidelines for frozen section analysis should be developed to guide intraoperative decisions.
- 4) Treatment of multiple lesions has not been standardized.

#### CLASSIFICATION IN A LOW RESOURCE SETTING

While this lung adenocarcinoma classification is written to incorporate special stains and molecular techniques, it is understood that some patients will need to be managed without immunohistochemical or molecular data. This may occur in parts of the world where resources

are limited or it may happen in academic centers where the additional tissue required for special studies is not available. This section briefly outlines how this classification can be applied in such situations.

#### **Pathologic Classification**

In the absence of molecular, immunohistochemical or histochemical testing, the diagnosis and subclassification of lung adenocarcinoma is based purely on light microscopic evaluation of pathologic material.

#### Resection Specimens

For resection specimens, the two situations where special stains may be useful include solid adenocarcinoma, for which mucin stains can help in the distinction from large cell carcinoma, and for which neuroendocrine markers can help diagnose large cell neuroendocrine carcinoma (LCNEC). In the former situation, if an adenocarcinoma shows a pure solid pattern without acinar, papillary or lepidic patterns, sometimes intracytoplasmic mucin can be seen on H&E stains. If this cannot be detected, the tumor should be classified as large cell carcinoma, mentioning that it was not possible to perform special stains. If a non-small cell carcinoma shows neuroendocrine morphology and neuroendocrine immunohistochemical markers cannot be performed, the tumor should be classified as large cell carcinoma with neuroendocrine morphology and a specific comment should be made that the tumor could be LCNEC, but that material was not available to confirm this immunohistochemically.

#### Small biopsies and Cytology

For small biopsies, if clear glandular or squamous differentiation is seen morphologically, the tumor can be classified as adenocarcinoma or squamous cell carcinoma, respectively. If there is some level of uncertainty, this can be reflected by the phrase: poorly

differentiated non-small cell carcinoma, favor adenocarcinoma (or squamous cell carcinoma), mentioning in a comment that special stains were not available and this diagnosis is based purely on light microscopic morphology. If no morphologic features of glandular or squamous differentiation are seen, the tumor should be classified as poorly differentiated NSCLC-NOS.

# Clinical, Radiologic and Surgical Approach to Aid Management of Patients in the Absence of Molecular or Immunohistochemical Data

Evaluation of patients with lung adenocarcinoma should be no different if the diagnosis is established in the absence of special techniques.

Whenever possible, a chest CT extending to adrenals and liver should be utilized for radiologic evaluation of such patients. In a low resource setting, chest radiography may reveal the primary lung cancer, pleural effusions and involvement of lymph nodes or bones, however given the much lower resolution with radiographs compared to CT, an attempt to obtain a chest CT examination should be made for accurate diagnosis and staging of tumor when possible.

If patients diagnosed in low resource settings may subsequently have tissue tested with molecular or immunohistochemical studies, tissue should be managed appropriately to make this possible.

Clinical management of lung adenocarcinoma patients without information about molecular status such as *EGFR* or *KRAS* mutations consists of standard surgical and chemotherapeutic approaches based on TNM staging.

#### IMPLICATIONS OF THIS CLASSIFICATION FOR TNM STAGING

There are several important implications of this new adenocarcinoma classification for staging that need to be considered for the next revision of the TNM classification. The changes

relating to the concepts of AIS, MIA and LPA parallel classification criteria and terminology currently used in breast cancer, 446 but they would not be applicable to other histologic types of lung cancer. In addition, the comprehensive histologic subtyping approach to assessing invasive adenocarcinomas in this classification provides a useful approach to staging multiple adenocarcinomas.

- 1) AIS would be classified as Tis. However, because *carcinoma in situ* (CIS) can occur with both lung squamous cell carcinoma and adenocarcinoma, these should be specified as Tis (squamous) or Tis (adenocarcinoma), similar to breast cancer where there is Tis (DCIS) for ductal CIS and Tis (LCIS) for lobular CIS.
- 2) MIA would be classified as T1mi, similar to microinvasive breast cancer, which defined as an invasive carcinoma with no focus measuring greater than 1 mm, however the size for MIA is not greater than 5 mm.
- 3) Also, similar to breast cancer, the size T factor for adenocarcinomas with an *in situ* or lepidic component may best predict prognosis according only to the size of the invasive component rather than the way it is currently done including total tumor size including both the invasive and the lepidic or *in situ* components. In early stage tumors, the tumor size T factor may need to be adjusted from total tumor size to only the size of the invasive component. This needs to be tested radiologically and pathologically by comparing survival according to total tumor size (GGO plus solid components by CT versus invasive vs *in situ*/lepidic components pathologically) compared to analysis only by the size of the solid or invasive component by CT and pathology examinations, respectively.

4) For multiple lung adenocarcinomas, comprehensive histologic subtyping can help in distinguishing intrapulmonary metastasis versus synchronous or metachronous primaries.<sup>102</sup> The role of molecular testing in this setting is promising, but needs further study.<sup>308</sup>

Many of these concepts need to be tested vigorously in the next 5 years in both early and advanced stage lung adenocarcinoma to determine whether they are robust enough to warrant changes in the 8<sup>th</sup> Edition TNM classification.

#### **ACKNOWLEDGEMENTS:**

Isabel Sulimanoff, MSKCC Senior Reference Librarian, for expert assistance with developing the search strategy and literature search. Drs. Holger Schunemann of the ATS Documents Development and Implementation Committee for advice about the systematic review. Thomas Barker, for administrative assistance.

#### FIGURE LEGENDS

- **Figure 1: Atypical adenomatous hyperplasia.** A) This 3 mm nodular lesion consists of atypical pneumocytes proliferating along preexisting alveolar walls. There is no invasive component. B) The slightly atypical pneumocytes are cuboidal and show gaps between the cells. Nuclei are hyperchromatic and a few show nuclear enlargement and multinucleation.
- **Figure 2: Nonmucinous Adenocarcinoma** *in situ*. A) This circumscribed non-mucinous tumor grows purely with a lepidic pattern. No foci of invasion or scarring are seen. B) The tumor shows atypical pneumocytes proliferating along the slightly thickened, but preserved, alveolar walls.
- **Figure 3: Mucinous Adenocarcinoma** *in situ*: A) This mucinous AIS consists of a nodular proliferation of mucinous columnar cells growing in a purely lepidic pattern. Although there is a small central scar, no stromal or vascular invasion is seen. B) The tumor cells consist of cuboidal to columnar cells with abundant apical mucin and small basally oriented nuclei.
- **Figure 4: Nonmucinous Minimally Invasive Adenocarcinoma:** A) This subpleural adenocarcinoma tumor consists primarily of lepidic growth with a small (<0.5 cm) central area of invasion. B) To the left is the lepidic pattern and on the right is an area of acinar invasion. C) These acinar glands are invading in the fibrous stroma.
- **Figure 5: Mucinous Minimally Invasive Adenocarcinoma:** A) This mucinous MIA consists of a tumor showing lepidic growth and a small (<0.5 cm) area of invasion. B) The tumor cells consist of mucinous columnar cells growing mostly in a lepidic pattern along the surface of alveolar walls. The tumor invades the areas of stromal fibrosis in an acinar pattern.
- Figure 6: Major histologic patterns of invasive adenocarcinoma. A) Lepidic predominant pattern with mostly lepidic growth (right) and a smaller area of invasive acinar adenocarcinoma (left). B) Lepidic pattern consists of a proliferation type II pneumocytes and Clara cells along the surface alveolar walls. C) Area of invasive acinar adenocarcinoma (same tumor as in 6A &B). D) Acinar adenocarcinoma consists of round to oval shaped malignant glands invading a fibrous stroma. E) Papillary adenocarcinoma consists of malignant cuboidal to columnar tumor cells growing on the surface of fibrovascular cores. F) Micropapillary adenocarcinoma consists of small papillary clusters of glandular cells growing within this airspace, most of which do not show fibrovascular cores. G) Solid adenocarcinoma with mucin consisting of sheets of tumor cells with abundant cytoplasm and mostly vesicular nuclei with several conspicuous nucleoli. No acinar, papillary or lepidic patterns are seen, but multiple cells have intracytoplasmic basophilic globules that suggest intracytoplasmic mucin. H) Solid adenocarcinoma with mucin. Numerous intracytoplasmic droplets of mucin are highlighted with this DPAS stain.

#### FIGURE LEGENDS (cont'd)

**Figure 7: Invasive Mucinous Adenocarcinoma**. A) This area of invasive mucinous adenocarcinoma demonstrates a pure lepidic growth. The tumor consists of columnar cells filled with abundant mucin in the apical cytoplasm and shows small basal oriented nuclei. B) However, elsewhere this tumor demonstrated invasion associated with desmoplastic stroma and an acinar pattern.

Figure 8: Adenocarcinoma, Variants. A) Colloid adenocarcinoma consists of abundant pools of mucin growing within and distending airspaces. Focally well differentiated mucinous glandular epithelium grows along the surface of fibrous septa and within the pools of mucin. Tumor cells may be very inconspicuous. B) This colloid adenocarcinoma contains a cystic component surrounded by a fibrous wall that is filled with pools of mucin; such a pattern was previously called mucinous cystadenocarcinoma. The surface of the fibrous wall is lined by well differentiated cuboidal or columnar mucinous epithelium. C) Fetal adenocarcinoma consists of malignant glandular cells growing in tubules and papillary structures. These tumor cells have prominent clear cytoplasm, and squamoid morules are be present. D) Enteric adenocarcinoma consists of an adenocarcinoma that morphologically resembles colonic adenocarcinoma with back to back angulated acinar structures. The tumor cells are cuboidal to columnar with nuclear pseudostratification.

#### Figure 9: Algorithm for Adenocarcinoma Diagnosis in Small Biopsies and/or Cytology.

STEP 1: When positive biopsies [fiberoptic bronchoscopy (FOB), transbronchial (TBBx), core, or surgical lung biopsy (SLBx)] or cytology (effusion, aspirate, washings, brushings) show clear adenocarcinoma (ADC) or squamous cell carcinoma (SQCC) morphology, the diagnosis can be firmly established. If there is neuroendocrine morphology the tumor may be classified as small cell carcinoma (SCLC) or non-small cell lung carcinoma (NSCLC), probably large cell neuroendocrine carcinoma (LCNEC) according to standard criteria. (+ = positive, - = negative, +/- = positive or negative) If there is no clear ADC or SQCC morphology, the tumor is regarded as NSCLC-not otherwise specified (NOS).

#### FIGURE LEGENDS (cont'd)

#### Figure 9 (cont'd)

STEP 2: NSCLC NOS can be further classified based on a) immunohistochemical stains b) mucin (DPAS or mucicarmine) stains, or c) molecular data. If the stains all favor ADC: positive ADC marker(s) (i.e. TTF-1 and/or mucin positive) with negative SQCC markers, then the tumor is classified as NSCLC, favor ADC. If SQCC markers (i.e. p63 and/or CK5/6) are positive with negative ADC markers, the tumor is classified as NSCLC, favor SQCC. If the ADC and SQCC markers are both strongly positive in different populations of tumor cells, the tumor is classified as NSCLC, NOS, with a comment it may represent adenosquamous carcinoma. If all markers are negative, the tumor is classified as NSCLC, NOS. See text for recommendations on NSCLCs with marked pleomorphic and overlapping ADC/SQCC morphology. † *EGFR* mutation testing should be performed in 1) classic ADC, 2) NSCLC, favor ADC, 3) NSCLC NOS and 4) NSCLC, NOS, possible adenosquamous carcinoma. In a NSCLC, NOS, if *EGFR* mutation is positive, the tumor is more likely to be ADC than SQCC.

STEP 3: If clinical management requires a more specific diagnosis than NSCLC, NOS, additional biopsies may be indicated.

(-ve = negative; +ive = positive; TTF-1: thyroid transcription factor-1; D-PAS +ve: periodic-acid-Schiff with diastase; +ve: positive; e.g.: for example; IHC: immunohistochemistry; NE: neuroendocrine; CD: cluster designation; CK: cytokeratin; NB: of note.)

**Figure 10:** Adenocarcinoma in Small Biopsy and Cytology. A, B & C: Poorly differentiated non-small cell carcinoma, favor adenocarcinoma. A) This core biopsy shows a solid pattern of growth and morphologically it lacks any acinar, papillary or lepidic patterns. The mucin stain was also negative. B) The TTF-1 stain is strongly positive. C) The p63 stain is very focally positive. The strongly and diffusely positive TTF-1 and only focal p63 staining favors adenocarcinoma. In this case *EGFR* mutation was positive. D) Cytology from different adenocarcinoma shows large malignant cells with abundant cytoplasm and prominent nuclei growing in an acinar structure.

**Figure 11: CT of preinvasive lesion (AAH or AIS).** Axial 2-mm image through the left upper lobe shows a 5 mm pure ground-glass nodule (GGN) which has remained stable for 8 years (arrow). AAH and AIS can be single or multiple.

**Figure 12: CT of a peripheral 2 cm nonmucinous AIS.** A) Axial CT section, B) coronal maximal intensity projection (MIP) image shows a pure GGN in the left lower lobe. Vessels and lung architecture are seen through the nodule.

#### FIGURE LEGENDS (cont'd)

- **Figure 13: CT of Mucinous Adenocarcinoma** *In Situ*. 2 cm predominantly solid nodule with air bronchogram (arrow) is noted in the left upper lobe
- **Figure 14: CT of Nonmucinous Minimally Invasive Adenocarcinoma**. Axial 2-mm CT section shows a peripheral, predominantly ground-glass, part-solid nodule in the right upper lobe, that includes a 4 X 3-mm solid component (arrow), which corresponded to invasion by pathology.
- **Figure 15: CT and FDG-PET of Invasive Adenocarcinoma.** A) Axial CT image and B) FDG-PET images show a 2-cm spiculated hypermetabolic solid nodule in the left lower lobe.
- **Figure 16: Invasive Adenocarcinoma.** A: Axial CT image shows a part-solid nodule in the left upper lobe. B) Corresponding sagittal CT images show automated estimation of the volume of (b) the solid component (1.188 cm³) and (c) the entire lesion (8.312 cm³). In this case, if tumor size were measured only by the invasive component, the size T factor would change from T2a (3.2 cm) to T1a (1.8 cm). Recording of total and invasive sizes are suggested until it is known whether invasive size predicts prognosis better than total size.
- **Figure 17: CT of Nonmucinous Lepidic Predominant Adenocarcinoma.** CT images show A) predominantly GGO in the right upper lobe and B) multiple GGN in the right lower lobe
- **Figure 18: CT of Invasive Mucinous Adenocarcinoma.** A) Axial and B) coronal CT images show multilobar consolidation and nodules mixed with GGO. Air bronchograms are present.
- **Figure 19: CT and FDG PET of Invasive Mucinous Adenocarcinoma.** A) Coronal CT and B) FDG-PET images show a hypermetabolic hypodense solid 4 cm mass in the right lower lobe.
- **Figure 20: CT of Multicentric GGNs of AIS/AAH.** A and B: Multiple subsolid nodules (arrows) on axial 3-mm CT images show differing sizes and attenuation. These were presumed to represent preinvasive lesions (AAH and AIS). Because the dominant nodule in the right upper lobe posteriorly near the fissure in part A (large arrowhead) appears somewhat dense, it was excised surgically and found to be nonmucinous AIS.

# TABLE 1: IASLC/ATS/ERS CLASSIFICATION OF LUNG ADENOCARCINOMA IN RESECTION SPECIMENS

#### PREINVASIVE LESIONS

Atypical adenomatous hyperplasia

Adenocarcinoma in situ (≤3 cm formerly BAC)

- nonmucinous
- mucinous
- mixed mucinous/non-mucinous

## **MINIMALLY INVASIVE ADENOCARCINOMA** (≤3 cm lepidic predominant tumor with ≤5 mm invasion)

- -nonmucinous
- -mucinous
- mixed mucinous/non-mucinous

#### INVASIVE ADENOCARCINOMA

Lepidic predominant (formerly non-mucinous BAC pattern, with >5 mm invasion)

Acinar predominant

Papillary predominant

Micropapillary predominant

Solid predominant with mucin production

#### VARIANTS OF INVASIVE ADENOCARCINOMA

Invasive mucinous adenocarcinoma (formerly mucinous BAC)

Colloid

Fetal (low and high grade)

Enteric

TABLE 2: PROPOSED IASLC/ATS/ERS CLASSIFICATION FOR SMALL BIOPSIES/CYTOLOGY

2004 WHO Classification	SMALL BIOPSY/CYTOLOGY: IASLC/ATS/ERS		
ADENOCARCINOMA	Morphologic adenocarcinoma patterns clearly present:		
Mixed subtype	Adenocarcinoma, describe identifiable patterns present (including		
Acinar	micropapillary pattern not included in 2004 WHO classification)		
Papillary			
Solid			
No 2004 WHO counterpart – most will be solid	Morphologic adenocarcinoma patterns not present (supported by		
adenocarcinomas	special stains):		
	Non-small cell carcinoma, favor adenocarcinoma		
Bronchioloalveolar carcinoma	Adenocarcinoma with lepidic pattern (if pure, add note: an invasive		
(nonmucinous)	component cannot be excluded)		
Bronchioloalveolar carcinoma	Mucinous adenocarcinoma (describe patterns present)		
(mucinous)			
Fetal	Adenocarcinoma with fetal pattern		
Mucinous (colloid)	Adenocarcinoma with colloid pattern		
Signet ring	Adenocarcinoma with (describe patterns present) and signet ring features		
Clear cell	Adenocarcinoma with (describe patterns present) and clear cell		
	features		
SQUAMOUS CELL CARCINOMA	Morphologic squamous cell patterns clearly present:		
Papillary	Squamous cell carcinoma		
Clear cell			
Small cell			
Basaloid			
No 2004 WHO counterpart	Morphologic squamous cell patterns not present (supported by stains): Non-small cell carcinoma, favor squamous cell carcinoma		
SMALL CELL CARCINOMA	Small cell carcinoma		
LARGE CELL CARCINOMA	Non-small cell carcinoma, not otherwise specified (NOS)		
Large cell neuroendocrine carcinoma	Non-small cell carcinoma with neuroendocrine (NE) morphology		
(LCNEC)	(positive NE markers), possible LCNEC		
(ECRE)	(positive 1/2 intrinces), possible 201/20		
Large cell carcinoma with NE	Non-small cell carcinoma with NE morphology (negative NE		
morphology (LCNEM)	markers) – see comment		
2 00 1	Comment: This is a non-small cell carcinoma where LCNEC is		
	suspected, but stains failed to demonstrate NE differentiation.		
	suspected, sur states to deliterate it.		
ADENOSOUAMOUS CARCINOMA			
ADENOSQUAMOUS CARCINOMA	Morphologic squamous cell and adenocarcinoma patterns present: Non-small cell carcinoma, NOS, (comment that glandular and		
ADENOSQUAMOUS CARCINOMA	Morphologic squamous cell and adenocarcinoma patterns present:		
	Morphologic squamous cell and adenocarcinoma patterns present: Non-small cell carcinoma, NOS, (comment that glandular and squamous components are present)		
	Morphologic squamous cell and adenocarcinoma patterns present: Non-small cell carcinoma, NOS, (comment that glandular and		
ADENOSQUAMOUS CARCINOMA  No counterpart in 2004 WHO classification	Morphologic squamous cell and adenocarcinoma patterns present: Non-small cell carcinoma, NOS, (comment that glandular and squamous components are present)  Morphologic squamous cell or adenocarcinoma patterns present and stains are conflicting (TTF1 and p63 positive) or suggest the other pattern is also present		
	Morphologic squamous cell and adenocarcinoma patterns present: Non-small cell carcinoma, NOS, (comment that glandular and squamous components are present)  Morphologic squamous cell or adenocarcinoma patterns present and stains are conflicting (TTF1 and p63 positive) or suggest the other pattern is also present Non-small cell carcinoma, NOS, comment that glandular and		
	Morphologic squamous cell and adenocarcinoma patterns present: Non-small cell carcinoma, NOS, (comment that glandular and squamous components are present)  Morphologic squamous cell or adenocarcinoma patterns present and stains are conflicting (TTF1 and p63 positive) or suggest the other pattern is also present  Non-small cell carcinoma, NOS, comment that glandular and squamous differentiation seen by IHC)		
	Morphologic squamous cell and adenocarcinoma patterns present: Non-small cell carcinoma, NOS, (comment that glandular and squamous components are present)  Morphologic squamous cell or adenocarcinoma patterns present and stains are conflicting (TTF1 and p63 positive) or suggest the other pattern is also present  Non-small cell carcinoma, NOS, comment that glandular and squamous differentiation seen by IHC)  Comment (for either setting): this could represent adenosquamous		
	Morphologic squamous cell and adenocarcinoma patterns present: Non-small cell carcinoma, NOS, (comment that glandular and squamous components are present)  Morphologic squamous cell or adenocarcinoma patterns present and stains are conflicting (TTF1 and p63 positive) or suggest the other pattern is also present  Non-small cell carcinoma, NOS, comment that glandular and squamous differentiation seen by IHC)  Comment (for either setting): this could represent adenosquamous carcinoma.		
ADENOSQUAMOUS CARCINOMA  No counterpart in 2004 WHO classification  Sarcomatoid carcinoma	Morphologic squamous cell and adenocarcinoma patterns present: Non-small cell carcinoma, NOS, (comment that glandular and squamous components are present)  Morphologic squamous cell or adenocarcinoma patterns present and stains are conflicting (TTF1 and p63 positive) or suggest the other pattern is also present  Non-small cell carcinoma, NOS, comment that glandular and squamous differentiation seen by IHC)  Comment (for either setting): this could represent adenosquamous		
No counterpart in 2004 WHO classification	Morphologic squamous cell and adenocarcinoma patterns present: Non-small cell carcinoma, NOS, (comment that glandular and squamous components are present)  Morphologic squamous cell or adenocarcinoma patterns present and stains are conflicting (TTF1 and p63 positive) or suggest the other pattern is also present  Non-small cell carcinoma, NOS, comment that glandular and squamous differentiation seen by IHC)  Comment (for either setting): this could represent adenosquamous carcinoma.		

# TABLE 3: CATEGORIES OF NEW ADENOCARCINOMA CLASSIFICATION WHERE FORMER BAC CONCEPT WAS USED

- 1) Adenocarcinoma in situ (AIS), which can be non-mucinous and rarely mucinous
- 2) Minimally invasive adenocarcinoma (MIA), which can be non-mucinous and rarely mucinous
- 3) Lepidic predominant adenocarcinoma (nonmucinous)
- 4) Adenocarcinoma, predominantly invasive with some nonmucinous lepidic component (includes some resected tumors, formerly classified as mixed subtype and some clinically advanced adenocarcinomas formerly classified as nonmucinous BAC)
- 5) Invasive mucinous adenocarcinoma (formerly mucinous BAC)

BAC=bronchioloalveolar carcinoma

# TABLE 4: DIFFERENCE BETWEEN INVASIVE MUCINOUS ADENOCARCINOMA AND NONMUCINOUS ADENOCARCINOMA IN SITU/MINIMALLY INVASIVE ADENOCARCINOMA/LEPIDIC PREDOMINANT ADENOCARCINOMA

	Invasive Mucinous Adenocarcinoma (Formerly Mucinous BAC)	Nonmucinous AIS/MIA/LPA (Formerly Non-mucinous BAC)  101/140(72%) 52, 127, 128, 447, 448  75/164 (46%) 52, 127, 128, 447, 449  Majority ground-glass attenuation. 23, 56, 58, 103, 339, 345, 350, 353-355	
Female	49/84 (58%) <sup>52, 127, 128, 447, 448</sup>		
Smoker	39/87 (45%) <sup>447 52, 127, 128, 449</sup>		
Radiographic appearance	Majority consolidation; Air-bronchogram <sup>126</sup> Frequent multifocal & multi-lobar presentation <sup>56, 120, 126, 129, 351</sup>		
Cell type	Mucin-filled, columnar and/or goblet <sup>50-52, 126, 450</sup>	Type II pneumocyte &/or Clara cell <sup>50-52, 126, 450</sup>	
Phenotype			
CK7	Mostly positive ( $\sim 88\%$ )† 54, 55, 122, 451-453	Positive ( $\sim 98\%$ )† <sup>54, 55, 122, 451-453</sup>	
CK20	Positive (~54%); 54, 55, 122, 451-453	Negative $(\sim 5\%)$ † 54, 55, 122, 451-453	
TTF-1	Mostly negative ( $\sim$ 17%) $_{1}$ $^{454, 55, 127, 451-453}$	Positive (~67%)†54, 55, 127, 451-453	
Genotype			
KRAS mutation	Frequent ( $\sim$ 76%)† <sup>55, 94, 128, 129, 256, 262-265</sup>	Some (~13%)† <sup>55, 128, 129, 256, 262-265</sup>	
EGFR mutation	Almost none (~3)†55, 128, 129, 256, 262, 263	Frequent ( $\sim 45\%$ ) † 55, 128, 129, 256, 262, 263	

BAC = bronchioloalveolar carcinoma; AIS=adenocarcinoma *in situ*; MIA=minimally invasive adenocarcinoma; LPA=lepidic predominant adenocarcinoma;† numbers represent the percentage of cases that are reported to be positive.

TABLE 5: ADENOCARCINOMA HISTOLOGIC SUBTYPES, MOLECULAR AND RADIOLOGICAL ASSOCIATIONS

Histological subtype predominant	Molecular Features	CT. Scan appearance	Gene pathways associated	References
Nonmucinous AIS MIA	TTF1 + (100%) EGFR mutation never-smokers: 10-30% KRAS mutation smokers: 10-30%	GGN, Part-solid nodule	Not known	242, 257, 262, 376, 454
Lepidic (nonmucinous)	TTF1 + (100%) EGFR mutation never-smokers: 10-30% EGFR amplification: 20-50% KRAS mutation smokers: 10% BRAF mutations: 5%	Part solid nodule GGN or solid nodule	Low cell cycle stimulatory <sup>285</sup> High wnt	69, 242, 247, 259, 302, 376, 455-457
Papillary	TTF1 + (90-100 %) EGFR mutation : 10-30% EGFR amplification : 20-50% KRAS mutation 3% (lack of KRAS) ERBB2 mutations : 3% p53 mutations : 30% BRAF mutations : 5%	Solid nodule	Low cell cycle <sup>285</sup> stimulatory High EGFR High Notch	69, 98, 245, 247, 259, 301, 302, 409, 455, 456, 458
Acinar	TTF1 + or –  KRAS mutation in smokers  smokers (20%)  EGFR mutations <10%  non smokers  EGFR amplification: 10%  EML4/ALK translocation - >5%  P53 mutations: 40%	Solid nodule	High PDGF <sup>285</sup> Low EGFR Low angiogenesis	69, 98, 250, 305
Micropapillary	KRAS mutations (33%) EGFR mutations (20%) BRAF mutations (20%)	Unknown	Unknown	69, 95, 457
Solid	TTF1 (70%) MUC1 positive KRAS mutation smokers: 10-30% EGFR mutation never-smokers: 10-30% EGFR amplification: 20-50% EML4/ALK translocation >5% p53 mutation: 50% LRP1B mutations INHBA mutations	Solid	High cell cycle stimulatory+ <sup>285</sup> High angiogenesis High JAK-STAT Low Notch	69, 98, 125, 250, 258, 305
Invasive mucinous adenocarcinoma	TTF1 (0-33% positive)  KRAS mutation - 80% - 100%  No EGFR mutation  MUC5+ MUC6+ MUC2+	Consolidation, air broncho- grams; less often GGO	Not known	123, 125, 126, 256, 262, 263, 266, 451, 458-460

AIS = adenocarcinoma in situ; MIA= minimally invasive adenocarcinoma; GGN- ground glass nodule

#### Reference List

- 1. Boyle P, Levin B. World Cancer Report 2008. Lyon: International Agency for Research on Cancer; 2008.
- 2. Parkin DM, Bray F, Ferlay J, Pisani P. Global cancer statistics, 2002. CA Cancer J Clin 2005/3;55:74-108.
- 3. Curado MP, Edwards B, Shin HR, et al. Cancer Incidence in Five Continents, Vol. IX. Lyon: IARC Scientific Publications; 2007.
- 4. Travis WD, Brambilla E, Muller-Hermelink HK, Harris CC. Pathology and Genetics. Tumours of the Lung, Pleura, Thymus and Heart. Lyon France: IARC Press; 2004.
- 5. Travis WD, Colby TV, Corrin B, Shimosato Y, Brambilla E. Histological Typing of Lung and Pleural Tumors. Berlin: Springer; 1999.
- 6. WHO. Histological typing of lung tumours. Geneva: World Health Organization (WHO); 1967.
- 7. WHO. Histological typing of lung tumors. Geneva: World Health Organization (WHO); 1981.
- 8. Mok TS, Wu YL, Thongprasert S, et al. Gefitinib or carboplatin-paclitaxel in pulmonary adenocarcinoma. N Engl J Med 2009;361:947-57.
- 9. Mitsudomi T, Morita S, Yatabe Y, et al. Gefitinib versus cisplatin plus docetaxel in patients with non-small-cell lung cancer harbouring mutations of the epidermal growth factor receptor (WJTOG3405): an open label, randomised phase 3 trial. Lancet Oncol 2010;11:121-8.
- 10. Maemondo M, Inoue A, Kobayashi K, et al. Gefitinib or chemotherapy for non-small-cell lung cancer with mutated EGFR. N Engl J Med 2010;362:2380-8.
- 11. Zhou C, Wu Y-L, Chen G, et al. Efficacy results from the randomized phase III OPTIMAL (CTONG 0802) study comparing first-line erlotinib versus carboplatin (CBDCA) plus gemcitabine (GEM) in Chinese advanced non-small cell lung cancer (NSCLC) patients (PTS) with EGFR activating mutations. Ann Oncol 2010;21.
- 12. Scagliotti GV, Park K, Patil S, et al. Survival without toxicity for cisplatin plus pemetrexed versus cisplatin plus gemcitabine in chemonaive patients with advanced non-small cell lung cancer: a risk-benefit analysis of a large phase III study. Eur J Cancer 2009;45:2298-303.
- 13. Scagliotti GV, Parikh P, von Pawel J, et al. Phase III study comparing cisplatin plus gemcitabine with cisplatin plus pemetrexed in chemotherapy-naive patients with advanced-stage non-small-cell lung cancer. J Clin Oncol 2008;26:3543-51.
- 14. Ciuleanu T, Brodowicz T, Zielinski C, et al. Maintenance pemetrexed plus best supportive care versus placebo plus best supportive care for non-small-cell lung cancer: a randomised, double-blind, phase 3 study. Lancet 2009;374:1432-40.
- 15. Scagliotti G, Hanna N, Fossella F, et al. The differential efficacy of pemetrexed according to NSCLC histology: a review of two Phase III studies. Oncologist 2009;14:253-63.
- 16. Johnson DH, Fehrenbacher L, Novotny WF, et al. Randomized phase II trial comparing bevacizumab plus carboplatin and paclitaxel with carboplatin and paclitaxel alone in previously untreated locally advanced or metastatic non-small-cell lung cancer. JClinOncol 2004;22:2184-91.
- 17. Cohen MH, Gootenberg J, Keegan P, Pazdur R. FDA drug approval summary: bevacizumab (Avastin) plus Carboplatin and Paclitaxel as first-line treatment of advanced/metastatic recurrent nonsquamous non-small cell lung cancer. Oncologist 2007;12:713-8.
- 18. Kodama K, Higashiyama M, Yokouchi H, et al. Prognostic value of ground-glass opacity found in small lung adenocarcinoma on high-resolution CT scanning. Lung Cancer 2001;33:17-25.

- 19. Suzuki K, Asamura H, Kusumoto M, Kondo H, Tsuchiya R. "Early" peripheral lung cancer: prognostic significance of ground glass opacity on thin-section computed tomographic scan. Ann Thorac Surg 2002;74:1635-9.
- 20. Takamochi K, Nagai K, Yoshida J, et al. Pathologic N0 status in pulmonary adenocarcinoma is predictable by combining serum carcinoembryonic antigen level and computed tomographic findings. J Thorac Cardiovasc Surg 2001;122:325-30.
- 21. Sakurai H, Maeshima A, Watanabe S, et al. Grade of stromal invasion in small adenocarcinoma of the lung: histopathological minimal invasion and prognosis. Am J Surg Pathol 2004;28:198-206.
- 22. Adler B, Padley S, Miller RR, Muller NL. High-resolution CT of bronchioloalveolar carcinoma. AJR Am J Roentgenol 1992;159:275-7.
- 23. Aoki T, Tomoda Y, Watanabe H, et al. Peripheral lung adenocarcinoma: correlation of thinsection CT findings with histologic prognostic factors and survival. Radiology 2001;220:803-9.
- 24. El-Sherif A, Gooding WE, Santos R, et al. Outcomes of sublobar resection versus lobectomy for stage I non-small cell lung cancer: a 13-year analysis. Ann Thorac Surg 2006;82:408-15.
- 25. Nakamura H, Kawasaki N, Taguchi M, Kabasawa K. Survival following lobectomy vs limited resection for stage I lung cancer: a meta-analysis. Br J Cancer 2005;92:1033-7.
- 26. Okada M, Koike T, Higashiyama M, Yamato Y, Kodama K, Tsubota N. Radical sublobar resection for small-sized non-small cell lung cancer: a multicenter study. J Thorac Cardiovasc Surg 2006;132:769-75.
- 27. Shah PL, Singh S, Bower M, Livni N, Padley S, Nicholson AG. The role of transbronchial fine needle aspiration in an integrated care pathway for the assessment of patients with suspected lung cancer. J Thorac Oncol 2006;1:324-7.
- 28. Edwards SL, Roberts C, McKean ME, Cockburn JS, Jeffrey RR, Kerr KM. Preoperative histological classification of primary lung cancer: accuracy of diagnosis and use of the non-small cell category. J Clin Pathol 2000;53:537-40.
- 29. Cataluna JJ, Perpina M, Greses JV, Calvo V, Padilla JD, Paris F. Cell type accuracy of bronchial biopsy specimens in primary lung cancer. Chest 1996;109:1199-203.
- 30. Travis WD, Rekhtman N, Riley GJ, et al. Pathologic diagnosis of advanced lung cancer based on small biopsies and cytology: a paradigm shift. J Thorac Oncol 2010;5:411-4.
- 31. Survey Monkey. (Accessed at <u>www.surveymonkey.com.</u>)
- 32. Schunemann HJ, Jaeschke R, Cook DJ, et al. An official ATS statement: grading the quality of evidence and strength of recommendations in ATS guidelines and recommendations. Am J Respir Crit Care Med 2006;174:605-14.
- 33. Schunemann HJ, Oxman AD, Brozek J, et al. GRADE: assessing the quality of evidence for diagnostic recommendations. ACP JClub 2008;149:2-3.
- 34. Schunemann HJ, Oxman AD, Brozek J, et al. Grading quality of evidence and strength of recommendations for diagnostic tests and strategies. BMJ 2008;336:1106-10.
- 35. Guyatt GH, Oxman AD, Kunz R, et al. Going from evidence to recommendations. BMJ 2008;336:1049-51.
- 36. Guyatt GH, Oxman AD, Kunz R, Vist GE, Falck-Ytter Y, Schunemann HJ. What is "quality of evidence" and why is it important to clinicians? BMJ 2008;336:995-8.
- 37. Guyatt GH, Oxman AD, Vist GE, et al. GRADE: an emerging consensus on rating quality of evidence and strength of recommendations. BMJ 2008;336:924-6.
- 38. Guyatt G, Oxman AD, Kunz R, et al. GRADE Guidelines: 1. Introduction GRADE evidence profiles and summary of findings tables. J Clin Epid 2011;In press.
- 39. Loo PS, Thomas SC, Nicolson MC, Fyfe MN, Kerr KM. Subtyping of undifferentiated non-small cell carcinomas in bronchial biopsy specimens. J Thorac Oncol 2010;5:442-7.

- 40. Nicholson AG, Gonzalez D, Shah P, et al. Refining the diagnosis and EGFR status of non-small cell lung carcinoma in biopsy and cytologic material, using a panel of mucin staining, TTF-1, cytokeratin 5/6, and P63, and EGFR mutation analysis. J Thorac Oncol 2010;5:436-41.
- 41. Barletta JA, Perner S, Iafrate AJ, et al. Clinical Significance of TTF-1 Protein Expression and TTF-1 Gene Amplification in Lung Adenocarcinoma. J Cell Mol Med 2009;13:1977-86.
- 42. Deshpande CG, Geisinger K, Petersen I, et al. Grading of lung adenocarcinoma: architectural versus nuclear approach. Mod Pathol 2009;22:352A.
- 43. Sica G, Yoshizawa A, Sima CS, et al. A grading system of lung adenocarcinomas based on histologic pattern is predictive of disease recurrence in stage I tumors. Am J Surg Pathol 2010;34:1155-62.
- 44. Yoshizawa A, Motoi N, Riely GJ, et al. Prognostic significance of the proposed IASLC/ATS/ERS revised classification of lung adenocarcinoma in 514 Stage I lung adenocarcinomas. Mod Pathol 2011;23.
- 45. Thunnissen FB, Beasley MB, Borczuk A, et al. Reproducibility of histopathological subtypes in pulmonary adenocarcinoma. Mod Pathol 2010;23:415A.
- 46. Noguchi M, Morikawa A, Kawasaki M, et al. Small adenocarcinoma of the lung. Histologic characteristics and prognosis. Cancer 1995;75:2844-52.
- 47. Borczuk AC, Qian F, Kazeros A, et al. Invasive size is an independent predictor of survival in pulmonary adenocarcinoma. Am J Surg Pathol 2009;33:462-9.
- 48. Yim J, Zhu LC, Chiriboga L, Watson HN, Goldberg JD, Moreira AL. Histologic features are important prognostic indicators in early stages lung adenocarcinomas. Mod Pathol 2007;20:233-41.
- 49. Goldstein NS, Mani A, Chmielewski G, Welsh R, Pursel S. Prognostic factors in T1 NO MO adenocarcinomas and bronchioloalveolar carcinomas of the lung. Am J Clin Pathol 1999;112:391-402.
- 50. Clayton F. Bronchioloalveolar carcinomas. Cell types, patterns of growth, and prognostic correlates. Cancer 1986;57:1555-64.
- 51. Daly RC, Trastek VF, Pairolero PC, et al. Bronchoalveolar carcinoma: factors affecting survival. Ann Thorac Surg 1991;51:368-76; discussion 76-7.
- 52. Manning JT, Jr., Spjut HJ, Tschen JA. Bronchioloalveolar carcinoma: The significance of two histopathologic types. Cancer 1984;54:525-34.
- 53. Riquet M, Foucault C, Berna P, Assouad J, Dujon A, Danel C. Prognostic value of histology in resected lung cancer with emphasis on the relevance of the adenocarcinoma subtyping. Ann Thorac Surg 2006;81:1988-95.
- 54. Goldstein NS, Thomas M. Mucinous and nonmucinous bronchioloalveolar adenocarcinomas have distinct staining patterns with thyroid transcription factor and cytokeratin 20 antibodies. Am J Clin Pathol 2001;116:319-25.
- 55. Garfield DH, Cadranel J, West HL. Bronchioloalveolar carcinoma: the case for two diseases. Clin Lung Cancer 2008;9:24-9.
- 56. Garfield DH, Cadranel J. The importance of distinguishing mucinous and nonmucinous bronchioloalveolar carcinomas. Lung 2009;187:207-8.
- 57. Garfield DH, Franklin WA. A comparison of survival and disease-specific survival in surgically resected, lymph node-positive bronchioloalveolar carcinoma versus nonsmall cell lung cancer: Implications for adjuvant therapy. Cancer 2008;113:1107-8.
- 58. Travis WD, Garg K, Franklin WA, et al. Evolving concepts in the pathology and computed tomography imaging of lung adenocarcinoma and bronchioloalveolar carcinoma. J Clin Oncol 2005;23:3279-87.
- 59. West HL, Garfield DH. Bronchioloalveolar carcinoma: not as easy as "BAC". J Thorac Oncol 2009;4:1047-8.

- 60. Raz DJ, He B, Rosell R, Jablons DM. Bronchioloalveolar carcinoma: a review. Clin Lung Cancer 2006;7:313-22.
- 61. Gandara DR. Bronchioloalveolar carcinoma: the "changing face of lung cancer". Clin Lung Cancer 2006;7:299.
- 62. Watanabe S, Watanabe T, Arai K, Kasai T, Haratake J, Urayama H. Results of wedge resection for focal bronchioloalveolar carcinoma showing pure ground-glass attenuation on computed tomography. Ann Thorac Surg 2002;73:1071-5.
- 63. Sakurai H, Dobashi Y, Mizutani E, et al. Bronchioloalveolar carcinoma of the lung 3 centimeters or less in diameter: a prognostic assessment. Ann Thorac Surg 2004;78:1728-33.
- 64. Vazquez M, Carter D, Brambilla E, et al. Solitary and multiple resected adenocarcinomas after CT screening for lung cancer: histopathologic features and their prognostic implications. Lung Cancer 2009;64:148-54.
- 65. Yamato Y, Tsuchida M, Watanabe T, et al. Early results of a prospective study of limited resection for bronchioloalveolar adenocarcinoma of the lung. Ann Thorac Surg 2001;71:971-4.
- 66. Yamada S, Kohno T. Video-assisted thoracic surgery for pure ground-glass opacities 2 cm or less in diameter. Ann Thorac Surg 2004;77:1911-5.
- 67. Yoshida J, Nagai K, Yokose T, et al. Limited resection trial for pulmonary ground-glass opacity nodules: fifty-case experience. J Thorac Cardiovasc Surg 2005;129:991-6.
- 68. Koike T, Togashi K, Shirato T, et al. Limited resection for noninvasive bronchioloalveolar carcinoma diagnosed by intraoperative pathologic examination. Ann Thorac Surg 2009;88:1106-11.
- 69. Motoi N, Szoke J, Riely GJ, et al. Lung adenocarcinoma: modification of the 2004 WHO mixed subtype to include the major histologic subtype suggests correlations between papillary and micropapillary adenocarcinoma subtypes, EGFR mutations and gene expression analysis. Am J Surg Pathol 2008;32:810-27.
- 70. Carey FA, Wallace WA, Fergusson RJ, Kerr KM, Lamb D. Alveolar atypical hyperplasia in association with primary pulmonary adenocarcinoma: a clinicopathological study of 10 cases. Thorax 1992;47:1041-3.
- 71. Weng S, Tsuchiya E, Satoh Y, Kitagawa T, Nakagawa K, Sugano H. Multiple atypical adenomatous hyperplasia of type II pneumonocytes and bronchio-alveolar carcinoma. Histopathology 1990;16:101-3.
- 72. Nakanishi K. Alveolar epithelial hyperplasia and adenocarcinoma of the lung. Arch Pathol Lab Med 1990;114:363-8.
- 73. Nakahara R, Yokose T, Nagai K, Nishiwaki Y, Ochiai A. Atypical adenomatous hyperplasia of the lung: a clinicopathological study of 118 cases including cases with multiple atypical adenomatous hyperplasia. Thorax 2001/4;56:302-5.
- 74. Miller RR. Bronchioloalveolar cell adenomas. American Journal of Surgical Pathology 1990;14:904-12.
- 75. Nakayama H, Noguchi M, Tsuchiya R, Kodama T, Shimosato Y. Clonal growth of atypical adenomatous hyperplasia of the lung: cytofluorometric analysis of nuclear DNA content. Mod Pathol 1990;3:314-20.
- 76. Niho S, Yokose T, Suzuki K, Kodama T, Nishiwaki Y, Mukai K. Monoclonality of atypical adenomatous hyperplasia of the lung. Am J Pathol 1999;154:249-54.
- 77. Sakamoto H, Shimizu J, Horio Y, et al. Disproportionate representation of KRAS gene mutation in atypical adenomatous hyperplasia, but even distribution of EGFR gene mutation from preinvasive to invasive adenocarcinomas. J Pathol 2007;212:287-94.
- 78. Westra WH, Baas IO, Hruban RH, et al. K-ras oncogene activation in atypical alveolar hyperplasias of the human lung. Cancer Res 1996;56:2224-8.

- 79. Kohno T, Kunitoh H, Suzuki K, et al. Association of KRAS Polymorphisms with Risk for Lung Adenocarcinoma Accompanied by Atypical Adenomatous Hyperplasias. Carcinogenesis 2008;29:957-63.
- 80. Yoshida Y, Shibata T, Kokubu A, et al. Mutations of the epidermal growth factor receptor gene in atypical adenomatous hyperplasia and bronchioloalveolar carcinoma of the lung. Lung Cancer 2005/10;50:1-8.
- 81. Kitamura H, Kameda Y, Nakamura N, et al. Atypical adenomatous hyperplasia and bronchoalveolar lung carcinoma. Analysis by morphometry and the expressions of p53 and carcinoembryonic antigen. Am J Surg Pathol 1996;20:553-62.
- 82. Takamochi K, Ogura T, Suzuki K, et al. Loss of heterozygosity on chromosomes 9q and 16p in atypical adenomatous hyperplasia concomitant with adenocarcinoma of the lung. Am J Pathol 2001;159:1941-8.
- 83. Licchesi JD, Westra WH, Hooker CM, Herman JG. Promoter hypermethylation of hallmark cancer genes in atypical adenomatous hyperplasia of the lung. Clin Cancer Res 2008;14:2570-8.
- 84. Nakanishi K, Kawai T, Kumaki F, Hirot S, Mukai M, Ikeda E. Expression of human telomerase RNA component and telomerase reverse transcriptase mRNA in atypical adenomatous hyperplasia of the lung. Human Pathology 2002;33:697-702.
- 85. Seki N, Takasu T, Mandai K, et al. Expression of eukaryotic initiation factor 4E in atypical adenomatous hyperplasia and adenocarcinoma of the human peripheral lung. Clin Cancer Res 2002;8:3046-53.
- 86. Licchesi JD, Westra WH, Hooker CM, Machida EO, Baylin SB, Herman JG. Epigenetic alteration of Wnt pathway antagonists in progressive glandular neoplasia of the lung. Carcinogenesis 2008.
- 87. Kerr KM, MacKenzie SJ, Ramasami S, et al. Expression of Fhit, cell adhesion molecules and matrix metalloproteinases in atypical adenomatous hyperplasia and pulmonary adenocarcinoma. J Pathol 2004;203:638-44.
- 88. Maeshima AM, Tochigi N, Yoshida A, Asamura H, Tsuta K, Tsuda H. Clinicopathologic analysis of multiple (five or more) atypical adenomatous hyperplasias (AAHs) of the lung: evidence for the AAH-adenocarcinoma sequence. J Thorac Oncol 2010;5:466-71.
- 89. Mori M, Rao SK, Popper HH, Cagle PT, Fraire AE. Atypical adenomatous hyperplasia of the lung: a probable forerunner in the development of adenocarcinoma of the lung. Mod Pathol 2001;14:72-84.
- 90. Kitamura H, Kameda Y, Ito T, Hayashi H. Atypical adenomatous hyperplasia of the lung. Implications for the pathogenesis of peripheral lung adenocarcinoma. Am J Clin Pathol 1999;111:610-22.
- 91. Koga T, Hashimoto S, Sugio K, et al. Lung adenocarcinoma with bronchioloalveolar carcinoma component is frequently associated with foci of high-grade atypical adenomatous hyperplasia. Am J Clin Pathol 2002;117:464-70.
- 92. Maeshima AM, Tochigi N, Yoshida A, Asamura H, Tsuta K, Tsuda H. Histological scoring for small lung adenocarcinomas 2 cm or less in diameter: a reliable prognostic indicator. J Thorac Oncol 2010;5:333-9.
- 93. Sawada E, Nambu A, Motosugi U, et al. Localized mucinous bronchioloalveolar carcinoma of the lung: thin-section computed tomography and fluorodeoxyglucose positron emission tomography findings. Jpn J Radiol 2010;28:251-8.
- 94. Oka S, Hanagiri T, Uramoto H, et al. Surgical resection for patients with mucinous bronchioloalveolar carcinoma. Asian J Surg 2010;33:89-93.
- 95. De Oliveira Duarte Achcar R, Nikiforova MN, Yousem SA. Micropapillary lung adenocarcinoma: EGFR, K-ras, and BRAF mutational profile. Am J Clin Pathol 2009;131:694-700.
- 96. Nakamura Y, Niki T, Goto A, et al. c-Met activation in lung adenocarcinoma tissues: an immunohistochemical analysis. Cancer Sci 2007;98:1006-13.

- 97. Kim YH, Ishii G, Goto K, et al. Dominant papillary subtype is a significant predictor of the response to gefitinib in adenocarcinoma of the lung. Clin Cancer Res 2004;10:7311-7.
- 98. Ding L, Getz G, Wheeler DA, et al. Somatic mutations affect key pathways in lung adenocarcinoma. Nature 2008;455:1069-75.
- 99. Shedden K, Taylor JM, Enkemann SA, et al. Gene expression-based survival prediction in lung adenocarcinoma: a multi-site, blinded validation study. Nat Med 2008;14:822-7.
- 100. Sholl LM, Yeap BY, Iafrate AJ, et al. Lung adenocarcinoma with EGFR amplification has distinct clinicopathologic and molecular features in never-smokers. Cancer Res 2009;69:8341-8.
- 101. Dacic S, Shuai Y, Yousem S, Ohori P, Nikiforova M. Clinicopathological predictors of EGFR/KRAS mutational status in primary lung adenocarcinomas. Mod Pathol 2010;23:159-68.
- 102. Girard N, Deshpande C, Lau C, et al. Comprehensive histologic assessment helps to differentiate multiple lung primary nonsmall cell carcinomas from metastases. Am J Surg Pathol 2009;33:1752-64.
- 103. Lee HY, Han J, Lee KS, et al. Lung adenocarcinoma as a solitary pulmonary nodule: Prognostic determinants of CT, PET, and histopathologic findings. Lung Cancer 2009;66:379-85.
- 104. Yokose T, Suzuki K, Nagai K, Nishiwaki Y, Sasaki S, Ochiai A. Favorable and unfavorable morphological prognostic factors in peripheral adenocarcinoma of the lung 3 cm or less in diameter. Lung Cancer 2000;29:179-88.
- 105. Lin DM, Ma Y, Zheng S, Liu XY, Zou SM, Wei WQ. Prognostic value of bronchioloalveolar carcinoma component in lung adenocarcinoma. Histol Histopathol 2006;21:627-32.
- 106. Okudela K, Woo T, Mitsui H, et al. Proposal of an improved histological sub-typing system for lung adenocarcinoma significant prognostic values for stage I disease. Int J Clin Exp Pathol 2010;3:348-66.
- 107. Silver SA, Askin FB. True papillary carcinoma of the lung: a distinct clinicopathologic entity. Am J Surg Pathol 1997;21:43-51.
- 108. Amin MB, Tamboli P, Merchant SH, et al. Micropapillary component in lung adenocarcinoma: a distinctive histologic feature with possible prognostic significance. Am J Surg Pathol 2002;26:358-64.
- 109. Miyoshi T, Satoh Y, Okumura S, et al. Early-stage lung adenocarcinomas with a micropapillary pattern, a distinct pathologic marker for a significantly poor prognosis. Am J Surg Pathol 2003;27:101-9.
- 110. Kamiya K, Hayashi Y, Douguchi J, et al. Histopathological features and prognostic significance of the micropapillary pattern in lung adenocarcinoma. Mod Pathol 2008;21:992-1001.
- 111. Kawakami T, Nabeshima K, Makimoto Y, et al. Micropapillary pattern and grade of stromal invasion in pT1 adenocarcinoma of the lung: usefulness as prognostic factors. Mod Pathol 2007;20:514-21.
- 112. Kuroda N, Hamaguchi N, Takeuchi E, Ohara M, Hirouchi T, Mizuno K. Lung adenocarcinoma with a micropapillary pattern: a clinicopathological study of 25 cases. APMIS 2006;114:381-5.
- 113. Kuroda N, Hamauzu T, Toi M, et al. Pulmonary adenocarcinoma with micropapillary component: an immunohistochemical study. Case report. APMIS 2005;113:550-4.
- 114. Maeda R, Isowa N, Onuma H, et al. Lung adenocarcinomas with micropapillary components. Gen Thorac Cardiovasc Surg 2009;57:534-9.
- 115. Makimoto Y, Nabeshima K, Iwasaki H, et al. Micropapillary pattern: a distinct pathological marker to subclassify tumours with a significantly poor prognosis within small peripheral lung adenocarcinoma (</=20 mm) with mixed bronchioloalveolar and invasive subtypes (Noguchi's type C tumours). Histopathology 2005;46:677-84.
- 116. Miyoshi T, Shirakusa T, Ishikawa Y, et al. Possible mechanism of metastasis in lung adenocarcinomas with a micropapillary pattern. Pathol Int 2005;55:419-24.

- 117. Roh MS, Lee JI, Choi PJ, Hong YS. Relationship between micropapillary component and micrometastasis in the regional lymph nodes of patients with stage I lung adenocarcinoma. Histopathology 2004;45:580-6.
- 118. Sanchez-Mora N, Presmanes MC, Monroy V, et al. Micropapillary lung adenocarcinoma: a distinctive histologic subtype with prognostic significance. Case series. Hum Pathol 2008;39:324-30.
- 119. Tsutsumida H, Nomoto M, Goto M, et al. A micropapillary pattern is predictive of a poor prognosis in lung adenocarcinoma, and reduced surfactant apoprotein A expression in the micropapillary pattern is an excellent indicator of a poor prognosis. Mod Pathol 2007;20:638-47.
- 120. Miyake H, Matsumoto A, Terada A, Yoshida S, Takaki H, Mori H. Mucin-producing tumor of the lung: CT findings. J Thorac Imaging 1995;10:96-8.
- 121. Copin MC, Buisine MP, Leteurtre E, et al. Mucinous bronchioloalveolar carcinomas display a specific pattern of mucin gene expression among primary lung adenocarcinomas. HumPathol 2001;32:274-81.
- 122. Shah RN, Badve S, Papreddy K, Schindler S, Laskin WB, Yeldandi AV. Expression of cytokeratin 20 in mucinous bronchioloalveolar carcinoma. Hum Pathol 2002;33:915-20.
- 123. Awaya H, Takeshima Y, Yamasaki M, Inai K. Expression of MUC1, MUC2, MUC5AC, and MUC6 in atypical adenomatous hyperplasia, bronchioloalveolar carcinoma, adenocarcinoma with mixed subtypes, and mucinous bronchioloalveolar carcinoma of the lung. Am J Clin Pathol 2004;121:644-53.
- 124. Sato K, Ueda Y, Shikata H, Katsuda S. Bronchioloalveolar carcinoma of mixed mucinous and nonmucinous type: immunohistochemical studies and mutation analysis of the p53 gene. Pathol Res Pract 2006;202:751-6.
- 125. Tsuta K, Ishii G, Nitadori J, et al. Comparison of the immunophenotypes of signet-ring cell carcinoma, solid adenocarcinoma with mucin production, and mucinous bronchioloalveolar carcinoma of the lung characterized by the presence of cytoplasmic mucin. Journal of Pathology 2006;209:78-87.
- 126. Lee HY, Lee KS, Han J, et al. Mucinous versus nonmucinous solitary pulmonary nodular bronchioloalveolar carcinoma: CT and FDG PET findings and pathologic comparisons. Lung Cancer 2009;65:170-5.
- 127. Wislez M, Antoine M, Baudrin L, et al. Non-mucinous and mucinous subtypes of adenocarcinoma with bronchioloalveolar carcinoma features differ by biomarker expression and in the response to gefitinib. Lung Cancer 2010;68:185-91.
- 128. Hata A, Katakami N, Fujita S, et al. Frequency of EGFR and KRAS mutations in Japanese patients with lung adenocarcinoma with features of the mucinous subtype of bronchioloalveolar carcinoma. J Thorac Oncol 2010;5:1197-200.
- 129. Casali C, Rossi G, Marchioni A, et al. A single institution-based retrospective study of surgically treated bronchioloalveolar adenocarcinoma of the lung: clinicopathologic analysis, molecular features, and possible pitfalls in routine practice. J Thorac Oncol 2010;5:830-6.
- 130. Sica GL, Yoshizawa AK, D., Gerald WL, Travis WD. Reassessment of the histologic spectrum of mucinous bronchioloalveolar carcinoma (mBAC). Modern Pathology 2008;21:351A.
- 131. Gaeta M, Blandino A, Scribano E, Ascenti G, Minutoli F, Pandolfo I. Mucinous cystadenocarcinoma of the lung: CT-pathologic correlation in three cases. J Comput Assist Tomogr 1999;23:641-3.
- 132. Deshpande CG, Yoshizawa A, Motoi N, et al. Clear cell change in lung adenocarcinoma: a cytologic change rather than a histologic variant. Mod Pathol 2009;22:352A.
- 133. Cohen PR, Yoshizawa A, Motoi N, et al. Signet ring cell features (SRCF) in lung adenocarcinoma: a cytologic feature or a histologic subtype? Mod Pathol 2010;23:404A.
- 134. Rodig SJ, Mino-Kenudson M, Dacic S, et al. Unique clinicopathologic features characterize ALK-rearranged lung adenocarcinoma in the western population. Clin Cancer Res 2009;15:5216-23.

- 135. Inamura K, Satoh Y, Okumura S, et al. Pulmonary adenocarcinomas with enteric differentiation: histologic and immunohistochemical characteristics compared with metastatic colorectal cancers and usual pulmonary adenocarcinomas. Am J Surg Pathol 2005;29:660-5.
- 136. Moran CA, Hochholzer L, Fishback N, Travis WD, Koss MN. Mucinous (so-called colloid) carcinomas of lung. Mod Pathol 1992;5:634-8.
- 137. Rossi G, Murer B, Cavazza A, et al. Primary mucinous (so-called colloid) carcinomas of the lung: a clinicopathologic and immunohistochemical study with special reference to CDX-2 homeobox gene and MUC2 expression. Am J Surg Pathol 2004;28:442-52.
- 138. Gao ZH, Urbanski SJ. The spectrum of pulmonary mucinous cystic neoplasia: a clinicopathologic and immunohistochemical study of ten cases and review of literature. Am J Clin Pathol 2005;124:62-70.
- 139. Nakatani Y, Kitamura H, Inayama Y, et al. Pulmonary adenocarcinomas of the fetal lung type: a clinicopathologic study indicating differences in histology, epidemiology, and natural history of low-grade and high-grade forms. Am J Surg Pathol 1998;22:399-411.
- 140. Nakatani Y, Masudo K, Miyagi Y, et al. Aberrant nuclear localization and gene mutation of betacatenin in low-grade adenocarcinoma of fetal lung type: up-regulation of the Wnt signaling pathway may be a common denominator for the development of tumors that form morules. Mod Pathol 2002;15:617-24.
- 141. Sekine S, Shibata T, Matsuno Y, et al. Beta-catenin mutations in pulmonary blastomas: association with morule formation. J Pathol 2003;200:214-21.
- 142. Li HC, Schmidt L, Greenson JK, Chang AC, Myers JL. Primary pulmonary adenocarcinoma with intestinal differentiation mimicking metastatic colorectal carcinoma: case report and review of literature. Am J Clin Pathol 2009;131:129-33.
- 143. Hatanaka K, Tsuta K, Watanabe K, Sugino K, Uekusa T. Primary pulmonary adenocarcinoma with enteric differentiation resembling metastatic colorectal carcinoma: A report of the second case negative for cytokeratin 7. Pathol Res Pract 2010.
- 144. Yousem SA. Pulmonary intestinal-type adenocarcinoma does not show enteric differentiation by immunohistochemical study. Mod Pathol 2005;18:816-21.
- 145. Rossi G, Pelosi G, Graziano P, Barbareschi M, Papotti M. A reevaluation of the clinical significance of histological subtyping of non--small-cell lung carcinoma: diagnostic algorithms in the era of personalized treatments. Int J Surg Pathol 2009;17:206-18.
- 146. Rossi G, Papotti M, Barbareschi M, Graziano P, Pelosi G. Morphology and a limited number of immunohistochemical markers may efficiently subtype non-small-cell lung cancer. J Clin Oncol 2009;27:e141-2; author reply e3-4.
- 147. Suh J, Rekhtman N, Ladanyi M, Riely GJ, Travis WD. Testing of New IASLC/ATS/ERS Criteria for Diagnosis of Lung Adenocarcinoma (AD) in Small Biopsies: Minimize Immunohistochemistry (IHC) to Maximize Tissue for Molecular Studies. Mod Pathol 2011;24:In press.
- 148. Hanna N, Shepherd FA, Fossella FV, et al. Randomized phase III trial of pemetrexed versus docetaxel in patients with non-small-cell lung cancer previously treated with chemotherapy. J Clin Oncol 2004;22:1589-97.
- 149. Yatabe Y, Mitsudomi T, Takahashi T. TTF-1 expression in pulmonary adenocarcinomas. Am J Surg Pathol 2002;26:767-73.
- 150. Lau SK, Luthringer DJ, Eisen RN. Thyroid transcription factor-1: a review. Appl Immunohistochem Mol Morphol 2002;10:97-102.
- 151. Camilo R, Capelozzi VL, Siqueira SA, Del Carlo Bernardi F. Expression of p63, keratin 5/6, keratin 7, and surfactant-A in non-small cell lung carcinomas. Hum Pathol 2006;37:542-6.

- 152. Wu M, Wang B, Gil J, et al. p63 and TTF-1 immunostaining. A useful marker panel for distinguishing small cell carcinoma of lung from poorly differentiated squamous cell carcinoma of lung. Am J Clin Pathol 2003;119:696-702.
- 153. Chu PG, Weiss LM. Expression of cytokeratin 5/6 in epithelial neoplasms: an immunohistochemical study of 509 cases. Mod Pathol 2002;15:6-10.
- 154. Ordonez NG. Value of thyroid transcription factor-1, E-cadherin, BG8, WT1, and CD44S immunostaining in distinguishing epithelial pleural mesothelioma from pulmonary and nonpulmonary adenocarcinoma. Am J Surg Pathol 2000;24:598-606.
- 155. Kaufmann O, Dietel M. Thyroid transcription factor-1 is the superior immunohistochemical marker for pulmonary adenocarcinomas and large cell carcinomas compared to surfactant proteins A and B. Histopathology 2000;36:8-16.
- 156. Kargi A, Gurel D, Tuna B. The diagnostic value of TTF-1, CK 5/6, and p63 immunostaining in classification of lung carcinomas. Appl Immunohistochem Mol Morphol 2007;15:415-20.
- 157. Khayyata S, Yun S, Pasha T, et al. Value of P63 and CK5/6 in distinguishing squamous cell carcinoma from adenocarcinoma in lung fine-needle aspiration specimens. Diagn Cytopathol 2009;37:178-83.
- 158. Chu P, Wu E, Weiss LM. Cytokeratin 7 and cytokeratin 20 expression in epithelial neoplasms: a survey of 435 cases. Mod Pathol 2000;13:962-72.
- 159. Rivera MP, Mehta AC. Initial diagnosis of lung cancer: ACCP evidence-based clinical practice guidelines (2nd edition). Chest 2007;132:131S-48S.
- 160. Rekhtman N, Brandt SM, Sigel CS, et al. Suitability of Thoracic Cytology for New Therapeutic Paradigms in Non-Small Cell Lung Carcinoma: High Accuracy of Tumor Subtyping and Feasibility of EGFR and KRAS Molecular Testing. Journal of Thoracic Oncology 2011;6.
- 161. Sigel CS, Friedlander MA, Zakowski MF, Moreira AL, Rekhtman N. Subtyping of Non-Small Cell Lung Carcinoma (NSCLC): Comparison of Cytology and Small Biopsy Specimens. Mod Pathol 2010;23:414A.
- 162. Zhang X, Zhao Y, Wang M, Yap WS, Chang AY. Detection and comparison of epidermal growth factor receptor mutations in cells and fluid of malignant pleural effusion in non-small cell lung cancer. Lung Cancer 2008;60:175-82.
- 163. Zakowski MF, Hussain S, Pao W, et al. Morphologic features of adenocarcinoma of the lung predictive of response to the epidermal growth factor receptor kinase inhibitors erlotinib and gefitinib. Arch Pathol Lab Med 2009;133:470-7.
- 164. Wu SG, Gow CH, Yu CJ, et al. Frequent EGFR mutations in malignant pleural effusion of lung adenocarcinoma. Eur Respir J 2008;32:924-30.
- 165. Au NH, Gown AM, Cheang M, et al. P63 expression in lung carcinoma: a tissue microarray study of 408 cases. Appl Immunohistochem Mol Morphol 2004;12:240-7.
- 166. Ang DC, Ghaffar H, Zakowski MF, Teruya-Feldstein J, Moreira AL, Rekhtman N. Expression of Squamous Markers in Lung Adenocarcinoma (AD): Clinicopathologic and Molecular Correlates, and Implications for Differentiation from Squamous Cell Carcinoma (SqCC). Modern Pathology 2010;23:397A.
- 167. Ionescu DN, Treaba D, Gilks CB, et al. Nonsmall cell lung carcinoma with neuroendocrine differentiation--an entity of no clinical or prognostic significance. Am J Surg Pathol 2007;31:26-32.
- 168. Sterlacci W, Fiegl M, Hilbe W, Auberger J, Mikuz G, Tzankov A. Clinical relevance of neuroendocrine differentiation in non-small cell lung cancer assessed by immunohistochemistry: a retrospective study on 405 surgically resected cases. Virchows Arch 2009;455:125-32.
- 169. Chung CK, Zaino R, Stryker JA, O'Neill M, Jr., DeMuth WE, Jr. Carcinoma of the lung: evaluation of histological grade and factors influencing prognosis. Ann Thorac Surg 1982;33:599-604.

- 170. Kobayashi N, Toyooka S, Soh J, et al. Risk factors for recurrence and unfavorable prognosis in patients with stage I non-small cell lung cancer and a tumor diameter of 20 mm or less. J Thorac Oncol 2007;2:808-12.
- 171. Nakazato Y, Minami Y, Kobayashi H, et al. Nuclear grading of primary pulmonary adenocarcinomas correlation between nuclear size and prognosis. J Thorac Oncol 2009;4:S495.
- 172. Petersen I, Kotb WF, Friedrich KH, Schluns K, Bocking A, Dietel M. Core classification of lung cancer: correlating nuclear size and mitoses with ploidy and clinicopathological parameters. Lung Cancer 2009;65:312-8.
- 173. Aida S, Shimazaki H, Sato K, et al. Prognostic analysis of pulmonary adenocarcinoma subclassification with special consideration of papillary and bronchioloalveolar types. Histopathology 2004;45:468-76.
- 174. Gleason DF. Histologic grading of prostate cancer: a perspective. Hum Pathol 1992;23:273-9.
- 175. Kadota K, Suzuki K, Rusch VW, Moreira AL, Adusumilli PS, Travis WD. Nuclear Grading System Predicts Recurrence in Stage I Lung Adenocarcinoma Patients. Modern Pathology 2011;24.
- 176. Li AR, Chitale D, Riely GJ, et al. EGFR mutations in lung adenocarcinomas: clinical testing experience and relationship to EGFR gene copy number and immunohistochemical expression. J Mol Diagn 2008;10:242-8.
- 177. Lim EH, Zhang SL, Li JL, et al. Using whole genome amplification (WGA) of low-volume biopsies to assess the prognostic role of EGFR, KRAS, p53, and CMET mutations in advanced-stage non-small cell lung cancer (NSCLC). J Thorac Oncol 2009;4:12-21.
- 178. Savic S, Tapia C, Grilli B, et al. Comprehensive epidermal growth factor receptor gene analysis from cytological specimens of non-small-cell lung cancers. Br J Cancer 2008;98:154-60.
- 179. Miller VA, Riely GJ, Zakowski MF, et al. Molecular characteristics of bronchioloalveolar carcinoma and adenocarcinoma, bronchioloalveolar carcinoma subtype, predict response to erlotinib. J Clin Oncol 2008;26:1472-8.
- 180. Kimura H, Fujiwara Y, Sone T, et al. EGFR mutation status in tumour-derived DNA from pleural effusion fluid is a practical basis for predicting the response to gefitinib. Br J Cancer 2006;95:1390-5.
- 181. Borczuk AC, Shah L, Pearson GD, et al. Molecular signatures in biopsy specimens of lung cancer. Am J Respir Crit Care Med 2004;170:167-74.
- 182. Zudaire I, Lozano MD, Vazquez MF, et al. Molecular characterization of small peripheral lung tumors based on the analysis of fine needle aspirates. Histol Histopathol 2008;23:33-40.
- 183. Gordon GJ, Richards WG, Sugarbaker DJ, Jaklitsch MT, Bueno R. A prognostic test for adenocarcinoma of the lung from gene expression profiling data. Cancer Epidemiol Biomarkers Prev 2003;12:905-10.
- 184. Solomon SB, Zakowski MF, Pao W, et al. Core Needle Lung Biopsy Specimens: Adequacy for EGFR and KRAS Mutational Analysis. AJR Am J Roentgenol 2010;194:266-9.
- 185. Asano H, Toyooka S, Tokumo M, et al. Detection of EGFR gene mutation in lung cancer by mutant-enriched polymerase chain reaction assay. Clin Cancer Res 2006;12:43-8.
- 186. Otani H, Toyooka S, Soh J, et al. Detection of EGFR gene mutations using the wash fluid of CT-guided biopsy needle in NSCLC patients. J Thorac Oncol 2008;3:472-6.
- 187. Bepler G, Kusmartseva I, Sharma S, et al. RRM1 modulated in vitro and in vivo efficacy of gemcitabine and platinum in non-small-cell lung cancer. J Clin Oncol 2006;24:4731-7.
- 188. Olaussen KA, Dunant A, Fouret P, et al. DNA repair by ERCC1 in non-small-cell lung cancer and cisplatin-based adjuvant chemotherapy. N Engl J Med 2006;355:983-91.
- 189. Chang MH, Ahn JS, Lee J, et al. The efficacy of pemetrexed as a third- or fourth-line therapy and the significance of thymidylate synthase expression in patients with advanced non-small cell lung cancer. Lung Cancer 2010;69:323-9.

- 190. Monica V, Scagliotti GV, Ceppi P, et al. Differential Thymidylate Synthase Expression in Different Variants of Large-Cell Carcinoma of the Lung. Clin Cancer Res 2009;15:7547-52.
- 191. Kang CH, Jang BG, Kim DW, et al. The prognostic significance of ERCC1, BRCA1, XRCC1, and betalll-tubulin expression in patients with non-small cell lung cancer treated by platinum- and taxane-based neoadjuvant chemotherapy and surgical resection. Lung Cancer 2010;68:478-83.
- 192. Rosell R, Perez-Roca L, Sanchez JJ, et al. Customized treatment in non-small-cell lung cancer based on EGFR mutations and BRCA1 mRNA expression. PLoS ONE 2009;4:e5133.
- 193. Savci-Heijink CD, Kosari F, Aubry MC, et al. The role of desmoglein-3 in the diagnosis of squamous cell carcinoma of the lung. Am J Pathol 2009;174:1629-37.
- 194. Monica V, Ceppi P, Righi L, et al. Desmocollin-3: a new marker of squamous differentiation in undifferentiated large-cell carcinoma of the lung. Mod Pathol 2009;22:709-17.
- 195. Bishop JA, Sharma R, Illei PB. Napsin A and thyroid transcription factor-1 expression in carcinomas of the lung, breast, pancreas, colon, kidney, thyroid, and malignant mesothelioma. Hum Pathol 2010;41:20-5.
- 196. Paez JG, Janne PA, Lee JC, et al. EGFR mutations in lung cancer: correlation with clinical response to gefitinib therapy. Science 2004;304:1497-500.
- 197. Lynch TJ, Bell DW, Sordella R, et al. Activating mutations in the epidermal growth factor receptor underlying responsiveness of non-small-cell lung cancer to gefitinib. N Engl J Med 2004;350:2129-39.
- 198. Pao W, Miller V, Zakowski M, et al. EGF receptor gene mutations are common in lung cancers from "never smokers" and are associated with sensitivity of tumors to gefitinib and erlotinib. Proc Natl Acad Sci U S A 2004;101:13306-11.
- 199. Azzoli CG, Baker S, Jr., Temin S, et al. American Society of Clinical Oncology Clinical Practice Guideline Update on Chemotherapy for Stage IV Non-Small-Cell Lung Cancer. J Clin Oncol 2009.
- 200. Pao W, Kris MG, Iafrate AJ, et al. Integration of molecular profiling into the lung cancer clinic. Clin Cancer Res 2009;15:5317-22.
- 201. Shaw AT, Yeap BY, Mino-Kenudson M, et al. Clinical features and outcome of patients with non-small-cell lung cancer who harbor EML4-ALK. J Clin Oncol 2009;27:4247-53.
- 202. Detterbeck FC, Jantz MA, Wallace M, Vansteenkiste J, Silvestri GA. Invasive mediastinal staging of lung cancer: ACCP evidence-based clinical practice guidelines (2nd edition). Chest 2007;132:202S-20S.
- 203. Schrump DS, Giaccone G, Kelsey CR, Marks LR. Non-small cell lung cancer. In: DeVita VT, Lawrence TS, Rosenberg SA, eds. Cancer, Principles and Practice of Oncology. 7th ed. Philadelphia: Wolters Kluwer; Lippincott, Williams & Wilkins; 2008:887-95.
- 204. Sculier JP, Chansky K, Crowley JJ, Van Meerbeeck J, Goldstraw P. The impact of additional prognostic factors on survival and their relationship with the anatomical extent of disease expressed by the 6th Edition of the TNM Classification of Malignant Tumors and the proposals for the 7th Edition. J Thorac Oncol 2008;3:457-66.
- 205. Chansky K, Sculier JP, Crowley JJ, Giroux D, Van Meerbeeck J, Goldstraw P. The International Association for the Study of Lung Cancer Staging Project: prognostic factors and pathologic TNM stage in surgically managed non-small cell lung cancer. J Thorac Oncol 2009;4:792-801.
- 206. Janjigian YY, McDonnell K, Kris MG, et al. Pack years of cigarette smoking as a predictor of survival in 2,013 patients with stage IIIb/IV non-small cell lung cancer (NSCLC). JClinOncol 2008;26.
- 207. Miller VA, Kris MG, Shah N, et al. Bronchioloalveolar pathologic subtype and smoking history predict sensitivity to gefitinib in advanced non-small-cell lung cancer. J Clin Oncol 2004;22:1103-9.
- 208. West HL, Franklin WA, McCoy J, et al. Gefitinib therapy in advanced bronchioloalveolar carcinoma: Southwest Oncology Group Study S0126. J Clin Oncol 2006;24:1807-13.
- 209. Sequist LV, Bell DW, Lynch TJ, Haber DA. Molecular predictors of response to epidermal growth factor receptor antagonists in non-small-cell lung cancer. J Clin Oncol 2007;25:587-95.

- 210. Sutani A, Nagai Y, Udagawa K, et al. Gefitinib for non-small-cell lung cancer patients with epidermal growth factor receptor gene mutations screened by peptide nucleic acid-locked nucleic acid PCR clamp. Br J Cancer 2006;95:1483-9.
- 211. Inoue A, Suzuki T, Fukuhara T, et al. Prospective phase II study of gefitinib for chemotherapynaive patients with advanced non-small-cell lung cancer with epidermal growth factor receptor gene mutations. J Clin Oncol 2006;24:3340-6.
- 212. Inoue A, Kobayashi K, Usui K, et al. First-line gefitinib for patients with advanced non-small-cell lung cancer harboring epidermal growth factor receptor mutations without indication for chemotherapy. J Clin Oncol 2009;27:1394-400.
- 213. Tamura K, Okamoto I, Kashii T, et al. Multicentre prospective phase II trial of gefitinib for advanced non-small cell lung cancer with epidermal growth factor receptor mutations: results of the West Japan Thoracic Oncology Group trial (WJTOG0403). Br J Cancer 2008;98:907-14.
- 214. Yoshida K, Yatabe Y, Park JY, et al. Prospective validation for prediction of gefitinib sensitivity by epidermal growth factor receptor gene mutation in patients with non-small cell lung cancer. J Thorac Oncol 2007;2:22-8.
- 215. Douillard JY, Shepherd FA, Hirsh V, et al. Molecular predictors of outcome with gefitinib and docetaxel in previously treated non-small-cell lung cancer: data from the randomized phase III INTEREST trial. J Clin Oncol 2010;28:744-52.
- 216. Hirsch FR, Varella-Garcia M, Bunn PA, Jr., et al. Molecular predictors of outcome with gefitinib in a phase III placebo-controlled study in advanced non-small-cell lung cancer. J Clin Oncol 2006;24:5034-42.
- 217. Zhu CQ, da Cunha Santos G, Ding K, et al. Role of KRAS and EGFR As Biomarkers of Response to Erlotinib in National Cancer Institute of Canada Clinical Trials Group Study BR.21. J Clin Oncol 2008;26:4268-75.
- 218. Sholl LM, Xiao Y, Joshi V, et al. EGFR mutation is a better predictor of response to tyrosine kinase inhibitors in non-small cell lung carcinoma than FISH, CISH, and immunohistochemistry. Am J Clin Pathol 2010;133:922-34.
- 219. Kawahara A, Yamamoto C, Nakashima K, et al. Molecular diagnosis of activating EGFR mutations in non-small cell lung cancer using mutation specific antibodies for immunohistochemical analysis. Clin Cancer Res 2010;16:3163-70.
- 220. Brevet M, Arcila M, Ladanyi M. Assessment of EGFR Mutation Status in Lung Adenocarcinoma by Immunohistochemistry Using Antibodies Specific to the Two Major Forms of Mutant EGFR. J Mol Diagn 2010;12:169-76.
- 221. Yu J, Kane S, Wu J, et al. Mutation-specific antibodies for the detection of EGFR mutations in non-small-cell lung cancer. Clin Cancer Res 2009;15:3023-8.
- 222. Fukuoka M, Wu Y, Thongprasert S, et al. Biomarker analyses from a phase III, randomized, open-label, first-line study of gefitinib (G) versus carboblatin/paclitaxel (C/P) in clinically selected patients (pts) with advanced non-small-cell lung cancer (NSCLC) in Asia (IPASS). J Clin Oncol 2009;27:521S.
- 223. Kubota K, Niho S, Enatsu S, et al. Efficacy differences of pemetrexed by histology in pretreated patients with stage IIIB/IV non-small cell lung cancer: review of results from an open-label randomized phase II study. J Thorac Oncol 2009;4:1530-6.
- 224. Zinner RG, Novello S, Peng G, Herbst R, Obasaju C, Scagliotti G. Comparison of patient outcomes according to histology among pemetrexed-treated patients with stage IIIB/IV non-small-cell lung cancer in two phase II trials. Clin Lung Cancer 2010;11:126-31.
- 225. Gronberg BH, Bremnes RM, Flotten O, et al. Phase III study by the Norwegian lung cancer study group: pemetrexed plus carboplatin compared with gemcitabine plus carboplatin as first-line chemotherapy in advanced non-small-cell lung cancer. J Clin Oncol 2009;27:3217-24.

- 226. Sandler A, Gray R, Perry MC, et al. Paclitaxel-carboplatin alone or with bevacizumab for non-small-cell lung cancer. N Engl J Med 2006;355:2542-50.
- 227. Soda M, Choi YL, Enomoto M, et al. Identification of the transforming EML4-ALK fusion gene in non-small-cell lung cancer. Nature 2007;448:561-6.
- 228. Wong DW, Leung EL, So KK, et al. The EML4-ALK fusion gene is involved in various histologic types of lung cancers from nonsmokers with wild-type EGFR and KRAS. Cancer 2009;115:1723-33.
- 229. Kwak EL, Bang YJ, Camidge DR, et al. Anaplastic lymphoma kinase inhibition in non-small-cell lung cancer. N Engl J Med 2010;363:1693-703.
- 230. Choi YL, Soda M, Yamashita Y, et al. EML4-ALK mutations in lung cancer that confer resistance to ALK inhibitors. N Engl J Med 2010;363:1734-9.
- 231. Mao C, Qiu LX, Liao RY, et al. KRAS mutations and resistance to EGFR-TKIs treatment in patients with non-small cell lung cancer: a meta-analysis of 22 studies. Lung Cancer 2010;69:272-8.
- 232. Linardou H, Dahabreh IJ, Kanaloupiti D, et al. Assessment of somatic k-RAS mutations as a mechanism associated with resistance to EGFR-targeted agents: a systematic review and meta-analysis of studies in advanced non-small-cell lung cancer and metastatic colorectal cancer. Lancet Oncol 2008;9:962-72.
- 233. Goldstraw P. IASLC Staging Manual in Thoracic Oncology. Orange Park, FL: International Association for the Study of Lung Cancer; Editorial Rx Press; 2009.
- 234. Goldstraw P, Crowley J, Chansky K, et al. The IASLC Lung Cancer Staging Project: proposals for the revision of the TNM stage groupings in the forthcoming (seventh) edition of the TNM Classification of malignant tumours. JThoracOncol 2007;2:706-14.
- 235. Pignon JP, Tribodet H, Scagliotti GV, et al. Lung adjuvant cisplatin evaluation: a pooled analysis by the LACE Collaborative Group. J Clin Oncol 2008;26:3552-9.
- 236. Pao W, Wang TY, Riely GJ, et al. KRAS mutations and primary resistance of lung adenocarcinomas to gefitinib or erlotinib. PLoS Med 2005;2:e17.
- 237. Kim CF, Jackson EL, Woolfenden AE, et al. Identification of bronchioalveolar stem cells in normal lung and lung cancer. Cell 2005;121:823-35.
- 238. Weir BA, Woo MS, Getz G, et al. Characterizing the cancer genome in lung adenocarcinoma. Nature 2007;450:893-8.
- 239. Tanaka H, Yanagisawa K, Shinjo K, et al. Lineage-specific dependency of lung adenocarcinomas on the lung development regulator TTF-1. Cancer Res 2007;67:6007-11.
- 240. Colby TV, Leslie KO, Yousem SA. Lungs. In: Mills SE, ed. Histology for Pathologists. Philadelphia: Lippincott Williams & Wilkins; 2007.
- 241. Wang BY, Gil J, Kaufman D, Gan L, Kohtz DS, Burstein DE. P63 in pulmonary epithelium, pulmonary squamous neoplasms, and other pulmonary tumors. Hum Pathol 2002;33:921-6.
- 242. Takeuchi T, Tomida S, Yatabe Y, et al. Expression profile-defined classification of lung adenocarcinoma shows close relationship with underlying major genetic changes and clinicopathologic behaviors. J Clin Oncol 2006;24:1679-88.
- 243. Colby TV, Wistuba, II, Gazdar A. Precursors to pulmonary neoplasia. Adv Anat Pathol 1998;5:205-15.
- 244. Westra WH. Early glandular neoplasia of the lung. Respir Res 2000;1:163-9.
- Tang X, Varella-Garcia M, Xavier AC, et al. Epidermal growth factor receptor abnormalities in the pathogenesis and progression of lung adenocarcinomas. Cancer Prev Res (Phila Pa) 2008;1:192-200.
- Tang X, Shigematsu H, Bekele BN, et al. EGFR tyrosine kinase domain mutations are detected in histologically normal respiratory epithelium in lung cancer patients. Cancer Res 2005;65:7568-72.
- Soh J, Toyooka S, Ichihara S, et al. Sequential molecular changes during multistage pathogenesis of small peripheral adenocarcinomas of the lung. J Thorac Oncol 2008;3:340-7.

- 248. Yatabe Y, Takahashi T, Mitsudomi T. Epidermal growth factor receptor gene amplification is acquired in association with tumor progression of EGFR-mutated lung cancer. Cancer Res 2008;68:2106-11.
- 249. Tang ZQ, Han LY, Lin HH, et al. Derivation of stable microarray cancer-differentiating signatures using consensus scoring of multiple random sampling and gene-ranking consistency evaluation. Cancer Res 2007;67:9996-10003.
- 250. Koga T, Hashimoto S, Sugio K, et al. Clinicopathological and molecular evidence indicating the independence of bronchioloalveolar components from other subtypes of human peripheral lung adenocarcinoma. Clin Cancer Res 2001;7:1730-8.
- 251. Marchetti A, Pellegrini S, Bertacca G, et al. FHIT and p53 gene abnormalities in bronchioloalveolar carcinomas. Correlations with clinicopathological data and K-ras mutations. J Pathol 1998;184:240-6.
- 252. Yoshida Y, Kokubu A, Suzuki K, et al. Molecular markers and changes of computed tomography appearance in lung adenocarcinoma with ground-glass opacity. Jpn J Clin Oncol 2007;37:907-12.
- 253. Terasaki H, Niki T, Matsuno Y, et al. Lung adenocarcinoma with mixed bronchioloalveolar and invasive components: clinicopathological features, subclassification by extent of invasive foci, and immunohistochemical characterization. Am J Surg Pathol 2003;27:937-51.
- 254. Huang CL, Taki T, Adachi M, et al. Mutations of p53 and K-ras genes as prognostic factors for non-small cell lung cancer. Int J Oncol 1998;12:553-63.
- 255. Shigematsu H, Lin L, Takahashi T, et al. Clinical and biological features associated with epidermal growth factor receptor gene mutations in lung cancers. J Natl Cancer Inst 2005;97:339-46.
- 256. Finberg KE, Sequist LV, Joshi VA, et al. Mucinous differentiation correlates with absence of EGFR mutation and presence of KRAS mutation in lung adenocarcinomas with bronchioloalveolar features. J Mol Diagn 2007;9:320-6.
- 257. Marchetti A, Martella C, Felicioni L, et al. EGFR mutations in non-small-cell lung cancer: analysis of a large series of cases and development of a rapid and sensitive method for diagnostic screening with potential implications on pharmacologic treatment. J Clin Oncol 2005;23:857-65.
- 258. Ang DC, Zakowski MF, Ladanyi M, Moreira AL, Rekhtman N. Characteristic morphology and immunoprofile of lung adenocarcinoma with KRAS mutations: propensity for solid growth pattern and correlation with TTF-1 expression. Mod Pathol 2010;23 Suppl:396A.
- 259. Yousem SA, Nikiforova M, Nikiforov Y. The histopathology of BRAF-V600E-mutated lung adenocarcinoma. Am J Surg Pathol 2008;32:1317-21.
- 260. Sasaki H, Kawano O, Endo K, et al. Uncommon V599E BRAF mutations in Japanese patients with lung cancer. J Surg Res 2006;133:203-6.
- 261. Naoki K, Chen TH, Richards WG, Sugarbaker DJ, Meyerson M. Missense mutations of the BRAF gene in human lung adenocarcinoma. Cancer Res 2002;62:7001-3.
- 262. Sakuma Y, Matsukuma S, Yoshihara M, et al. Distinctive evaluation of nonmucinous and mucinous subtypes of bronchioloalveolar carcinomas in EGFR and K-ras gene-mutation analyses for Japanese lung adenocarcinomas: confirmation of the correlations with histologic subtypes and gene mutations. Am J Clin Pathol 2007;128:100-8.
- 263. Marchetti A, Buttitta F, Pellegrini S, et al. Bronchioloalveolar lung carcinomas: K-ras mutations are constant events in the mucinous subtype. J Pathol 1996;179:254-9.
- 264. Maeshima A, Sakamoto M, Hirohashi S. Mixed mucinous-type and non-mucinous-type adenocarcinoma of the lung: immunohistochemical examination and K- ras gene mutation. Virchows Arch 2002;440:598-603.

- 265. Tam IY, Chung LP, Suen WS, et al. Distinct epidermal growth factor receptor and KRAS mutation patterns in non-small cell lung cancer patients with different tobacco exposure and clinicopathologic features. Clin Cancer Res 2006;12:1647-53.
- 266. Saad RS, Cho P, Silverman JF, Liu Y. Usefulness of Cdx2 in separating mucinous bronchioloalveolar adenocarcinoma of the lung from metastatic mucinous colorectal adenocarcinoma. Am J Clin Pathol 2004;122:421-7.
- 267. Tang Z, Du R, Jiang S, et al. Dual MET-EGFR combinatorial inhibition against T790M-EGFR-mediated erlotinib-resistant lung cancer. Br J Cancer 2008;99:911-22.
- 268. Cappuzzo F, Janne PA, Skokan M, et al. MET increased gene copy number and primary resistance to gefitinib therapy in non-small-cell lung cancer patients. Ann Oncol 2009;20:298-304.
- 269. Engelman JA, Zejnullahu K, Mitsudomi T, et al. MET amplification leads to gefitinib resistance in lung cancer by activating ERBB3 signaling. Science 2007;316:1039-43.
- 270. Pao W, Miller VA, Politi KA, et al. Acquired resistance of lung adenocarcinomas to gefitinib or erlotinib is associated with a second mutation in the EGFR kinase domain. PLoS Med 2005;2:e73.
- 271. Sequist LV, Martins RG, Spigel D, et al. First-line gefitinib in patients with advanced non-small-cell lung cancer harboring somatic EGFR mutations. J Clin Oncol 2008;26:2442-9.
- 272. Nguyen KS, Kobayashi S, Costa DB. Acquired resistance to epidermal growth factor receptor tyrosine kinase inhibitors in non-small-cell lung cancers dependent on the epidermal growth factor receptor pathway. Clin Lung Cancer 2009;10:281-9.
- 273. Takahashi T, Sonobe M, Kobayashi M, et al. Clinicopathologic features of non-small-cell lung cancer with EML4-ALK fusion gene. Ann Surg Oncol 2010;17:889-97.
- 274. Inamura K, Takeuchi K, Togashi Y, et al. EML4-ALK lung cancers are characterized by rare other mutations, a TTF-1 cell lineage, an acinar histology, and young onset. Mod Pathol 2009;22:508-15.
- 275. Takeuchi K, Choi YL, Togashi Y, et al. KIF5B-ALK, a novel fusion oncokinase identified by an immunohistochemistry-based diagnostic system for ALK-positive lung cancer. Clin Cancer Res 2009;15:3143-9.
- 276. Yoshida A, Tsuta K, Watanabe SI, et al. Frequent ALK rearrangement and TTF-1/p63 co-expression in lung adenocarcinoma with signet-ring cell component. Lung Cancer 2010.
- 277. Jokoji R, Yamasaki T, Minami S, et al. Combination of morphological feature analysis and immunohistochemistry is useful for screening of EML4-ALK-positive lung adenocarcinoma. J Clin Pathol 2010:E pub ahead of print.
- 278. Inamura K, Takeuchi K, Togashi Y, et al. EML4-ALK fusion is linked to histological characteristics in a subset of lung cancers. J Thorac Oncol 2008;3:13-7.
- 279. Mino-Kenudson M, Chirieac LR, Law K, et al. A novel, highly sensitive antibody allows for the routine detection of ALK-rearranged lung adenocarcinomas by standard immunohistochemistry. Clin Cancer Res 2010;16:1561-71.
- 280. Sakairi Y, Nakajima T, Yasufuku K, et al. EML4-ALK Fusion Gene Assessment Using Metastatic Lymph Node Samples Obtained by Endobronchial Ultrasound-Guided Transbronchial Needle Aspiration. Clin Cancer Res 2010;16:4938-45.
- 281. Boland JM, Erdogan S, Vasmatzis G, et al. Anaplastic lymphoma kinase immunoreactivity correlates with ALK gene rearrangement and transcriptional up-regulation in non-small cell lung carcinomas. Hum Pathol 2009;40:1152-8.
- 282. Beer DG, Kardia SL, Huang CC, et al. Gene-expression profiles predict survival of patients with lung adenocarcinoma. Nat Med 2002;8:816-24.
- 283. Borczuk AC, Kim HK, Yegen HA, Friedman RA, Powell CA. Lung adenocarcinoma global profiling identifies type II transforming growth factor-(beta) receptor as a repressor of invasiveness. Am J Respir Crit Care Med 2005;172:729-37.

- 284. Shibata T, Hanada S, Kokubu A, et al. Gene expression profiling of epidermal growth factor receptor/KRAS pathway activation in lung adenocarcinoma. Cancer Sci 2007;98:985-91.
- 285. Bryant CM, Albertus DL, Kim S, et al. Clinically relevant characterization of lung adenocarcinoma subtypes based on cellular pathways: an international validation study. PLoS ONE 2010;5:e11712.
- 286. Berrar D, Sturgeon B, Bradbury I, Downes CS, Dubitzky W. Survival trees for analyzing clinical outcome in lung adenocarcinomas based on gene expression profiles: identification of neogenin and diacylglycerol kinase alpha expression as critical factors. J Comput Biol 2005;12:534-44.
- 287. Bianchi F, Nuciforo P, Vecchi M, et al. Survival prediction of stage I lung adenocarcinomas by expression of 10 genes. J Clin Invest 2007;117:3436-44.
- 288. Endoh H, Tomida S, Yatabe Y, et al. Prognostic model of pulmonary adenocarcinoma by expression profiling of eight genes as determined by quantitative real-time reverse transcriptase polymerase chain reaction. J Clin Oncol 2004;22:811-9.
- 289. Guo L, Ma Y, Ward R, Castranova V, Shi X, Qian Y. Constructing molecular classifiers for the accurate prognosis of lung adenocarcinoma. Clin Cancer Res 2006;12:3344-54.
- 290. Hayes DN, Monti S, Parmigiani G, et al. Gene expression profiling reveals reproducible human lung adenocarcinoma subtypes in multiple independent patient cohorts. J Clin Oncol 2006;24:5079-90.
- 291. Inamura K, Shimoji T, Ninomiya H, et al. A metastatic signature in entire lung adenocarcinomas irrespective of morphological heterogeneity. Hum Pathol 2007;38:702-9.
- 292. Larsen JE, Pavey SJ, Passmore LH, Bowman RV, Hayward NK, Fong KM. Gene expression signature predicts recurrence in lung adenocarcinoma. Clin Cancer Res 2007;13:2946-54.
- 293. Liu H, Kho AT, Kohane IS, Sun Y. Predicting survival within the lung cancer histopathological hierarchy using a multi-scale genomic model of development. PLoS Med 2006;3:e232.
- 294. Sun Z, Wigle DA, Yang P. Non-overlapping and non-cell-type-specific gene expression signatures predict lung cancer survival. J Clin Oncol 2008;26:877-83.
- 295. Xi L, Lyons-Weiler J, Coello MC, et al. Prediction of lymph node metastasis by analysis of gene expression profiles in primary lung adenocarcinomas. Clin Cancer Res 2005;11:4128-35.
- 296. Potti A, Mukherjee S, Petersen R, et al. A genomic strategy to refine prognosis in early-stage non-small-cell lung cancer. N Engl J Med 2006;355:570-80.
- 297. Chen HY, Yu SL, Chen CH, et al. A five-gene signature and clinical outcome in non-small-cell lung cancer. N Engl J Med 2007;356:11-20.
- 298. Chitale D, Gong Y, Taylor BS, et al. An integrated genomic analysis of lung cancer reveals loss of DUSP4 in EGFR-mutant tumors. Oncogene 2009;28:2773-83.
- 299. Tonon G, Brennan C, Protopopov A, et al. Common and contrasting genomic profiles among the major human lung cancer subtypes. Cold Spring Harb Symp Quant Biol 2005;70:11-24.
- 300. Aviel-Ronen S, Coe BP, Lau SK, et al. Genomic markers for malignant progression in pulmonary adenocarcinoma with bronchioloalveolar features. Proc Natl Acad Sci U S A 2008;105:10155-60.
- 301. Hirsch FR, Varella-Garcia M, McCoy J, et al. Increased epidermal growth factor receptor gene copy number detected by fluorescence in situ hybridization associates with increased sensitivity to gefitinib in patients with bronchioloalveolar carcinoma subtypes: A southwest oncology group study. J Clin Oncol 2005;23:6838-45.
- 302. Conde E, Angulo B, Tang M, et al. Molecular context of the EGFR mutations: evidence for the activation of mTOR/S6K signaling. Clin Cancer Res 2006;12:710-7.
- 303. Chang JW, Liu HP, Hsieh MH, et al. Increased epidermal growth factor receptor (EGFR) gene copy number is strongly associated with EGFR mutations and adenocarcinoma in non-small cell lung cancers: A chromogenic in situ hybridization study of 182 patients. Lung Cancer 2008;61:328-39.
- 304. Cappuzzo F, Hirsch FR, Rossi E, et al. Epidermal growth factor receptor gene and protein and gefitinib sensitivity in non-small-cell lung cancer. J Natl Cancer Inst 2005;97:643-55.

- 305. Kim YT, Kim TY, Lee DS, et al. Molecular changes of epidermal growth factor receptor (EGFR) and KRAS and their impact on the clinical outcomes in surgically resected adenocarcinoma of the lung. Lung Cancer 2008;59:111-8.
- 306. Dacic S, Ionescu DN, Finkelstein S, Yousem SA. Patterns of allelic loss of synchronous adenocarcinomas of the lung. Am J Surg Pathol 2005;29:897-902.
- 307. Wang X, Wang M, MacLennan GT, et al. Evidence for common clonal origin of multifocal lung cancers. J Natl Cancer Inst 2009;101:560-70.
- 308. Girard N, Ostrovnaya I, Lau C, et al. Genomic and mutational profiling to assess clonal relationships between multiple non-small cell lung cancers. Clin Cancer Res 2009;15:5184-90.
- 309. van Rens MT, Eijken EJ, Elbers JR, Lammers JW, Tilanus MG, Slootweg PJ. p53 mutation analysis for definite diagnosis of multiple primary lung carcinoma. Cancer 2002;94:188-96.
- 310. Matsuzoe D, Hideshima T, Ohshima K, Kawahara K, Shirakusa T, Kimura A. Discrimination of double primary lung cancer from intrapulmonary metastasis by p53 gene mutation. Br J Cancer 1999;79:1549-52.
- 311. Wang X, Christiani DC, Mark EJ, et al. Carcinogen exposure, p53 alteration, and K-ras mutation in synchronous multiple primary lung carcinoma. Cancer 1999;85:1734-9.
- 312. Lau DH, Yang B, Hu R, Benfield JR. Clonal origin of multiple lung cancers: K-ras and p53 mutations determined by nonradioisotopic single-strand conformation polymorphism analysis. Diagn Mol Pathol 1997;6:179-84.
- 313. Girard N, Deshpande C, Azzoli CG, et al. Use of epidermal growth factor receptor/Kirsten rat sarcoma 2 viral oncogene homolog mutation testing to define clonal relationships among multiple lung adenocarcinomas: comparison with clinical guidelines. Chest 2010;137:46-52.
- 314. Nonami Y, Ohtuki Y, Sasaguri S. Study of the diagnostic difference between the clinical diagnostic criteria and results of immunohistochemical staining of multiple primary lung cancers. J Cardiovasc Surg (Torino) 2003;44:661-5.
- 315. Vansteenkiste JF, De Belie B, Deneffe GJ, et al. Practical approach to patients presenting with multiple synchronous suspect lung lesions: a reflection on the current TNM classification based on 54 cases with complete follow-up. Lung Cancer 2001;34:169-75.
- 316. Yoshino I, Nakanishi R, Osaki T, et al. Postoperative prognosis in patients with non-small cell lung cancer with synchronous ipsilateral intrapulmonary metastasis. Ann Thorac Surg 1997;64:809-13.
- 317. Chung JH, Choe G, Jheon S, et al. Epidermal growth factor receptor mutation and pathologic radiologic correlation between multiple lung nodules with ground-glass opacity differentiates multicentric origin from intrapulmonary spread. J Thorac Oncol 2009;4:1490-5.
- 318. Balak MN, Gong Y, Riely GJ, et al. Novel D761Y and common secondary T790M mutations in epidermal growth factor receptor-mutant lung adenocarcinomas with acquired resistance to kinase inhibitors. Clin Cancer Res 2006;12:6494-501.
- 319. Jackman DM, Holmes AJ, Lindeman N, et al. Response and resistance in a non-small-cell lung cancer patient with an epidermal growth factor receptor mutation and leptomeningeal metastases treated with high-dose gefitinib. J Clin Oncol 2006;24:4517-20.
- 320. Schmid K, Oehl N, Wrba F, Pirker R, Pirker C, Filipits M. EGFR/KRAS/BRAF mutations in primary lung adenocarcinomas and corresponding locoregional lymph node metastases. Clin Cancer Res 2009;15:4554-60.
- 321. Monaco SE, Nikiforova MN, Cieply K, Teot LA, Khalbuss WE, Dacic S. A comparison of EGFR and KRAS status in primary lung carcinoma and matched metastases. Hum Pathol 2010;41:94-102.
- 322. Meert AP, Martin B, Delmotte P, et al. The role of EGF-R expression on patient survival in lung cancer: a systematic review with meta-analysis. Eur Respir J 2002;20:975-81.

- 323. Berghmans T, Paesmans M, Mascaux C, et al. Thyroid transcription factor 1--a new prognostic factor in lung cancer: a meta-analysis. Ann Oncol 2006;17:1673-6.
- 324. Mascaux C, Iannino N, Martin B, et al. The role of RAS oncogene in survival of patients with lung cancer: A systematic review of the literature with meta-analysis. Br J Cancer 2005;92:131-9.
- 325. Nakamura H, Kawasaki N, Taguchi M, Kabasawa K. Association of HER-2 overexpression with prognosis in nonsmall cell lung carcinoma: a metaanalysis. Cancer 2005;103:1865-73.
- 326. Mitsudomi T, Hamajima N, Ogawa M, Takahashi T. Prognostic significance of p53 alterations in patients with non-small cell lung cancer: a meta-analysis. Clin Cancer Res 2000;6:4055-63.
- 327. Steels E, Paesmans M, Berghmans T, et al. Role of p53 as a prognostic factor for survival in lung cancer: a systematic review of the literature with a meta-analysis. Eur Respir J 2001;18:705-19.
- 328. Martin B, Paesmans M, Mascaux C, et al. Ki-67 expression and patients survival in lung cancer: systematic review of the literature with meta-analysis. Br J Cancer 2004;91:2018-25.
- 329. Martin B, Paesmans M, Berghmans T, et al. Role of Bcl-2 as a prognostic factor for survival in lung cancer: a systematic review of the literature with meta-analysis. Br J Cancer 2003;89:55-64.
- 330. Mascaux C, Martin B, Paesmans M, et al. Has Cox-2 a prognostic role in non-small-cell lung cancer? A systematic review of the literature with meta-analysis of the survival results. Br J Cancer 2006;95:139-45.
- 331. Marks JL, Broderick S, Zhou Q, et al. Prognostic and therapeutic implications of EGFR and KRAS mutations in resected lung adenocarcinoma. J Thorac Oncol 2008;3:111-6.
- 332. Kosaka T, Yatabe Y, Onozato R, Kuwano H, Mitsudomi T. Prognostic implication of EGFR, KRAS, and TP53 gene mutations in a large cohort of Japanese patients with surgically treated lung adenocarcinoma. J Thorac Oncol 2009;4:22-9.
- 333. Yanaihara N, Caplen N, Bowman E, et al. Unique microRNA molecular profiles in lung cancer diagnosis and prognosis. Cancer Cell 2006;9:189-98.
- 334. Raponi M, Dossey L, Jatkoe T, et al. MicroRNA classifiers for predicting prognosis of squamous cell lung cancer. Cancer Res 2009;69:5776-83.
- 335. Hansell DM, Bankier AA, MacMahon H, McLoud TC, Muller NL, Remy J. Fleischner Society: glossary of terms for thoracic imaging. Radiology 2008;246:697-722.
- 336. Godoy MC, Naidich DP. Subsolid pulmonary nodules and the spectrum of peripheral adenocarcinomas of the lung: recommended interim guidelines for assessment and management. Radiology 2009;253:606-22.
- 337. Lee HY, Goo JM, Lee HJ, et al. Usefulness of concurrent reading using thin-section and thick-section CT images in subcentimetre solitary pulmonary nodules. Clin Radiol 2009;64:127-32.
- 338. Takashima S, Sone S, Li F, et al. Small solitary pulmonary nodules (< or =1 cm) detected at population-based CT screening for lung cancer: Reliable high-resolution CT features of benign lesions. AJR Am J Roentgenol 2003;180:955-64.
- 339. Kodama K, Higashiyama M, Yokouchi H, et al. Natural history of pure ground-glass opacity after long-term follow-up of more than 2 years. Ann Thorac Surg 2002;73:386-92.
- 340. Ishikawa H, Koizumi N, Morita T, et al. Ultrasmall pulmonary opacities on multidetector-row high-resolution computed tomography: a prospective radiologic-pathologic examination. J Comput Assist Tomogr 2005;29:621-5.
- 341. Kishi K, Homma S, Kurosaki A, et al. Small lung tumors with the size of 1cm or less in diameter: clinical, radiological, and histopathological characteristics. Lung Cancer 2004;44:43-51.
- 342. Kim HY, Shim YM, Lee KS, Han J, Yi CA, Kim YK. Persistent pulmonary nodular ground-glass opacity at thin-section CT: histopathologic comparisons. Radiology 2007;245:267-75.

- 343. Kim TJ, Goo JM, Lee KW, Park CM, Lee HJ. Clinical, pathological and thin-section CT features of persistent multiple ground-glass opacity nodules: comparison with solitary ground-glass opacity nodule. Lung Cancer 2009;64:171-8.
- 344. Ikeda K, Awai K, Mori T, Kawanaka K, Yamashita Y, Nomori H. Differential diagnosis of ground-glass opacity nodules: CT number analysis by three-dimensional computerized quantification. Chest 2007;132:984-90.
- 345. Nagao M, Murase K, Yasuhara Y, et al. Measurement of localized ground-glass attenuation on thin-section computed tomography images: correlation with the progression of bronchioloalveolar carcinoma of the lung. Invest Radiol 2002;37:692-7.
- 346. Choi JA, Kim JH, Hong KT, Kim HS, Oh YW, Kang EY. CT bronchus sign in malignant solitary pulmonary lesions: value in the prediction of cell type. Eur Radiol 2000;10:1304-9.
- Takashima S, Maruyama Y, Hasegawa M, et al. CT findings and progression of small peripheral lung neoplasms having a replacement growth pattern. AJR Am J Roentgenol 2003;180:817-26.
- 348. Gould MK, Fletcher J, lannettoni MD, et al. Evaluation of patients with pulmonary nodules: when is it lung cancer?: ACCP evidence-based clinical practice guidelines (2nd edition). Chest 2007;132:108S-30S.
- 349. Nakazono T, Sakao Y, Yamaguchi K, Imai S, Kumazoe H, Kudo S. Subtypes of peripheral adenocarcinoma of the lung: differentiation by thin-section CT. Eur Radiol 2005;15:1563-8.
- 350. Saito H, Yamada K, Hamanaka N, et al. Initial findings and progression of lung adenocarcinoma on serial computed tomography scans. J Comput Assist Tomogr 2009;33:42-8.
- 351. Akira M, Atagi S, Kawahara M, Iuchi K, Johkoh T. High-resolution CT findings of diffuse bronchioloalveolar carcinoma in 38 patients. AJR Am J Roentgenol 1999;173:1623-9.
- 352. Zwirewich CV, Vedal S, Miller RR, Muller NL. Solitary pulmonary nodule: high-resolution CT and radiologic-pathologic correlation. Radiology 1991;179:469-76.
- 353. Yabuuchi H, Murayama S, Murakami J, et al. High-resolution CT characteristics of poorly differentiated adenocarcinoma of the peripheral lung: comparison with well differentiated adenocarcinoma. Radiat Med 2000;18:343-7.
- 354. Im JG, Han MC, Yu EJ, et al. Lobar bronchioloalveolar carcinoma: 'Angiogram sign' on CT scans. Radiology 1990;176:749-53.
- 355. Tateishi U, Muller NL, Johkoh T, et al. Mucin-producing adenocarcinoma of the lung: thin-section computed tomography findings in 48 patients and their effect on prognosis. J Comput Assist Tomogr 2005;29:361-8.
- 356. Yang ZG, Sone S, Takashima S, et al. High-resolution CT analysis of small peripheral lung adenocarcinomas revealed on screening helical CT. AJR Am J Roentgenol 2001;176:1399-407.
- 357. Tateishi U, Uno H, Yonemori K, Satake M, Takeuchi M, Arai Y. Prediction of lung adenocarcinoma without vessel invasion: a CT scan volumetric analysis. Chest 2005;128:3276-83.
- 358. Kojima Y, Saito H, Sakuma Y, et al. Correlations of thin-section computed tomographic, histopathological, and clinical findings of adenocarcinoma with a bubblelike appearance. J Comput Assist Tomogr 2010;34:413-7.
- 359. Yoshino I, Nakanishi R, Kodate M, et al. Pleural retraction and intra-tumoral air-bronchogram as prognostic factors for stage I pulmonary adenocarcinoma following complete resection. Int Surg 2000;85:105-12.
- 360. Kondo T, Yamada K, Noda K, Nakayama H, Kameda Y. Radiologic-prognostic correlation in patients with small pulmonary adenocarcinomas. Lung Cancer 2002;36:49-57.
- 361. Sakao Y, Nakazono T, Sakuragi T, Natsuaki M, Itoh T. Predictive factors for survival in surgically resected clinical IA peripheral adenocarcinoma of the lung. Ann Thorac Surg 2004;77:1157-61.

- 362. Kuriyama K, Seto M, Kasugai T, et al. Ground-glass opacity on thin-section CT: value in differentiating subtypes of adenocarcinoma of the lung. AJR Am J Roentgenol 1999;173:465-9.
- 363. Castro CY, Coffey DM, Medeiros LJ, Cagle PT. Prognostic significance of percentage of bronchioloalveolar pattern in adenocarcinomas of the lung. Ann Diagn Pathol 2001;5:274-84.
- 364. Hashizume T, Yamada K, Okamoto N, et al. Prognostic significance of thin-section CT scan findings in small-sized lung adenocarcinoma. Chest 2008;133:441-7.
- 365. Dong B, Sato M, Sagawa M, et al. Computed tomographic image comparison between mediastinal and lung windows provides possible prognostic information in patients with small peripheral lung adenocarcinoma. J Thorac Cardiovasc Surg 2002;124:1014-20.
- 366. Matsuguma H, Yokoi K, Anraku M, et al. Proportion of ground-glass opacity on high-resolution computed tomography in clinical T1 N0 M0 adenocarcinoma of the lung: A predictor of lymph node metastasis. J Thorac Cardiovasc Surg 2002;124:278-84.
- 367. Ohde Y, Nagai K, Yoshida J, et al. The proportion of consolidation to ground-glass opacity on high resolution CT is a good predictor for distinguishing the population of non-invasive peripheral adenocarcinoma. Lung Cancer 2003;42:303-10.
- 368. Okada M, Nishio W, Sakamoto T, et al. Correlation between computed tomographic findings, bronchioloalveolar carcinoma component, and biologic behavior of small-sized lung adenocarcinomas. J Thorac Cardiovasc Surg 2004;127:857-61.
- 369. Sakao Y, Nakazono T, Tomimitsu S, et al. Lung adenocarcinoma can be subtyped according to tumor dimension by computed tomography mediastinal-window setting. Additional size criteria for clinical T1 adenocarcinoma. Eur J Cardiothorac Surg 2004;26:1211-5.
- 370. Seki N, Sawada S, Nakata M, et al. Lung cancer with localized ground-glass attenuation represents early-stage adenocarcinoma in nonsmokers. J Thorac Oncol 2008;3:483-90.
- 371. Takashima S, Maruyama Y, Hasegawa M, Saito A, Haniuda M, Kadoya M. High-resolution CT features: prognostic significance in peripheral lung adenocarcinoma with bronchioloalveolar carcinoma components. Respiration 2003;70:36-42.
- 372. Nishio R, Akata S, Saito K, et al. The ratio of the maximum high attenuation area dimension to the maximum tumor dimension may be an index of the presence of lymph node metastasis in lung adenocarcinomas 3 cm or smaller on high-resolution computed tomography. J Thorac Oncol 2007;2:29-33.
- 373. Shim HS, Park IK, Lee CY, Chung KY. Prognostic significance of visceral pleural invasion in the forthcoming (seventh) edition of TNM classification for lung cancer. Lung Cancer 2009;65:161-5.
- 374. Ikehara M, Saito H, Kondo T, et al. Comparison of thin-section CT and pathological findings in small solid-density type pulmonary adenocarcinoma: Prognostic factors from CT findings. Eur J Radiol 2010.
- 375. Gaeta M, Vinci S, Minutoli F, et al. CT and MRI findings of mucin-containing tumors and pseudotumors of the thorax: pictorial review. Eur Radiol 2002;12:181-9.
- 376. Ohtsuka T, Watanabe K, Kaji M, Naruke T, Suemasu K. A clinicopathological study of resected pulmonary nodules with focal pure ground-glass opacity. Eur J Cardiothorac Surg 2006;30:160-3.
- 377. Nakata M, Sawada S, Saeki H, et al. Prospective study of thoracoscopic limited resection for ground-glass opacity selected by computed tomography. Ann Thorac Surg 2003;75:1601-5; discussion 5-6.
- 378. Takashima S, Maruyama Y, Hasegawa M, et al. Prognostic significance of high-resolution CT findings in small peripheral adenocarcinoma of the lung: a retrospective study on 64 patients. Lung Cancer 2002;36:289-95.
- 379. Hiramatsu M, Inagaki T, Matsui Y, et al. Pulmonary ground-glass opacity (GGO) lesions-large size and a history of lung cancer are risk factors for growth. J Thorac Oncol 2008;3:1245-50.

- 380. Austin JHM, Mujoomdar A, Powell CA, Pearson GD, Raftopoulos H. Carcinoma of the lung and metastatic disease of the central nervous system. Am J Respir Crit Care Med 2008;178:1090.
- 381. Mujoomdar A, Austin JHM, Malhotra R, et al. Clinical predictors of metastatic disease to the brain from non-small cell lung carcinoma: primary tumor size, cell type, and lymph node metastases. Radiology 2007;242:882-8.
- 382. MacMahon H, Austin JHM, Gamsu G, et al. Guidelines for management of small pulmonary nodules detected on CT scans: a statement from the Fleischner Society. Radiology 2005;237:395-400.
- 383. Eisenberg RL, Bankier AA, Boiselle PM. Compliance with Fleischner Society guidelines for management of small lung nodules: a survey of 834 radiologists. Radiology 2010;255:218-24.
- 384. MacMahon H. Compliance with Fleischner Society guidelines for management of lung nodules: lessons and opportunities. Radiology 2010;255:14-5.
- 385. Zhao B, James LP, Moskowitz CS, et al. Evaluating variability in tumor measurements from sameday repeat CT scans of patients with non-small cell lung cancer. Radiology 2009;252:263-72.
- 386. Ravenel JG, Leue WM, Nietert PJ, Miller JV, Taylor KK, Silvestri GA. Pulmonary nodule volume: effects of reconstruction parameters on automated measurements--a phantom study. Radiology 2008;247:400-8.
- 387. Jennings SG, Winer-Muram HT, Tarver RD, Farber MO. Lung tumor growth: assessment with CT-comparison of diameter and cross-sectional area with volume measurements. Radiology 2004;231:866-71.
- 388. Winer-Muram HT, Jennings SG, Meyer CA, et al. Effect of varying CT section width on volumetric measurement of lung tumors and application of compensatory equations. Radiology 2003;229:184-94.
- 389. Yankelevitz DF, Reeves AP, Kostis WJ, Zhao B, Henschke CI. Small pulmonary nodules: volumetrically determined growth rates based on CT evaluation. Radiology 2000;217:251-6.
- 390. de Hoop B, Gietema H, van de Vorst S, Murphy K, van Klaveren RJ, Prokop M. Pulmonary ground-glass nodules: increase in mass as an early indicator of growth. Radiology 2010;255:199-206.
- 391. Nakata M, Sawada S, Yamashita M, et al. Surgical treatments for multiple primary adenocarcinoma of the lung. Ann Thorac Surg 2004;78:1194-9.
- 392. Zwirewich CV, Miller RR, Muller NL. Multicentric adenocarcinoma of the lung: CT-pathologic correlation. Radiology 1990;176:185-90.
- 393. Park CM, Goo JM, Kim TJ, et al. Pulmonary nodular ground-glass opacities in patients with extrapulmonary cancers: what is their clinical significance and how can we determine whether they are malignant or benign lesions? Chest 2008;133:1402-9.
- 394. Okada M, Tauchi S, Iwanaga K, et al. Associations among bronchioloalveolar carcinoma components, positron emission tomographic and computed tomographic findings, and malignant behavior in small lung adenocarcinomas. J Thorac Cardiovasc Surg 2007;133:1448-54.
- 395. Higashi K, Ueda Y, Seki H, et al. Fluorine-18-FDG PET imaging is negative in bronchioloalveolar lung carcinoma. J Nucl Med 1998;39:1016-20.
- 396. Higashi K, Ueda Y, Yagishita M, et al. FDG PET measurement of the proliferative potential of non-small cell lung cancer. J Nucl Med 2000;41:85-92.
- 397. Higashi K, Ueda Y, Ayabe K, et al. FDG PET in the evaluation of the aggressiveness of pulmonary adenocarcinoma: correlation with histopathological features. Nucl Med Commun 2000;21:707-14.
- 398. Ohtsuka T, Nomori H, Watanabe K, et al. Prognostic significance of [(18)F]fluorodeoxyglucose uptake on positron emission tomography in patients with pathologic stage I lung adenocarcinoma. Cancer 2006;107:2468-73.
- 399. Raz DJ, Odisho AY, Franc BL, Jablons DM. Tumor fluoro-2-deoxy-D-glucose avidity on positron emission tomographic scan predicts mortality in patients with early-stage pure and mixed bronchioloalveolar carcinoma. J Thorac Cardiovasc Surg 2006;132:1189-95.

- 400. Sagawa M, Higashi K, Sugita M, et al. Fluorodeoxyglucose uptake correlates with the growth pattern of small peripheral pulmonary adenocarcinoma. Surg Today 2006;36:230-4.
- 401. Pastorino U, Landoni C, Marchiano A, et al. Fluorodeoxyglucose uptake measured by positron emission tomography and standardized uptake value predicts long-term survival of CT screening detected lung cancer in heavy smokers. J Thorac Oncol 2009;4:1352-6.
- 402. Nakayama H, Okumura S, Daisaki H, et al. Value of integrated positron emission tomography revised using a phantom study to evaluate malignancy grade of lung adenocarcinoma: a multicenter study. Cancer 2010;116:3170-7.
- 403. Um SW, Kim H, Koh WJ, et al. Prognostic value of 18F-FDG uptake on positron emission tomography in patients with pathologic stage I non-small cell lung cancer. J Thorac Oncol 2009;4:1331-6.
- 404. Berghmans T, Dusart M, Paesmans M, et al. Primary tumor standardized uptake value (SUVmax) measured on fluorodeoxyglucose positron emission tomography (FDG-PET) is of prognostic value for survival in non-small cell lung cancer (NSCLC): a systematic review and meta-analysis (MA) by the European Lung Cancer Working Party for the IASLC Lung Cancer Staging Project. J Thorac Oncol 2008;3:6-12.
- 405. Birchard KR, Hoang JK, Herndon JE, Jr., Patz EF, Jr. Early changes in tumor size in patients treated for advanced stage nonsmall cell lung cancer do not correlate with survival. Cancer 2009;115:581-6.
- 406. Sohn HJ, Yang YJ, Ryu JS, et al. [18F]Fluorothymidine positron emission tomography before and 7 days after gefitinib treatment predicts response in patients with advanced adenocarcinoma of the lung. Clin Cancer Res 2008;14:7423-9.
- 407. Cloran FJ, Banks KP, Song WS, Kim Y, Bradley YC. Limitations of dual time point PET in the assessment of lung nodules with low FDG avidity. Lung Cancer 2010;68:66-71.
- 408. Ohno Y, Hatabu H, Takenaka D, et al. Dynamic MR imaging: value of differentiating subtypes of peripheral small adenocarcinoma of the lung. Eur J Radiol 2004;52:144-50.
- 409. Tanaka R, Horikoshi H, Nakazato Y, et al. Magnetic resonance imaging in peripheral lung adenocarcinoma: correlation with histopathologic features. J Thorac Imaging 2009;24:4-9.
- 410. van Klaveren RJ, Oudkerk M, Prokop M, et al. Management of lung nodules detected by volume CT scanning. N Engl J Med 2009;361:2221-9.
- 411. Oda S, Awai K, Murao K, et al. Computer-aided volumetry of pulmonary nodules exhibiting ground-glass opacity at MDCT. AJR Am J Roentgenol 2010;194:398-406.
- 412. Henschke CI, McCauley DI, Yankelevitz DF, et al. Early Lung Cancer Action Project: overall design and findings from baseline screening. Lancet 1999;354:99-105.
- 413. Henschke CI, Naidich DP, Yankelevitz DF, et al. Early lung cancer action project: initial findings on repeat screenings. Cancer 2001;92:153-9.
- 414. Lindell RM, Hartman TE, Swensen SJ, et al. Five-year lung cancer screening experience: CT appearance, growth rate, location, and histologic features of 61 lung cancers. Radiology 2007;242:555-62.
- 415. Hasegawa M, Sone S, Takashima S, et al. Growth rate of small lung cancers detected on mass CT screening. Br J Radiol 2000;73:1252-9.
- 416. Henschke CI, Yankelevitz DF, Libby DM, Pasmantier MW, Smith JP, Miettinen OS. Survival of patients with stage I lung cancer detected on CT screening. N Engl J Med 2006;355:1763-71.
- 417. Kakinuma R, Ohmatsu H, Kaneko M, et al. Progression of focal pure ground-glass opacity detected by low-dose helical computed tomography screening for lung cancer. J Comput Assist Tomogr 2004;28:17-23.
- 418. Sone S, Nakayama T, Honda T, et al. Long-term follow-up study of a population-based 1996-1998 mass screening programme for lung cancer using mobile low-dose spiral computed tomography. Lung Cancer 2007;58:329-41.

- 419. Pelosi G, Sonzogni A, Veronesi G, et al. Pathologic and molecular features of screening low-dose computed tomography (LDCT)-detected lung cancer: A baseline and 2-year repeat study. Lung Cancer 2008;62:202-14.
- 420. Wang JC, Sone S, Feng L, et al. Rapidly growing small peripheral lung cancers detected by screening CT: correlation between radiological appearance and pathological features. Br J Radiol 2000;73:930-7.
- 421. Infante M, Cavuto S, Lutman FR, et al. A randomized study of lung cancer screening with spiral computed tomography: three-year results from the DANTE trial. Am J Respir Crit Care Med 2009;180:445-53.
- 422. Bepler G. Are we coming full circle for lung cancer screening a second time? Am J Respir Crit Care Med 2009;180:384-5.
- 423. McMahon PM, Kong CY, Johnson BE, et al. Estimating long-term effectiveness of lung cancer screening in the Mayo CT screening study. Radiology 2008;248:278-87.
- 424. McMahon PM, Kong CY, Weinstein MC, et al. Adopting helical CT screening for lung cancer: potential health consequences during a 15-year period. Cancer 2008;113:3440-9.
- 425. Gatsonis CA. The National Lung Screening Trial: Overview and Study Design. Radiology 2010;In press.
- 426. Park EA, Lee HJ, Kim YT, et al. EGFR gene copy number in adenocarcinoma of the lung by FISH analysis: investigation of significantly related factors on CT, FDG-PET, and histopathology. Lung Cancer 2009;64:179-86.
- 427. Yano M, Sasaki H, Kobayashi Y, et al. Epidermal growth factor receptor gene mutation and computed tomographic findings in peripheral pulmonary adenocarcinoma. J Thorac Oncol 2006;1:413-6.
- 428. Chantranuwat C, Sriuranpong V, Huapai N, et al. Histopathologic characteristics of pulmonary adenocarcinomas with and without EGFR mutation. J Med Assoc Thai 2005;88 Suppl 4:S322-9.
- 429. Huang CT, Yen RF, Cheng MF, et al. Correlation of F-18 fluorodeoxyglucose-positron emission tomography maximal standardized uptake value and EGFR mutations in advanced lung adenocarcinoma. Med Oncol 2010;27:9-15.
- 430. Watanabe K, Nomori H, Ohtsuka T, et al. [F-18]Fluorodeoxyglucose positron emission tomography can predict pathological tumor stage and proliferative activity determined by Ki-67 in clinical stage IA lung adenocarcinomas. Jpn J Clin Oncol 2006;36:403-9.
- 431. Vesselle H, Salskov A, Turcotte E, et al. Relationship between non-small cell lung cancer FDG uptake at PET, tumor histology, and Ki-67 proliferation index. J Thorac Oncol 2008;3:971-8.
- 432. Schuchert MJ, Pettiford BL, Keeley S, et al. Anatomic segmentectomy in the treatment of stage I non-small cell lung cancer. Ann Thorac Surg 2007;84:926-32.
- 433. Shapiro M, Weiser TS, Wisnivesky JP, Chin C, Arustamyan M, Swanson SJ. Thoracoscopic segmentectomy compares favorably with thoracoscopic lobectomy for patients with small stage I lung cancer. J Thorac Cardiovasc Surg 2009;137:1388-93.
- 434. Yan TD, Black D, Bannon PG, McCaughan BC. Systematic review and meta-analysis of randomized and nonrandomized trials on safety and efficacy of video-assisted thoracic surgery lobectomy for early-stage non-small-cell lung cancer. J Clin Oncol 2009;27:2553-62.
- 435. Watanabe T, Okada A, Imakiire T, Koike T, Hirono T. Intentional limited resection for small peripheral lung cancer based on intraoperative pathologic exploration. Jpn J Thorac Cardiovasc Surg 2005;53:29-35.
- 436. Higashiyama M, Kodama K, Takami K, Higaki N, Nakayama T, Yokouchi H. Intraoperative lavage cytologic analysis of surgical margins in patients undergoing limited surgery for lung cancer. J Thorac Cardiovasc Surg 2003;125:101-7.

- 437. Utsumi T, Sawabata N, Inoue M, Okumura M. Optimal sampling methods for margin cytology examination following lung excision. Interact Cardiovasc Thorac Surg 2010;10:434-6.
- 438. Asamura H, Suzuki K, Watanabe S, Matsuno Y, Maeshima A, Tsuchiya R. A clinicopathological study of resected subcentimeter lung cancers: a favorable prognosis for ground glass opacity lesions. Ann Thorac Surg 2003;76:1016-22.
- 439. Ginsberg RJ, Rubinstein LV. Randomized trial of lobectomy versus limited resection for T1 N0 non-small cell lung cancer. Lung Cancer Study Group. Ann Thorac Surg 1995;60:615-22.
- 440. Miller DL, Rowland CM, Deschamps C, Allen MS, Trastek VF, Pairolero PC. Surgical treatment of non-small cell lung cancer 1 cm or less in diameter. Ann Thorac Surg 2002;73:1545-50; discussion 50-1.
- 441. Rami-Porta R, Wittekind C, Goldstraw P. Complete resection in lung cancer surgery: proposed definition. Lung Cancer 2005;49:25-33.
- 442. Ishiguro F, Matsuo K, Fukui T, Mori S, Hatooka S, Mitsudomi T. Effect of selective lymph node dissection based on patterns of lobe-specific lymph node metastases on patient outcome in patients with resectable non-small cell lung cancer: a large-scale retrospective cohort study applying a propensity score. J Thorac Cardiovasc Surg 2010;139:1001-6.
- 443. Darling GE, Allen MS, Landreneau RJ, et al. Randomized trial of mediastinal lymph node sampling versus complete lymphadenectomy during pulmonary resection in the patient with N0 or N1 (less than hilar) non-small cell carcinoma: Results of the ACOSOG Z0030 Trial. J Thorac Cardiovasc Surg 2010;In press.
- 444. Nomori H, Iwatani K, Kobayashi H, Mori A, Yoshioka S. Omission of mediastinal lymph node dissection in lung cancer: its techniques and diagnostic procedures. Ann Thorac Cardiovasc Surg 2006;12:83-8.
- 445. Finley DJ, Yoshizawa A, Travis W, et al. Predictors of outcomes after surgical treatment of synchronous primary lung cancers. J Thorac Oncol 2010;5:197-205.
- 446. Hayes DF, Allred C, Anderson BO, et al. Breast. In: Edge SB, Byrd DR, Compton CC, Fritz AG, Greene FL, Trotti A, eds. AJCC Cancer Staging Manual, Seventh Edition. New York: Springer; 2009:347-76.
- 447. Yatabe Y, Mitsudomi T. Epidermal growth factor receptor mutations in lung cancers. Pathol Int 2007;57:233-44.
- 448. Holst VA, Finkelstein S, Yousem SA. Bronchioloalveolar adenocarcinoma of lung: monoclonal origin for multifocal disease. Am J Surg Pathol 1998;22:1343-50.
- 449. Furak J, Trojan I, Szoke T, et al. Bronchioloalveolar lung cancer: occurrence, surgical treatment and survival. Eur J Cardiothorac Surg 2003;23:818-23.
- 450. Clayton F. The spectrum and significance of bronchioloalveolar carcinomas. Pathol Annu 1988;23 Pt 2:361-94.
- 451. Lau SK, Desrochers MJ, Luthringer DJ. Expression of thyroid transcription factor-1, cytokeratin 7, and cytokeratin 20 in bronchioloalveolar carcinomas: an immunohistochemical evaluation of 67 cases. Mod Pathol 2002;15:538-42.
- 452. Sarantopoulos GP, Gui D, Shintaku P, et al. Immunohistochemical analysis of lung carcinomas with pure or partial bronchioloalveolar differentiation. Arch Pathol Lab Med 2004;128:406-14.
- 453. Simsir A, Wei XJ, Yee H, Moreira A, Cangiarella J. Differential expression of cytokeratins 7 and 20 and thyroid transcription factor-1 in bronchioloalveolar carcinoma: an immunohistochemical study in fine-needle aspiration biopsy specimens. Am J Clin Pathol 2004;121:350-7.
- 454. Sonobe M, Manabe T, Wada H, Tanaka F. Mutations in the epidermal growth factor receptor gene are linked to smoking-independent, lung adenocarcinoma. Br J Cancer 2005;93:355-63.
- 455. Ohtsuka K, Ohnishi H, Furuyashiki G, et al. Clinico-pathological and biological significance of tyrosine kinase domain gene mutations and overexpression of epidermal growth factor receptor for lung adenocarcinoma. J Thorac Oncol 2006;1:787-95.

- 456. Sonobe M, Manabe T, Wada H, Tanaka F. Lung adenocarcinoma harboring mutations in the ERBB2 kinase domain. J Mol Diagn 2006;8:351-6.
- 457. Ninomiya H, Hiramatsu M, Inamura K, et al. Correlation between morphology and EGFR mutations in lung adenocarcinomas Significance of the micropapillary pattern and the hobnail cell type. Lung Cancer 2009;63:235-40.
- 458. Stenhouse G, Fyfe N, King G, Chapman A, Kerr KM. Thyroid transcription factor 1 in pulmonary adenocarcinoma. J Clin Pathol 2004;57:383-7.
- 459. Shrestha B, Ebihara Y, Osakabe Y, Kato H. Immunohistochemical, ultrastructural and molecular study of well differentiated adenocarcinomas of the lung predominantly composed of goblet cells. Lung Cancer 1998;22:103-17.
- 460. Yatabe Y, Koga T, Mitsudomi T, Takahashi T. CK20 expression, CDX2 expression, K-ras mutation, and goblet cell morphology in a subset of lung adenocarcinomas. J Pathol 2004;203:645-52.

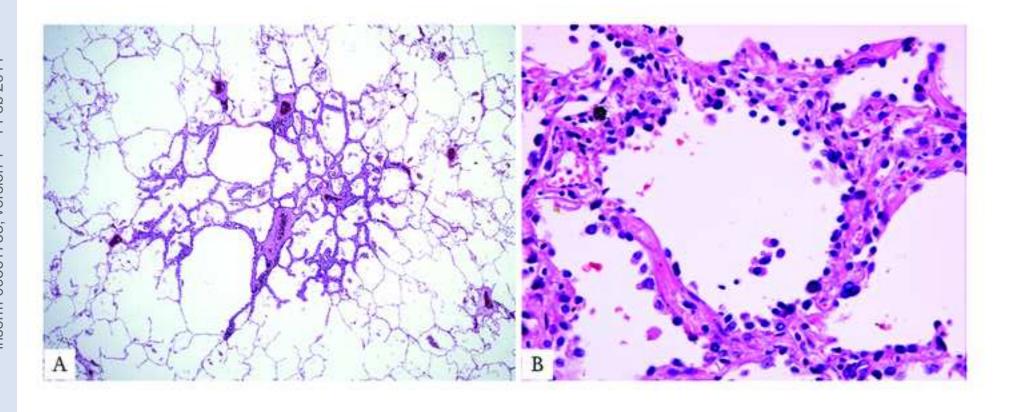

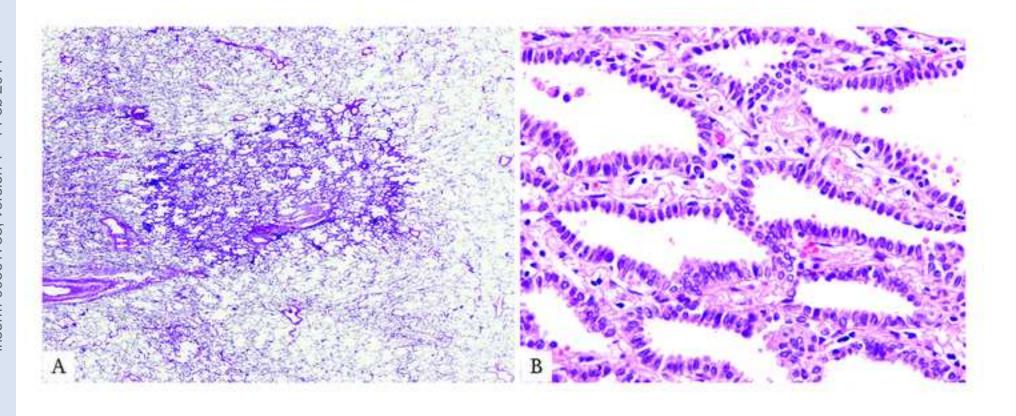

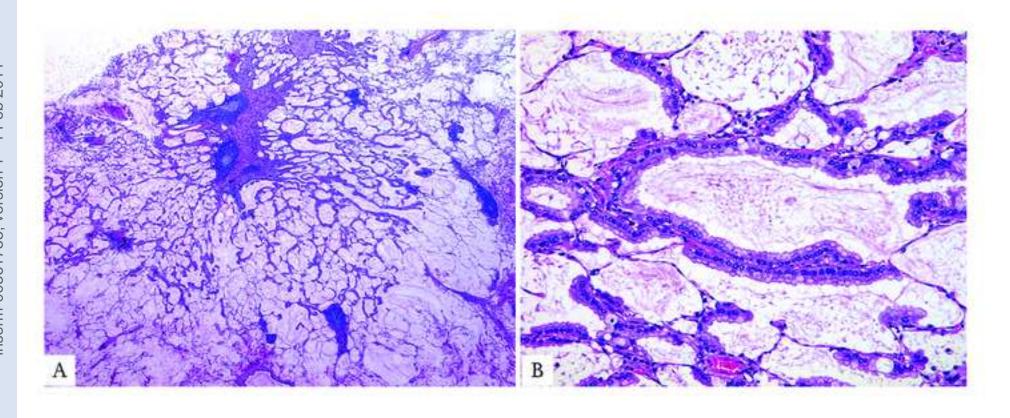

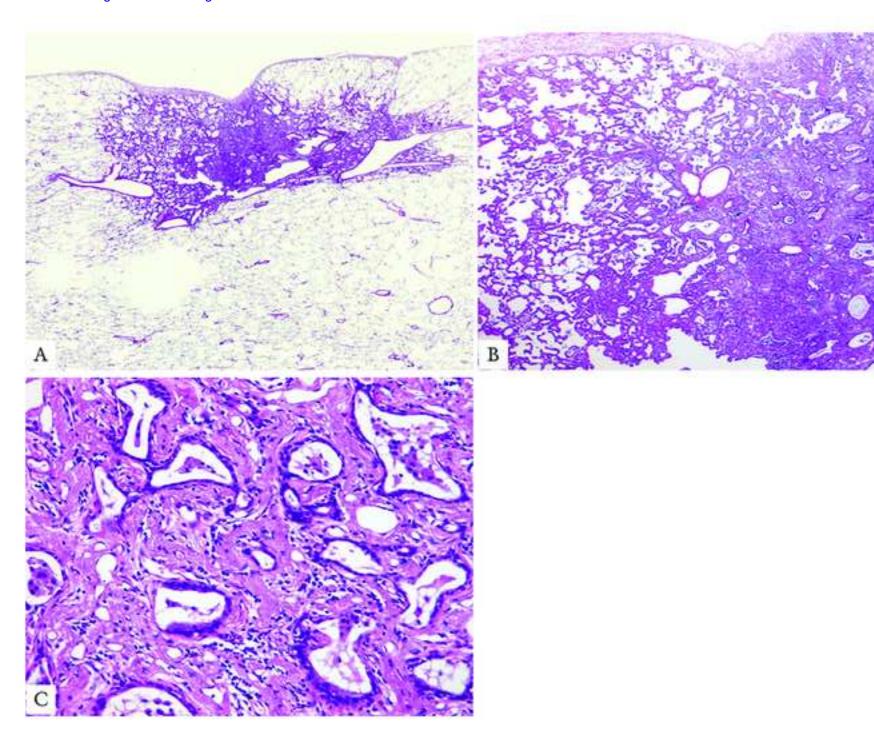

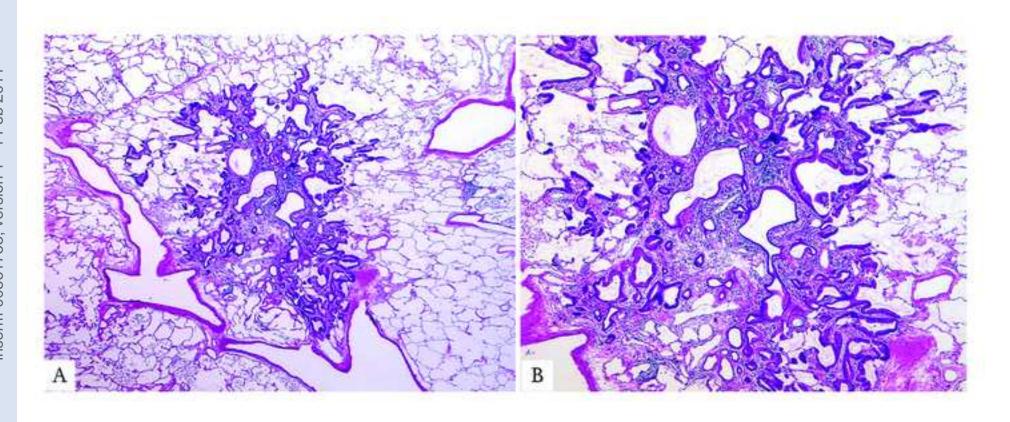

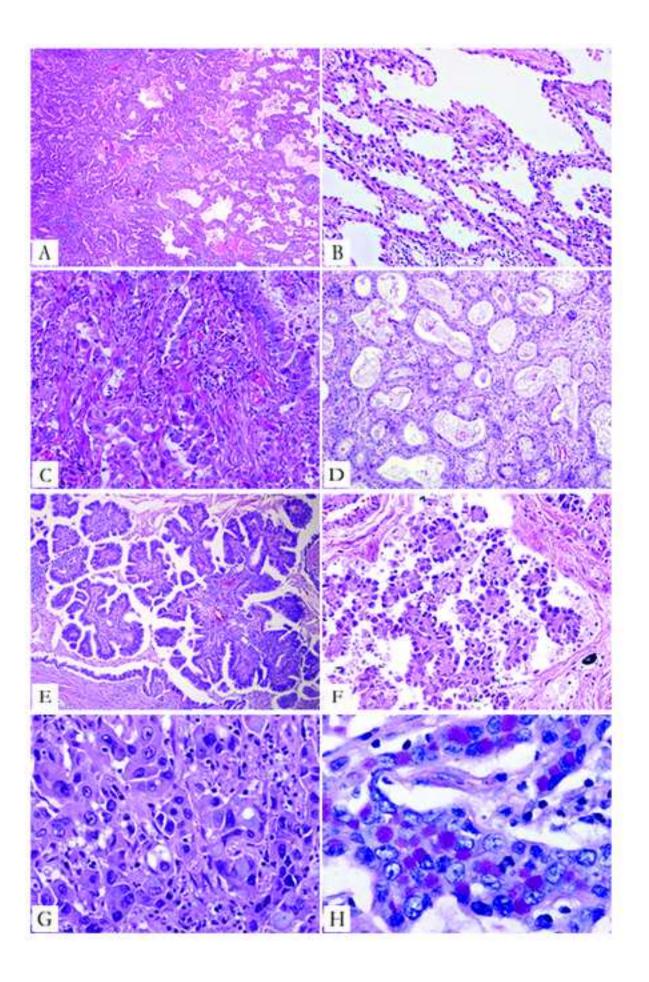

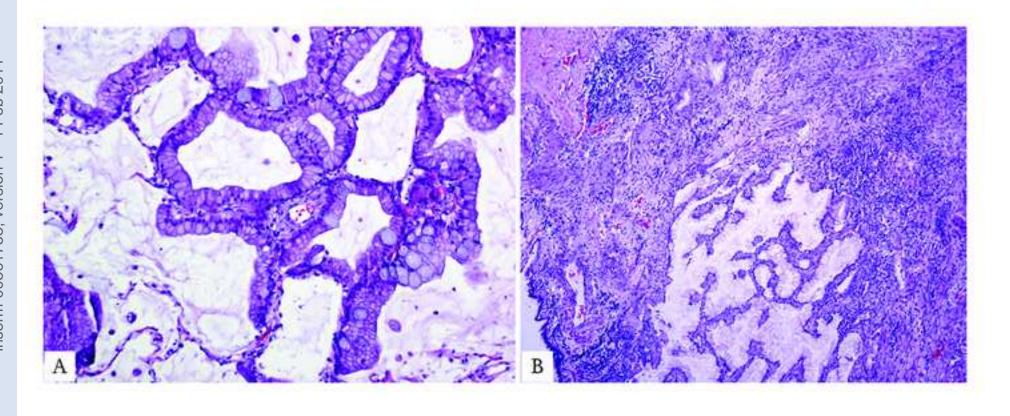

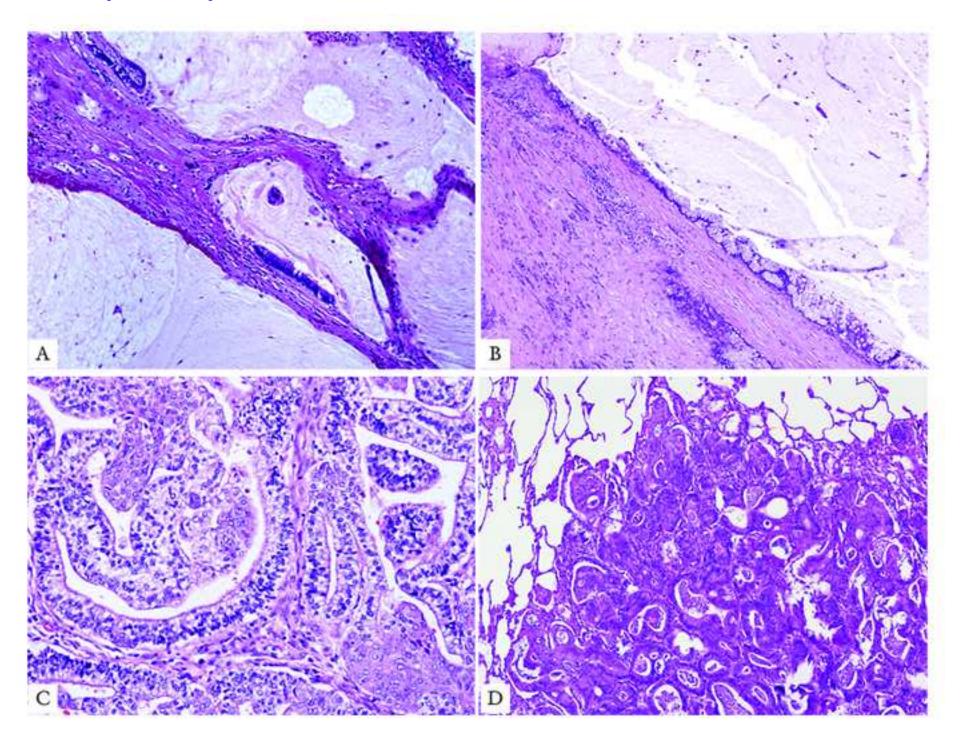

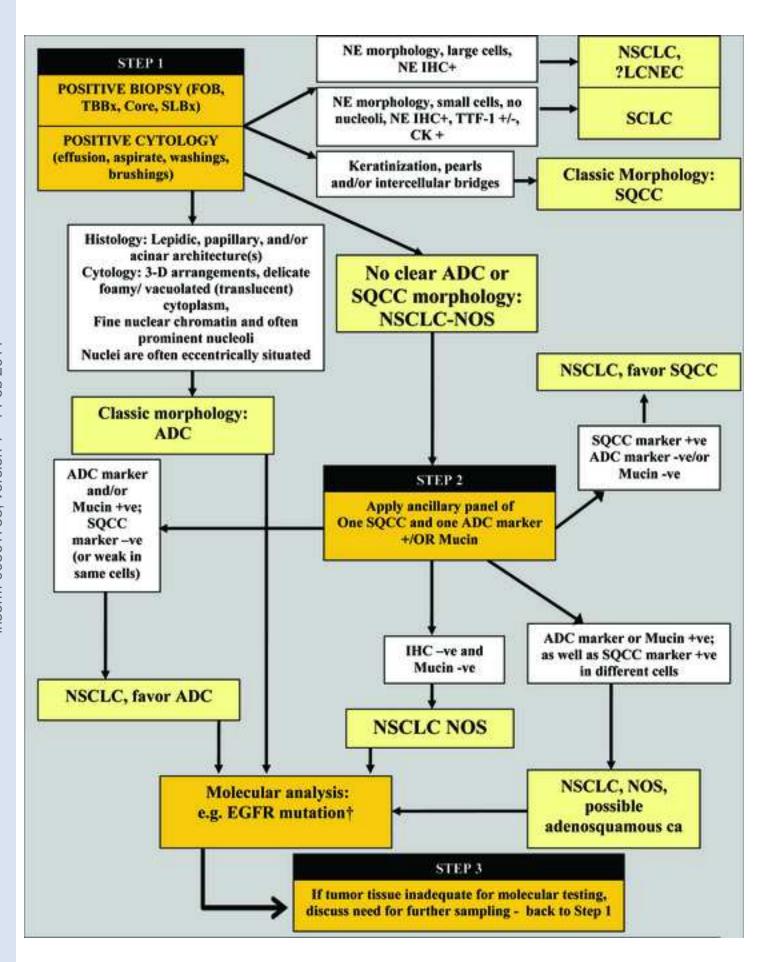

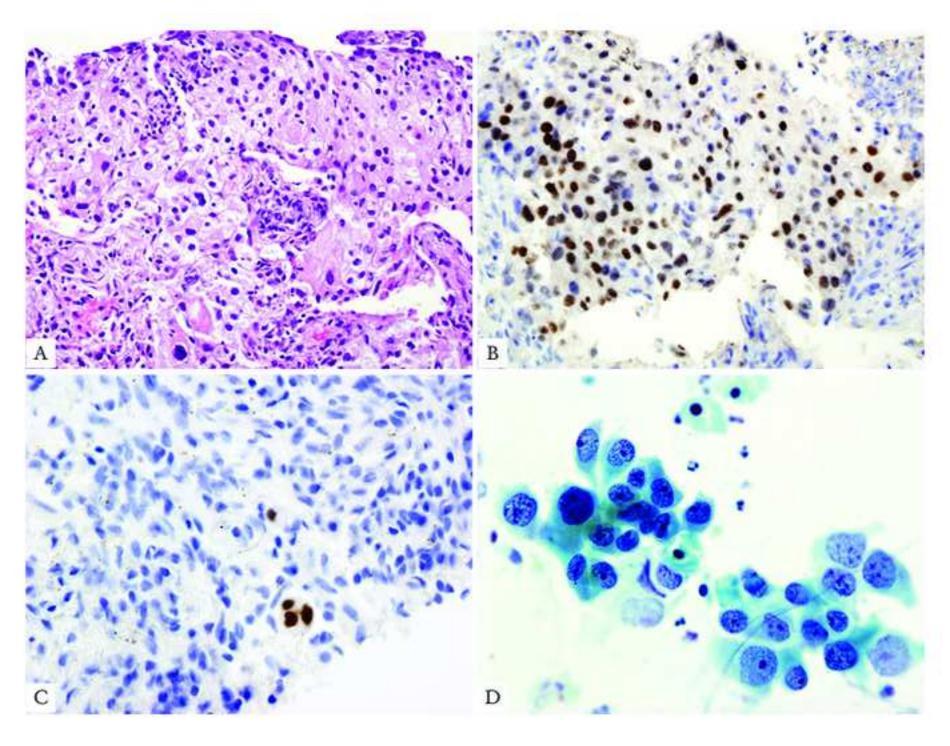

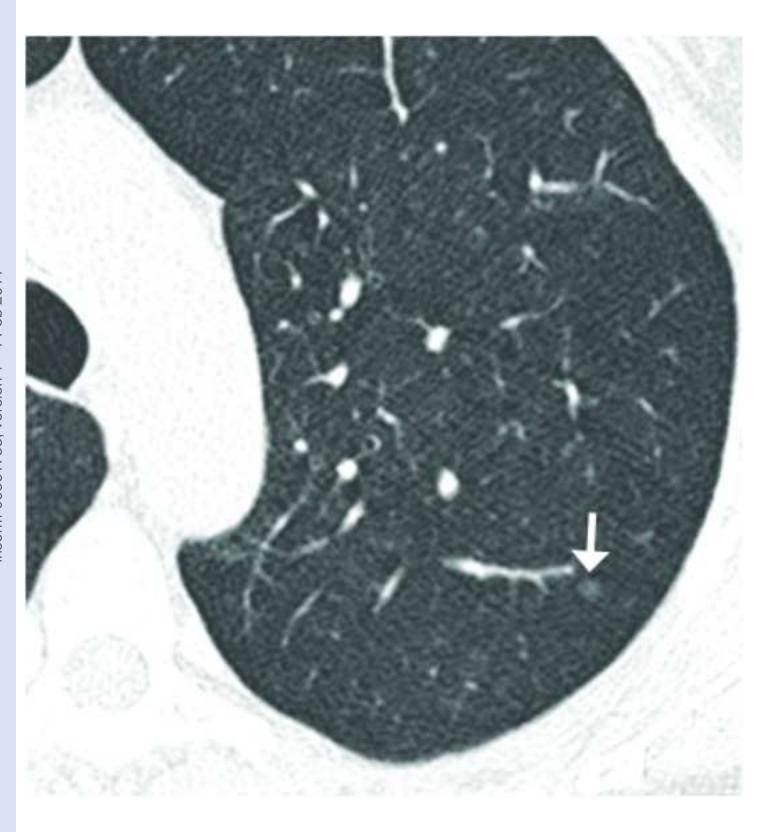

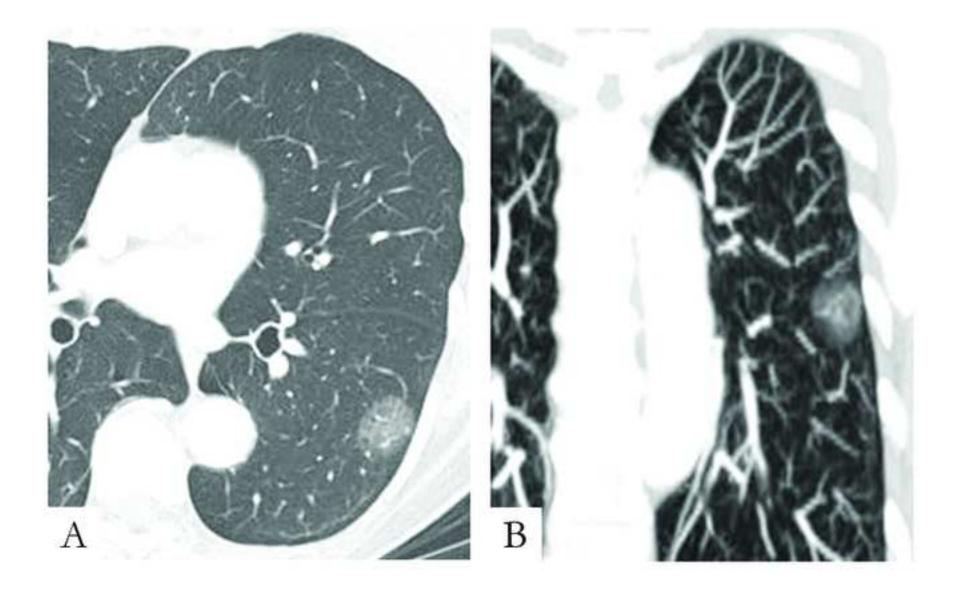

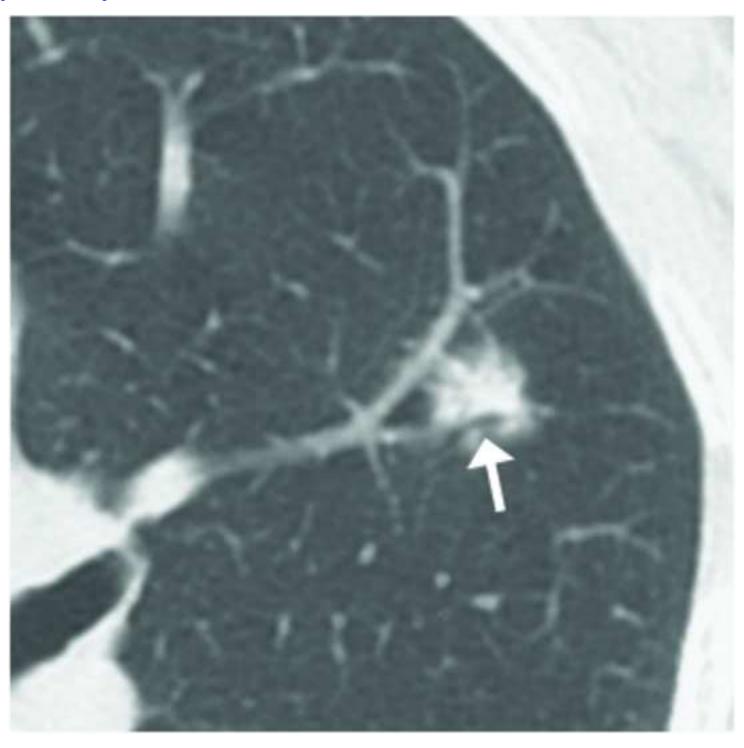

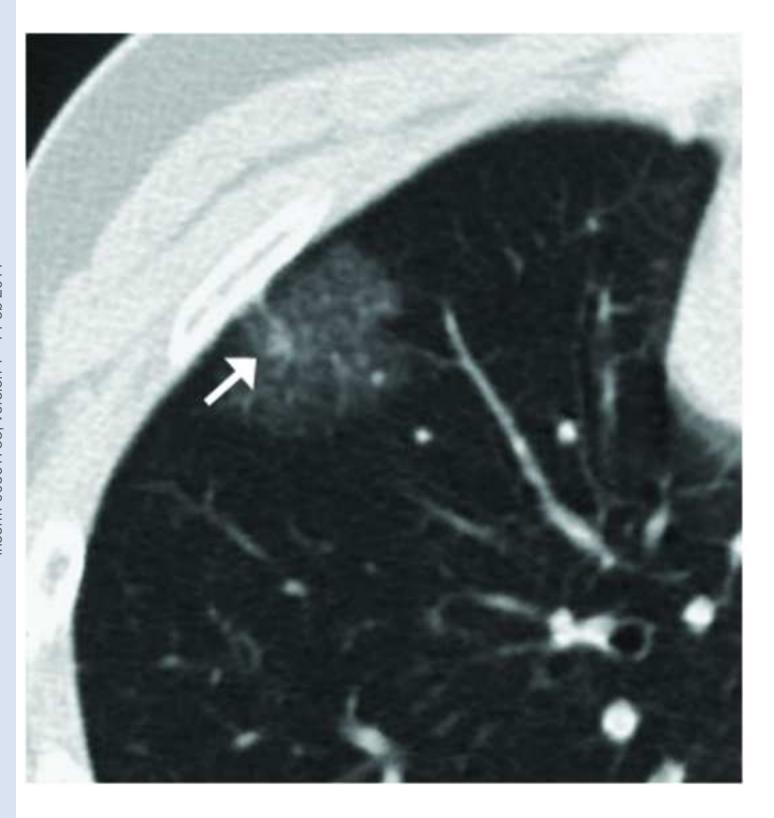

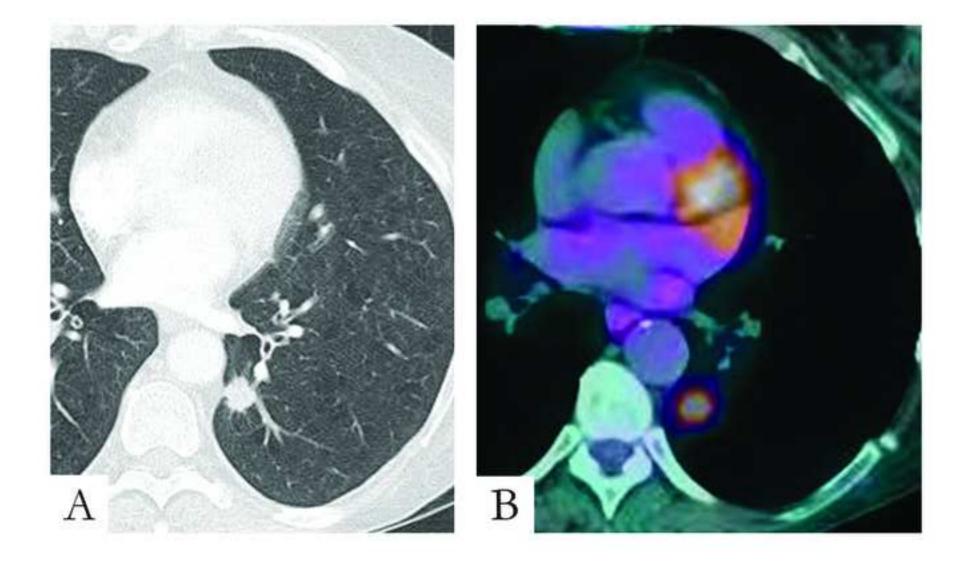

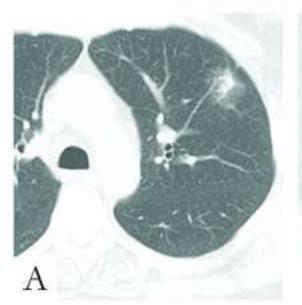

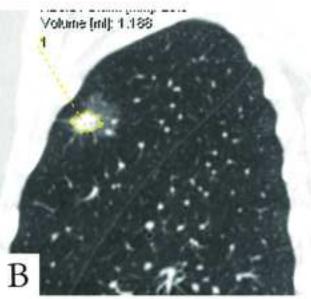

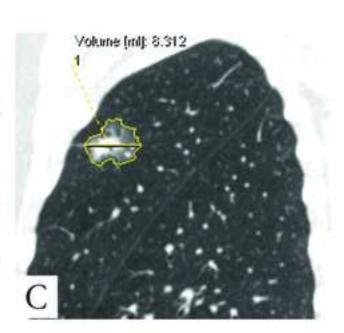

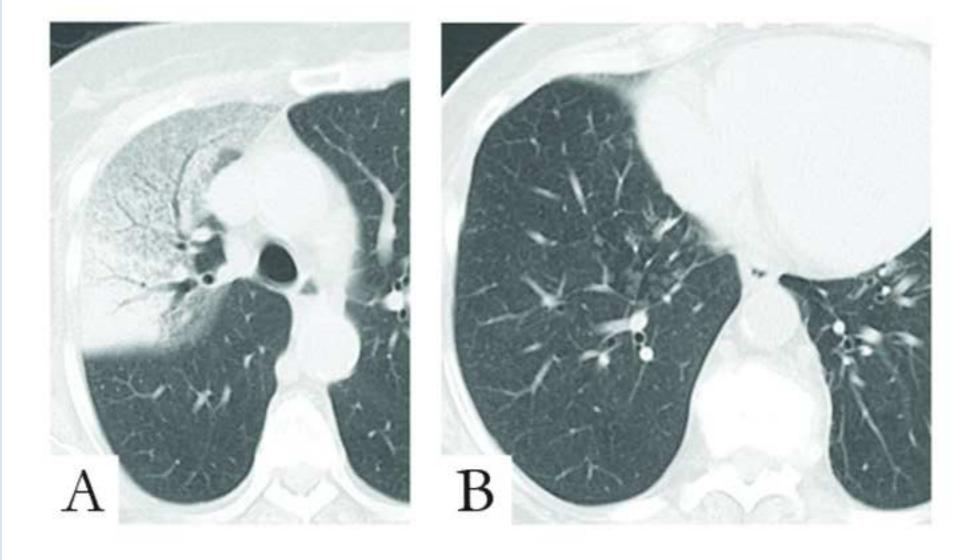

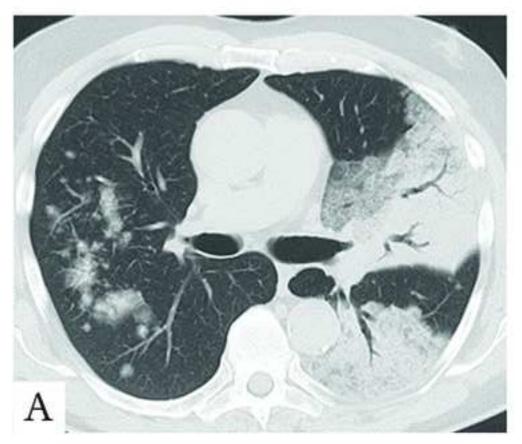

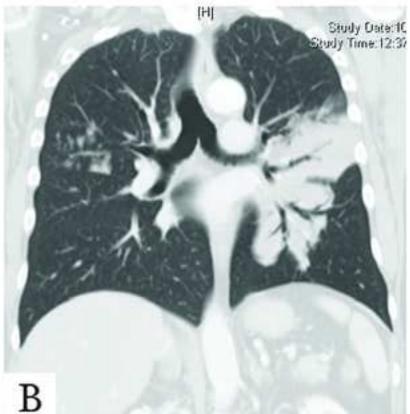

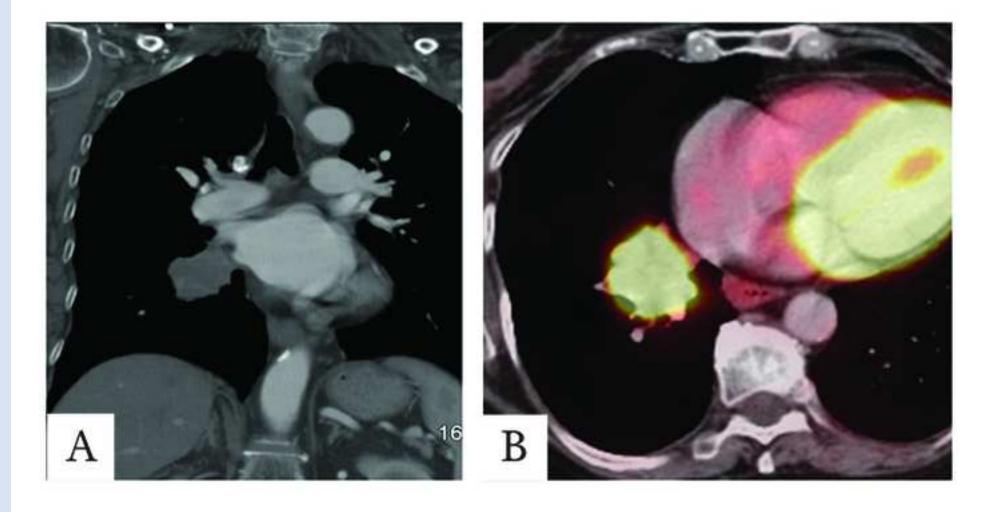

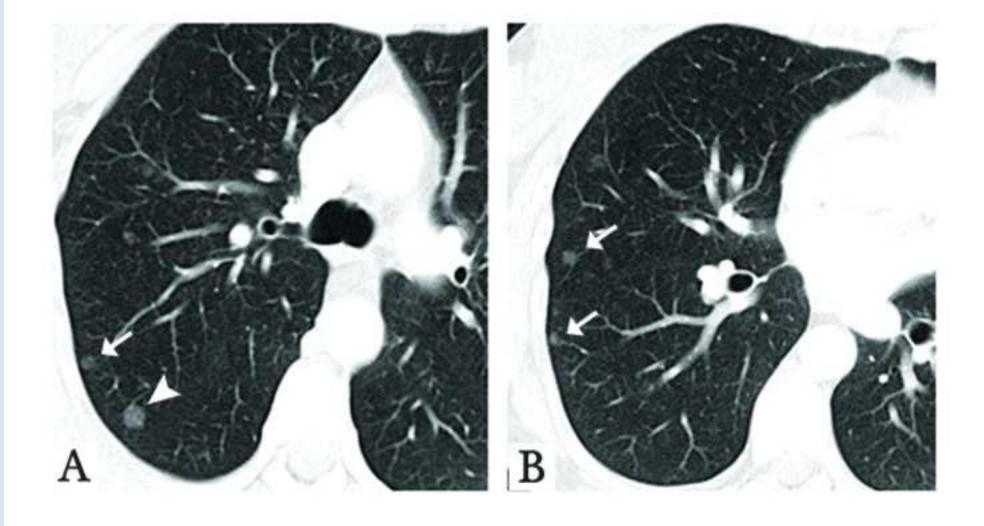

# **APPENDIX 1**

# IASLC/ATS/ERS INTERNATIONAL MULTIDISCIPLINARY CLASSIFICATION OF LUNG ADENOCARCINOMA Travis WD, et al

**CONTENTS:** 

I: REVIEWER PANEL

II: CORE PANEL AND AUTHOR - CONTACT INFORMATION

#### I: REVIEWER PANEL FOR ADENOCARCINOMA CLASSIFICATION

#### Molecular

David Carbone, USA

Curtis Harris, USA

John Iafrate, USA

Jin Jen, USA

Marc Ladanyi, USA

Matthew Meyerson, USA

William Pao, USA

Gabriella Sozzi, Italy

## Thoracic Medical Oncology/Respiratory Physicians

Douglas Arenberg, USA

Alex Chang, Singapore

Wilfried Eberhardt, Germany

Enriqueta Felip, Spain

Dean Fennel, Ireland

David Gandara, USA

David Garfield, USA

Nicolas Girard, France

Jacek Jassem, Poland

Mark Kris, USA

Daniel Libby, USA

Jan van Meerbeeck, The Netherlands

Peter Postmus, The Netherlands

Joan Schiller, USA

Everett E. Vokes, USA

Long Wu Yi, China

Lanjun Zhang, China

## **Pathology**

Emilio Alvarez-Fernandez, Spain

Marie-Christine Aubry, USA

Alain Borczuk, USA

Mary Beth Beasley, USA

Sang-Ho Cho, Korea

Teh-Ying Chou, Taiwan

Vera Luiza Capelozzi, Brazil

Lina Maria Carvalho, Portugal

Yih-Leong Chang, Taiwan

Lucian R. Chirieac, USA

Belinda Clarke, Australia

Thomas V. Colby, USA

Edwina Duhig, Australia

Teri Franks, USA

Peter Gőran Elemberger, Sweden

## I: REVIEWER PANEL FOR ADENOCARCINOMA CLASSIFICATION (cont'd)

## Pathology (cont'd)

Nirmila A. Jamhekar, India

Kirk Jones, USA

Sylvie Lantuejoul, France

Alex Lash, M.D., USA

Weihua Li, China

Eugene J. Mark, USA

Akiko Miyagi Maeshima, Japan

Joachim Majo, United Kingdom

Yoshihiro Matsuno, Japan

Yuko Minami, Japan

Andre Moreira, USA

Noriko Motoi, Japan

Siobhan Nicholson, Ireland

Daisuke Nonaka, USA

Mauro Papotti, Italy

Giuseppe Pelosi, Italy

Nicolai Petrovitchev, Russia

Natasha Rekhtman, USA

Mee Sook Roh, Korea

Giulio Rossi, Italy

Maoxin Wu, USA

Jennie Mae Wyatt, Australia

Haodong Xu, USA

Joanne Yi, USA

Akihiko Yoshida, Japan

Akihiko Yoshizawa, Japan

Maureen Zakowski, USA

## Radiation

David Ball, Australia

Ritsuko Komaki, USA

#### **Radiology**

Maurizio Bellomi, Italy

Jeffrey Galvin, USA

Michelle Ginsberg, USA

Claudia Henschke, USA

Christian J. Herold, Austria

Jung-Gi Im, Korea

Francine Jacobson, USA

Ryutaro Kakinuma, Japan

Ella Kazarooni, USA

John Mayo, Canada

Heber MacMahon, USA

#### I: REVIEWER PANEL FOR ADENOCARCINOMA CLASSIFICATION (cont'd)

## Radiology (cont'd)

David Naidich, USA Kyung Soo Lee, USA Bradley Sabloff, USA Johny Verschakelen, Belgium

#### **Surgery**

Nasser K. Altorki, USA Frank Detterbeck, USA Peter Goldstraw, United Kingdom David Harpole, USA Akira Iyoda, Japan David Jablons, USA Riken Kawachi, Japan Gilbert Massard, France Steven J. Mentzer, USA Bernward Passlick, Germany Ugo Pastorino, Italy Ramon Rami-Porta, Spain Hiroyuki Sakurai, Japan Kenji Suzuki, Japan David A. Waller, United Kingdom Yi-long Wu, China Junji Yoshida, Japan

## **Systematic Review**

Holger Schunemann, USA

1 William Travis, M.D. Memorial Sloan Kettering Cancer Center Department of Pathology 1275 York Avenue New York, NY 10065 Phone: 212 639 3325

Fax: 212-717-3576; 646 422 2016

Email: <a href="mailto:travisw@mskcc.org">travisw@mskcc.org</a>

2 Elisabeth Brambilla, M.D.

Chef de Service

Service de Pathologie Cellulaire

Centre Hospitalier Universitaire de Grenoble,

FRANCE; B.P. 217 – 38043

Tel: 011-33-4-76 76 75 75 or 011-33-4-76-76-54-86

FAX:011-33-4-76-76-59-49

Email: EBrambilla@chu-grenoble.fr

3 Masayuki Noguchi, M.D.

Dept. of Pathology

Institute of Basic Medical Sciences

University of Tsukuba

Tsukuba-shi, Ibaraki 305-8575

**JAPAN** 

Tel: 81-298-53-3350 or 3750 Fax: 81-298-53-3150 or 3039

Email: nmasayuk@md.tsukuba.ac.jp

4 Andrew Nicholson, Brompton, London

Royal Brompton Hospital

Sydney Street

London, SW3 6NP

UK

Phone: 44 207 351 8423

Email: a.nicholson@rbh.nthames.nhs.uk

5 Kim Geisinger, M.D. Dept. of Pathology Wake Forest Univ./Medicine Medical Center Blvd. Winston-Salem, NC 27157-1072

Tel:336-716-2608 Fax: 336 716 7595.

Email: kgeis@wfubmc.edu

6 Yasushi Yatabe, M.D.

Dept. of Pathology and Molecular Diagnostics, Aichi Cancer Ctr.

1-1 Kanokoden, Chikusa-ku,

Nagoya 464-8681

Japan

Phone: +52-762-6111, ext. 3432

Fax: +52-763-5233 yyatabe@aichi-cc.jp

7. David Beer, Ph.D. University of Michigan B560 MSRBZ, Box 0686 Ann Arbor, MI 48109

Phone: 1 734 763 0325 Email: dgbeer@umich.edu

8 Charles A Powell, M.D. Columbia University 630 West 168th Street

Box 91

New York, NY 10032 Phone: 212 305 3584

Email: cap6@columbia.edu

9 Gregory J. Riely, M.D. Thoracic Oncology Service Memorial Sloan Kettering Cancer Center 1275 York Ave New York, NY 10065 212 639 3042 riely@mskcc.org

10 Paul E. Van Schil, M.D. Univ. Hospital of Antwerp Wilryjkstraat 10 B-Edegem 2650 Belgium

Phone: 32 3 821 3785

Email: paul.van.schil@uza.be

11 Kavita Garg, M.D.
University of Colorado Hospital,
Anchutz Outpatient Pavilion (AOP),
Department of Radiology,
1635 N Ursula St,
Campus Box F726,
Aurora, CO 80010
Tel: 720-848-1314

Kavita. Garg@UCHSC.edu

12. John Austin, M.D. Dept of Radiology Columbia University New York, NY jha3@columbia.edu (212) 305-2639

13. Hisao Asamura, M.D.
Dept. Of Thoracic Surgery
National Cancer Center Hospital and Research Institute
5-1-1 Tsukiji
Chuo-ku
Tokyo, JAPAN
Tala 23 5 42 25 11 877005

Tel: 81 33 542 2511 X7005

hasamura@gan2.ncc.go.jp

# II: CORE PANEL AND AUTHOR CONTACT INFORMATION (cont'd)

14. Valerie Rusch, M.D.

Memorial Sloan Kettering Cancer Center

1275 York Avenue New York, NY 10065 Phone: 212 639 8695

Email ruschv@mskcc.org

15. Fred Hirsch, M.D.

Univ. of Colorado Cancer Center

MS 811 PO Box 6511

Aurora, CO 80045

**USA** 

Phone: 1 303 724 3155 Fax: 1 303 724 3162

Email: Fred.Hirsch@UCHSC.edu

16. Giorgio Scagliotti, M.D.

Head of the Thoracic Oncology unit

University of Torino

Department of Clinical and Biological Science

Regione Gonzole, 10

Orbassano, Torino I-10043

Italy

Phone: 39 011 902 6414 Fax:39 011 903 8616 Email: Scagliotti@ihnet.it

17. Rudolf M. Huber, M.D.

University of Munich

Pneumologie- Innenstadt

Siemssenstrasse 1 Munich, Germany

Phone: 49 895 160 2590 Fax: 49 895 160 4905

Email: huber@med.uni-muenchen.de

18. Yuichi Ishikawa, M.D.

Dept. of Pathology

The JFCR Cancer Institute

3-10-6 Ariake Koto-ku, Tokyo

Japan 135-8550

Phone: 81 3-3570 0448 Email: ishikawa@jfcr.or.jp

# II: CORE PANEL AND AUTHOR CONTACT INFORMATION (cont'd)

APPENDIX 1

19. James Jett, M.D. Mayo Clinic Thoracic Diseases-E18 200 First St. S.W. Rochester, MN 55905 Phone: 507-284-3764

Email: jett.james@mayo.edu

Fax:507-266-4372

20. Tetsuya Mitsudomi, M.D. Aichi Cancer Center Hospital 1-1, Kanokoden, Chikusa-ku Nagoya-shi, Aichi 464-8681

Japan

Phone: 81 52 762 6111

Email: mitsudom@aichi-cc.jp

## 21. Montserrat Sanchez-Cespedes, Ph.D.

Genes and Cancer Group

Programa de Epigenètica y Biología del Cáncer-PEBC

Institut d' Investigacions Biomediques Bellvitge (IDIBELL)

Hospital Durant i Reynals

Av. Gran Via de l'Hospitalet, 199-203

08907-L'Hospitalet de Llobregat-Barcelona

Tel: 34.93.260.7500 (ext 3164)/Fax: 34.93.260.72.19

E-mail:mscespedes@iconcologia.net

22. Jean-Paul Sculier, M.D.

Institut Jules Bordet Dept. of Medicine

1 Rue Heger Bordet

Brussels B-1000

Belgium

Phone: 32 2 541 3185 Fax: 32 2 534 3756

Email: sculier@bordet.be

23. Takashi Takahashi, M.D.

Nagoya University

Graduate of School of Medicine

Div. of Molecular Carcinogenesis

65 Tsurumai-cho, Showa-ku

Nagoya City, Aichi 466-8550

Japan

Phone: 81 52 744 2454

Email: tak@med.nagoya-u.ac.jp

24. Masahiro Tsuboi, M.D.

Tokyo Medical University

6-7-1, Nishishinjuku,

Shinjuku-ku, Tokyo 160-0023

Japan

Phone: 81 33 342 6111 x5070

Email: mtsuboi@za2.so-net.ne.jp; tsuboi0120@aol.com

25. Johan Vansteenkiste, M.D.

University Hospitals Leuven

Department of Pulmonology

UZ Gasthuisberg

Herestraat 49

B-3000 Leuven

Belgium

Phone: (32) 16 34 68 02

Fax: (32) 16 34 68 03

Email: Johan.vansteenkiste@uz.kuleuven.ac.be

26 Ignacio Wistuba, M.D.

Associate Professor

**UT-MD Anderson Cancer Center** 

Departments of Pathology and

Thoracic/Head and Neck Medical Oncology

1515 Holcombe Blvd. Unit 85

Houston, TX 77030-4009 Phone: 1713-563-9184

Fax: 1 713 7920309

Email: iiwistuba@mdanderson.org

27. Pan-Chyr Yang/Taiwan National Taiwan University College of Medicine Dept of Internal Medicine #7 Chung-Shan S Rd Taipei, TAIWAN 10043

**Ph:** 886-2-23562185 **Fax:** 886-2-23582867

Email:pcyang@ntu.edu.tw

28. Denise Aberle, M.D.

Prof V Chair UCLA

Department of Radiology BOX 951721, BL-428 CHS Los Angeles, CA 90095-1721

Phone: 310-794-8996 Fax: 310-794-8657

Email: daberle@mednet.ucla.edu

29. Christian Brambilla, M.D.

University Hospital
Dept. Of Pneumology
Hopital de Grenoble BP217
Grenoble Cedex 9, 38043

France

Phone: 33 47 676 5591 Fax: 33 47 676 5364

Email: Cbrambilla@chu-grenoble.fr

30. Douglas B. Flieder, Philadelphia

Fox Chase Cancer Center 333 Cottman Avenue Philadelphia, PA 19111 Phone: 215 728 4092

Email: douglas.flieder@fccc.edu

31. Wilbur Franklin, M.D. Dept of Pathology UCHSC at Fitzsimons RC-1 South Tower Campus PO Box 6511, Box 8104 Aurora, CO 80045

Phone: 1 303 724 3080

Email: wilbur.franklin@uchsc.edu

32. Adi Gazdar, M.D.Hamon Cancer CenterUT Southwestern Medical Ctr.5323 Harry Hines Bld., Rm NB8-206

Dallas, TX 75235-8593 Phone: 1 214 648 4921

Email: adi.gazdar@utsouthwestern.edu

33. Michael K. Gould, MD, MS Pulmonary Medicine UCLA Los Angeles, CA 650/315-3950 (cell) michael.gould32@gmail.com Michael.Gould@va.gov

34. Philip S. Hasleton, M.D.
Dept of Histopathology
Central Manchester University Hospital
Manchester, UK
philiphasleton@gmail.com

35. Douglas W. Henderson, M.D. Flinders Medical Centre Bedford Park, Adelaide 5042 Australia

Phone: 61 88 204 5135

Email: douglas.henderson@flinders.edu.au

36. Bruce Johnson, M.D. Dana-Farber Cancer Institute 44 Binney Street, suite 1234 Boston, MA 02115 USA

USA

Phone: 1 617 632 4790

Email:bruce\_johnson@dfci.Harvard.edu

37. David Johnson, M.D.

Chair, Dept of Internal Medicine

UT Southwestern Medical Center at Dallas

5323 Harry Hines Blvd. Dallas, TX 75390-9030 Phone: 1 214-648-3486 Fax: 1 214-348-3088

Email: david.johnson@utsouthwestern.edu

38. Professor Keith M Kerr,

Consultant Pathologist,

Department of Pathology,

Aberdeen Royal Infirmary,

Professor of Pulmonary Pathology,

Aberdeen University Medical School,

Foresterhill, Aberdeen,

Scotland, UK, AB25 2ZD

Telephone:

Office direct line 01224 552414

Secretary 01224 550948

Department Fax 01224 663002

Hospital 0845 456 6000 (pager 2862)

k.kerr@abdn.ac.uk

39. Keiko Kuriyama, M. D.

Department of Radiology,

National Hospital Organization Osaka National Hospital

Osaka 537-8511, Japan

keiko.kuriyama@nifty.com

kuriyama@onh.go.jp

40. Jin Soo Lee, M.D. National Cancer Center Korea 809 Madu 1-don, Ilsan gu Goyang-si, Gyeonggido 411-469 Korea

Phone:82 31 920 1601 Email: jslee@ncc.re.kr

41. Vincent Miller, M.D.
Thoracic Oncology Service
Memorial Sloan Kettering Cancer Center
1275 York Ave
New York, NY 10065
212-639-7243
millerv@mskcc.org

42. Iver Petersen, M.D., Ph.D.
Institute of pathology
Universitätsklinikum
Friedrich-Schiller-University (FSU) Jena
Ziegelmühlenweg 1
07740 Jena
Germany
Tel. +49-3641-933 120

Tel. +49-3641-933 002 (Secretariat)

Fax +49-3641-933 111

Email: iver.petersen@med.uni-jena.de

43. Victor Roggli, M.D. Duke University Medical Center Davison Bldg., Room-M255 Owen Road Durham, NC 27710 Phone:(919) 668-5440 Email: roggl002@mc.duke.edu

44. Rafael Rosell, M.D.

Hospital Univ. Germans Trias I Pujol, Ctra Canyet

Catalan Institute of Oncology

Medical Oncology Service, PO Box 72

Badalona, Barcelona E-08916

Spain

Phone: 34 93 497 8925 Fax: 34 93 497 8950 Email: <u>rrosell@ico.scs.es</u>

45. Nagahiro Saijo, M.D., Ph.D.

Professor

**Medical Oncology Division** 

Kinki University School of Medicine 377-2 Ohno-Higashi, OsakaSayama-Shi

Osaka589-8511

Email: nsaijo@med.kindai.ac.jp

46. Erik Thunnissen, M.D.

VU Medical Center

Dept. of Pathology 1E15

De Boelelaan 1117, Amsterdam 1081 HV

The Netherlands

Phone: 31 24 365 8510

Email: e.thunnissen@vumc.nl

47. Ming Tsao, M.D.

Department of Pathology

Princess Margaret Hospital

610 University Avenue

Toronto, Ontario,

Canada M5G 2M9

Phone: 1 416 340 4737; 416-946-4426

Fax: 1 416 340 5517

Email: Ming.tsao@uhn.on.ca

48. David Yankelewitz, M.D.

Dept of Radiology

New York Presbyterian Hospital

Weill Medical College

New York, NY 10065

Tel: 212-746-2526

dyankele@med.cornell.edu

# **APPENDIX 1**

# IASLC/ATS/ERS INTERNATIONAL MULTIDISCIPLINARY CLASSIFICATION OF LUNG ADENOCARCINOMA Travis WD, et al

**CONTENTS:** 

I: REVIEWER PANEL

II: CORE PANEL AND AUTHOR - CONTACT INFORMATION

#### I: REVIEWER PANEL FOR ADENOCARCINOMA CLASSIFICATION

#### Molecular

David Carbone, USA

Curtis Harris, USA

John Iafrate, USA

Jin Jen, USA

Marc Ladanyi, USA

Matthew Meyerson, USA

William Pao, USA

Gabriella Sozzi, Italy

## Thoracic Medical Oncology/Respiratory Physicians

Douglas Arenberg, USA

Alex Chang, Singapore

Wilfried Eberhardt, Germany

Enriqueta Felip, Spain

Dean Fennel, Ireland

David Gandara, USA

David Garfield, USA

Nicolas Girard, France

Jacek Jassem, Poland

Mark Kris, USA

Daniel Libby, USA

Jan van Meerbeeck, The Netherlands

Peter Postmus, The Netherlands

Joan Schiller, USA

Everett E. Vokes, USA

Long Wu Yi, China

Lanjun Zhang, China

## **Pathology**

Emilio Alvarez-Fernandez, Spain

Marie-Christine Aubry, USA

Alain Borczuk, USA

Mary Beth Beasley, USA

Sang-Ho Cho, Korea

Teh-Ying Chou, Taiwan

Vera Luiza Capelozzi, Brazil

Lina Maria Carvalho, Portugal

Yih-Leong Chang, Taiwan

Lucian R. Chirieac, USA

Belinda Clarke, Australia

Thomas V. Colby, USA

Edwina Duhig, Australia

Teri Franks, USA

Peter Gőran Elemberger, Sweden

## I: REVIEWER PANEL FOR ADENOCARCINOMA CLASSIFICATION (cont'd)

## Pathology (cont'd)

Nirmila A. Jamhekar, India

Kirk Jones, USA

Sylvie Lantuejoul, France

Alex Lash, M.D., USA

Weihua Li, China

Eugene J. Mark, USA

Akiko Miyagi Maeshima, Japan

Joachim Majo, United Kingdom

Yoshihiro Matsuno, Japan

Yuko Minami, Japan

Andre Moreira, USA

Noriko Motoi, Japan

Siobhan Nicholson, Ireland

Daisuke Nonaka, USA

Mauro Papotti, Italy

Giuseppe Pelosi, Italy

Nicolai Petrovitchev, Russia

Natasha Rekhtman, USA

Mee Sook Roh, Korea

Giulio Rossi, Italy

Maoxin Wu, USA

Jennie Mae Wyatt, Australia

Haodong Xu, USA

Joanne Yi, USA

Akihiko Yoshida, Japan

Akihiko Yoshizawa, Japan

Maureen Zakowski, USA

## Radiation

David Ball, Australia

Ritsuko Komaki, USA

#### **Radiology**

Maurizio Bellomi, Italy

Jeffrey Galvin, USA

Michelle Ginsberg, USA

Claudia Henschke, USA

Christian J. Herold, Austria

Jung-Gi Im, Korea

Francine Jacobson, USA

Ryutaro Kakinuma, Japan

Ella Kazarooni, USA

John Mayo, Canada

Heber MacMahon, USA

#### I: REVIEWER PANEL FOR ADENOCARCINOMA CLASSIFICATION (cont'd)

## Radiology (cont'd)

David Naidich, USA Kyung Soo Lee, USA Bradley Sabloff, USA Johny Verschakelen, Belgium

#### **Surgery**

Nasser K. Altorki, USA Frank Detterbeck, USA Peter Goldstraw, United Kingdom David Harpole, USA Akira Iyoda, Japan David Jablons, USA Riken Kawachi, Japan Gilbert Massard, France Steven J. Mentzer, USA Bernward Passlick, Germany Ugo Pastorino, Italy Ramon Rami-Porta, Spain Hiroyuki Sakurai, Japan Kenji Suzuki, Japan David A. Waller, United Kingdom Yi-long Wu, China Junji Yoshida, Japan

## **Systematic Review**

Holger Schunemann, USA

1 William Travis, M.D. Memorial Sloan Kettering Cancer Center Department of Pathology 1275 York Avenue New York, NY 10065 Phone: 212 639 3325

Fax: 212-717-3576; 646 422 2016

Email: <a href="mailto:travisw@mskcc.org">travisw@mskcc.org</a>

2 Elisabeth Brambilla, M.D.

Chef de Service

Service de Pathologie Cellulaire

Centre Hospitalier Universitaire de Grenoble,

FRANCE; B.P. 217 – 38043

Tel: 011-33-4-76 76 75 75 or 011-33-4-76-76-54-86

FAX:011-33-4-76-76-59-49

Email: EBrambilla@chu-grenoble.fr

3 Masayuki Noguchi, M.D.

Dept. of Pathology

Institute of Basic Medical Sciences

University of Tsukuba

Tsukuba-shi, Ibaraki 305-8575

**JAPAN** 

Tel: 81-298-53-3350 or 3750 Fax: 81-298-53-3150 or 3039

Email: nmasayuk@md.tsukuba.ac.jp

4 Andrew Nicholson, Brompton, London

Royal Brompton Hospital

Sydney Street

London, SW3 6NP

UK

Phone: 44 207 351 8423

Email: a.nicholson@rbh.nthames.nhs.uk

5 Kim Geisinger, M.D. Dept. of Pathology Wake Forest Univ./Medicine Medical Center Blvd. Winston-Salem, NC 27157-1072

Tel:336-716-2608 Fax: 336 716 7595.

Email: kgeis@wfubmc.edu

6 Yasushi Yatabe, M.D.

Dept. of Pathology and Molecular Diagnostics, Aichi Cancer Ctr.

1-1 Kanokoden, Chikusa-ku,

Nagoya 464-8681

Japan

Phone: +52-762-6111, ext. 3432

Fax: +52-763-5233 yyatabe@aichi-cc.jp

7. David Beer, Ph.D. University of Michigan B560 MSRBZ, Box 0686 Ann Arbor, MI 48109

Phone: 1 734 763 0325 Email: dgbeer@umich.edu

8 Charles A Powell, M.D. Columbia University 630 West 168th Street

Box 91

New York, NY 10032 Phone: 212 305 3584

Email: cap6@columbia.edu

9 Gregory J. Riely, M.D. Thoracic Oncology Service Memorial Sloan Kettering Cancer Center 1275 York Ave New York, NY 10065 212 639 3042 riely@mskcc.org

10 Paul E. Van Schil, M.D. Univ. Hospital of Antwerp Wilryjkstraat 10 B-Edegem 2650 Belgium

Phone: 32 3 821 3785

Email: paul.van.schil@uza.be

11 Kavita Garg, M.D.
University of Colorado Hospital,
Anchutz Outpatient Pavilion (AOP),
Department of Radiology,
1635 N Ursula St,
Campus Box F726,
Aurora, CO 80010
Tel: 720-848-1314

Kavita. Garg@UCHSC.edu

12. John Austin, M.D. Dept of Radiology Columbia University New York, NY jha3@columbia.edu (212) 305-2639

13. Hisao Asamura, M.D.
Dept. Of Thoracic Surgery
National Cancer Center Hospital and Research Institute
5-1-1 Tsukiji
Chuo-ku
Tokyo, JAPAN
Tala 23 5 42 25 11 877005

Tel: 81 33 542 2511 X7005

hasamura@gan2.ncc.go.jp

# II: CORE PANEL AND AUTHOR CONTACT INFORMATION (cont'd)

14. Valerie Rusch, M.D.

Memorial Sloan Kettering Cancer Center

1275 York Avenue New York, NY 10065 Phone: 212 639 8695

Email ruschv@mskcc.org

15. Fred Hirsch, M.D.

Univ. of Colorado Cancer Center

MS 811 PO Box 6511

Aurora, CO 80045

**USA** 

Phone: 1 303 724 3155 Fax: 1 303 724 3162

Email: Fred.Hirsch@UCHSC.edu

16. Giorgio Scagliotti, M.D.

Head of the Thoracic Oncology unit

University of Torino

Department of Clinical and Biological Science

Regione Gonzole, 10

Orbassano, Torino I-10043

Italy

Phone: 39 011 902 6414 Fax:39 011 903 8616 Email: Scagliotti@ihnet.it

17. Rudolf M. Huber, M.D.

University of Munich

Pneumologie- Innenstadt

Siemssenstrasse 1 Munich, Germany

Phone: 49 895 160 2590 Fax: 49 895 160 4905

Email: huber@med.uni-muenchen.de

18. Yuichi Ishikawa, M.D.

Dept. of Pathology

The JFCR Cancer Institute

3-10-6 Ariake Koto-ku, Tokyo

Japan 135-8550

Phone: 81 3-3570 0448 Email: ishikawa@jfcr.or.jp

# II: CORE PANEL AND AUTHOR CONTACT INFORMATION (cont'd)

APPENDIX 1

19. James Jett, M.D. Mayo Clinic Thoracic Diseases-E18 200 First St. S.W. Rochester, MN 55905 Phone: 507-284-3764

Email: jett.james@mayo.edu

Fax:507-266-4372

20. Tetsuya Mitsudomi, M.D. Aichi Cancer Center Hospital 1-1, Kanokoden, Chikusa-ku Nagoya-shi, Aichi 464-8681

Japan

Phone: 81 52 762 6111

Email: mitsudom@aichi-cc.jp

## 21. Montserrat Sanchez-Cespedes, Ph.D.

Genes and Cancer Group

Programa de Epigenètica y Biología del Cáncer-PEBC

Institut d' Investigacions Biomediques Bellvitge (IDIBELL)

Hospital Durant i Reynals

Av. Gran Via de l'Hospitalet, 199-203

08907-L'Hospitalet de Llobregat-Barcelona

Tel: 34.93.260.7500 (ext 3164)/Fax: 34.93.260.72.19

E-mail:mscespedes@iconcologia.net

22. Jean-Paul Sculier, M.D.

Institut Jules Bordet Dept. of Medicine

1 Rue Heger Bordet

Brussels B-1000

Belgium

Phone: 32 2 541 3185 Fax: 32 2 534 3756

Email: sculier@bordet.be

23. Takashi Takahashi, M.D.

Nagoya University

Graduate of School of Medicine

Div. of Molecular Carcinogenesis

65 Tsurumai-cho, Showa-ku

Nagoya City, Aichi 466-8550

Japan

Phone: 81 52 744 2454

Email: tak@med.nagoya-u.ac.jp

24. Masahiro Tsuboi, M.D.

Tokyo Medical University

6-7-1, Nishishinjuku,

Shinjuku-ku, Tokyo 160-0023

Japan

Phone: 81 33 342 6111 x5070

Email: mtsuboi@za2.so-net.ne.jp; tsuboi0120@aol.com

25. Johan Vansteenkiste, M.D.

University Hospitals Leuven

Department of Pulmonology

UZ Gasthuisberg

Herestraat 49

B-3000 Leuven

Belgium

Phone: (32) 16 34 68 02

Fax: (32) 16 34 68 03

Email: Johan.vansteenkiste@uz.kuleuven.ac.be

26 Ignacio Wistuba, M.D.

Associate Professor

**UT-MD** Anderson Cancer Center

Departments of Pathology and

Thoracic/Head and Neck Medical Oncology

1515 Holcombe Blvd. Unit 85

Houston, TX 77030-4009

Phone: 1 713-563-9184

Fax: 1 713 7920309

Email: iiwistuba@mdanderson.org

27. Pan-Chyr Yang/Taiwan National Taiwan University College of Medicine Dept of Internal Medicine #7 Chung-Shan S Rd Taipei, TAIWAN 10043

**Ph:** 886-2-23562185 **Fax:** 886-2-23582867

Email:pcyang@ntu.edu.tw

28. Denise Aberle, M.D.

Prof V Chair UCLA

Department of Radiology BOX 951721, BL-428 CHS Los Angeles, CA 90095-1721

Phone: 310-794-8996 Fax: 310-794-8657

Email: daberle@mednet.ucla.edu

29. Christian Brambilla, M.D.

University Hospital
Dept. Of Pneumology
Hopital de Grenoble BP217
Grenoble Cedex 9, 38043

France

Phone: 33 47 676 5591 Fax: 33 47 676 5364

Email: Cbrambilla@chu-grenoble.fr

30. Douglas B. Flieder, Philadelphia

Fox Chase Cancer Center 333 Cottman Avenue Philadelphia, PA 19111 Phone: 215 728 4092

Email: douglas.flieder@fccc.edu

31. Wilbur Franklin, M.D. Dept of Pathology UCHSC at Fitzsimons RC-1 South Tower Campus PO Box 6511, Box 8104 Aurora, CO 80045

Phone: 1 303 724 3080

Email: wilbur.franklin@uchsc.edu

32. Adi Gazdar, M.D.Hamon Cancer CenterUT Southwestern Medical Ctr.5323 Harry Hines Bld., Rm NB8-206

Dallas, TX 75235-8593 Phone: 1 214 648 4921

Email: adi.gazdar@utsouthwestern.edu

33. Michael K. Gould, MD, MS Pulmonary Medicine UCLA Los Angeles, CA 650/315-3950 (cell) michael.gould32@gmail.com Michael.Gould@va.gov

34. Philip S. Hasleton, M.D.
Dept of Histopathology
Central Manchester University Hospital
Manchester, UK
philiphasleton@gmail.com

35. Douglas W. Henderson, M.D. Flinders Medical Centre Bedford Park, Adelaide 5042 Australia

Phone: 61 88 204 5135

Email: douglas.henderson@flinders.edu.au

# II: CORE PANEL AND AUTHOR CONTACT INFORMATION (cont'd)

36. Bruce Johnson, M.D. Dana-Farber Cancer Institute 44 Binney Street, suite 1234 Boston, MA 02115 USA

USA

Phone: 1 617 632 4790

Email:bruce\_johnson@dfci.Harvard.edu

37. David Johnson, M.D.

Chair, Dept of Internal Medicine

UT Southwestern Medical Center at Dallas

5323 Harry Hines Blvd. Dallas, TX 75390-9030 Phone: 1 214-648-3486 Fax: 1 214-348-3088

Email: david.johnson@utsouthwestern.edu

38. Professor Keith M Kerr,

Consultant Pathologist,

Department of Pathology,

Aberdeen Royal Infirmary,

Professor of Pulmonary Pathology,

Aberdeen University Medical School,

Foresterhill, Aberdeen,

Scotland, UK, AB25 2ZD

Telephone:

Office direct line 01224 552414

Secretary 01224 550948

Department Fax 01224 663002

Hospital 0845 456 6000 (pager 2862)

k.kerr@abdn.ac.uk

39. Keiko Kuriyama, M. D.

Department of Radiology,

National Hospital Organization Osaka National Hospital

Osaka 537-8511, Japan

keiko.kuriyama@nifty.com

kuriyama@onh.go.jp

# II: CORE PANEL AND AUTHOR CONTACT INFORMATION (cont'd)

40. Jin Soo Lee, M.D. National Cancer Center Korea 809 Madu 1-don, Ilsan gu Goyang-si, Gyeonggido 411-469 Korea

Phone:82 31 920 1601 Email: jslee@ncc.re.kr

41. Vincent Miller, M.D.
Thoracic Oncology Service
Memorial Sloan Kettering Cancer Center
1275 York Ave
New York, NY 10065
212-639-7243
millerv@mskcc.org

42. Iver Petersen, M.D., Ph.D.
Institute of pathology
Universitätsklinikum
Friedrich-Schiller-University (FSU) Jena
Ziegelmühlenweg 1
07740 Jena
Germany
Tel. +49-3641-933 120

Tel. +49-3641-933 002 (Secretariat)

Fax +49-3641-933 111

Email: iver.petersen@med.uni-jena.de

43. Victor Roggli, M.D. Duke University Medical Center Davison Bldg., Room-M255 Owen Road Durham, NC 27710 Phone:(919) 668-5440 Email: roggl002@mc.duke.edu

# II: CORE PANEL AND AUTHOR CONTACT INFORMATION (cont'd)

44. Rafael Rosell, M.D.

Hospital Univ. Germans Trias I Pujol, Ctra Canyet

Catalan Institute of Oncology

Medical Oncology Service, PO Box 72

Badalona, Barcelona E-08916

Spain

Phone: 34 93 497 8925 Fax: 34 93 497 8950 Email: <u>rrosell@ico.scs.es</u>

45. Nagahiro Saijo, M.D., Ph.D.

Professor

**Medical Oncology Division** 

Kinki University School of Medicine 377-2 Ohno-Higashi, OsakaSayama-Shi

Osaka589-8511

Email: nsaijo@med.kindai.ac.jp

46. Erik Thunnissen, M.D.

VU Medical Center

Dept. of Pathology 1E15

De Boelelaan 1117, Amsterdam 1081 HV

The Netherlands

Phone: 31 24 365 8510

Email: e.thunnissen@vumc.nl

47. Ming Tsao, M.D.

Department of Pathology

Princess Margaret Hospital

610 University Avenue

Toronto, Ontario,

Canada M5G 2M9

Phone: 1 416 340 4737; 416-946-4426

Fax: 1 416 340 5517

Email: Ming.tsao@uhn.on.ca

48. David Yankelewitz, M.D.

Dept of Radiology

New York Presbyterian Hospital

Weill Medical College

New York, NY 10065

Tel: 212-746-2526

dyankele@med.cornell.edu

# **APPENDIX 2**

# IASLC/ATS/ERS INTERNATIONAL MULTIDISCIPLINARY CLASSIFICATION OF LUNG ADENOCARCINOMA

Travis WD, et al

# **CONTENTS:**

# I: MAJOR QUESTIONS

Overall project

**Pathology** 

**Oncology** 

**Radiology** 

Molecular

**Surgery** 

# II: LITERATURE SEARCH BY LIBRARIAN

**Search Strategy for Embase Search Search Strategy for Pubmed Search** 

III: MANAGEMENT OF LITERATURE IN ENDNOTE

IV: ADDITION OF ARTICLES WITH UPDATED SEARCHES

V: ELIGIBILITY CRITERIA

VI: DATA FIELDS FOR EXCEL FILE IDENFIED FOR FINAL ARTICLE LIST

VII: REVIEW OF ARTICLES DURING DEVELOPMENT OF DOCUMENT AND TABLES

# I: MAJOR QUESTIONS

# **Questions For Overall Project**

- 1) What approach to classification of lung adenocarcinomas is the most meaningful from the perspective of: Pathological categorization, Molecular characterization, Radiologic interpretation, surgical treatment, and therapeutic drug development?
- 2) How can these classifications be best integrated in a reproducible and clinically relevant and practical way?
- 3) Define the minimum data required to characterize the pathology, molecular, radiology, clinical/oncology, and surgical data for future clinical pathology work, research that includes pathological evaluation, clinical trials and in publications.
- 4) Are there clinical, molecular, radiologic, and pathologic differences in adenocarcinomas from different parts of the world: i.e. Asian versus Western countries that may impact on classification?

# **Pathology Questions**

- 1. Should we keep the terminology of BAC ? What is BAC and how is it different from other types of adenocarcinoma?
- 2. How can we define a "minimally invasive" BAC for best correlation with prognosis and progression and clinical impact ?
- 3. How should the 2004 classification of adenocarcinoma be improved such as better stratification of mixed subtype, addition of micropapillary and/or other subtypes, separation of mucinous BAC from nonmucinous BAC, deletion of some subtypes such as clear cell or signet ring?
- 4. What are the currently recognized histologic associations with molecular, clinical, surgical and radiologic findings?
- 5. What are the important issues in diagnosis of adenocarcinoma based on cytology and small biopsy specimens, i.e. morphologic criteria, appropriate terminology and use of special stains?
- 6. What are the currently recognized histologic associations with molecular, clinical, surgical and radiologic findings?

# I: MAJOR QUESTIONS (cont'd)

#### **Oncology Questions**

- 1) What are the predictive and prognostic significance of EGFR and K-RAS mutations or other molecular markers in adenoca?
- 2) How should small biopsy/cytology specimens be managed optimally for diagnosis and molecular testing?
- 3) What is the evidence that classification beyond adenocarcinoma per se provides useful information for the medical oncologist?
- 4) Is there is any histologic, IHC feature in adeno associated with a different survival outcome?
- 5) Is neuroendocrine differentiation relevant for treatment or predicting prognosis?
- 6) Does mucinous BAC have a different prognosis, molecular profile and response to therapy compared with nonmucinous BAC?

## **Radiology Question**

In patients with adenocarcinoma and it's putative precursor lesion(s), what are the radiographic features (e.g. size, number, location, attenuation characteristics, lobulation, growth rates) that are associated with histo-pathologic sub-types (AAH, BAC, BAC with invasion), uptake on FDG-PET imaging, clinical characteristics, molecular markers, and prognosis?

# **Molecular Question**

In patients with adenocarcinoma, what are the specific molecularly-defined geneexpression signatures that are associated with different histo-pathologic sub-types?

#### **Surgery Questions**

- 1) Should atypical adenomatous hyperplasia (AAH) be classified as the pre-invasive lesion of adenocarcinoma? (HA)
- 2) How can the term BAC be better defined as it is used in different ways: non-invasive, mucinous vs non-mucinous?
- 3) What should be the surgical mode for the resection of BAC? (HA)
- 4) Can "adenocarcinoma with mixed subtypes" be better defined to better stratify clinically meaningful categories according to histologic subtypes?
- 5) What are the staging implications of a new classification? i.e. the T-category for non-mucinous BAC, T1 or Tis; and how can a histologic classification help better address satellite nodules?
- 6) Is it possible for the classification to better define patients eligible for limited resection?

### II: LITERATURE SEARCH BY LIBRARIAN

# **Search Strategy For Embase Search**

Emtree terms: the terms below should be included so long as these terms are inclusive and not exclusive – so any paper missing these terms would be excluded)

Under lung tumor:

lung adenoma

Under lung (in addition to bronchiole):

lung surfactant

Under immunohistochemistry:

immunoperoxidase staining

Under histology:

histochemistry immunohistology

Under pathology (in addition to general pathology):

Under cytology:

aspiration cytology cytochemistry cytodiagnosis cytometry

Under classification:

clinical classification disease classification

Under gene amplification:

amplicon
amplified fragment length polymorphism
inverse polymerase chain reaction
ligase chain reaction
multiplex polymerase chain reaction
nucleic acid amplification
nucleic acid sequence based amplification
polymerase chain reaction
real time polymerase chain reaction
reverse transcription polymerase chain reaction
sequence characterized amplified region
telomeric repeat amplification protocol

Under proteomics

For chromogenic in situ hybridization (CISH) genomic in situ hybridization

Be sure we have fluorescence in situ hybridization (FISH)

For genes, erbB2

epidermal growth factor receptor 2

For EML4-ALK

# Travis WD, et al APPENDIX 2 Lung Adenocarcinoma

# II: LITERATURE SEARCH BY LIBRARIAN (cont'd)

#### **Search Strategy For Pubmed Search**

# **Primary Search Terms**

- 1) (lung or pulmonary or bronchogenic or bronchus or bronchial or bronchi or lung cancer or bronchogenic carcinoma or non small cell lung cancer or nonsmall cell lung cancer or nsclc or pulmonary blastoma).mp.
- 2) (adenocarcinoma or adenocarcinomas).mp.
- 3) 1 and 2
- 4) adenocarcinoma/ or adenocarcinoma, clear cell/ or adenocarcinoma, mucinous/ or adenocarcinoma, papillary/ or carcinoma, papillary, follicular/ or adenocarcinoma, sebaceous/ or carcinoma, acinar cell/ or carcinoma, endometrioid/ or carcinoma, hepatocellular/ or carcinoma, neuroendocrine,/ or carcinoma, signet ring cell/ or cystadenocarcinoma/ or cystadenocarcinoma, mucinous/ or cystadenocarcinoma, papillary/ or cystadenocarcinoma, serous/
- 5) lung neoplasms/ or carcinoma, bronchogenic/ or carcinoma, non-small-cell lung/ or pulmonary blastoma/ or lung/ or bronchi/
- 6) 4 and 5
- 7) (bronchioloalveolar or BAC or bronchiolo-alveolar or bronchoalveolar or broncho-alveolar).mp. or adenocarcinoma, bronchioloalveolar/
- 8) (atypical adenomatous hyperplasia or atypical alveolar hyperplasia).mp. and (lung or pulmonary or bronchial).mp.
- 9) (bronchioloalveolar adenoma or bronchiolo-alveolar adenoma or broncho-alveolar adenoma).mp.
- 10) (mucinous.mp. and (bronchioalveolar or bronchiolo-alveolar or bronchoalveolar or broncho-alveolar or BAC).mp.))
- 11) 3 or 6 or 7 or 8 or 9 or 10

# II: LITERATURE SEARCH BY LIBRARIAN (cont'd)

# Search Strategy For Pubmed Search (cont'd)

#### And

### **Secondary Search Terms**

- 12) (immunohistochemistry or immunohistochemical or histology or histological or histologic or histologically or histopathology or histopathologic or histopathological or clinicopathologic or clinicopathological or pathology or pathologic or pathological or cytology or cytologic or cytological).mp.
- immunohistochemistry/ or histology/ or pathology/ or pathology, clinical/ (?) or pathology, surgical/ (?) or cytology/
- 14) anatomy histology.fs. or pathology.fs. or cytology.fs.
- 15) (classification or classify or classified or subclassification or sub-classification or subclassify or sub-classify or subtype or subtypes or sub-types or subgroup or subgroups).mp.
- 16) classification/ or classification.fs.
- 17) 12 or 13 or 14 or 15 or 16

#### Or

### Genetics/Molecular

- 18) molecular.mp. or genetics.mp. or ex genetics/ or genetics.fs. or mutation.mp. or ex mutation/
- 19) amplification.mp. or gene amplification/ or methylation.mp. or methylation/ or dna methylation/
- 20) dna.mp. or ex dna/ or rna.mp. or ex rna/ or micro-rna.mp. or micro-rnas.mp. or micrornas/
- 21) FISH.mp. or fluorescence in situ hybridization.mp. or hybridization, in-situ fluorescence/ or chromosome painting/ or spectral karyotyping/

# Travis WD, et al APPENDIX 2 Lung Adenocarcinoma

22) CISH.mp. or chromogenic in situ hybridization.mp.

# II: LITERATURE SEARCH BY LIBRARIAN (cont'd)

# **Search Strategy For Pubmed Search (cont'd)**

- 23) sequence deletion.mp. or sequence deletion/ or chromosome deletion/ or gene deletion/
- 24) gene profiling.mp. or gene expression profiling/
- 25) proteomics.mp. or proteomics/
- egfr.mp.
- 27) k-ras.mp. or ki-ras.mp. or kras.mp.
- 28) p53.mp. or p-53.mp. or genes, p53/
- 29) BRAF.mp. or BRAF protein, human.nm. or proto-oncogene proteins b-raf/
- 30) HER2.mp. or HER-2.mp or genes, erbB2/
- 31) C-MET.mp. or met.mp. or cmet.mp. or hepatocyte growth factor/ or proto-oncogene proteins c-met/
- 32) EML4-ALK.mp. or EML4-ALK fusion protein, human.nm.
- 33) LKB1.mp.
- 34) PIK3CA.mp.or PIK3CA protein, human.nm.
- 35) ERCC1.mp. or ERCC1 protein, human.nm.
- 36) RRM1.mp. or RRM1 protein, human.nm.
- 37) BRCA1.mp. or BRCA1 protein/ or genes, BRCA1/
- 38) thymidylate synthetase.mp. or thymidylate synthase/
- 39) TGFBRII.mp. or ex transforming growth factor-beta/
- 40) 18 or 19 or 20 or 21 or 22 or 23 or 24 or 25 or 26 or 27 or 28 or 29 or 30 or 31 or 32 or 33 or 34 or 35 or 36 or 37 or 38 or 39

#### 41) 11 and (17 or 40)

### III: MANAGEMENT OF LITERATURE IN ENDNOTE

# Articles Imported Into Endnote X2, Then X3, Then X4

The Pubmed and EMBASE searches were imported into Endnote with a total of 10949 articles.

# **Removal Of Duplicates**

All duplicates were discarded resulting in 10516 articles.

#### **Abstract Review To Eliminate Irrelevant Articles**

After review of all the abstracts, the list of potential candidate articles was reduced to 450.

# **Eligibility Criteria Evaluation**

After the eligibility criteria review was completed using the Survey Monkey program, a final total of 270 articles was selected for the systematic review.

# **Articles Sorted Using Endnote Custom Group Feature**

Using the Custom Group Feature in Endnote, articles were sorted into "Included" and "Excluded" groups. The Included groups were: cytology, immunology, molecular, oncology, radiation, radiology and surgery. All included articles were put into the pathology group as a pathologist was required to review every article.

# IV: ADDITION OF ARTICLES WITH UPDATED SEARCHES

#### Search Updated In June Of 2009

In June of 2009, the search was updated using the same search strategy from 2008 with PUBMED and EMBASE. Another 1007 articles were added for a total of 11523. After a similar process was executed, eliminating duplicates, disqualifying articles based on abstract review and evaluation of 118 added articles for eligibility criteria, another 42 articles were added to the systematic review for a total of 312 articles.

# **Addition Of Articles Identified Outside Of Searches**

Articles were also identified by searching the files of the core or reviewer panel members.

#### V. ELIGIBILITY CRITERIA -

All this was distributed in amounts of 10-100 articles to approximately 60 participants throughout the world using the Survey Monkey web-based software program (www.surveymonkey.com).

Each article was reviewed by two project participants to determine if it addressed:

- 1) At least 20 adca patients
- 2) Fewer than 5% subjects with histology other than adenoca; or provided separate results & baseline characteristics for subjects with adenoca
- 3) Study examines prognostic significance of clinical, radiologic, molecular, surgical or pathologic subsets of lung adenoca
- 4) Only answer if answered #3 for question 4 otherwise go to question 6); Study does not examine prognostic significance, but primary or secondary objective of study is relevant to technical issues regarding use of immunohistochemistry or molecular testing of lung adenocarcinoma in small specimens for pathologic or genetic testing
  - a. Small biopsies: immunohistochemistry
  - b. Small biopsies: molecular testing
  - c. Other
- 5) If any of the previous questions has a NO mark, exclude the study and select the "exclude" box. Otherwise, chose the "include" drop down box

# VI: DATA FIELDS FOR EXCEL FILE IDENFIED FOR FINAL ARTICLE LIST

All articles were reviewed by a pathologist, oncologist, molecular biologist, radiologist and thoracic surgeon to identify what information was in the articles (see pdf file of Excel file).

#### GENERAL ARTICLE INFORMATION

**Endnote Record Number** 

Author

Year

Journal

Citation

Comment

#### STUDY CHARACTERISTICS

Type of publication

Study Design

Prospective/Retrospective

RCT truly randomized

Concealment of randomization

Followup complete

Consistency of results

Imprecision or sparseness of data

Publication bias – negative studies published?

Directness or generalizability of evidence

Large magnitude of effect

Plausible confounders would decrease effect when an effect is present or increase an

effect if effect is absent

Dose response relationship

Control group

Training & validation sets

Statistical methods

Survival analysis

# VI: DATA FIELDS FOR EXCEL FILE IDENFIED FOR FINAL ARTICLE LIST (CONT'D)

# **ONCOLOGY**

Age

Gender

Age correlation

Gender correlation

Race

Induction therapy

Adjuvant therapy

Tumor size

Clinical T Stage

Pathologic T Stage

Clinical N stage

Pathologic N stage

Clinical M Stage

Pathologic M stage

Overall clinical stage

Overall pathologic stage

Smoking correlation

Therapy response correlation

Survival correlation

Clinical pathologic correlations

Remark

**Smoking** 

Previous smokers, when quit

Definition of never smoker

Pack year

Quality

Biochemical validation

Chemotherapy

Iressa

Tarceva

Pemetrexed

Other

Outcome therapy

Bronchorrhea

Radiation

# VI: DATA FIELDS FOR EXCEL FILE IDENFIED FOR FINAL ARTICLE LIST (CONT'D): PATHOLOGY

How adenocarcinomas classified?

Pure adenocarcinoma

Study size – number of adenocarcinomas

Other histology included?

1999/2004 WHO subtyping

Subtypes correlated with clinical

Subtypes correlated with prognosis

Subtypes correlated with molecular

Subtypes correlated with radiology

Topic BAC

Minimally invasive BAC

Topic acinar

Topic papillary

Topic solid

Topic mixed subtype

Topic micropapillary

Topic rare subtype

Rare subtype

Any correlation with subtyping

Major histologic finding comment

Topic AAH

Grade

Detailed grading criteria

Nuclear grade

Architecture grade

Any correlation with grade

Histology reproducibility

Is it clear what specimen types were included?

Cytology

Small biopsy

Core biopsy

**FNA** 

Bronchial biopsy

Surgical resection

IHC squamous vs adenoca

TTF1 adenoca

TTF1 non adenoca

P63 adenoca

P63 nonadenoca

34BE12 adenoca

34BE12 nonadenoca

CK5/6 adenoca

CK5/6 nonadenoca

Surfactant adenoca

Surfactant nonadenoca

Chromogranin

Synaptophysin

Travis WD, et al

CD56

# VI: DATA FIELDS FOR EXCEL FILE IDENFIED FOR FINAL ARTICLE LIST (CONT'D):

# **RADIOLOGY**

CT

Contrast CT

CT collimation interval

PET SUV

**CXR** 

Central vs peripheral

Smoking correlation

Correlation by size

Correlation with GGO

Correlation with mixed subtype

Correlation with solid

Correlation with BAC consolidation

Multiple nodules

Lobe of lung

Radiology- molecular correlation

Radiology histology: specific correlation comment

**MOLECULAR** 

Any molecular correlation histologic subtypes

Mutation histologic correlation

Gene expression histologic correlation

Copy number histologic correlation

Specific molecular histologic correlation

Molecular histology: specific correlation comment (text)

EGFR mutation

EGFR amplification

EGFR expression

EGFR correlation

**KRAS** correlations

Is there a gene marker that defines subgroups

Pathways addressed

Molecular heterogeneity

#### **SURGERY**

Method of diagnosis – specified for all patients

Sublobar resction

Lobe vs lung resection

Any data on frozen section

Nodal staging

Histology surgery correlation

# Travis WD, et al APPENDIX 2 Lung Adenocarcinoma

Multiple nodule data

# VII: REVIEW OF ARTICLES DURING DEVELOPMENT OF DOCUMENT AND TABLES

Each member of the writing committee was provided with the master excel file of selected references. This allowed them to make directed searches of the data for the writing of their sections and development of tables for the document.